



**EMERGENCY MEDICINE**

**BOOT CAMP**

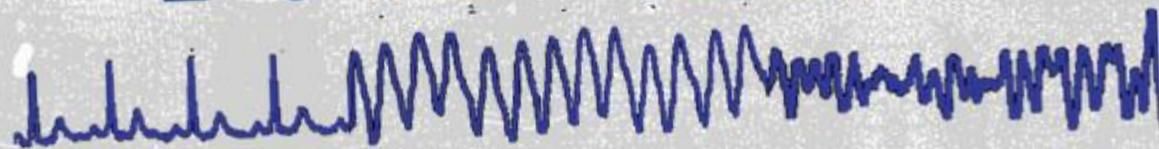



# INTRODUCTION TO TRAUMA



José A. Rubero, MD, FACEP, FAAEM

Professor in Emergency Medicine

## Emergency Department Trauma Team Positioning and Roles

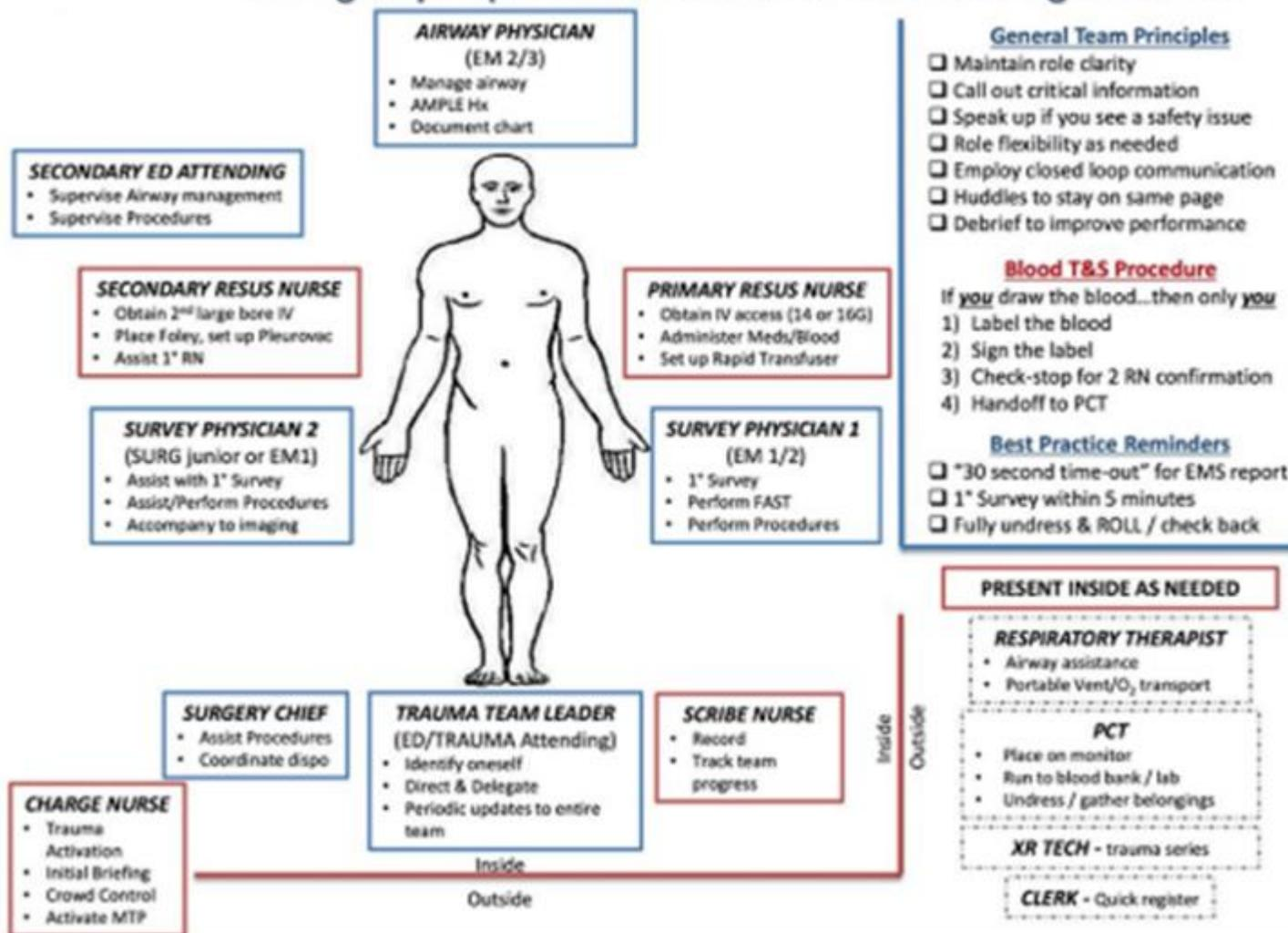

# TRIAGE

- The situation exceeds the medical capacity
  - Treat the patient who has the best probability to survive
- The situation does not exceed the medical capacity
  - Treat the patient with the greater risk for his life



- **44-year-old male driver who crashed head-on into a wall**
- **Patient found unresponsive at the scene**
- **Arrives at hospital via basic life support with c-collar in place and strapped to a backboard; technicians assisting ventilations with bag-mask**



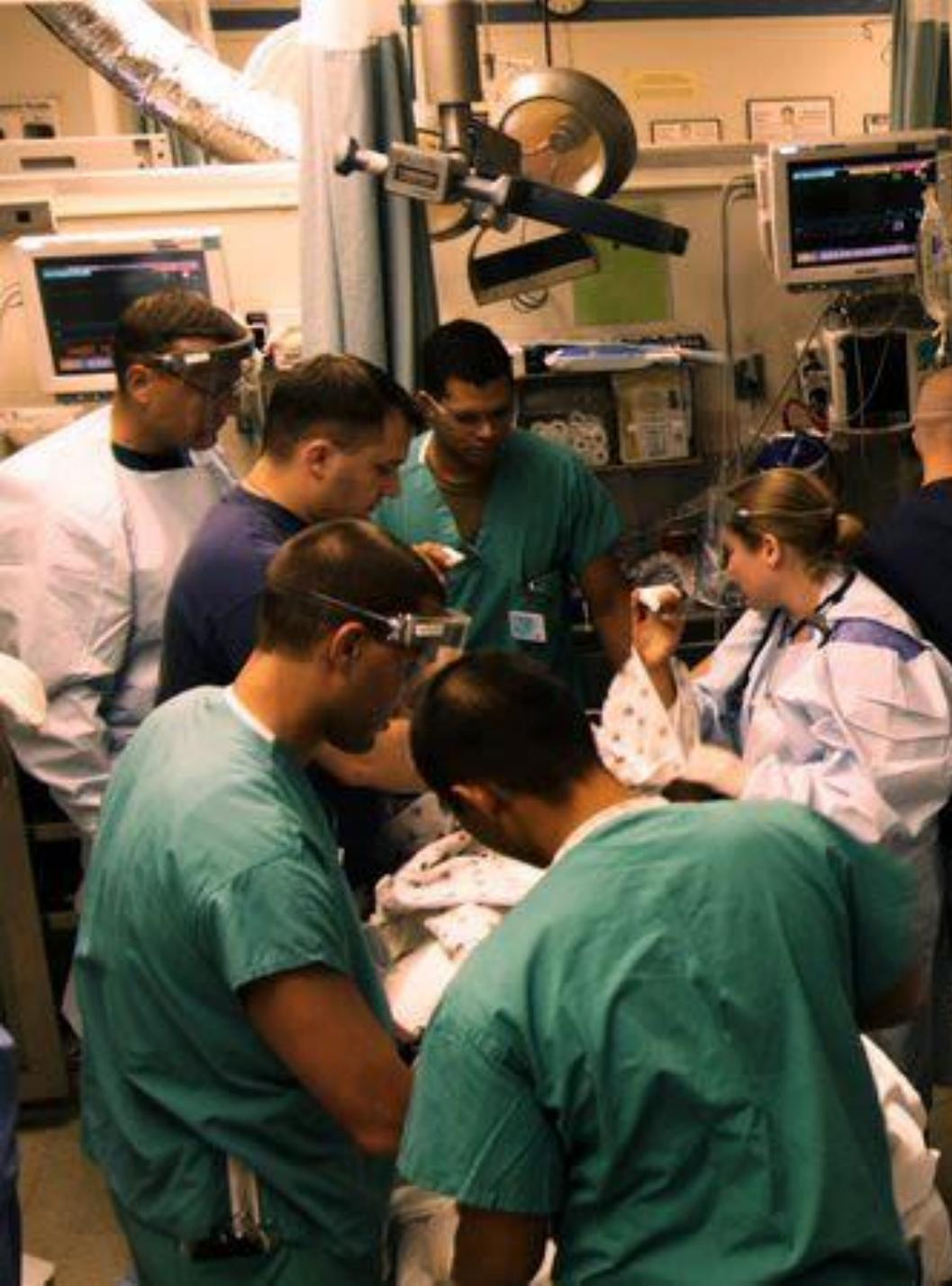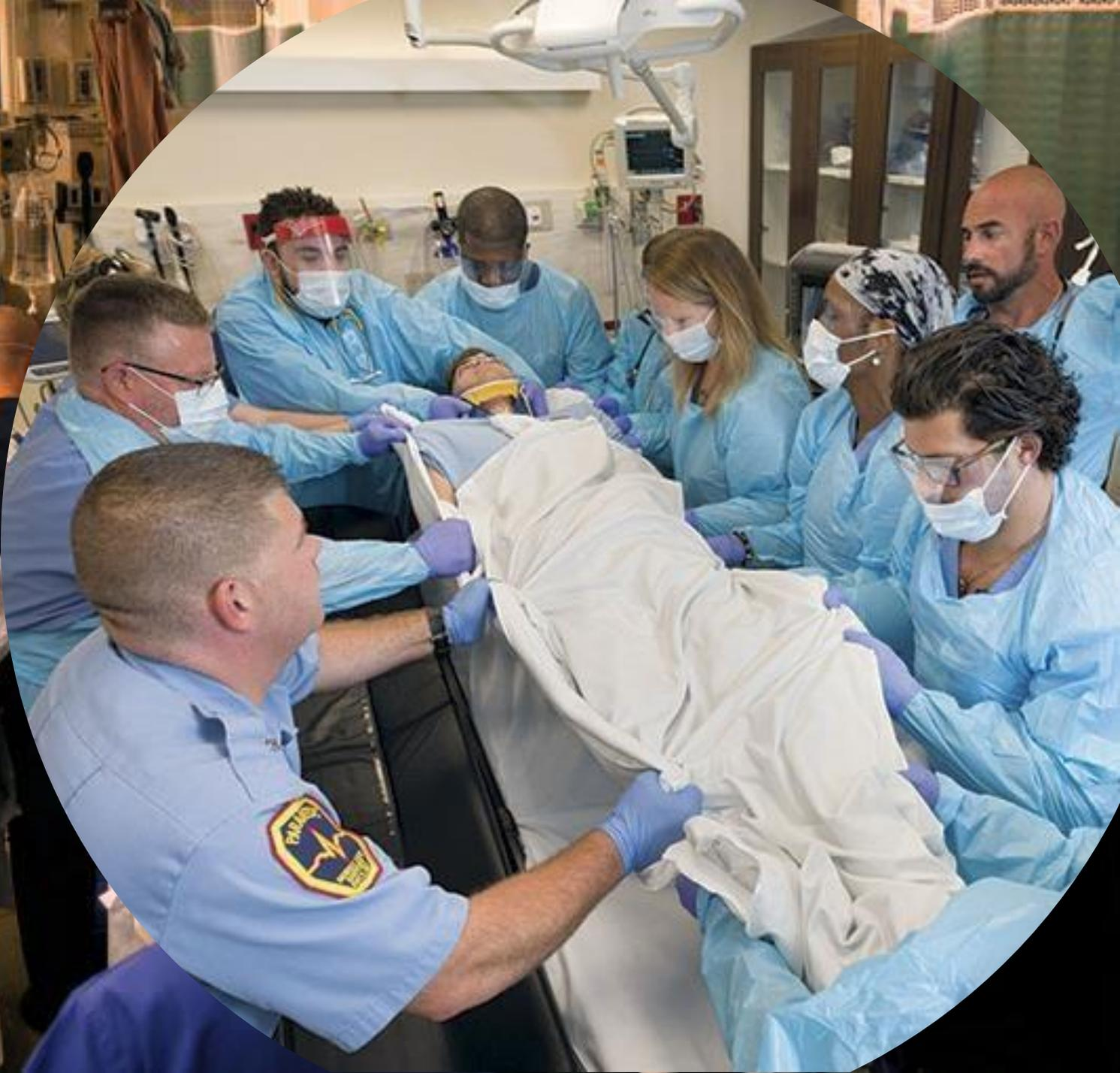

# BASIC SEQUENCE IN TRAUMA

- ABC's/Primary survey
- Initial management
- Secondary Survey
- Disposition





# PRIMARY SURVEY





# INITIAL ASSESSMENT / PRIMARY SURVEY

- Ac – Airway and c-spine
- B - Breathing
- C - Circulation
- D – Deficits (neurological)
- E - Expose
- ATLS continues to support prioritizing the rapid assessment and treatment of life- threatening airway and breathing problems ahead of circulation problems



# THREE RULES FOR THIS COURSE

- If a patient has problems or multiple injuries, first treat those which are life threatening
- The indicated treatment shouldn't be delayed because the diagnosis is not clear
- Detailed history and physical exam is not required prior to initializing treatment



# IDENTIFY THOSE PROBLEMS WHICH ARE MOST LIFE THREATENING

- **Loss of airway**
  - Expanding hematoma, bleeding, vomiting, foreign body
- **Loss of breathing**
  - Pneumothorax, Hemothorax, Lung Injuries
- **Loss of Circulation**
  - Bleeding, Heart Injuries, Arrhythmia
- **Expanding intracranial mass**



# AIRWAY

- Airway obstruction is one of the most common cause of death in a patient with trauma
- Airway management is the first step in trauma



# HEAD TILT/CHIN LIFT

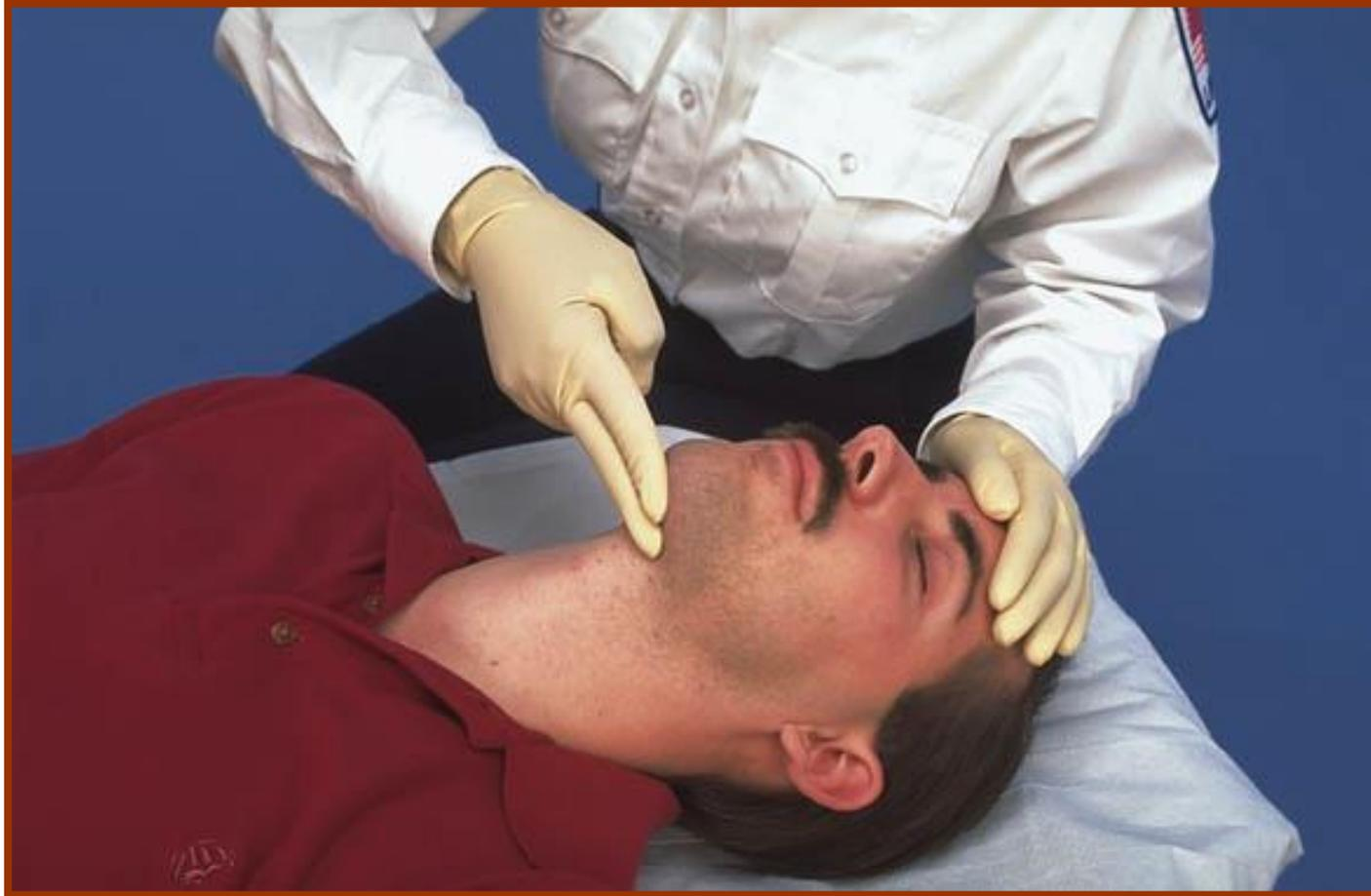

# MODIFIED JAW THRUST IN TRAUMA

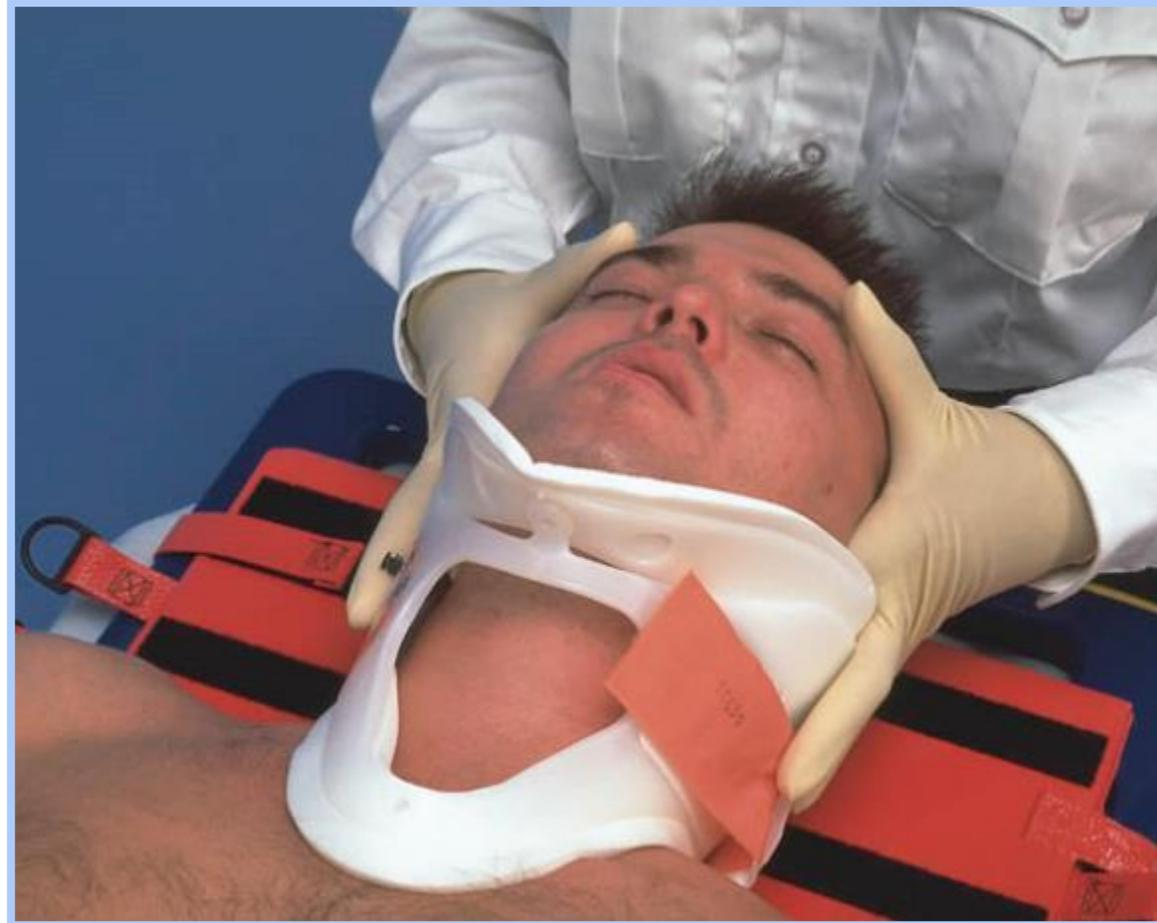

# JAW-THRUST MANEUVER

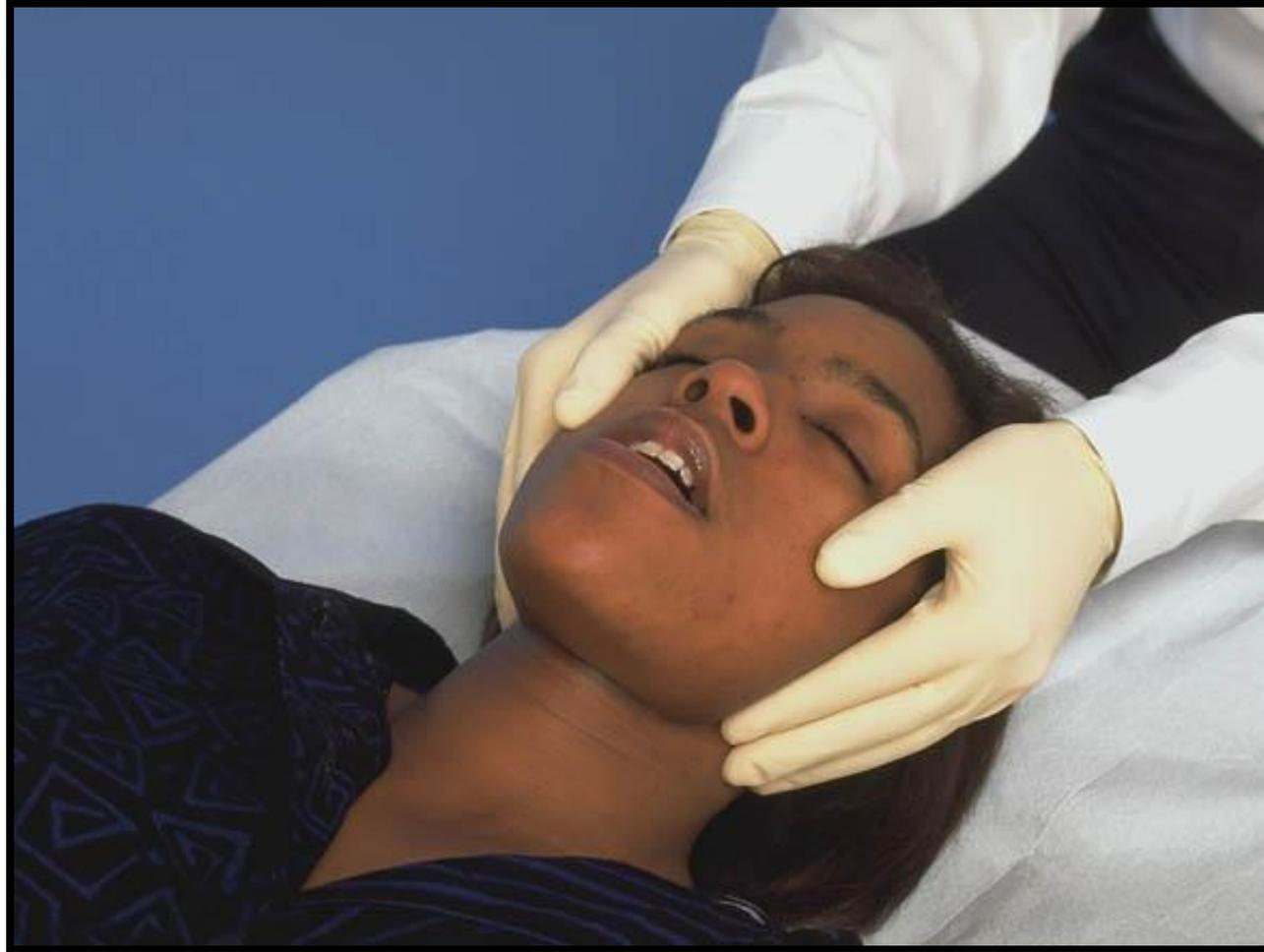

# DEFINITIVE AIRWAY MANAGEMENT

- AMS (GCS < 9)
- Protect against aspiration of vomit or blood
- Head trauma that needs hyperventilation
- Need of sedation or anesthesia to do diagnostic studies





# DEFINITIVE AIRWAY PROTECTION

- Major chest trauma
- Respiratory failure



# ENDOTRACHEAL INTUBATION ADVANTAGES

- Protect the airway against aspiration
- Facilitate the ventilation and oxygenation
- Provide a route for the administration of medications (NAVEL)
- Maintain the airway when there is edema or compression



# SURGICAL AIRWAY INDICATIONS

- Inability to do endotracheal intubation when a patient needs definitive airway



# DOPE: VENTILATION MALFUNCTION

- Displacement
- Obstruction
- Pneumothorax
- Equipment failure



# C

- c-spine lesions
  - immobilization



# NEXUS VS. CANADIAN RULES

## Nexus

- Paresthesias or weakness on extremities
- Unconscious
- Neck pain
- Neck crepitaney o deformity
- Altered mental status (intoxicated, etc)
- Neurological changes
- Distracting injuries

## Canadian Rules

- Mechanism
- Age  $\geq 65$  years  $< 16$  y/o



# B

- **Look, Listen, and Feel!**
  - How good are the respiratory efforts?
  - Paradoxical motion of chest?
  - Sucking wounds?
  - Distant breath sounds?
  - Palpable subcutaneous air?



# C

- What is the patient's color?
- Is the patient perfusing his head, his extremities?
- Are the jugular veins distended?
- What is the quality of the heart tones?
- Are the pulses bounding, thready?
- Is the skin cool and clammy?





# D

- What is the Glasgow Coma Scale?
- Is there reason to suspect a brain injury?
- Is the patient attending to his environment?
- Is he responding appropriately?
- Is he intoxicated?



# E

- Make sure the patient is completely exposed
- Re-check vital signs
- Re-examine from head to foot
- Nasogastric tube? Foley catheter?
- What films are needed? What additional tests should be done?



# SECONDARY SURVEY

- History and mechanism
- AMPLE





# SHOCK

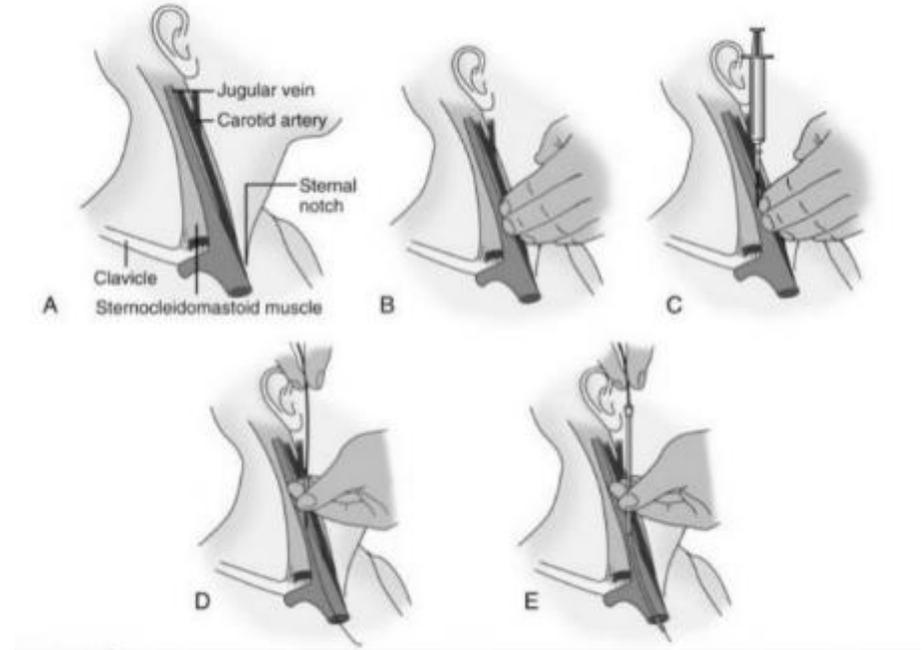

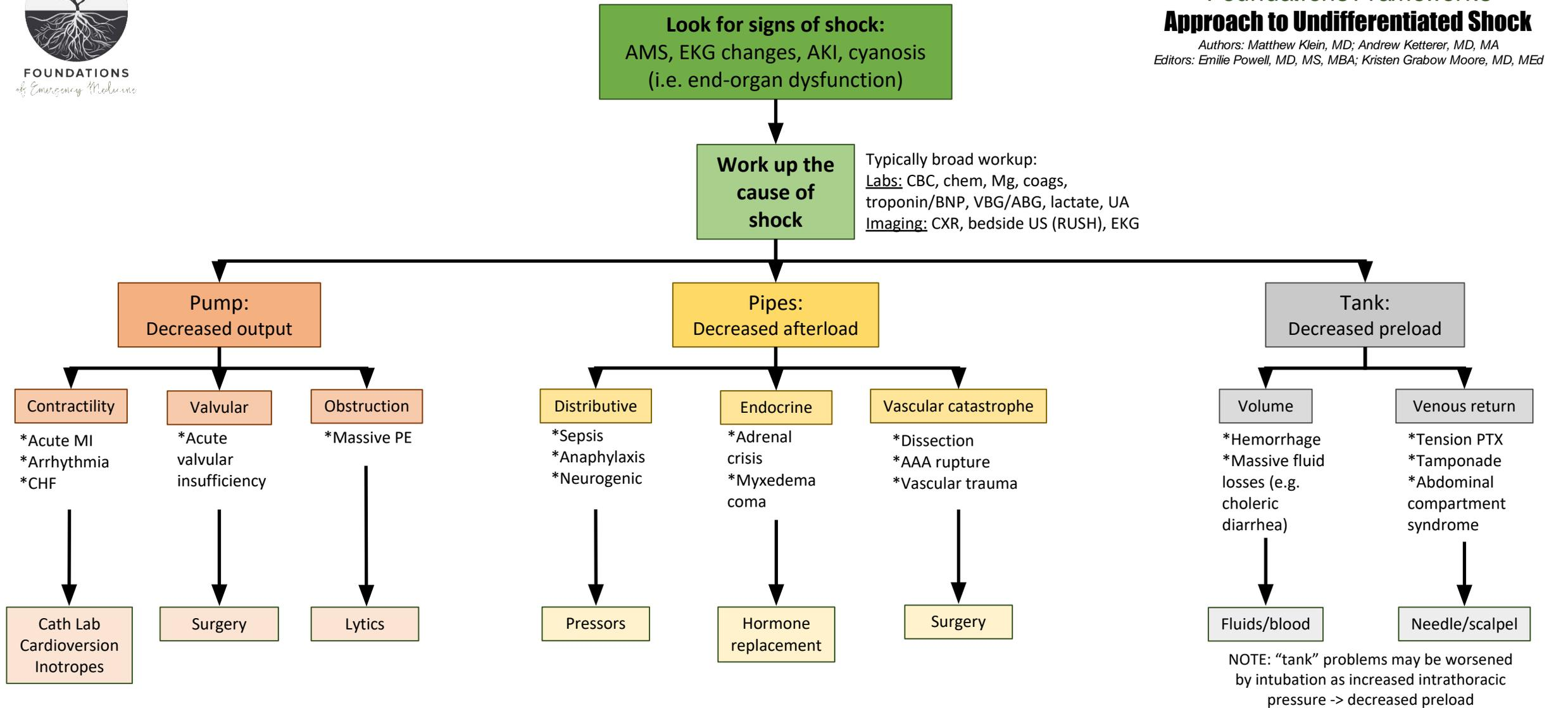

Most shock states are preload-dependent to some degree, so fluid resuscitation is a key first step in nearly all types. Pressors and inotropes should be targeted therapies – pressors for diminished afterload (distributive shock) and inotropes for diminished cardiac squeeze.

# SHOCK

- During the early management of the injured patient, shock is identified by evidence of end-organ hypoperfusion present on physical examination.
- Later, simple adjunctive measures can be added to improve the precision of the diagnosis.
- The classification of shock based on easily measured physiologic variables is attractive.



# Signs and symptoms of hemorrhage by class

PARAMETER	CLASS I	CLASS II (MILD)	CLASS III (MODERATE)	CLASS IV (SEVERE)
Approximate blood loss	<15%	15–30%	31–40%	>40%
Heart rate	↔	↔/↑	↑	↑/↑↑
Blood pressure	↔	↔	↔/↓	↓
Pulse pressure	↔	↓	↓	↓
Respiratory rate	↔	↔	↔/↑	↑
Urine output	↔	↔	↓	↓↓
Glasgow Coma Scale score	↔	↔	↓	↓
Base deficit <sup>a</sup>	0 to –2 mEq/L	–2 to –6 mEq/L	–6 to –10 mEq/L	–10 mEq/L or less
Need for blood products	Monitor	Possible	Yes	Massive Transfusion Protocol

<sup>a</sup> Base excess is the quantity of base ( $\text{HCO}_3^-$ , in mEq/L) that is above or below the normal range in the body. A negative number is called a base deficit and indicates metabolic acidosis.



# SHOCK

- The initial resuscitation with crystalloid fluid still begins with a 1-liter bolus of warmed isotonic fluid.
- Large volume fluid resuscitation is not a substitute for prompt control of hemorrhage. Infusion of more than 1.5 liters of crystalloid fluid has been associated with increased mortality.





# SHOCK

- Though direct pressure is the first measure instituted to control external hemorrhage in civilian trauma, military experience supports the judicious use of tourniquets placed above the area of injury in uncontrolled hemorrhage.
- Massive transfusion is defined as the transfusion of more than 10 units of blood in 24 hours or more than four units in one hour.



# SHOCK

- Early resuscitation with blood and blood products in low ratios is recommended in patients with evidence of Class III and IV hemorrhage.
- Patients with severe shock resulting from trauma can present with or develop coagulopathy from blood loss, dilution from large volume crystalloid fluid resuscitation, or hypothermia.



# SHOCK

- A large prospective study demonstrated decreased mortality when tranexamic acid (TXA) is given within three hours of injury. When a 1 g dose is given in the prehospital setting, a repeat dose is administered in the emergency department.
- Early monitoring of coagulation and replacement of clotting factors can minimize transfusion needs, which is particularly important in patients who are taking anticoagulant medications.



# VASCULAR ACCESS

- Peripheral veins
- Central veins
  - Subclavian or internal jugular
  - Femoral



# VASCULAR ACCESS

- Intraosseous access
- Cut down
- Intraperitoneal



# MONITORING SHOCK

- AMS
- Pulse, BP, respiration
- Urinary output (1 mL/kg/hr or 30 cc/hr in adults)
- Capillary refill, skin perfusion
- CVP
- Laboratories





# HEAD TRAUMA

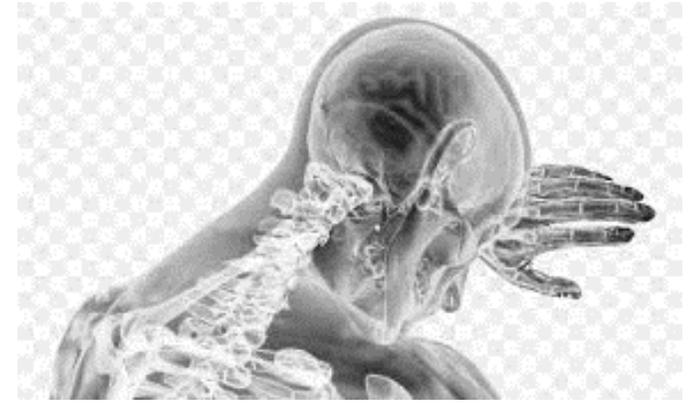

- 58-year-old male fell from a roof in a small rural town
- Initial GCS score = 12
- On admission after 2-hour transfer, GCS score is 6





# HEAD TRAUMA

- Elderly patients suffering ground-level falls are an increasing trauma patient demographic. Many of these patients are treated with anticoagulation, and the use of these medications should be relayed to consulting neurosurgeons.
- The new Glasgow Coma Scale (GCS) is introduced in the 10th edition. This version of the GCS stresses reporting the numerical components of the score and adds a new designation, NT (not testable), to be used when a component of the score cannot be assessed.



# HEAD TRAUMA

- The early management of the brain-injured patient have been included in the new edition of the ATLS course. These guidelines include:
  - Avoiding prolonged hyperventilation with PCO<sub>2</sub> <25 mm Hg;
  - Maintaining systolic blood pressure >100 mm Hg for patients 50–69 years and >110 mm Hg or higher for patients ages 15–49 or older than 70 years old to decrease mortality and improve outcomes;
  - Diprivan (Propofol) is recommended for the control of increased intracranial pressure but not for improvement of six-month outcomes;
  - Barbiturates are not recommended to induce burst suppression measured by electroencephalogram to prevent the development of intracranial hypertension;
  - Prophylactic use of phenytoin or valproate is not recommended for preventing late posttraumatic seizures. Phenytoin is recommended to decrease the incidence of early posttraumatic seizures (within seven days of injury).



# QUICK NEUROLOGICAL EXAM

- Level of consciousness
- Pupil reactivity
- Movement of extremities
- Glasgow Coma Score



# GLASGOW COMA SCORE

## Eye Opening

Spontaneous	- 4
To voice	- 3
To pain	- 2
Closed	- 1

## Verbal Response

AAOx3	- 5
Confused	- 4
Inappropriate	- 3
Incomprehensible	- 2
None	- 1

## Motor Response

Spontaneous	-6
Localize pain	-5
Pain withdrawal	-4
Flexion	-3
Extension	-2
No movement	-1



# GLASGOW COMA SCALE

Dead	- 3
Coma	< 6
Severe	< 8
Moderate	- 9 to 12
Mild	- 13 to 14
Normal	- 15



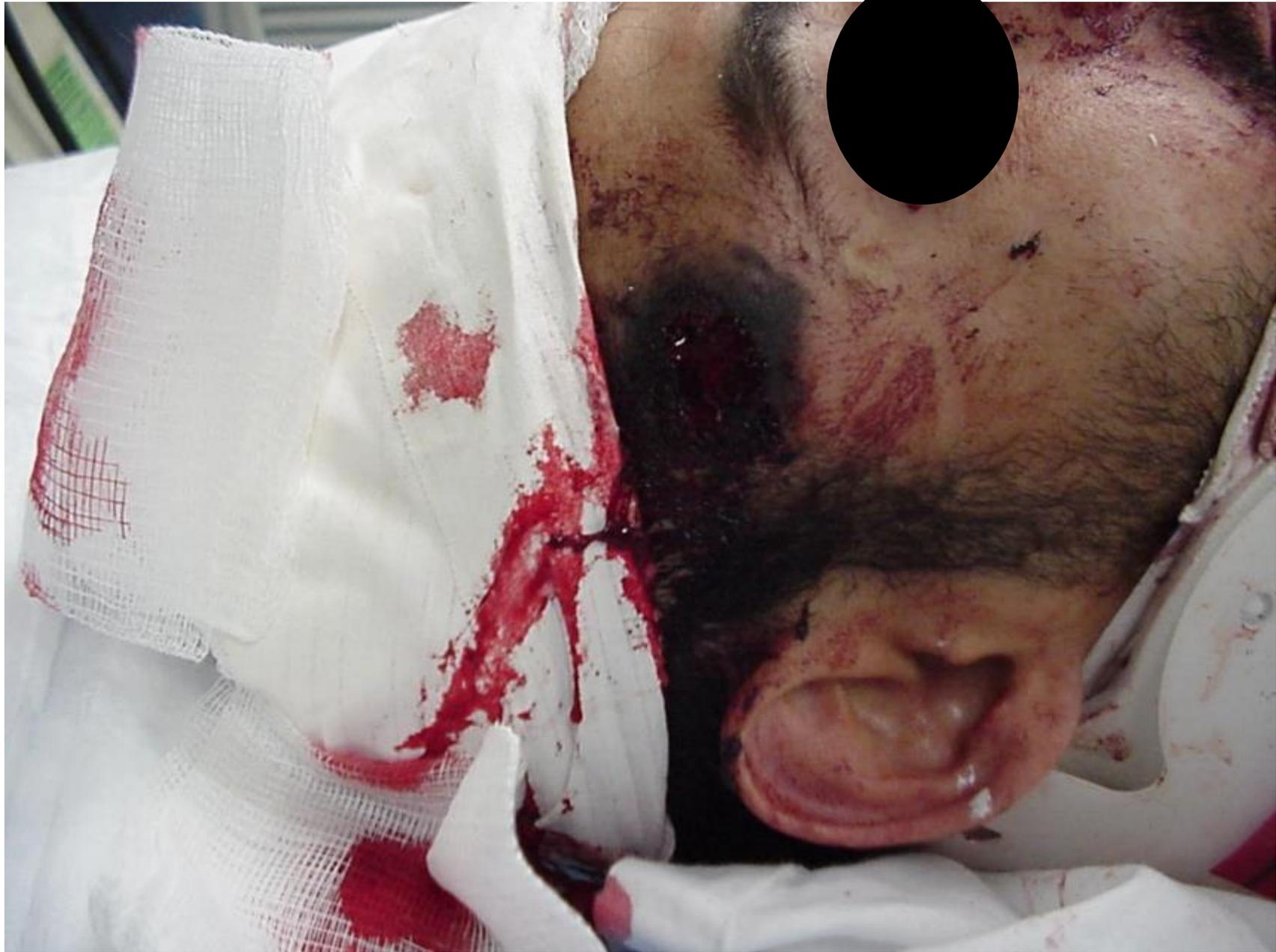

# SCALP LACERATIONS

- Fast suturing to prevent shock, hemorrhage
- May need ligation of vessels
- Shaving of hair is not necessary



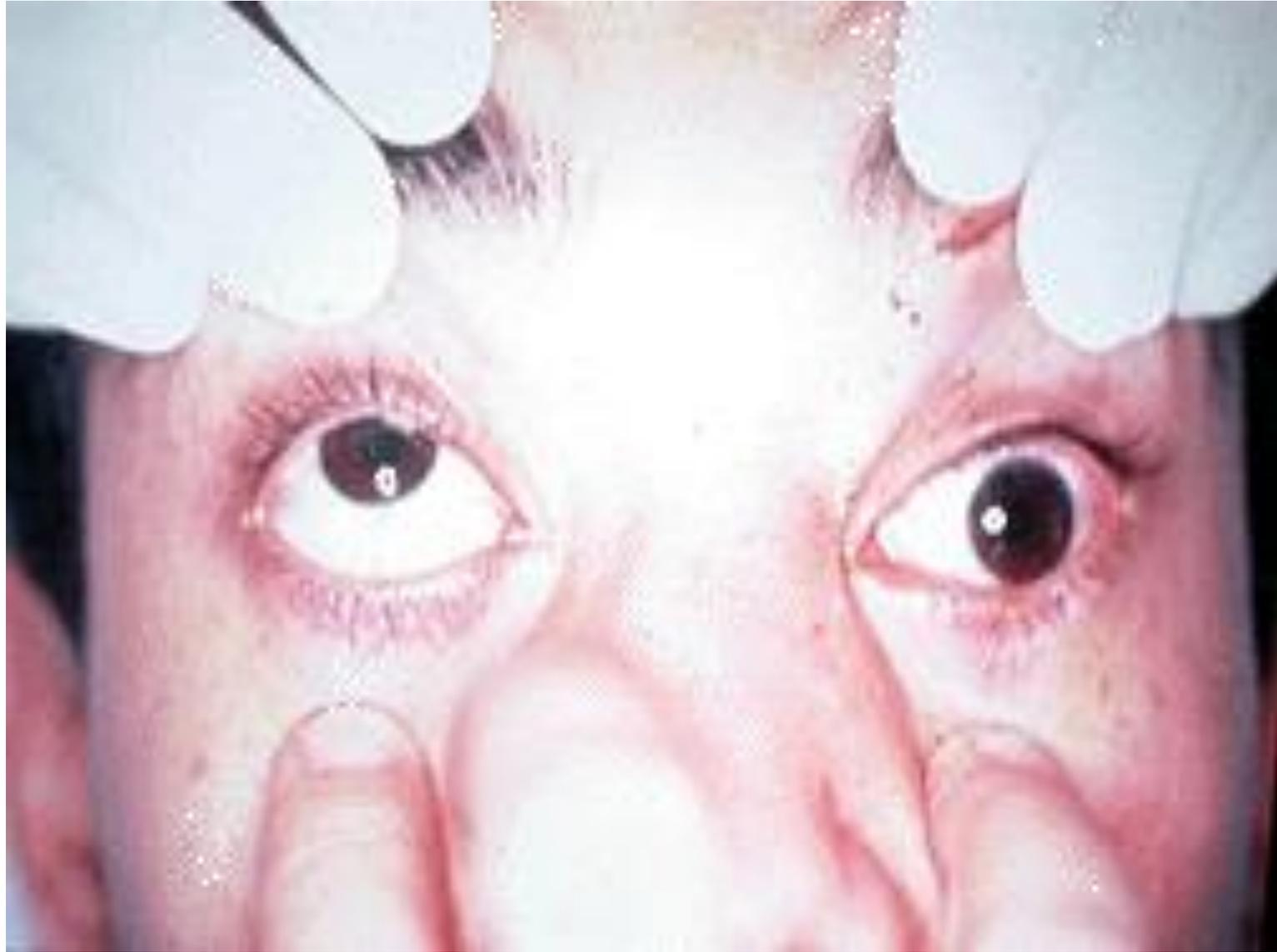



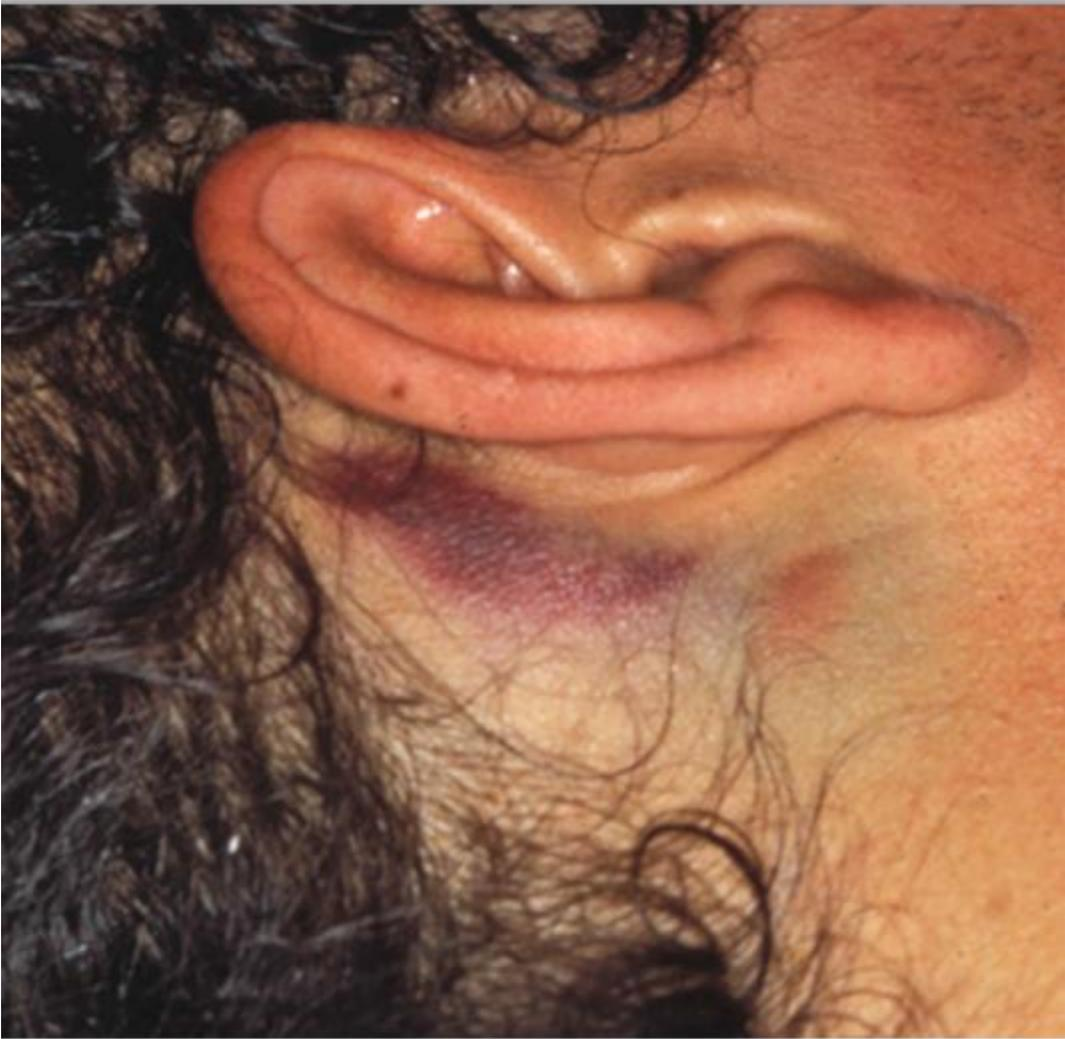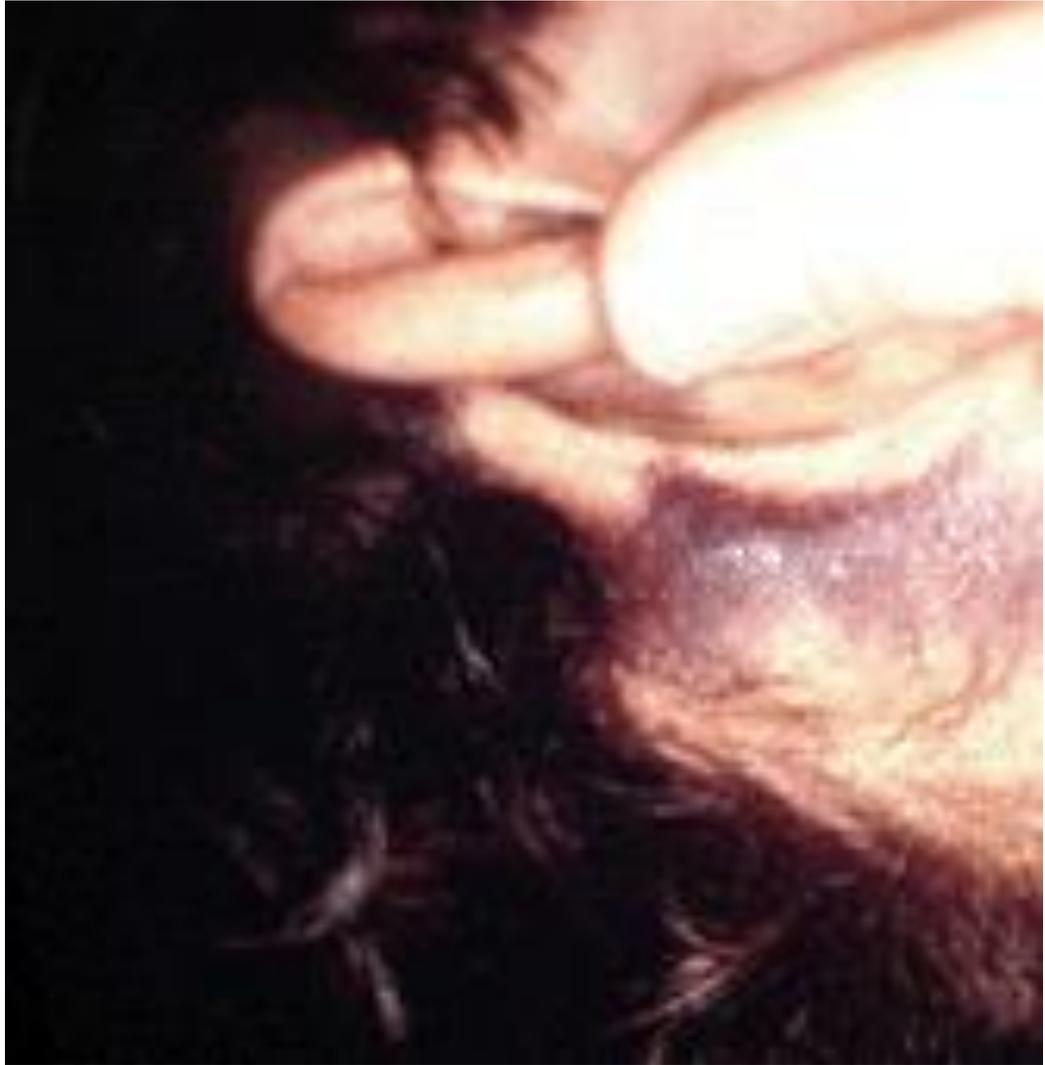

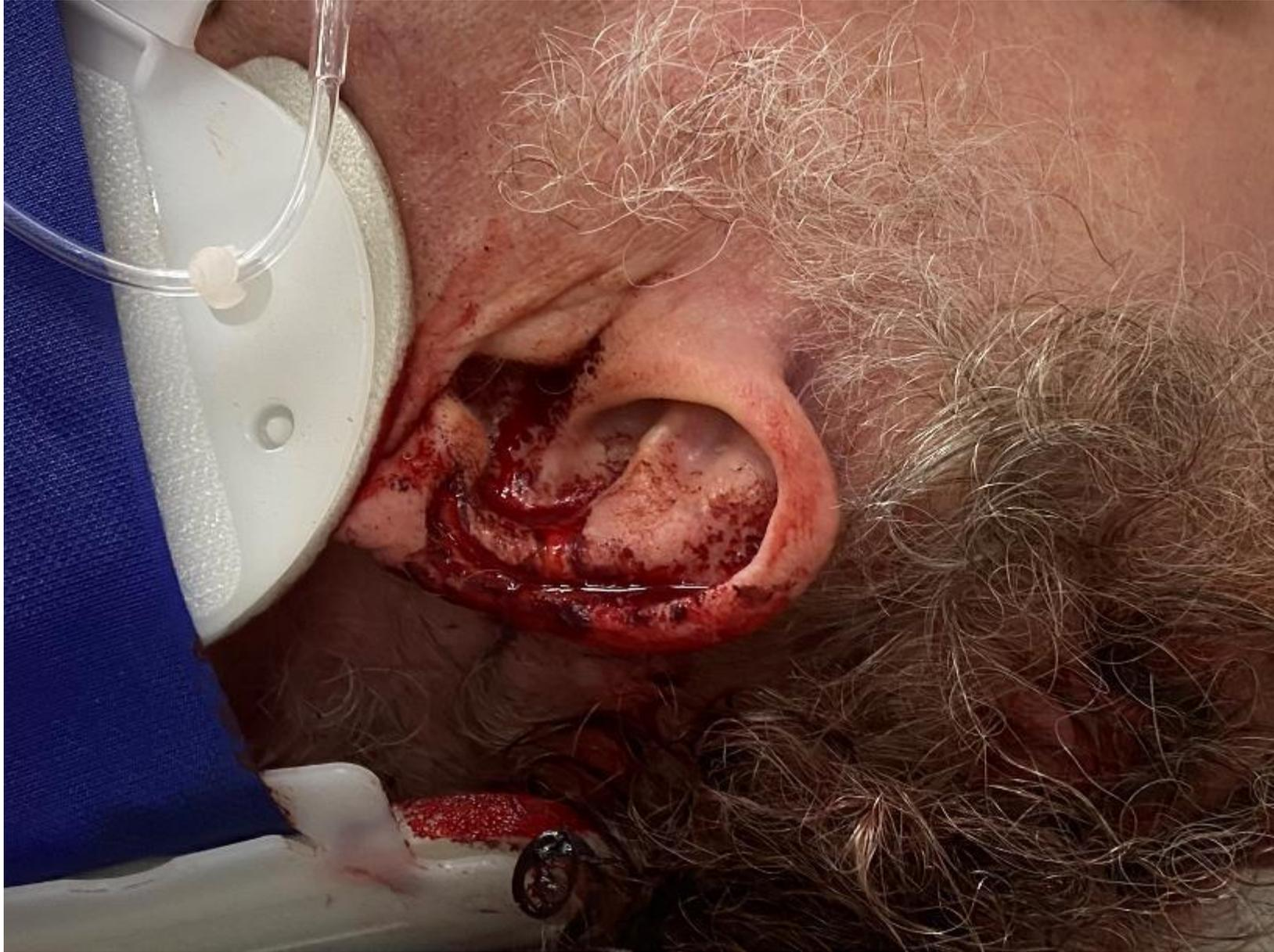

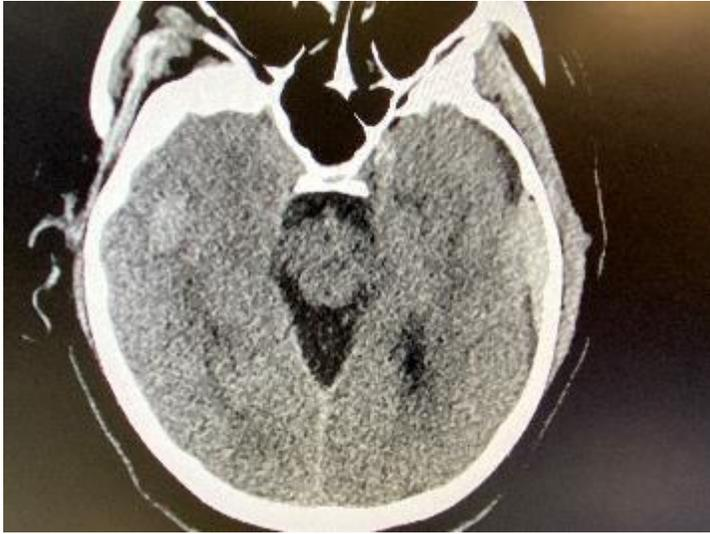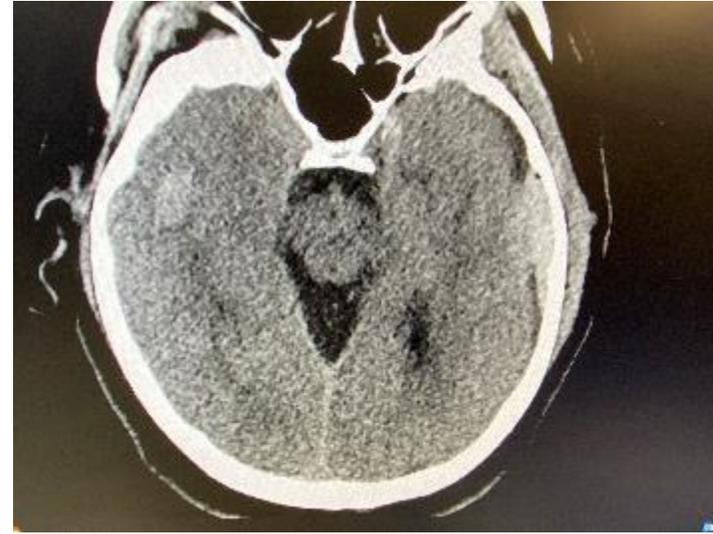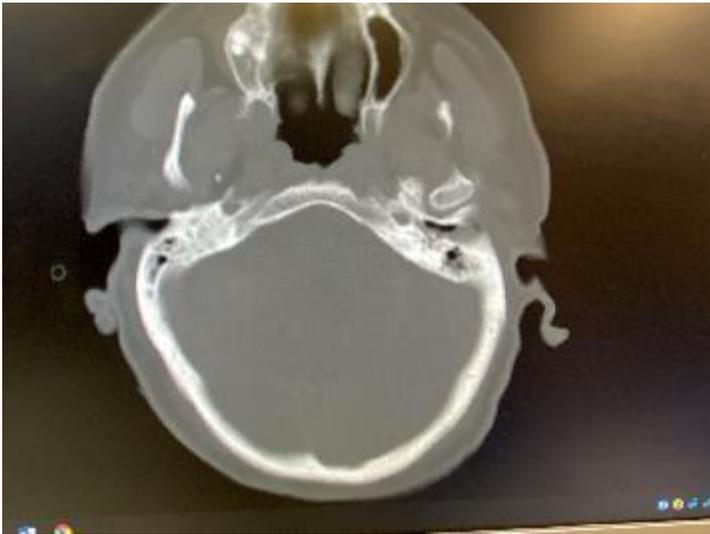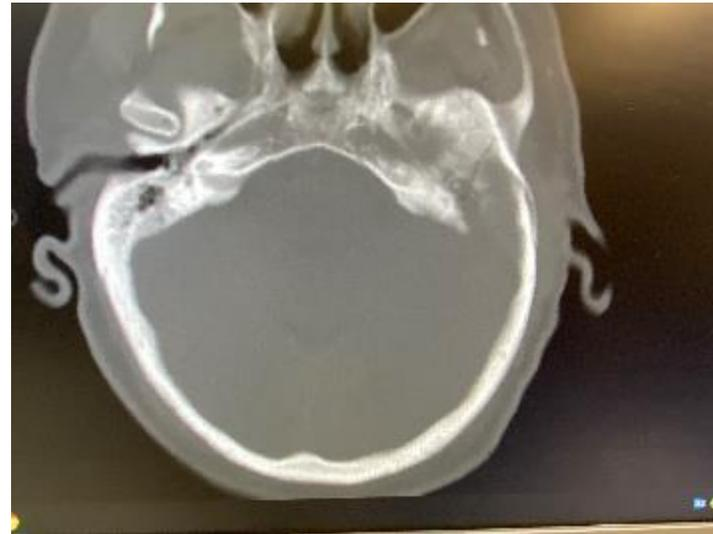

# SYMPTOMS OF CONCUSSION

Define “LOC”

Headache

Dizziness

Nausea or vomiting

Neurologic complaints



# CAT SCAN

## Indications:

LOC

Mental status changes

Severe headache

Vomiting

Neurologic deterioration

Open injuries

Basilar skull fracture sign

**MECHANISM!!!!!!!!!!**



# INTRACRANIAL HEMATOMA

Define lesion

Surgical or non-surgical lesion

Neurosurgical consultation

Can be associated to DAI or cerebral edema



# SUBARACHNOID HEMORRHAGE

Blood in subarachnoid space

Poor prognosis if intracerebral source

Consider looking for source if small



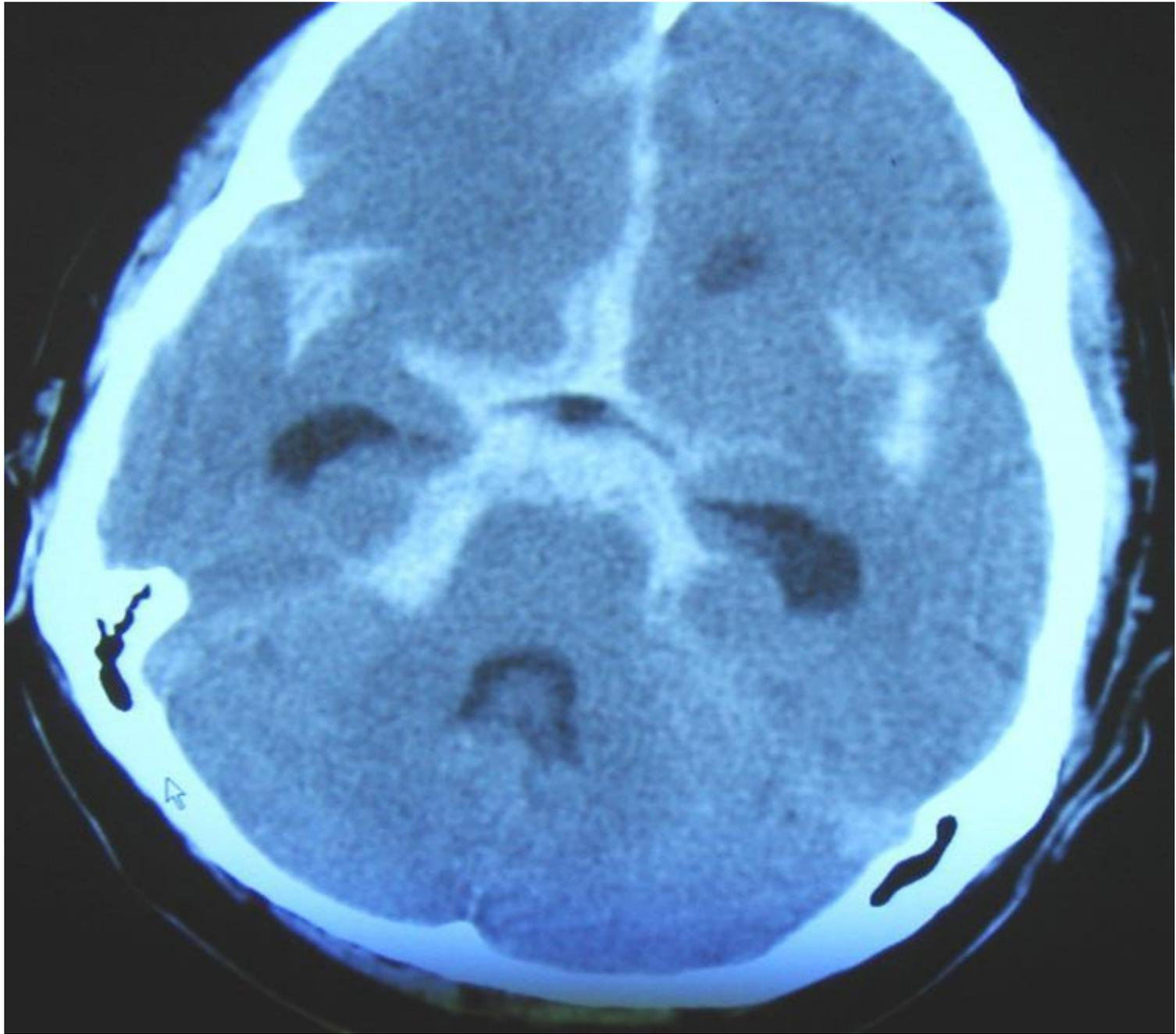



# EPIDURAL HEMATOMA

Least Common

Middle meningeal artery laceration

Biconvex shape

Classic presentation ( 20% )

Brief LOC

Transient lucid interval

Deterioration thru time



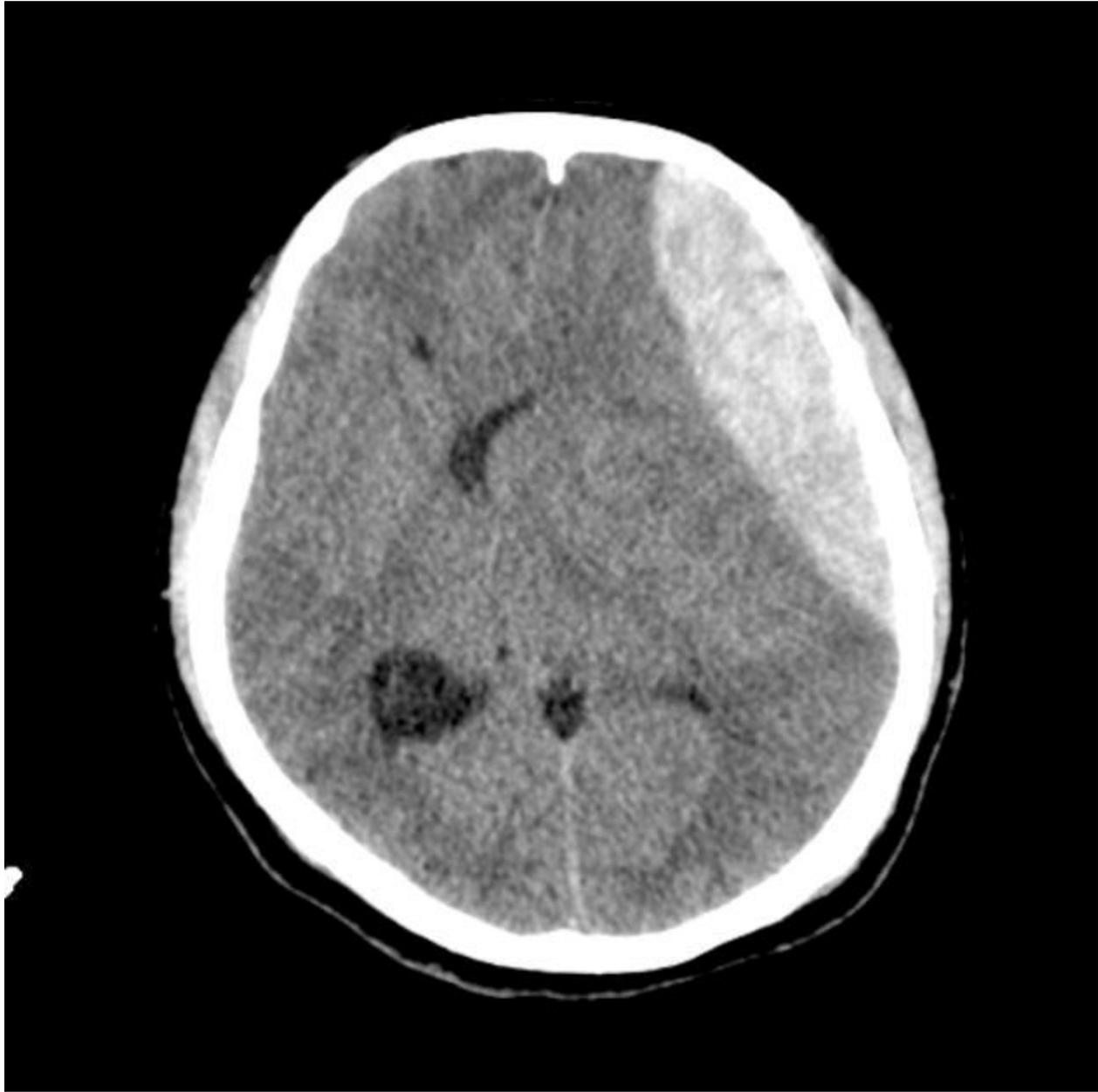

# SUBDURAL HEMATOMA

High mortality ( 40 a 60% )

Cerebral damage

Venous bleed

Predispositions

ETOH

Age

Underlying disease

Treatment is craniotomy



# SUBDURAL HEMATOMA

## Presentation

Acute *vs.* Sub-acute *vs.* Chronic

Brain damage

Crescent shape

Urgency of evacuation

Prognosis depends on pre-op morbidity



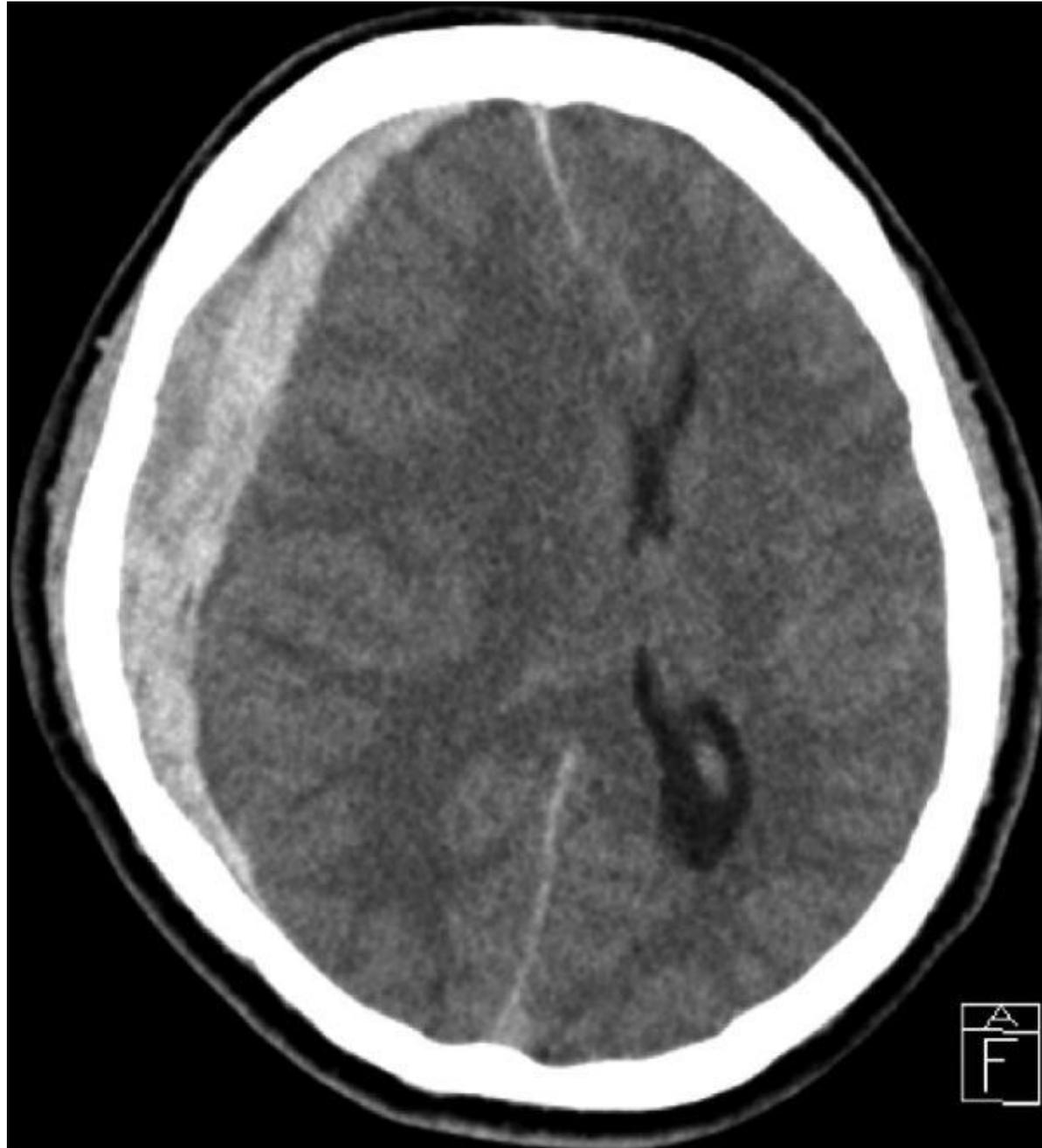

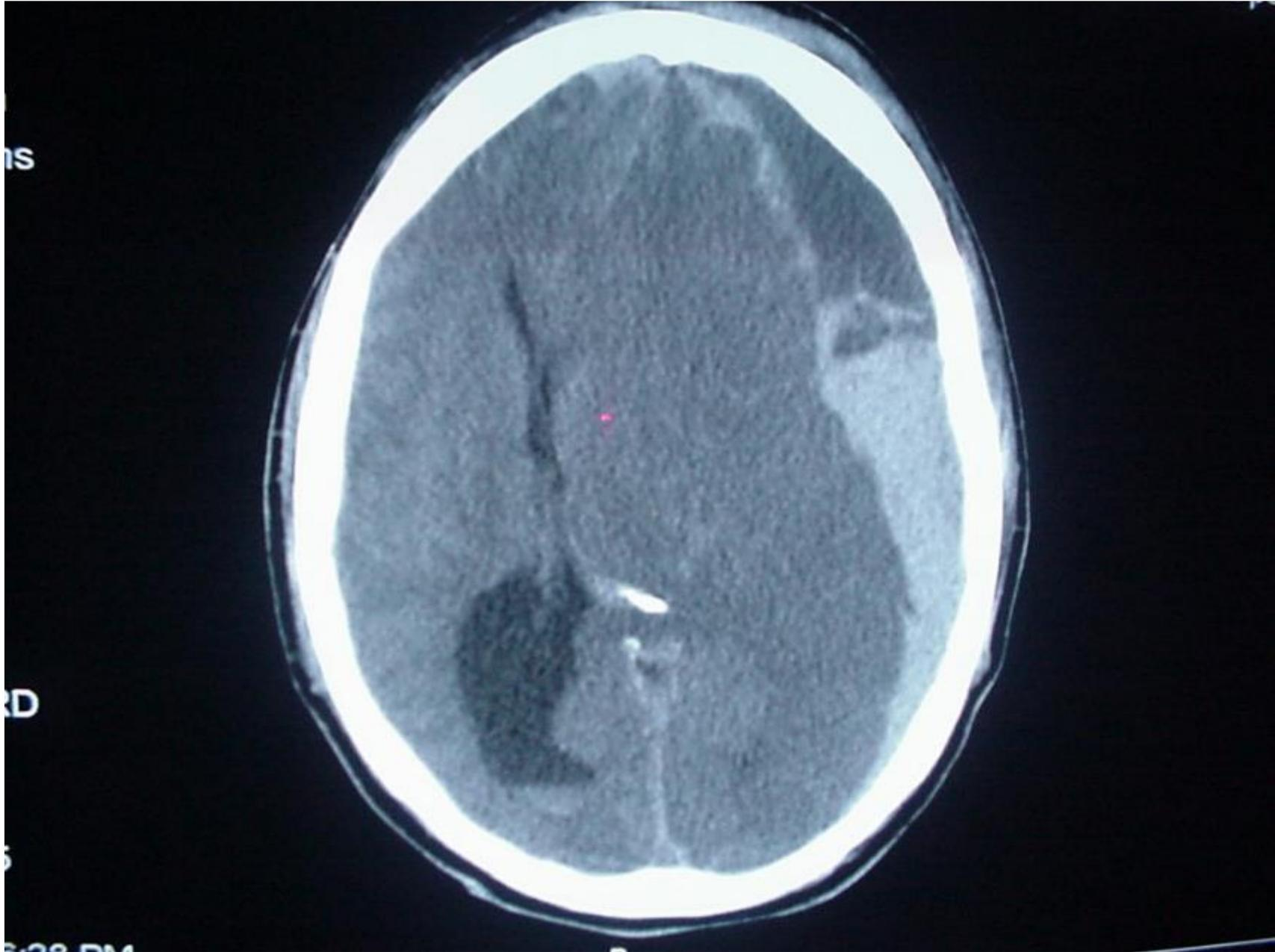

ns

RD

S

6:28 PM



# DIFFUSE AXONAL INJURY

Shearing injury to neurons

Reticular activating system

Deep coma

*Edema or normal CT*

Poor prognosis



# TREATMENT

Early Head CT

Neurosurgical consultation early

Osmotic diuretics ( mannitol )

Hypertonic

Elevate head of bed

Hyperventilation?

Ventriculostomy?

Anticonvulsant

ICP monitoring





# HEAD TRAUMA SUMMARY

Primary survey AcBCDE

Treat shock

Level of consciousness and GCS part of “D”

Early Head CT

Operative lesion

Neurosurgical consultation

Prognostic considerations



# FACIAL TRAUMA

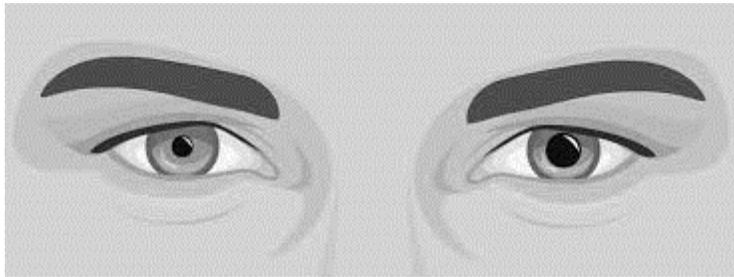

# MORTALITY

- Acute
  - Airway compromise
  - Bleeding
  - C-Spine injury
  - Head injury
- Delayed
  - Meningitis
  - Oropharyngeal infections



# ACBCDE'S

Oxygen

Patient position

Suction

Orotracheal intubation with RSI

C-Spine immobilization

Surgical airway



# BLEEDING

- Airway bleeding
- Universal precautions
- Compression
- No blind clamping
- Nasal tamponade
- OR exploration
- ***Shock*** usually not from facial injuries



# AIRWAY COMPROMISE

- Blood
- Vomit
- Tissue swelling
- Teeth
- Foreign bodies
- Tongue or retropharyngeal displacement
- Fractures



# FACIAL FRACTURES

- Multiple fractures are common
- Most fractures are of circular force
- LeFort fractures may have other fractures
- Mandible is a “ring”



# FACIAL FRACTURE CLASSIFICATIONS

- **Majors :**
  - LeFort I,II&III
  - Mandible





Le Fort III

Le Fort II

Le Fort I

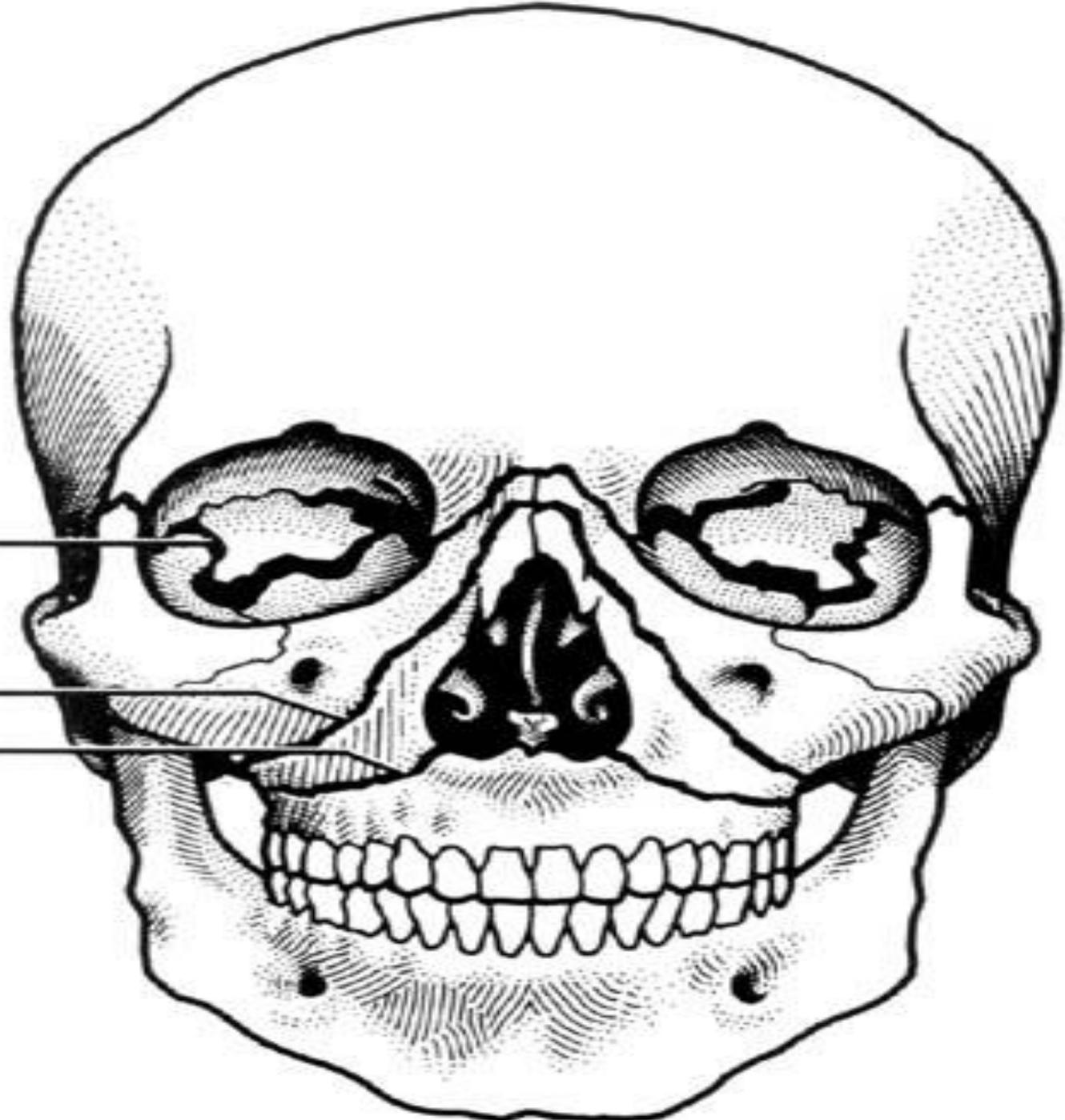

# FACIAL FRACTURES CLASSIFICATIONS

- **Minors:**

- Nasal
- Sinus
- Zygomatic
- Orbital floor
- Antral wall
- Alveolar border



# LEFORT FRACTURES

- Pull maxillary teeth:
  - If the maxilla only moves: LeFort I
  - If the maxilla and the nose base move: LeFort II
  - If all the face moves: LeFort III



# LEFORT I - NASOMAXILLARY

- Definition: horizontal fracture from the maxilla to the orbital floor
- Signs and symptoms:
  - Maxillary crepitus
  - Trismus
  - Ecchymosis about the mouth
  - Epistaxis B/L
  - Malocclusion
  - Maxillary movement
- Treatment: closed reduction or ORIF plus antibiotics



# LEFORT II - PYRAMIDAL

- **Definition**
  - Mid-face sub-zygomatic fracture, pyramidal fragment separated from the skull and lateral aspect of the face
- **Symptoms and signs:**
  - Mid-face crepitus and deformity
  - Malocclusion
  - Epistaxis bilateral
  - Infraorbital paresthesia
  - Ecchymosis: mouth, periorbital, subconjunctival
- **Treatment: ORIF, Antibiotics, Edema reduction**



# LEFORT III - CRANIO-FACIAL DISSOCIATION

- **Definition:**
  - Suprazygomatic B/L fracture, Floating mid-face
- **Symptoms and signs**
  - Facial deformity
  - Malocclusion
  - Lateral orbital wall deformity & pupil position
  - Infraorbital paresthesia
  - Ecchymosis: periorbital, subconjunctival
  - Epistaxis bilateral
- **Treatment:**
  - ORIF, Antibiotics, Edema reduction



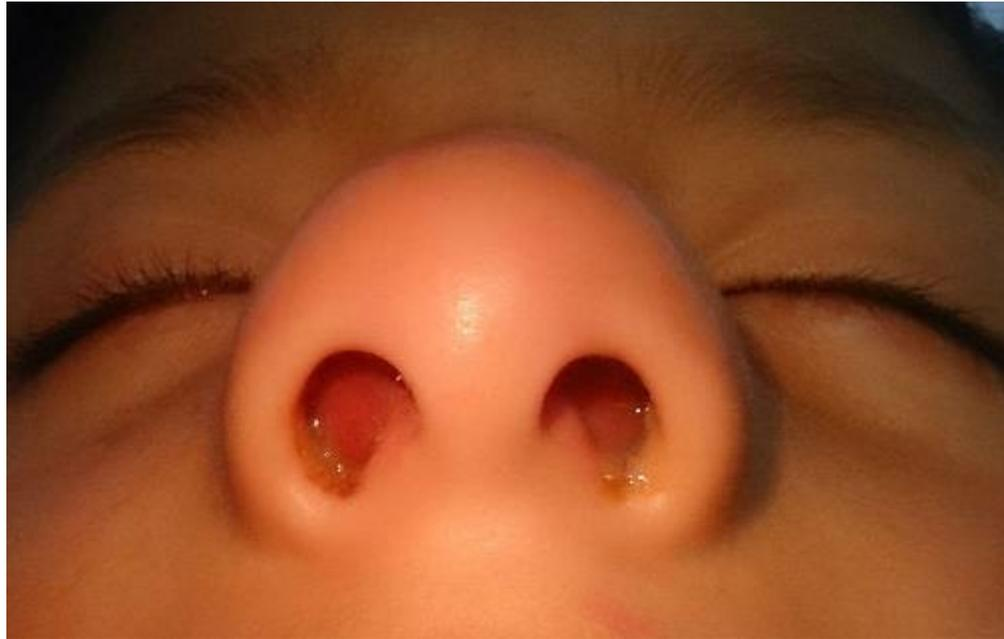

**Facial Trauma**

**Name the complication.**

**What is the treatment?**

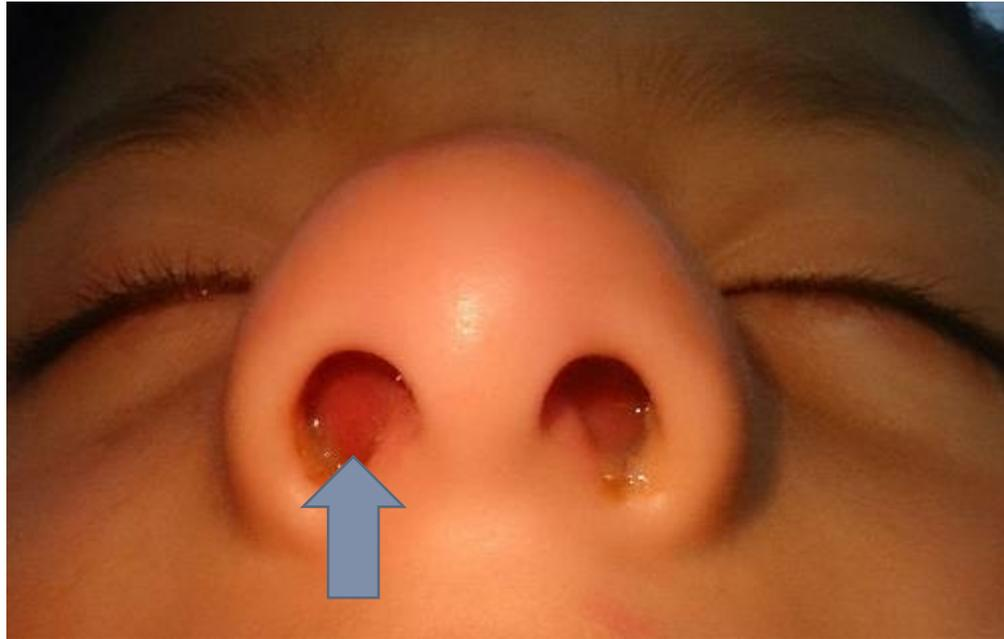

**Facial Trauma**

**Nasal Septal  
Hematoma**

**Requires  
I&D**





**WHAT AREAS OF THE FACE ARE MOBILE  
WITH THE FOLLOWING FRACTURE PATTERNS?**

**Le Fort I**

**Le Fort II**

**Le Fort III**



**WHAT AREAS OF THE FACE ARE MOBILE WITH THE FOLLOWING FRACTURE PATTERNS?**

**Le Fort I -> Palate**

**Le Fort II -> Palate + Nose**

**Le Fort III -> Entire Face**



# Le Fort Fractures

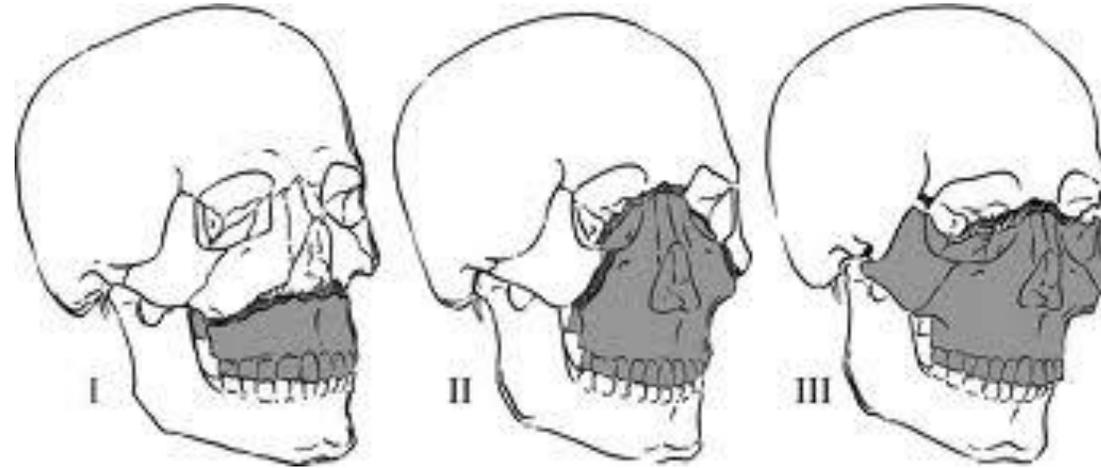

**I -> Fx below Nose -> Palate Mobile**

**II -> Fx Inferior Orbits -> Palate + Nose Mobile**

**III -> Fx Zygomatic Arch -> Entire Face Mobile**



# MANDIBULAR FRACTURES

- Can cause airway compromise
- 50% are multiple fractures
- Condyle Fx ~ external ear canal & C1
- High infection rate if intra-oral mucosa violated
  - Malocclusion
  - Trismus or decreased movement
  - Dental abnormalities
  - Ecchymosis of the floor of the mouth
  - Palpable deformity
- Temporary fixation, ± Antibiotics



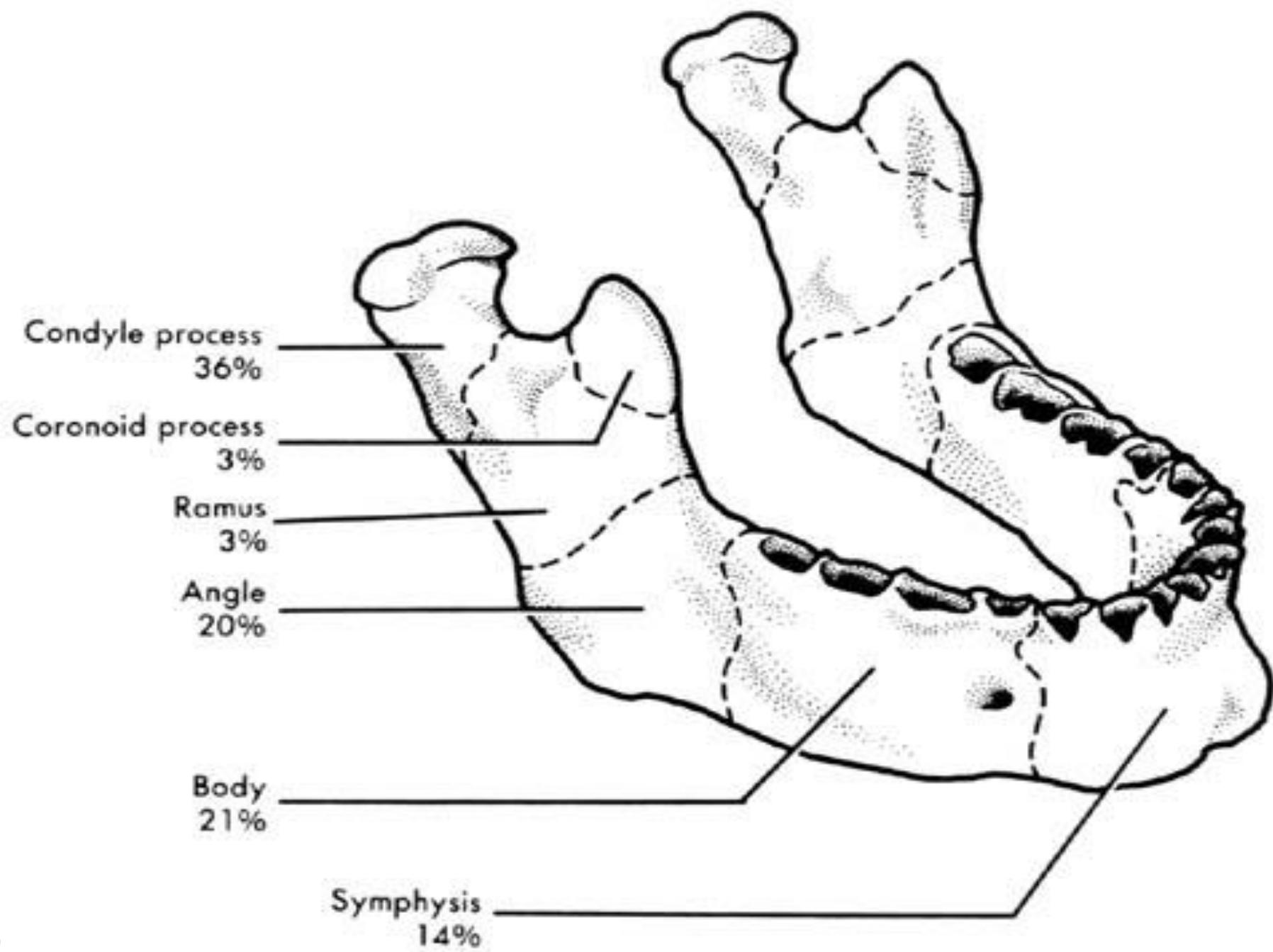

# NASAL FRACTURE

- Clinical diagnosis
- Delayed treatment
- Antibiotics are not necessary
- Rhinorrhea
- Epistaxis
- Septal Hematoma



# SUPRAORBITAL FRACTURE

- Frontal bone fracture
  - High incidence of intracranial injury
  - Glabellar deformity
  - Posterior fracture indicates dura violation
  - Outer vs. inner table fractures
- Ethmoid fracture
  - Nasal trauma
  - Associated with disruption of the cribriforme plate
  - CSF leak
  - Medial canthus disruption must be repaired



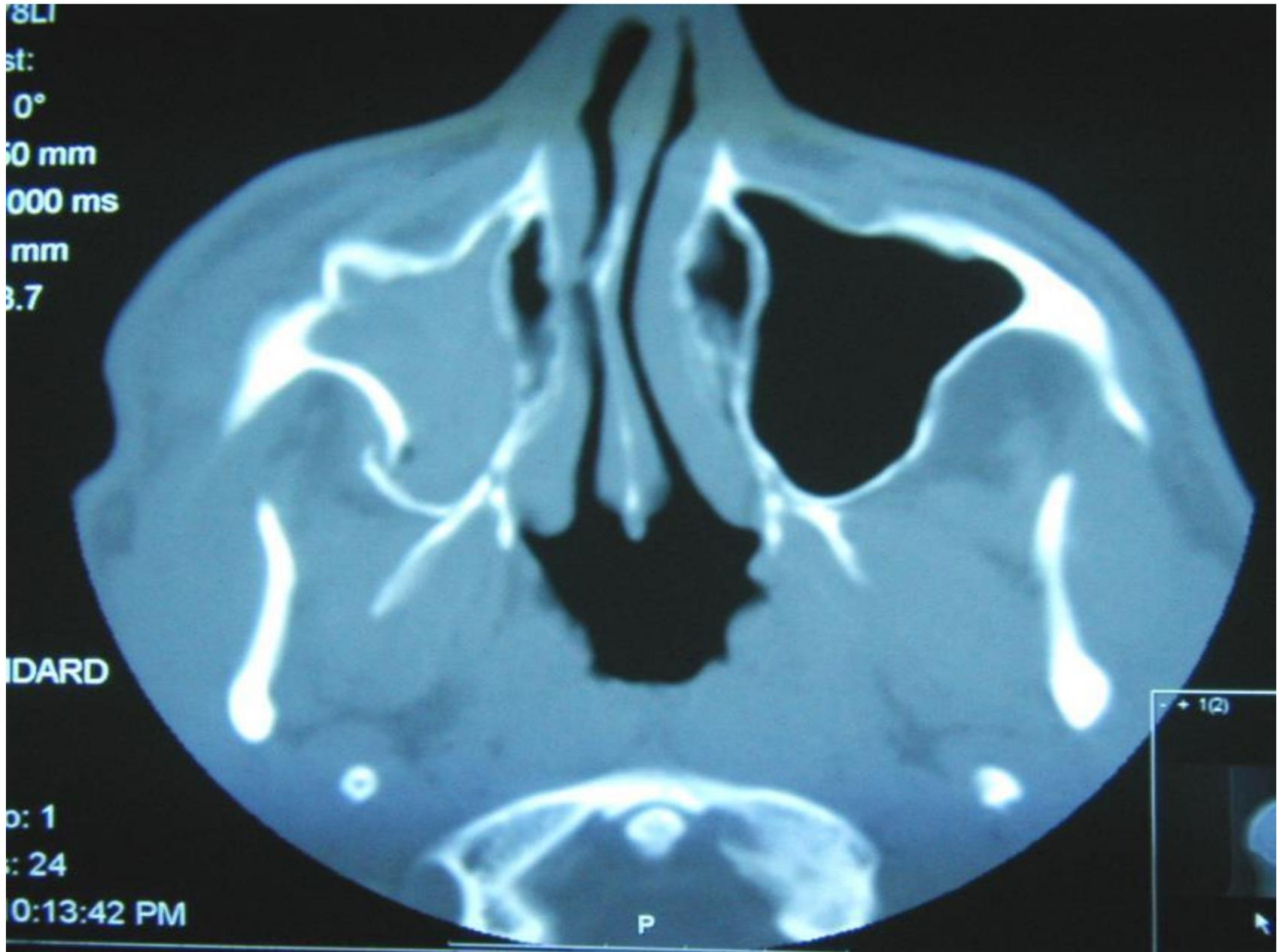



# ORBITAL FRACTURES

- Associated with other fractures
- Inferior & medial walls are weakest (90%) SO, IR
- Lateral wall (10%) MR
- Ocular exam
  - Globe integrity
  - Visual acuity and fields
  - EOM
  - Anterior chamber
  - Fundus
  - Florescence



# ORBITAL FRACTURES

- Diplopia
- Endophthalmus
- Restricted EOM
- Infraorbital anesthesia
- Opacification of maxillary sinus on X-ray
- CT of orbits
- Treatment depends on entrapment



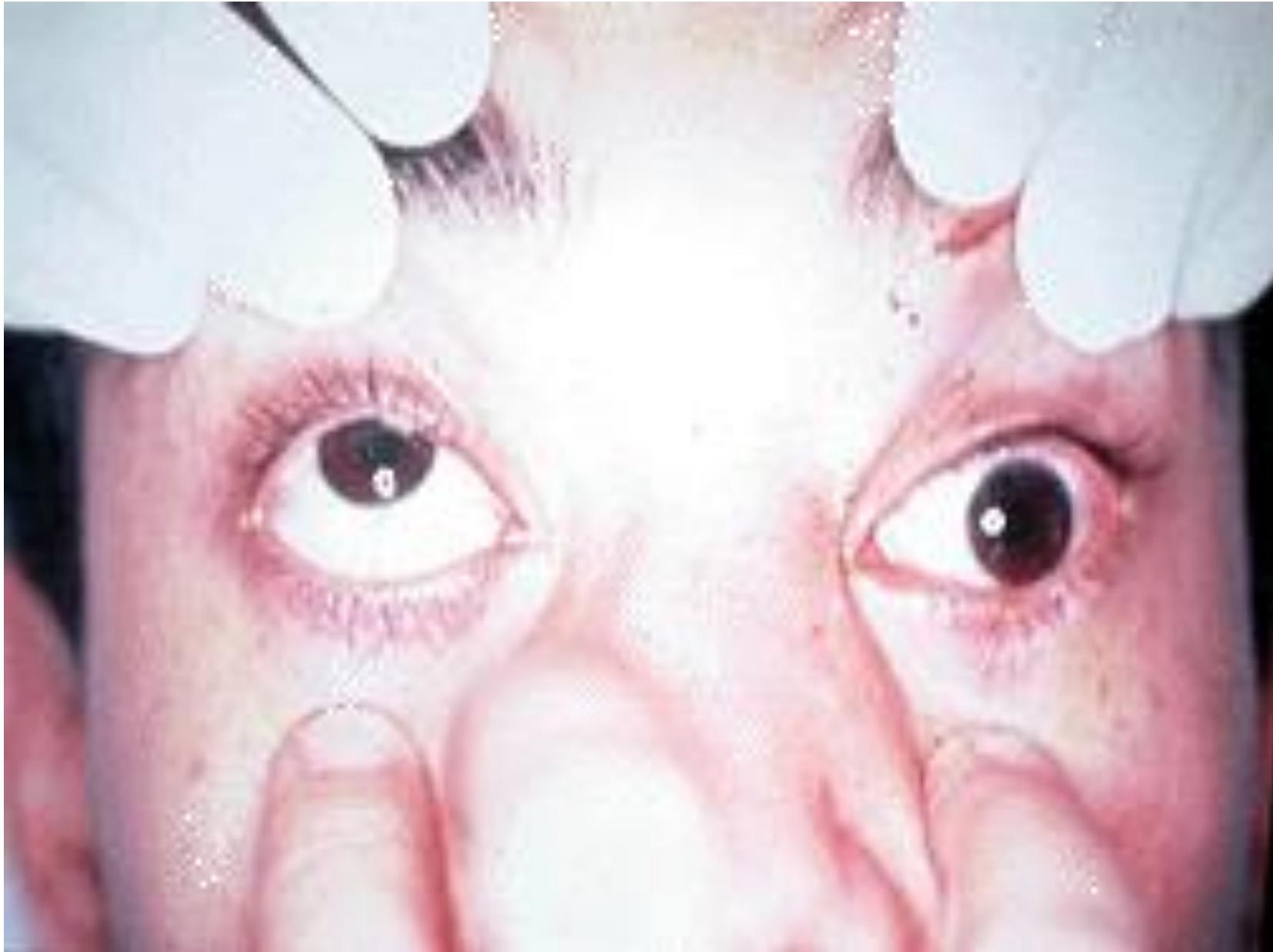

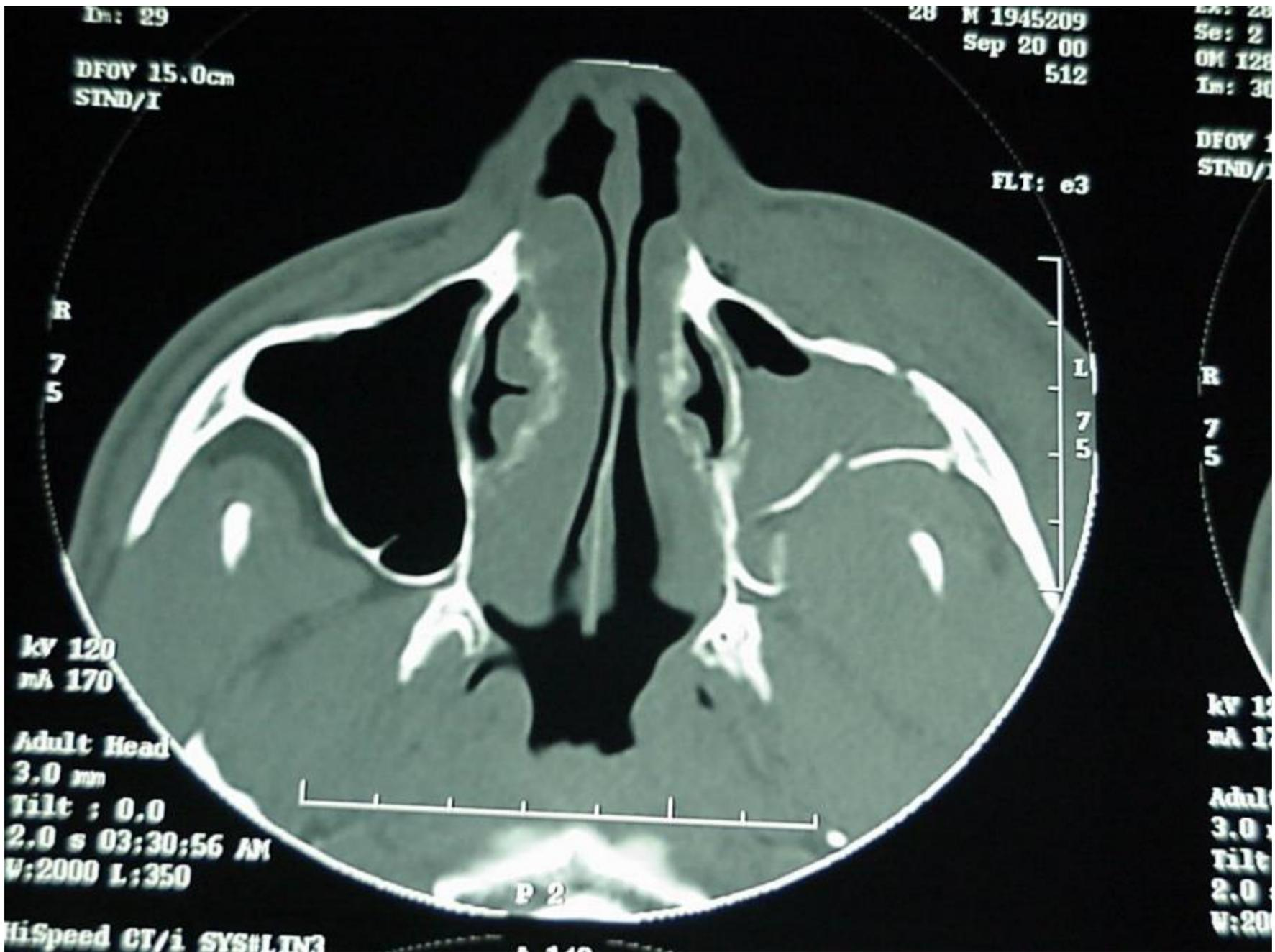

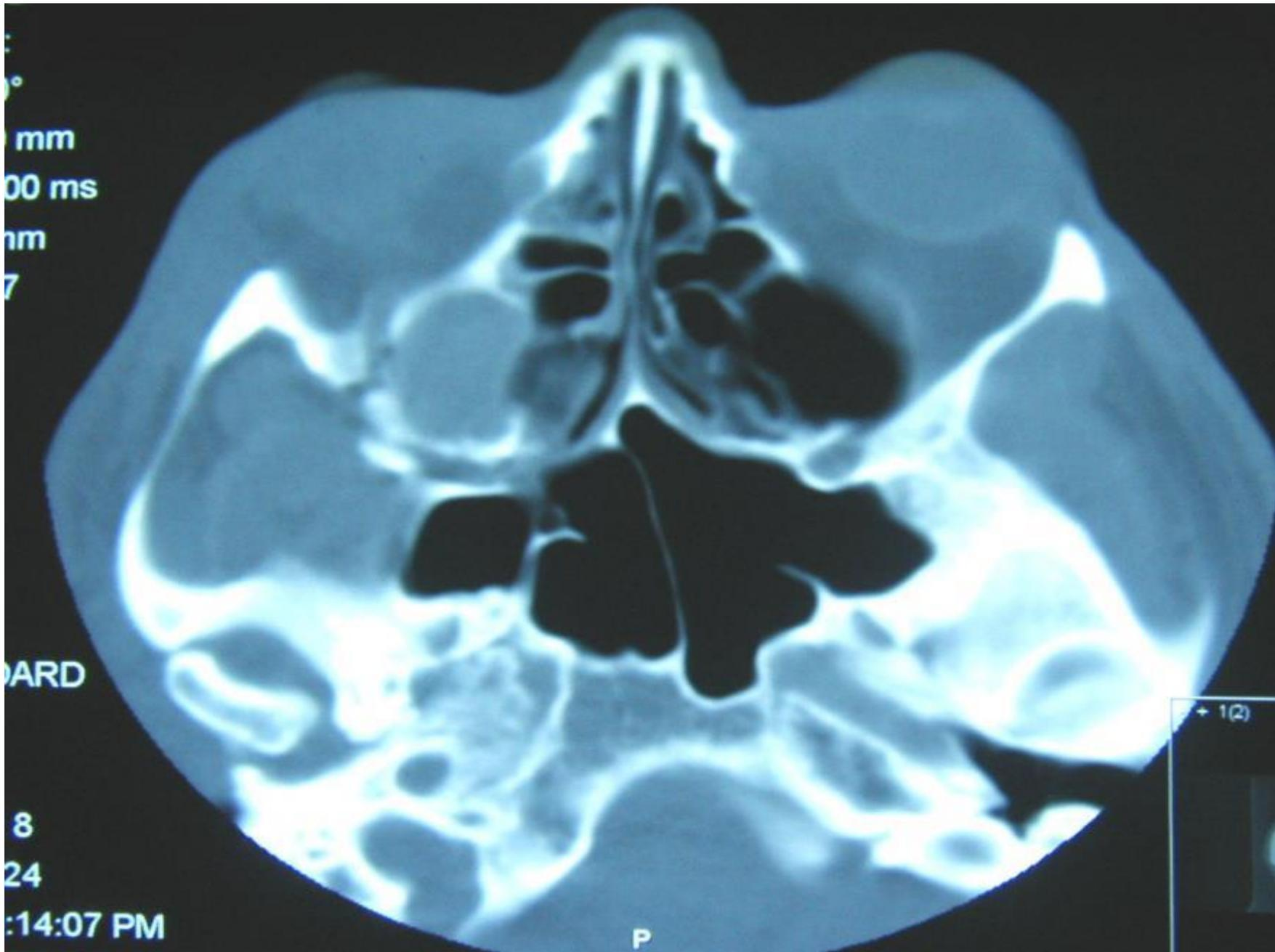

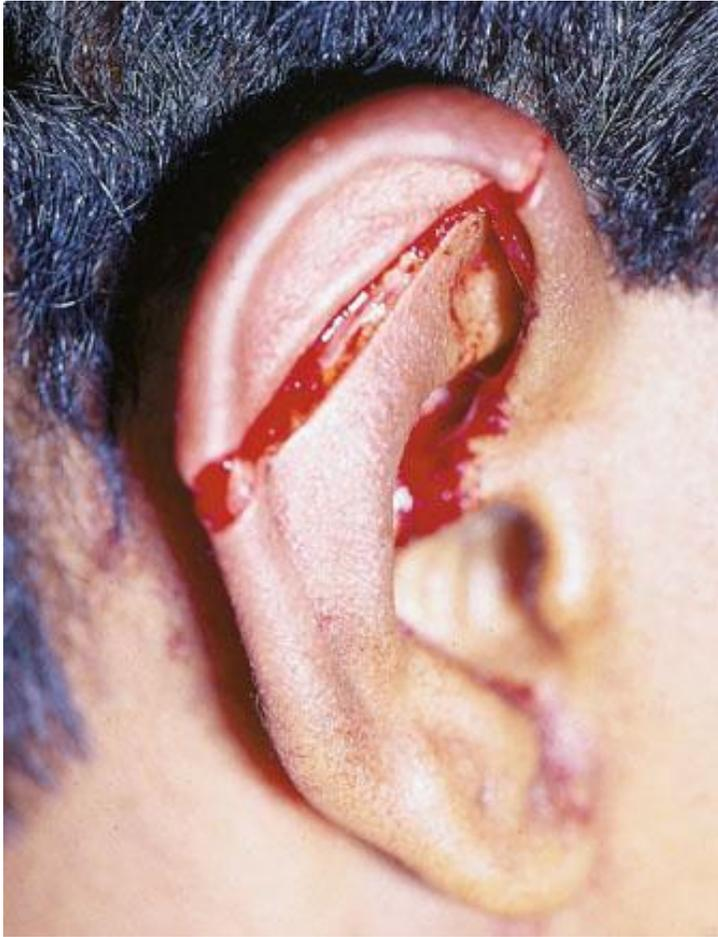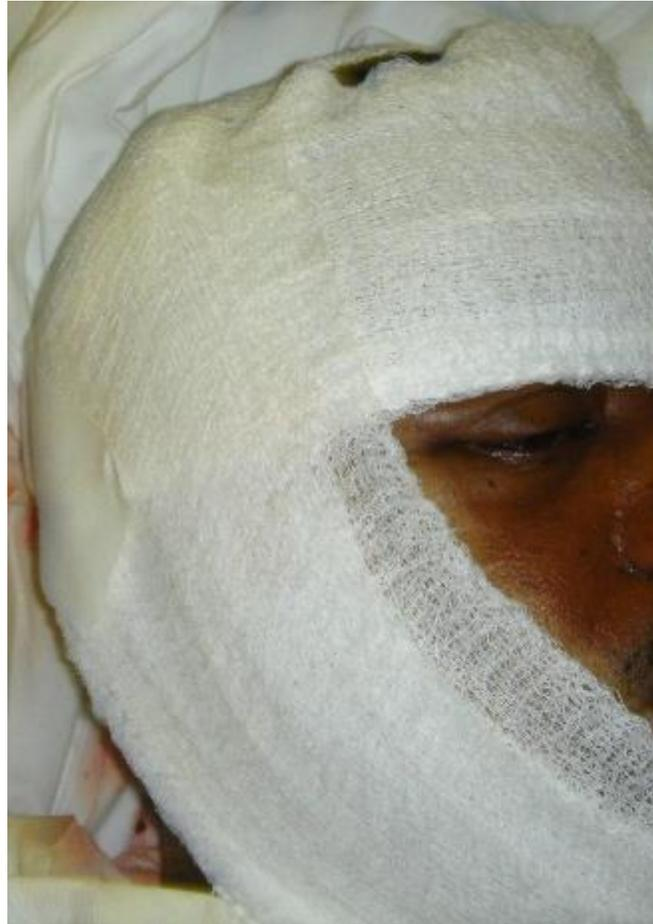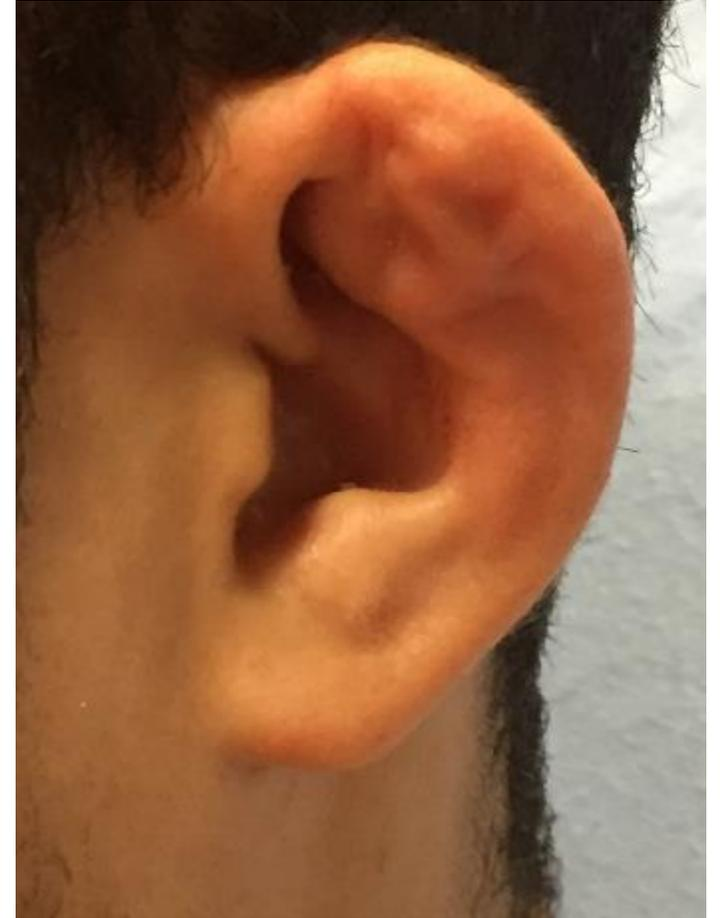

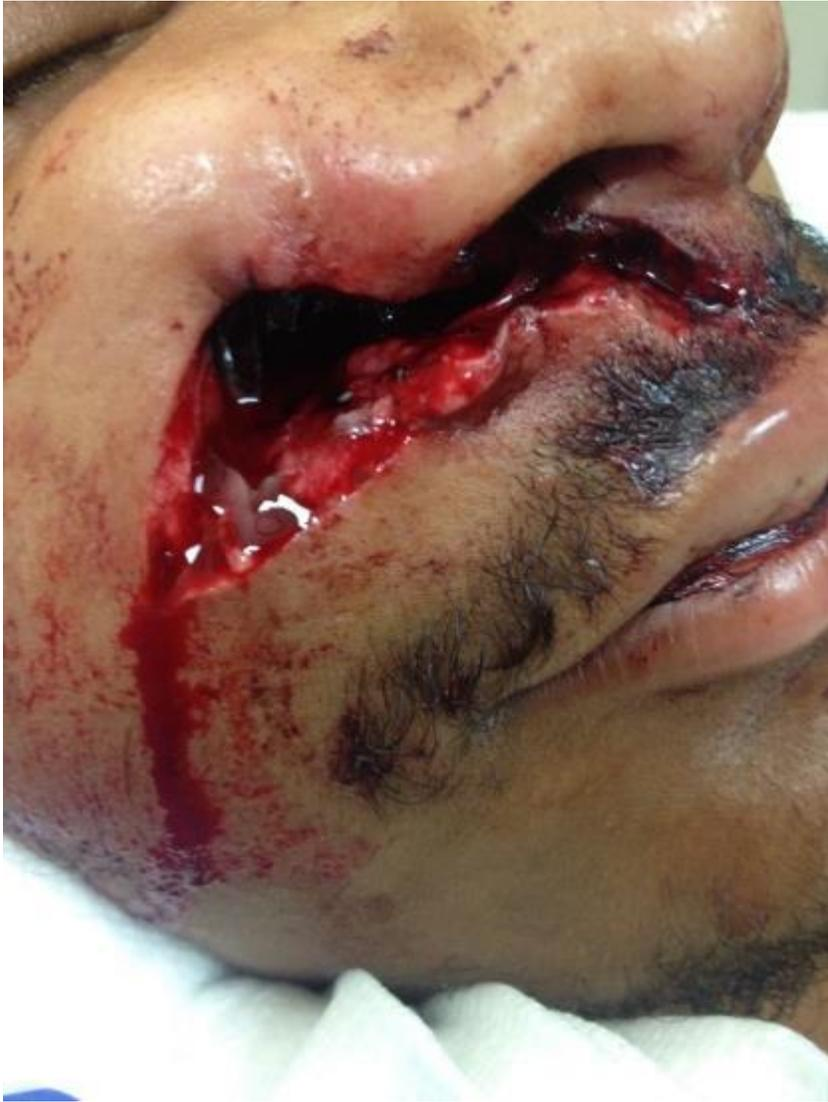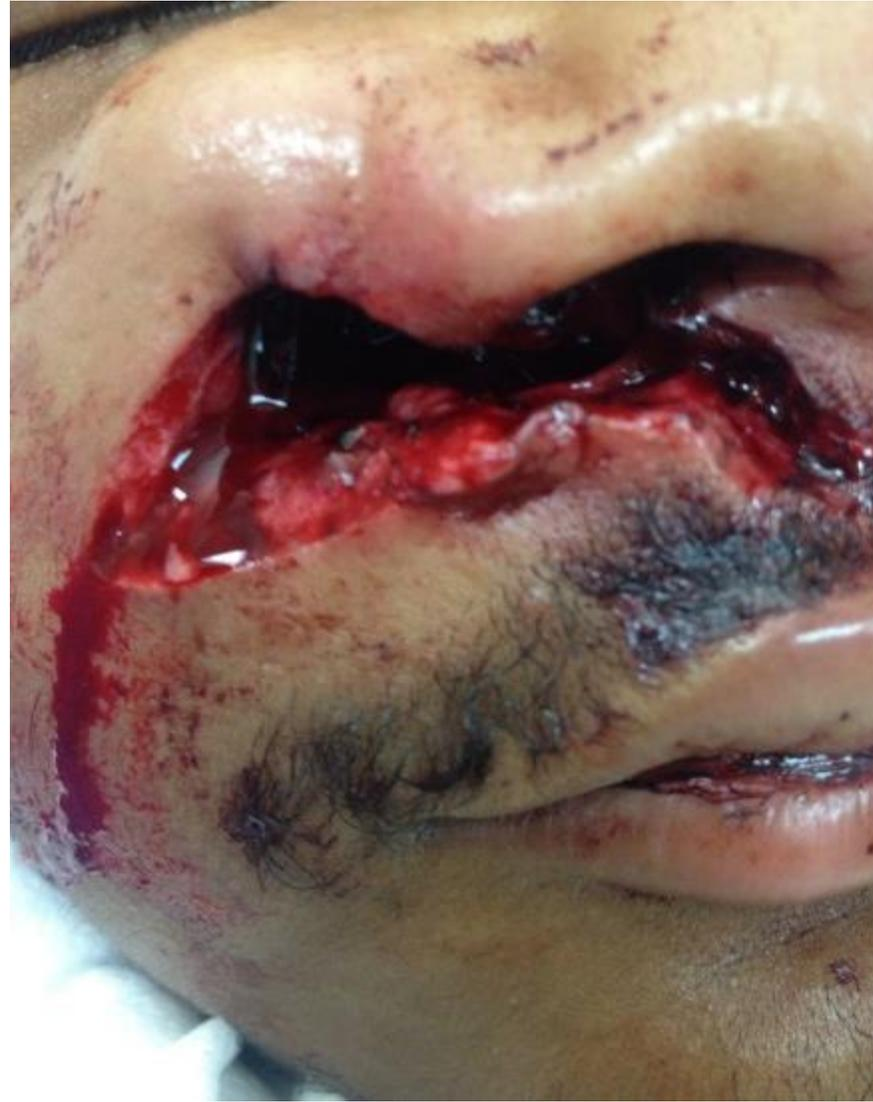

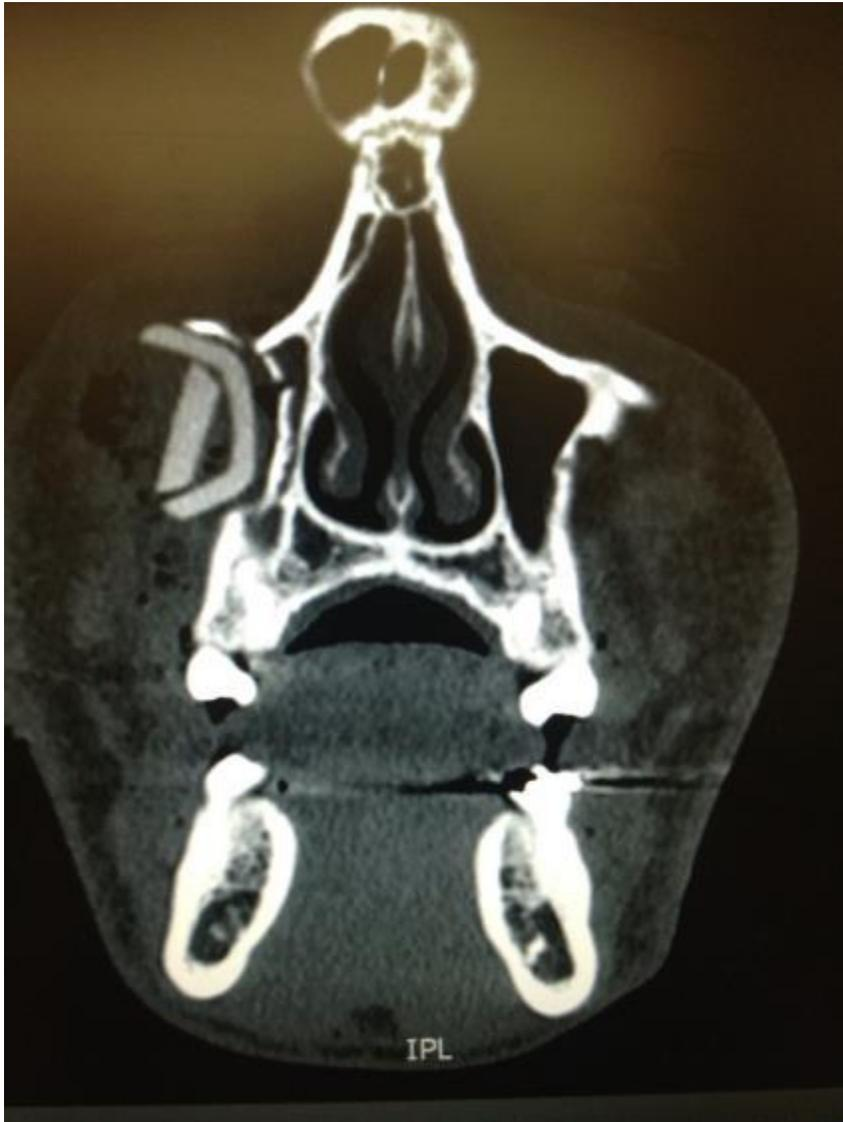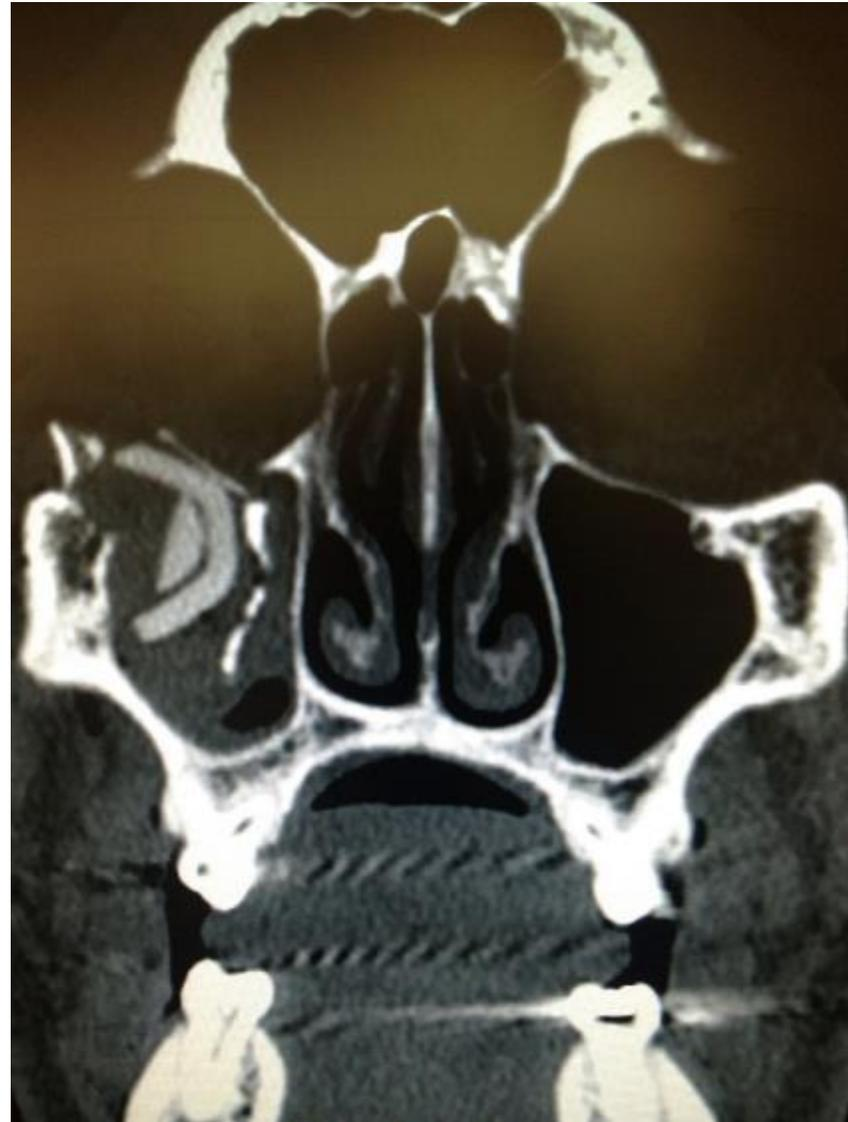



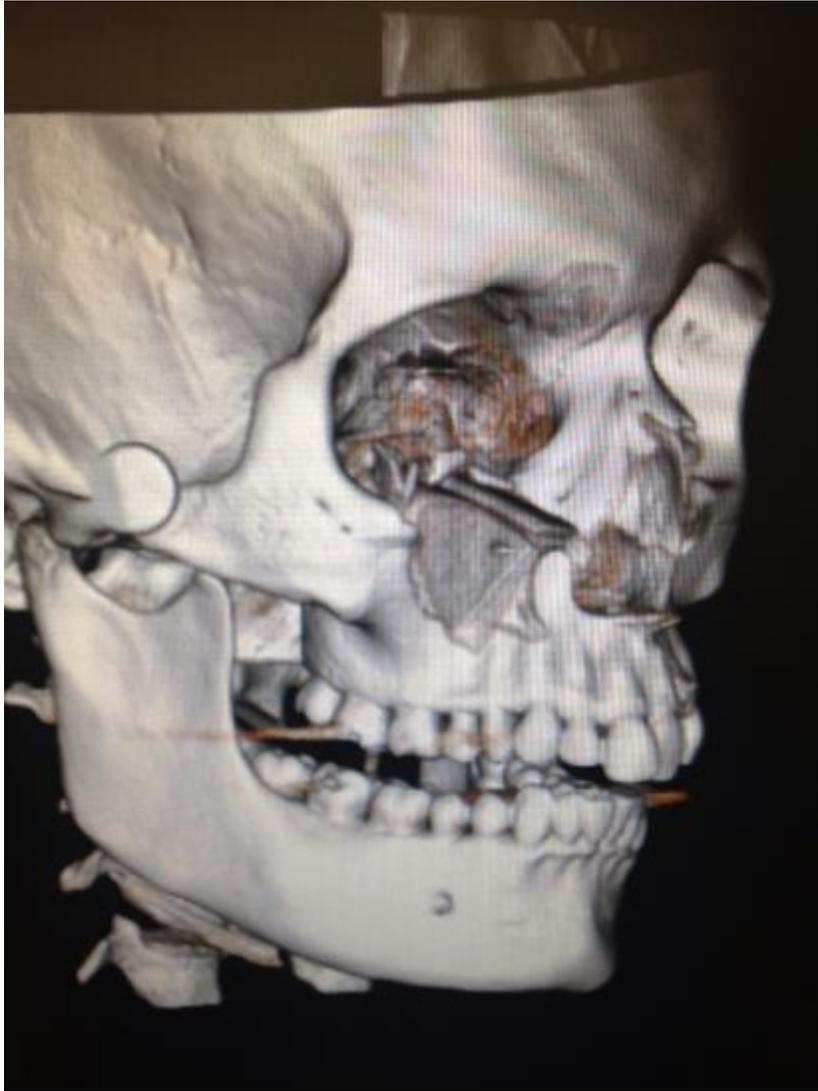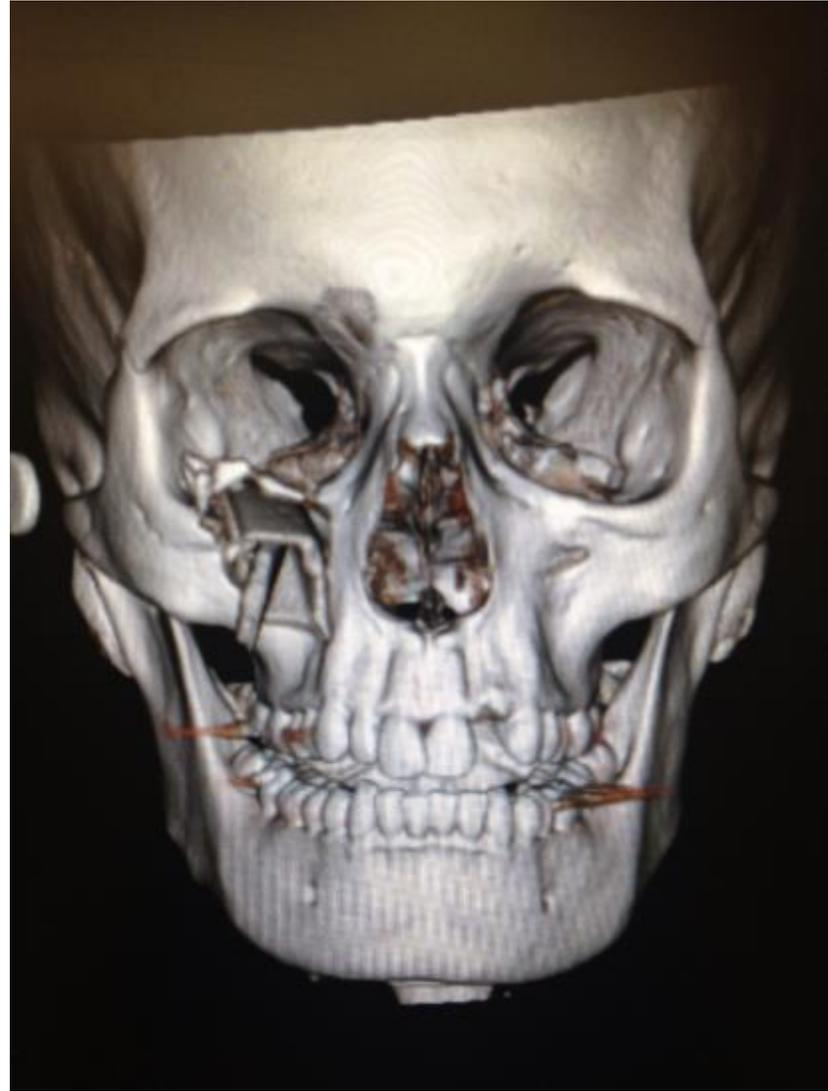

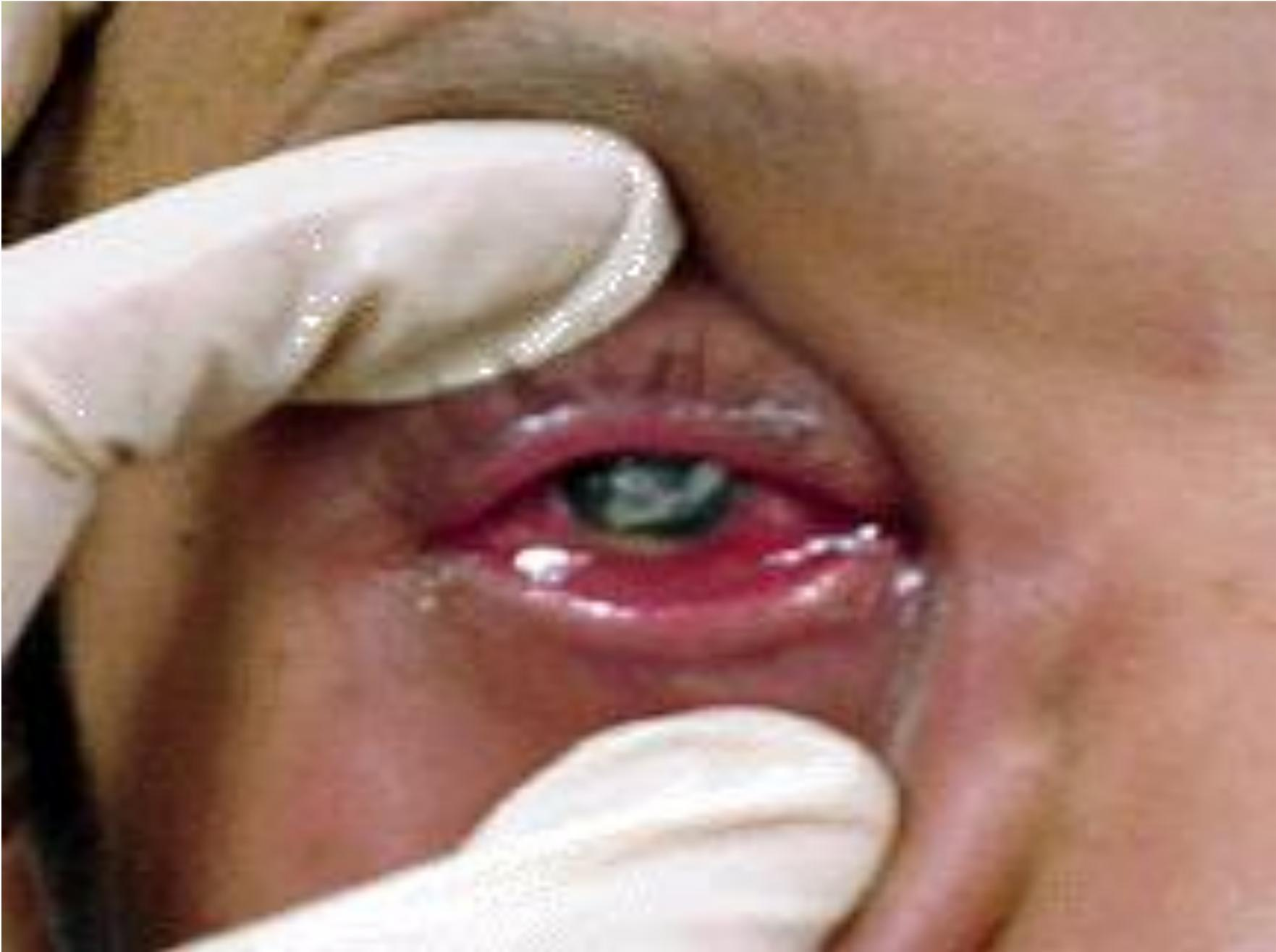

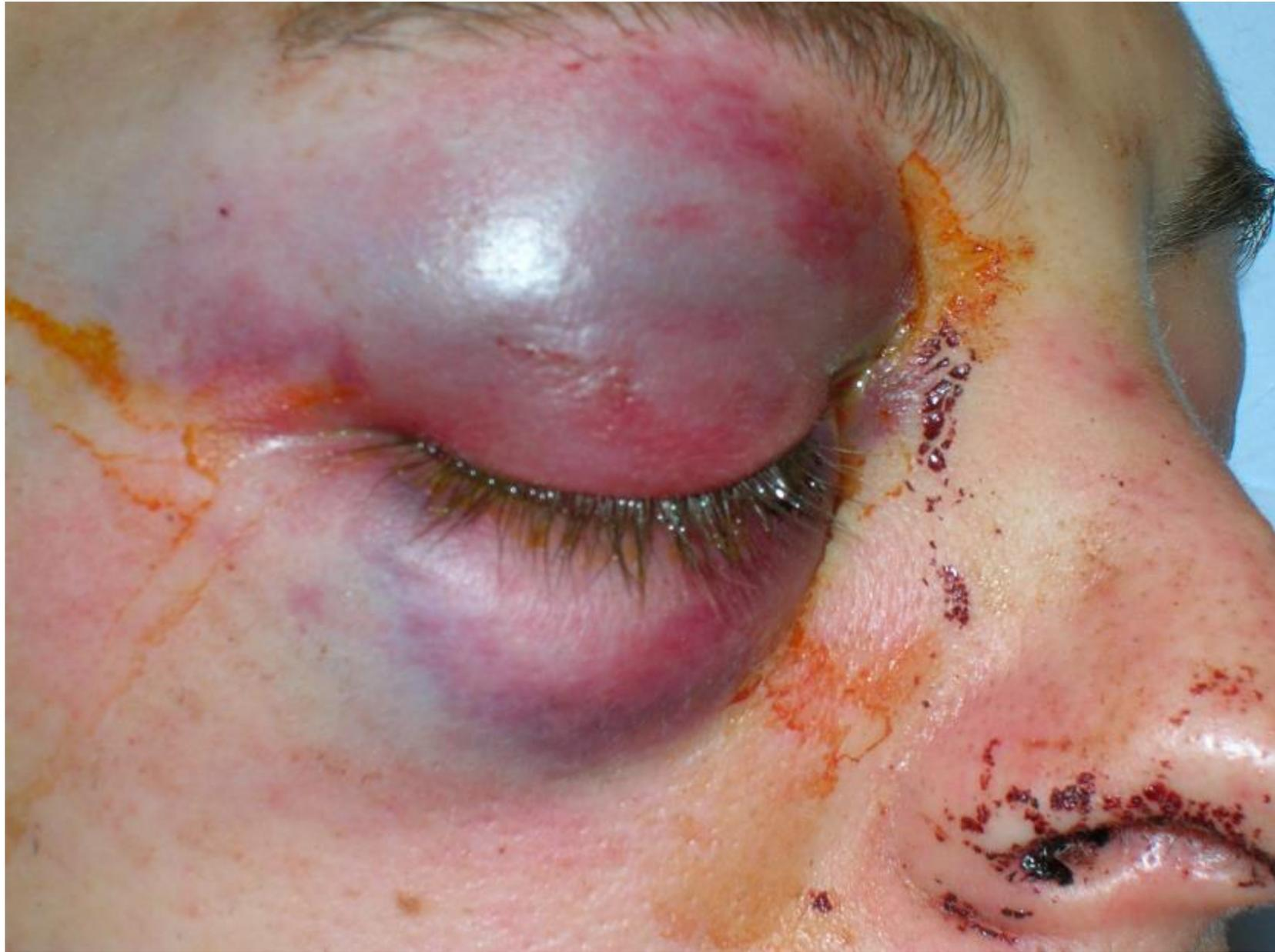

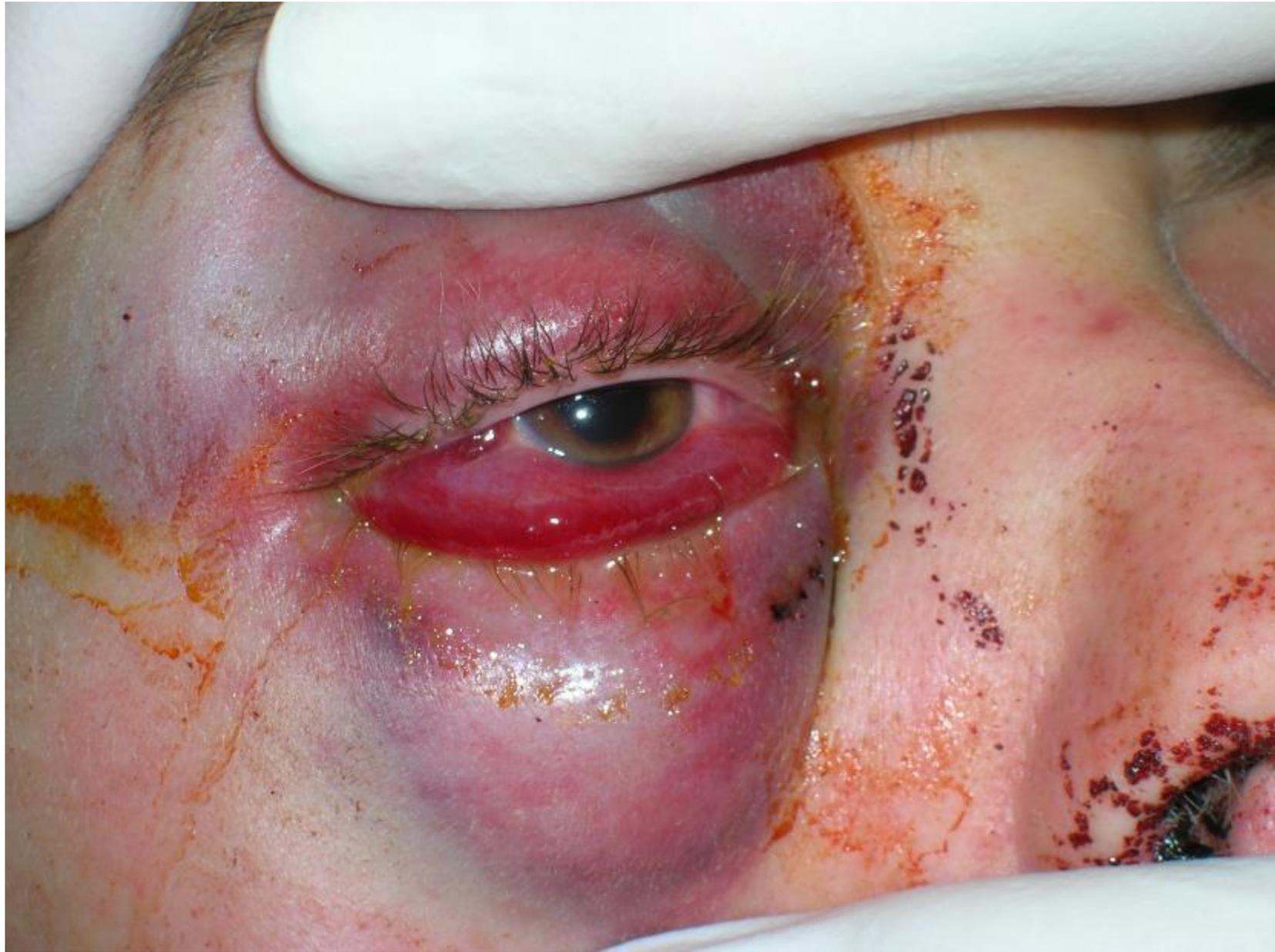

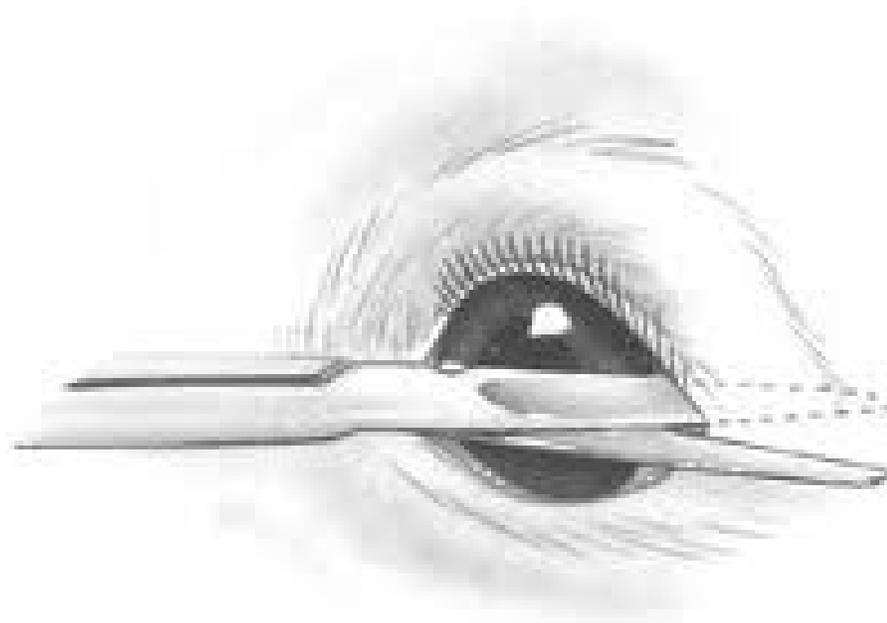

# DENTAL FRACTURES

- Ellis type I: Enamel
  - Ca(OH)<sub>2</sub> paste
- Ellis type II: Dentin
  - Dentist in 24 hours
- Ellis type III: Pulp
  - Same day dental referral



# FACIAL LACERATIONS

- Suture removal in 3-5 days
- Bites can be sutured



# NECK / CERVICAL SPINE AND SPINAL CORD INJURIES

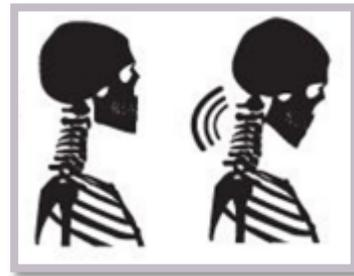



# SPINE AND SPINAL CORD TRAUMA

- Determining which patients require imaging to evaluate for spine and spinal cord injury is not always straightforward. The Canadian Cervical-Spine Rule (CCR) and the National Emergency X-Radiography Utilization Study (NEXUS) provide guidelines that can aid in the decision-making process, and these guidelines are included in the chapter and skills stations.
- Another change in chapter 7 pertains to the term “spinal immobilization,” which has been replaced with “spinal motion restriction.”



# NEUROLOGICAL EVALUATION

- Motor strength
- Sensory deficit
- Reflexes changes
- Autonomic malfunction
- Decreased rectal tone



# EXAMINATION

Respiration Pattern

Neurogenic shock

Reflexes

Sensory level

Priapism

Complete *vs.* Incomplete lesion

Cord Syndromes



# NEUROLOGICAL EXAM

- GCS
- Motor exam
- Sensory Levels
- Reflexes
- Cord Syndromes
  - Brown Sequard
  - Central cord syndrome
  - Anterior cord syndrome



# COMPLETE VS INCOMPLETE

- **Incomplete:**
  - Sensory, motor or both functions are partially present below the neurologic level of injury
  - Some degree of recovery
- **Complete:**
  - Absence of sensory and motor function below the level of injury
  - Loss of function to lowest sacral segment
  - Minimal chance of functional motor recovery



# ED STABILIZATION

- ABCs
- Airway:
  - Low threshold for definitive airway in patient with cervical spine injury especially if higher than C5
  - Spinal immobilization very important



# IMAGING INDICATIONS

- Mechanism
- Midline neck tenderness/deformity
- Neurological abnormalities
- Impaired sensorium
  - Injury or intoxication
- Distracting injury



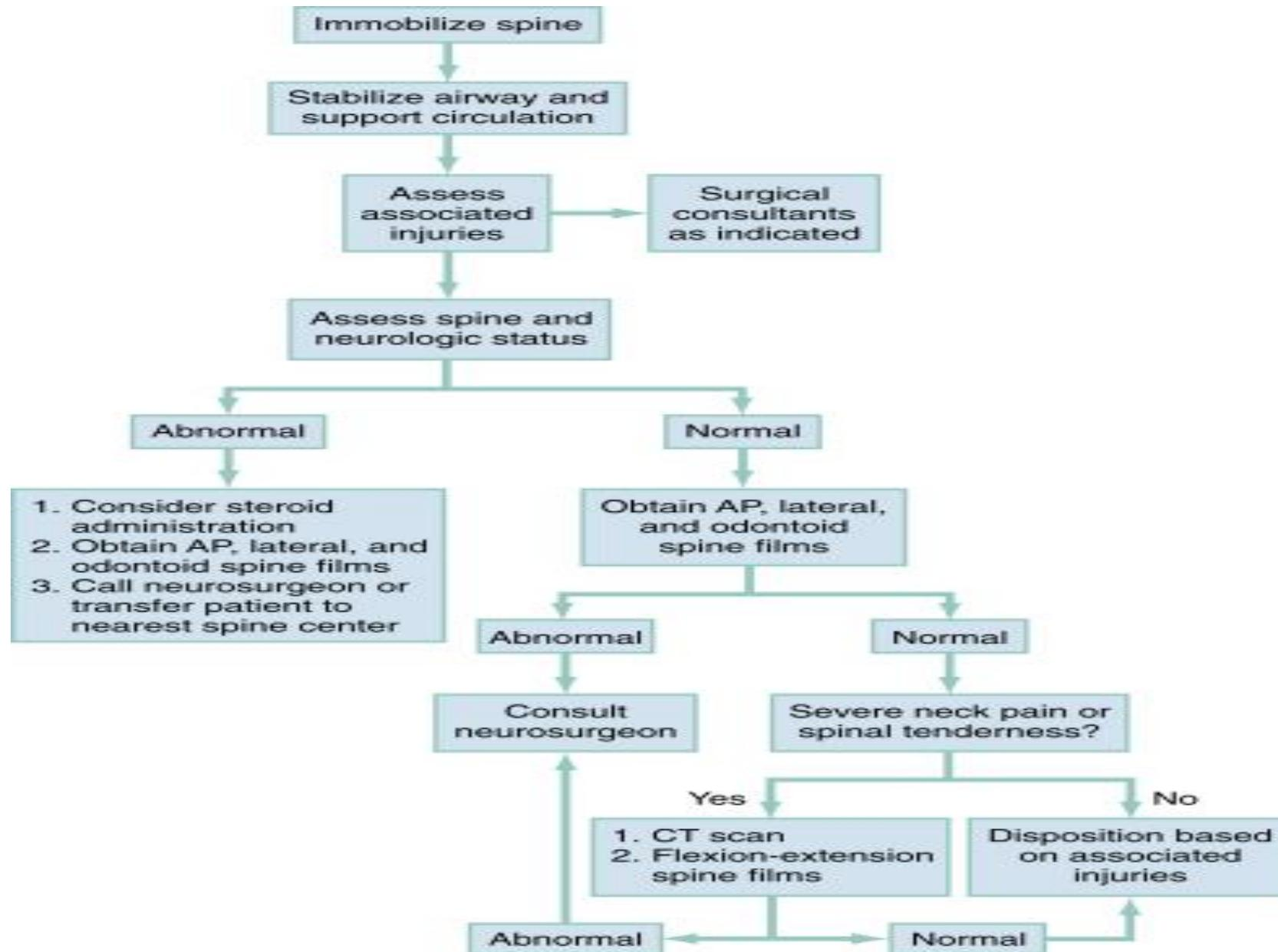



# INDICATIONS FOR SURGERY

- Ascending levels of neurological deficit
- Compound Fractures
  - GSW
  - Penetrating trauma
  - associated with trauma of the posterior pharynx
- Pedicle Fracture
- Vertebral artery injury



# RADIOLOGICAL EVALUATION

- 7 cervical vertebrae and part of the superior T1
- 3 Lines
  - Anterior border
  - Posterior border
  - Anterior border of the spinal process
- Pre-vertebral space
  - C2 to C4: <5mm C4: <22mm



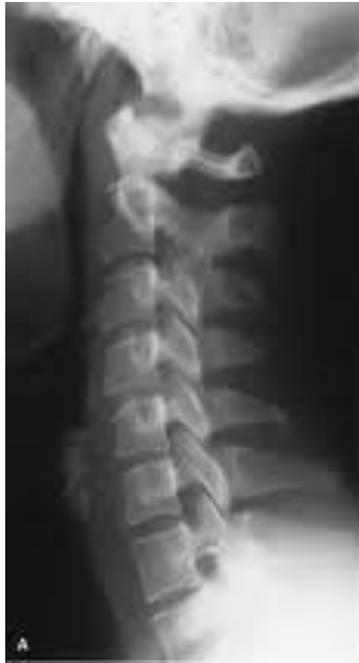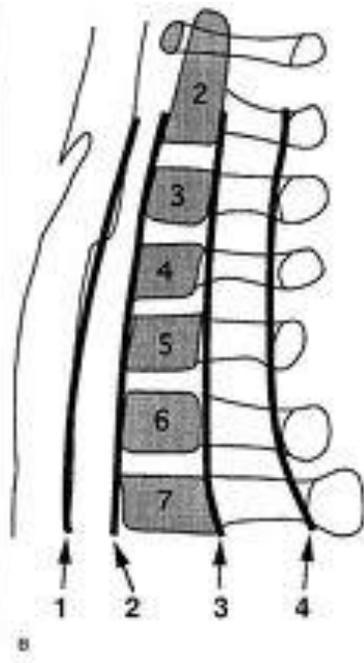

**A**dequate

**A**lignment

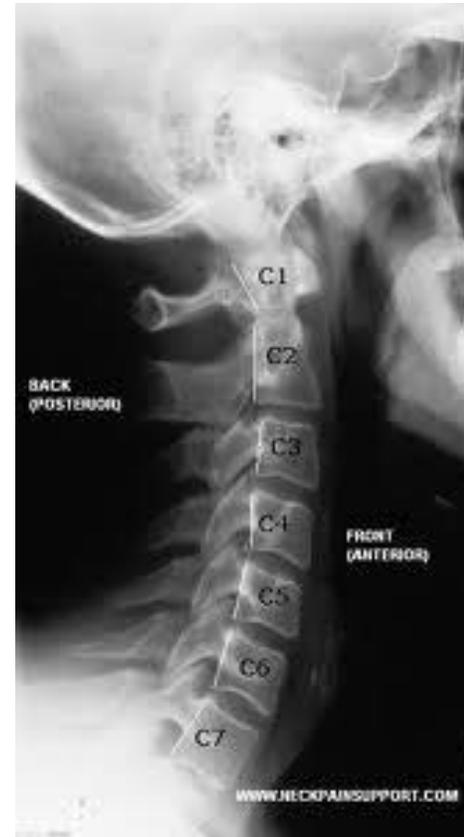

**B** Bone

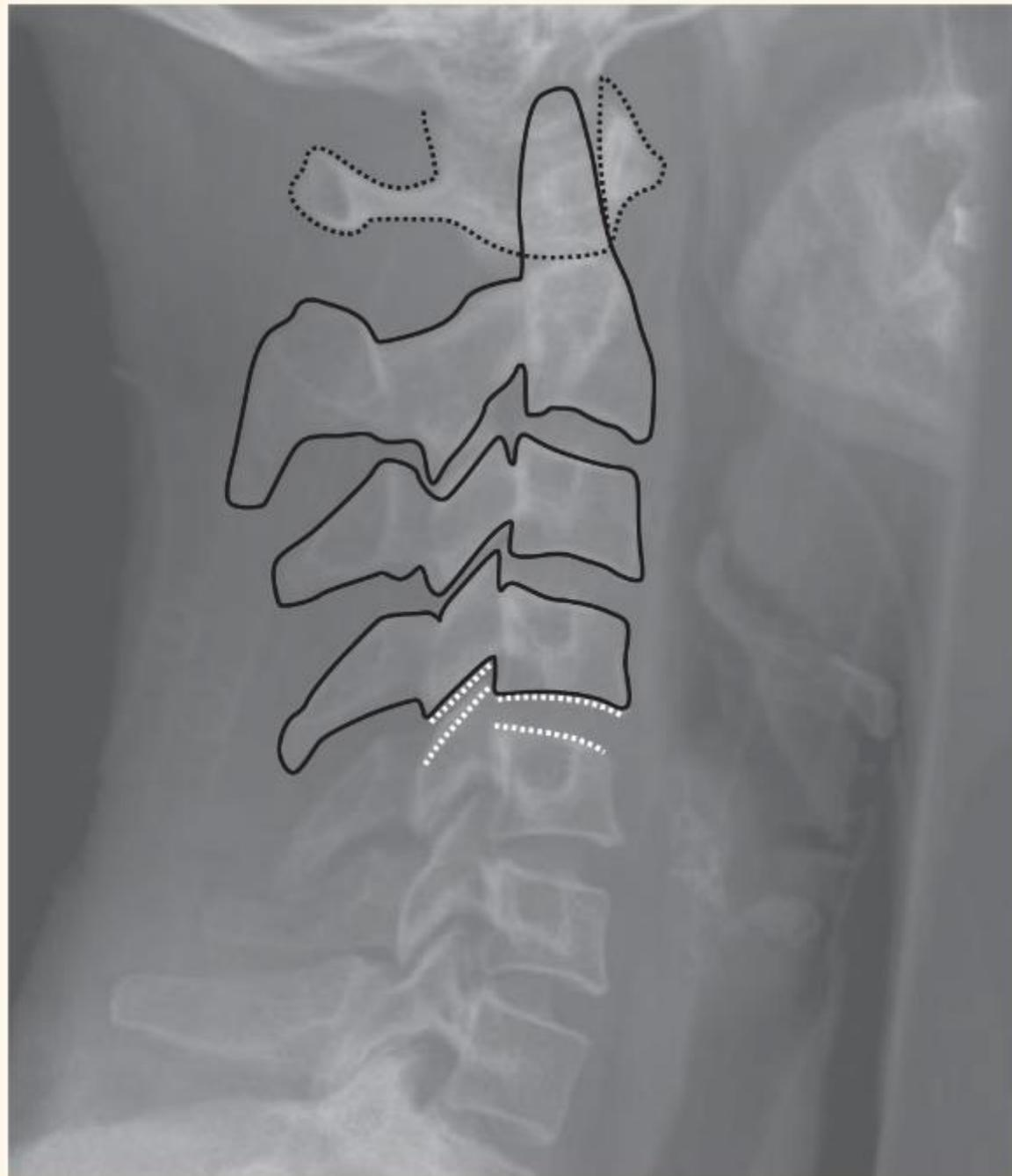

**C** Cartilage

**D** Dens

**E** Extra axial  
soft  
tissues

**F** Facets

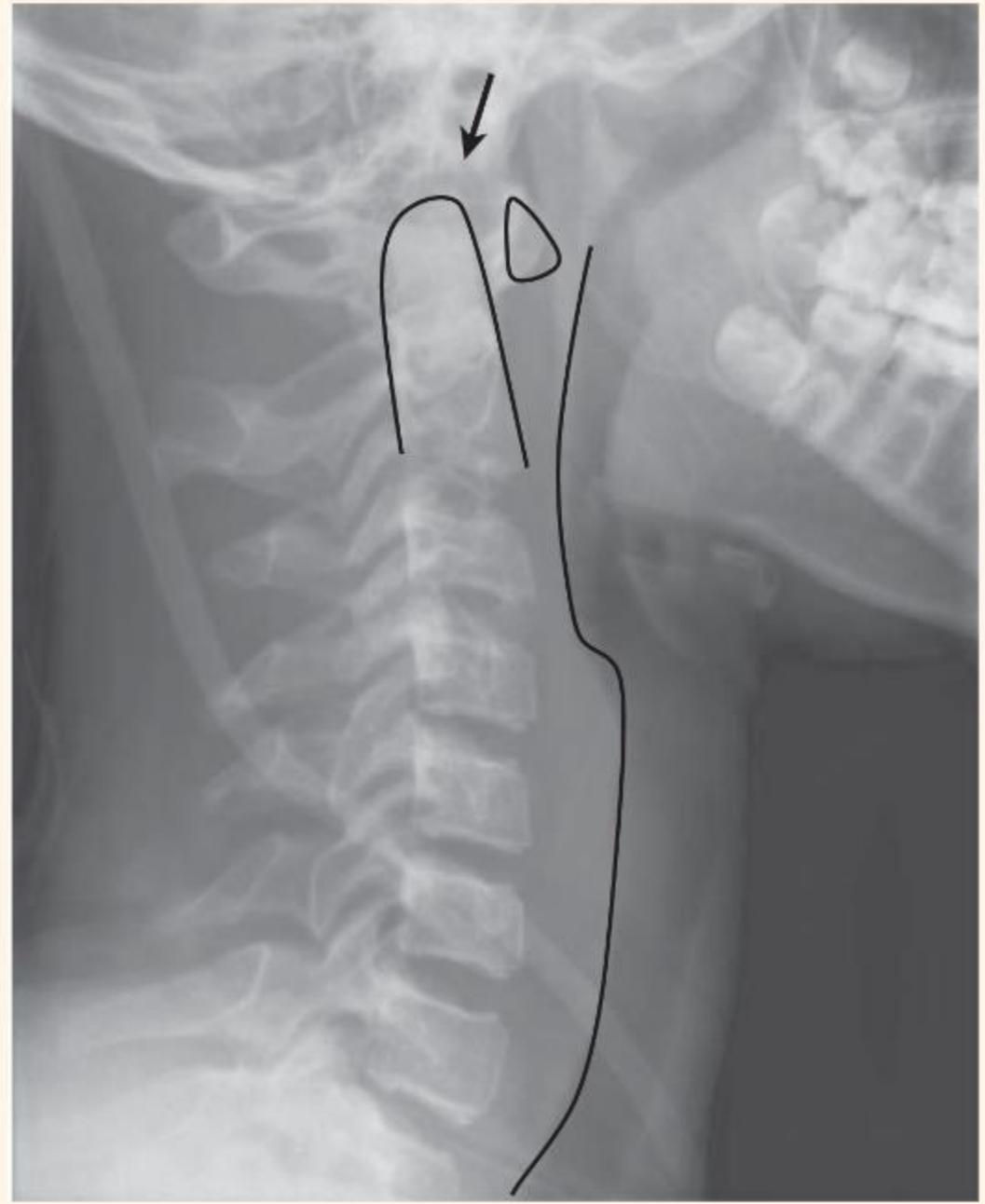

# RADIOLOGICAL EVALUATION

- **Pre dental space**
  - Adults: <3mm ; children: < 5mm
- **Bones structures**
- **Tissues**



FLEXION INJURY

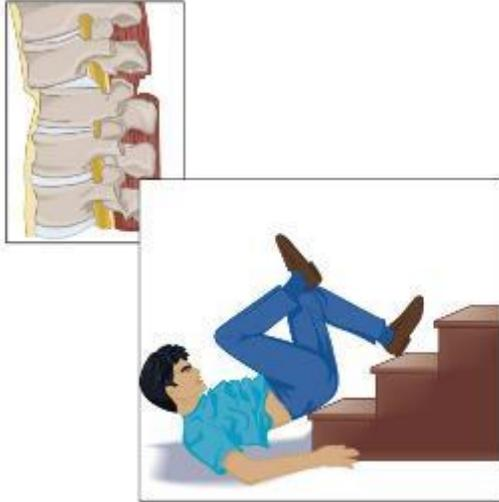

COMPRESSION INJURY

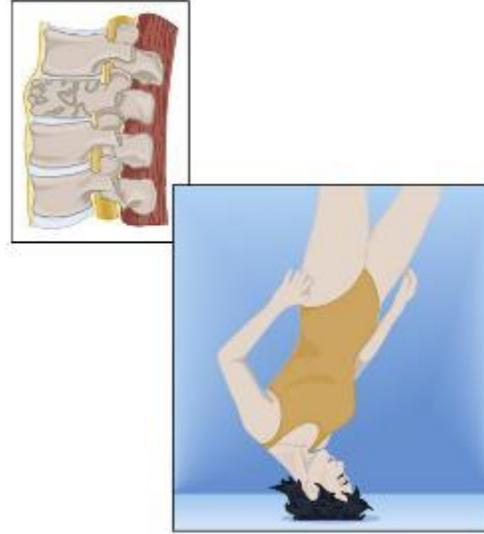

DISTRACTION INJURY

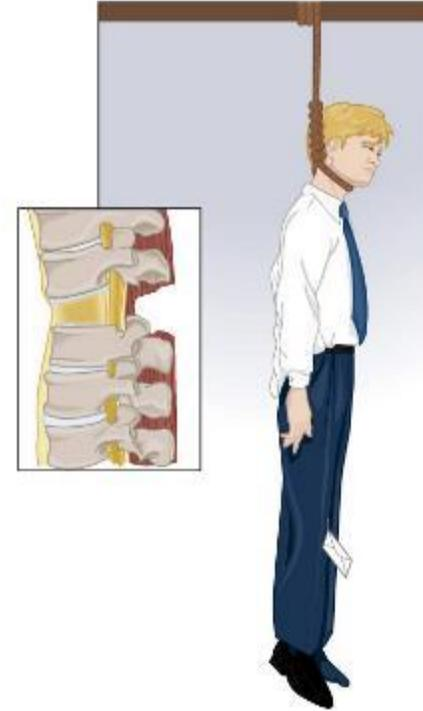

HYPEREXTENSION INJURY

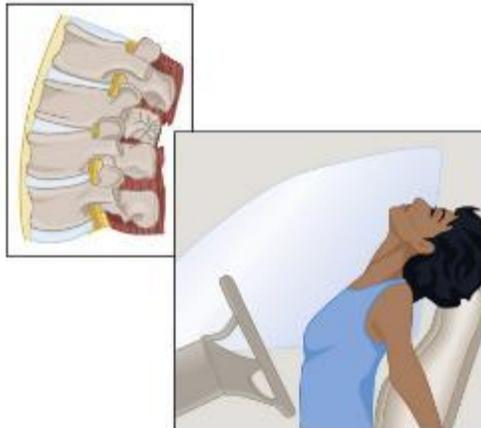

FLEXION-ROTATION INJURY

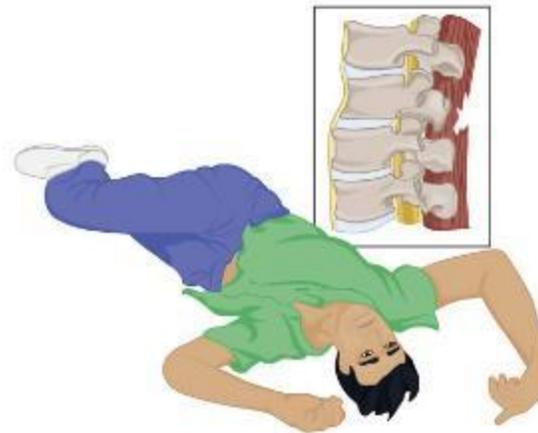

PENETRATION INJURY

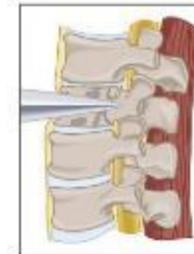

	Jefferson	Hangman	Odontoid	Facet Dx	Body Comp	Burst
<b>CERV.</b>		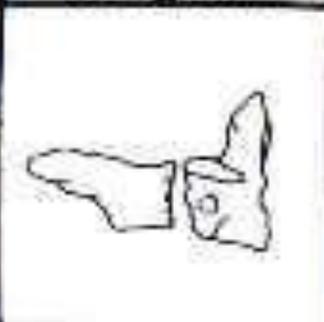				





# CLASSIFICATIONS SECONDARY TO MECHANISMS

- Flexion
  - Anterior subluxation
  - Bilateral facet dislocation
  - Flexion tear drop fracture
  - Clay-Shoveler's Fracture
  - Wedge fracture
- Anterior Cord Syndrome
  - Motor paralysis distal to the lesion
  - Loss of pain and temperature
  - Retention of posterior cord function
    - Vibration
    - Proprioception



# CLASSIFICATIONS SECONDARY TO MECHANISMS

- **Extension**
  - Central Cord Syndrome – normal radiography
    - Arms weaker than legs
    - Upper > Lower Extremities
    - Distal > Proximal
    - Clumsy Hands
  - Extension tear drop fracture
  - Hangman's Fracture
  - Posterior arch fracture of the atlas



# CLASSIFICATIONS SECONDARY TO MECHANISMS

- Rotation
  - Unilateral facet dislocation
  - Unilateral pillar fracture
- Vertical Compression
  - Atlas fracture
  - Burst fracture



# BROWN SEQUARD SYNDROME

- Penetrating injury
- Ipsilateral loss of motor, position, vibration, touch
- Contralateral loss of pain and temperature



Normal

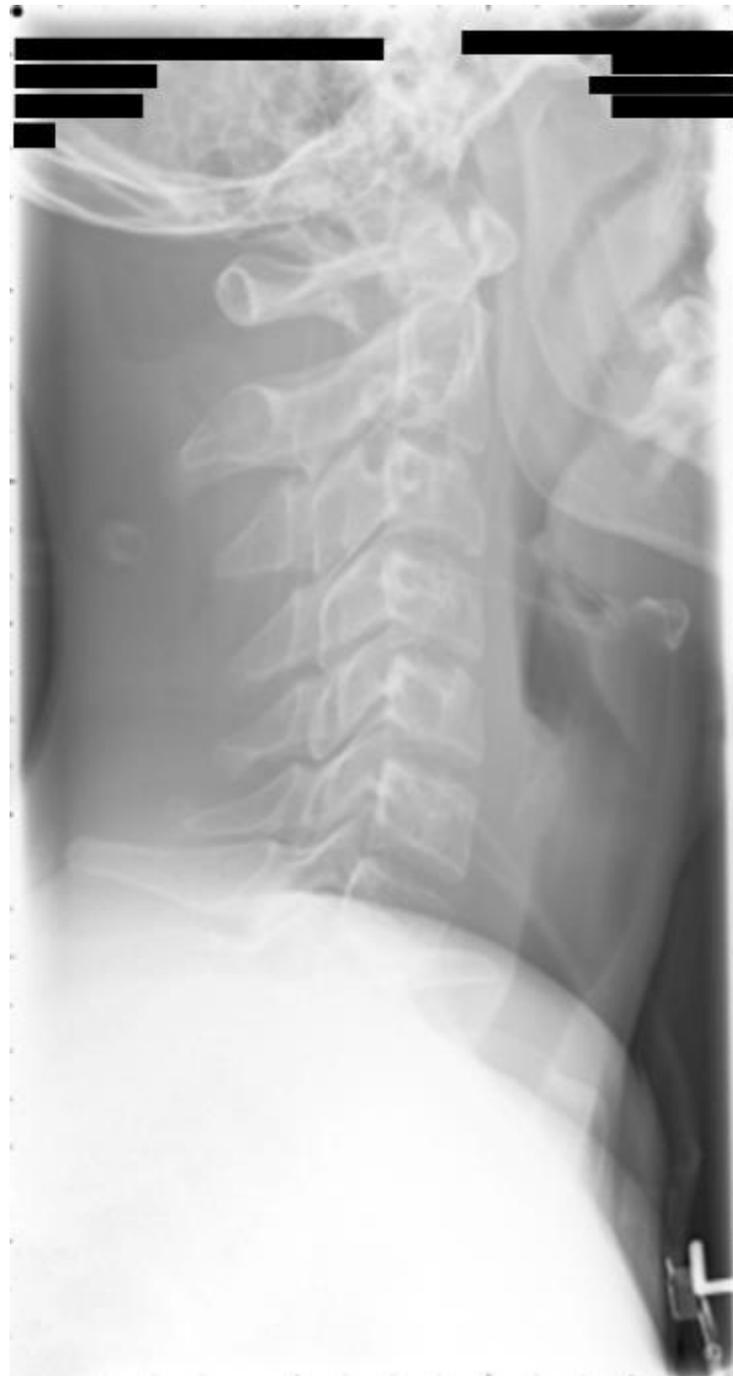

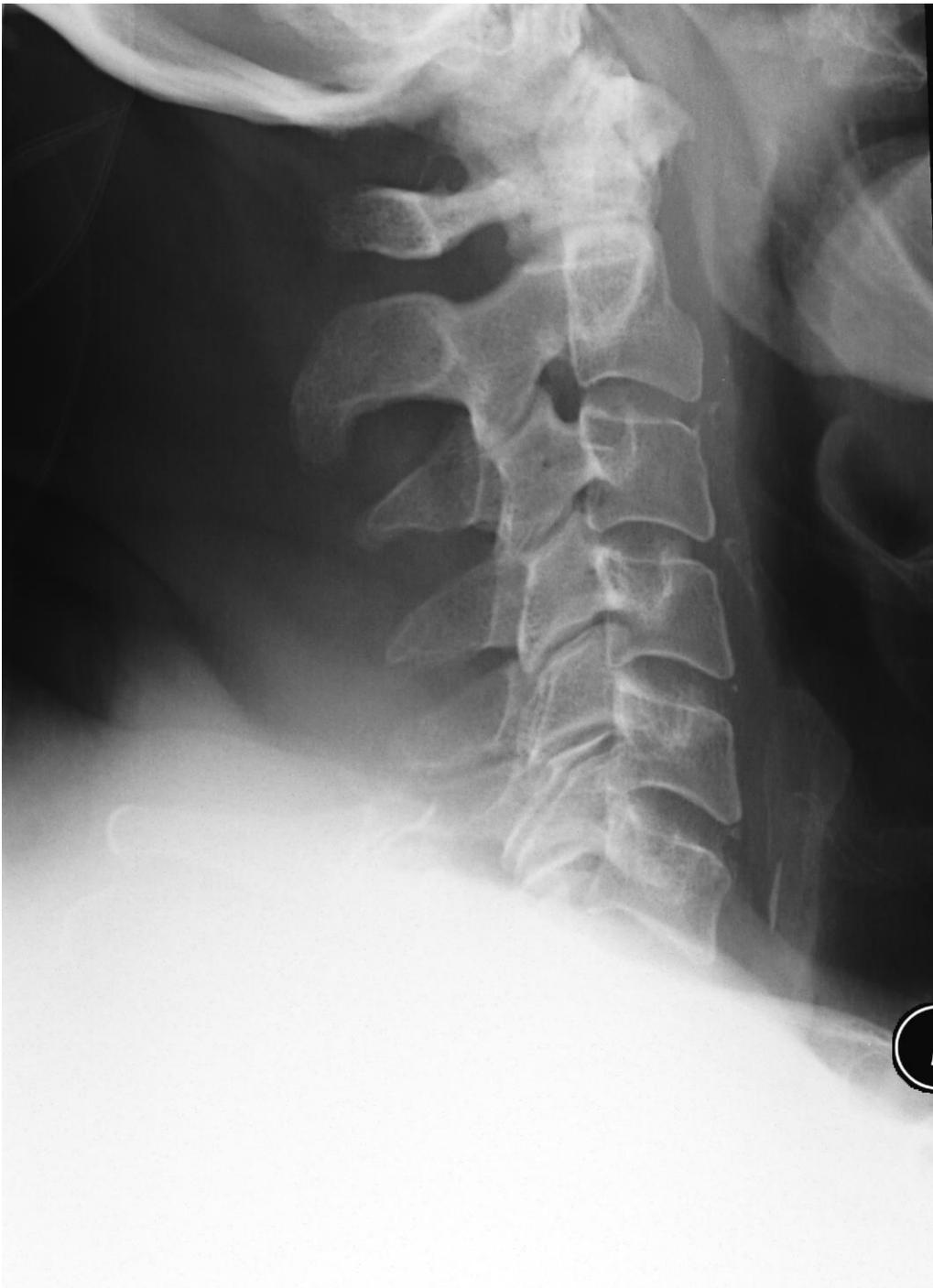

54 Y/O HIT A TREE  
HEAD ON;  
COMPLAINTS OF  
NECK PAIN AND  
NUMBNESS



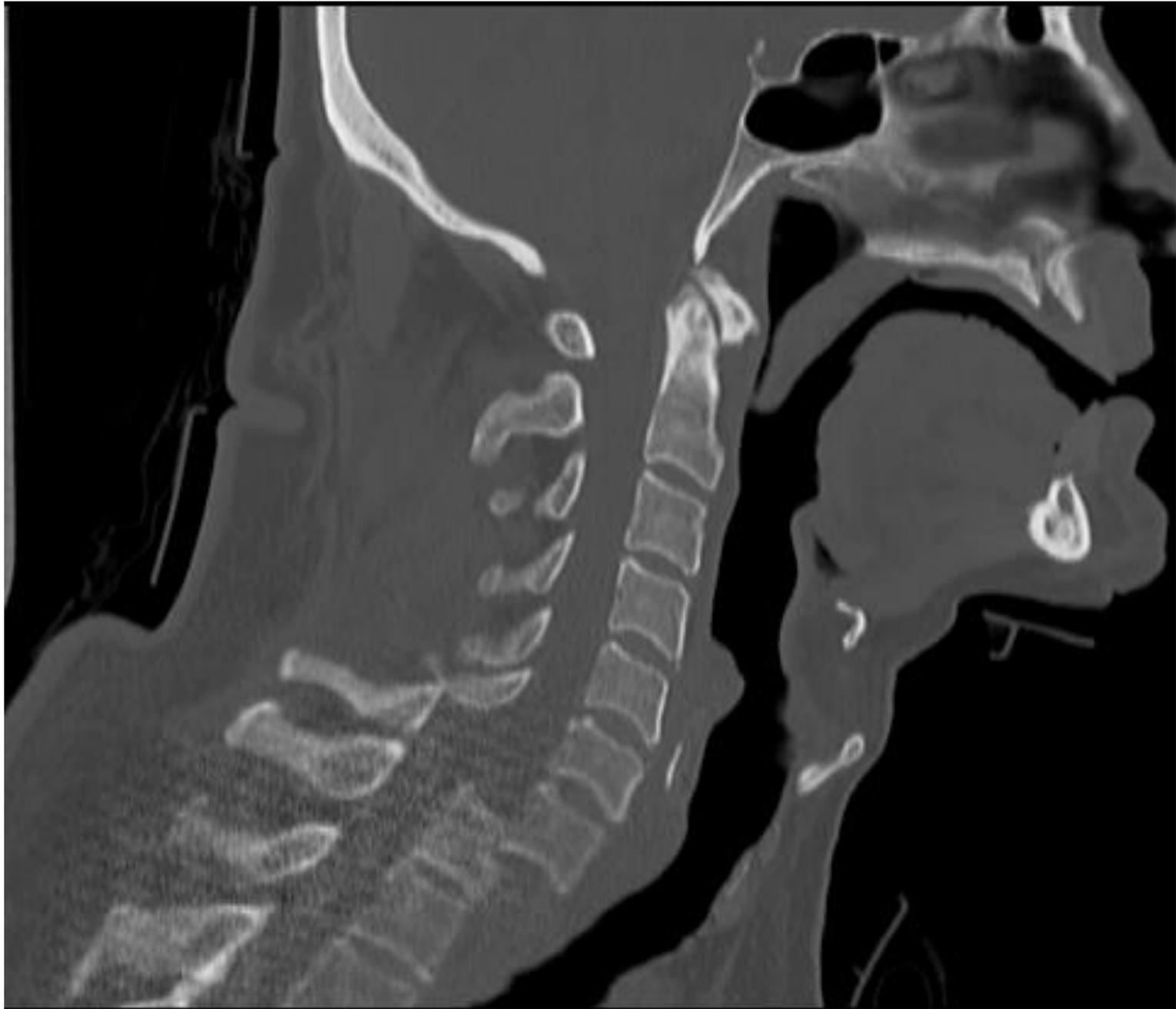

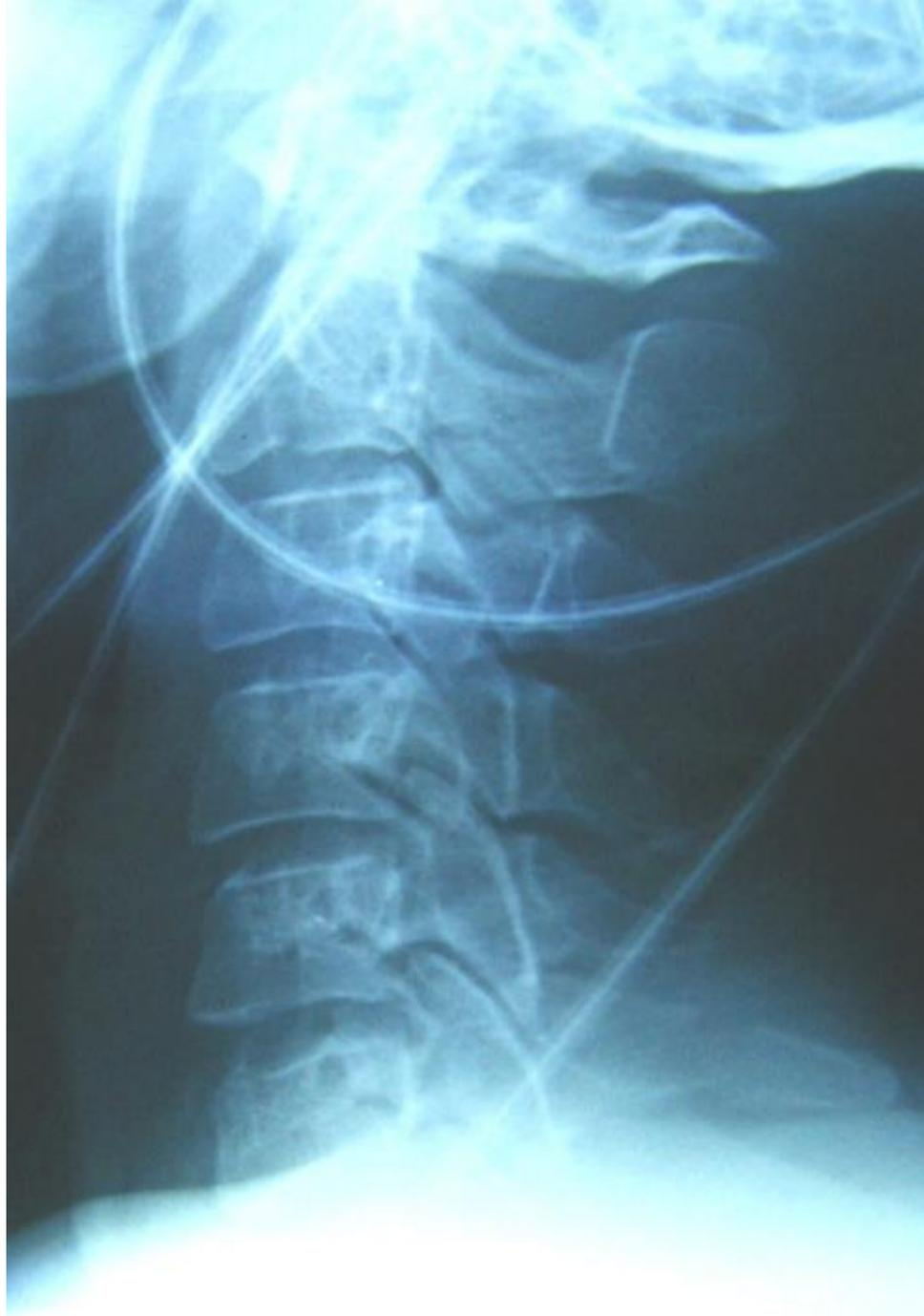



# Clay-Shoveler's Fracture ( C7, C6, T1 spinous process )

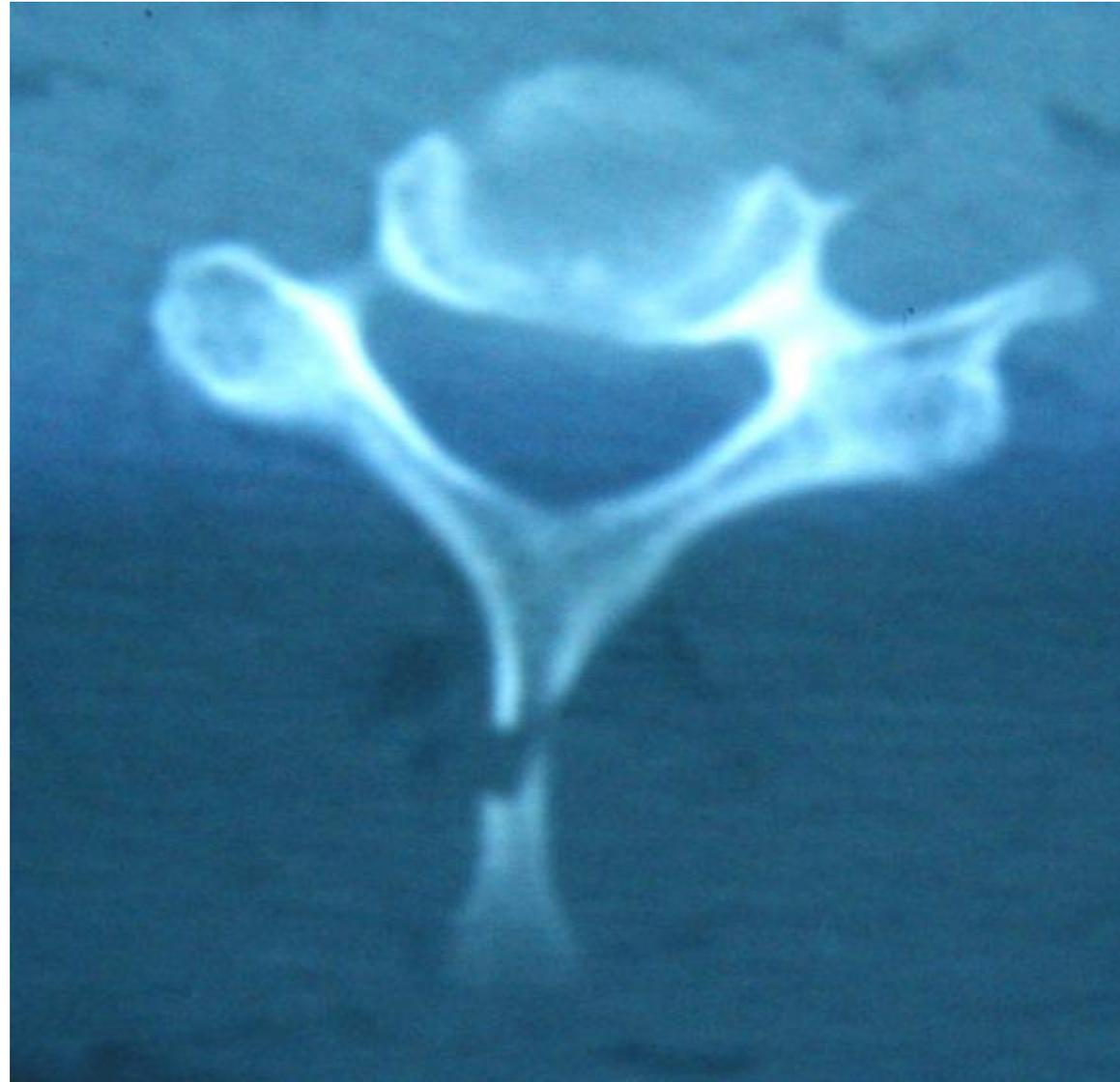

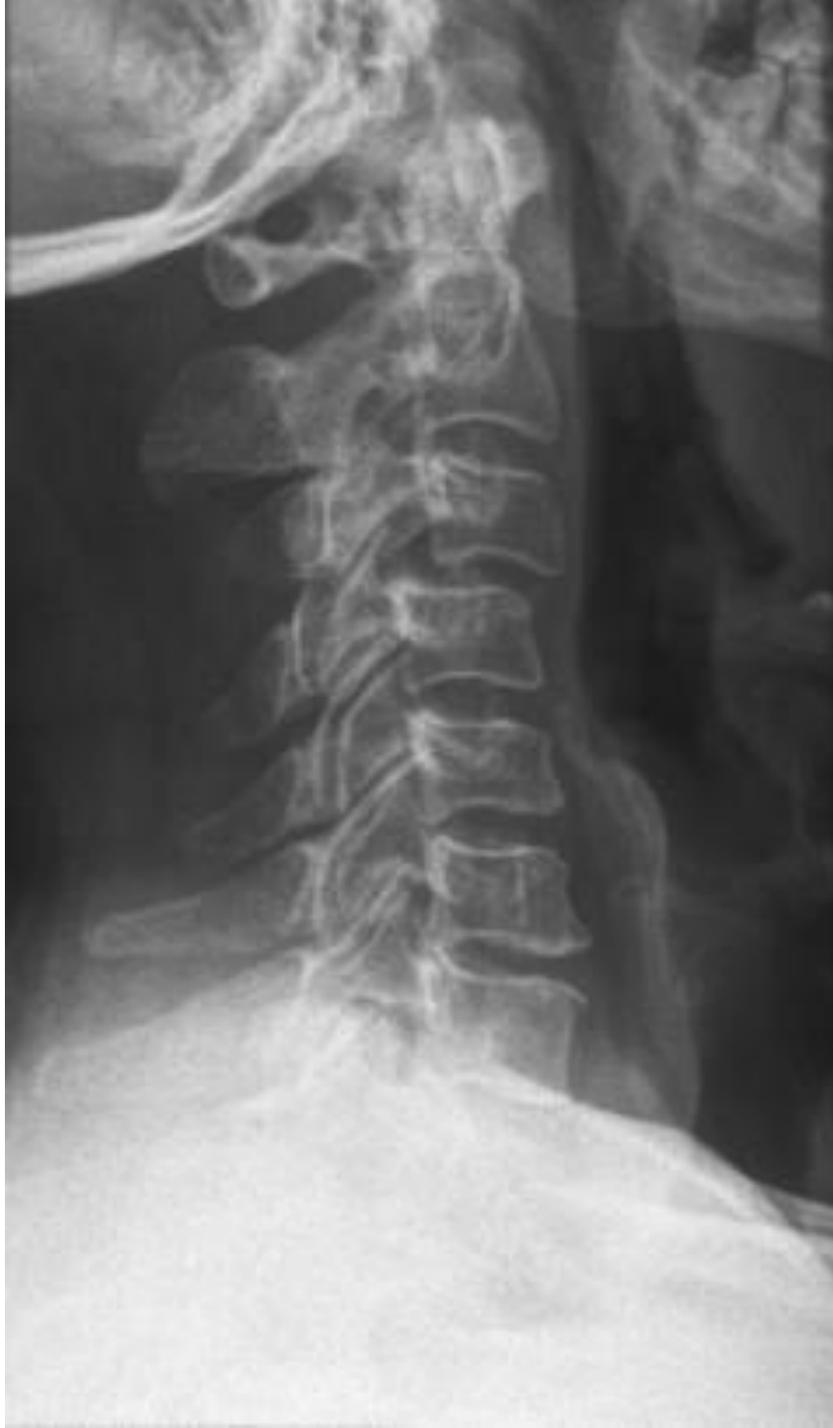

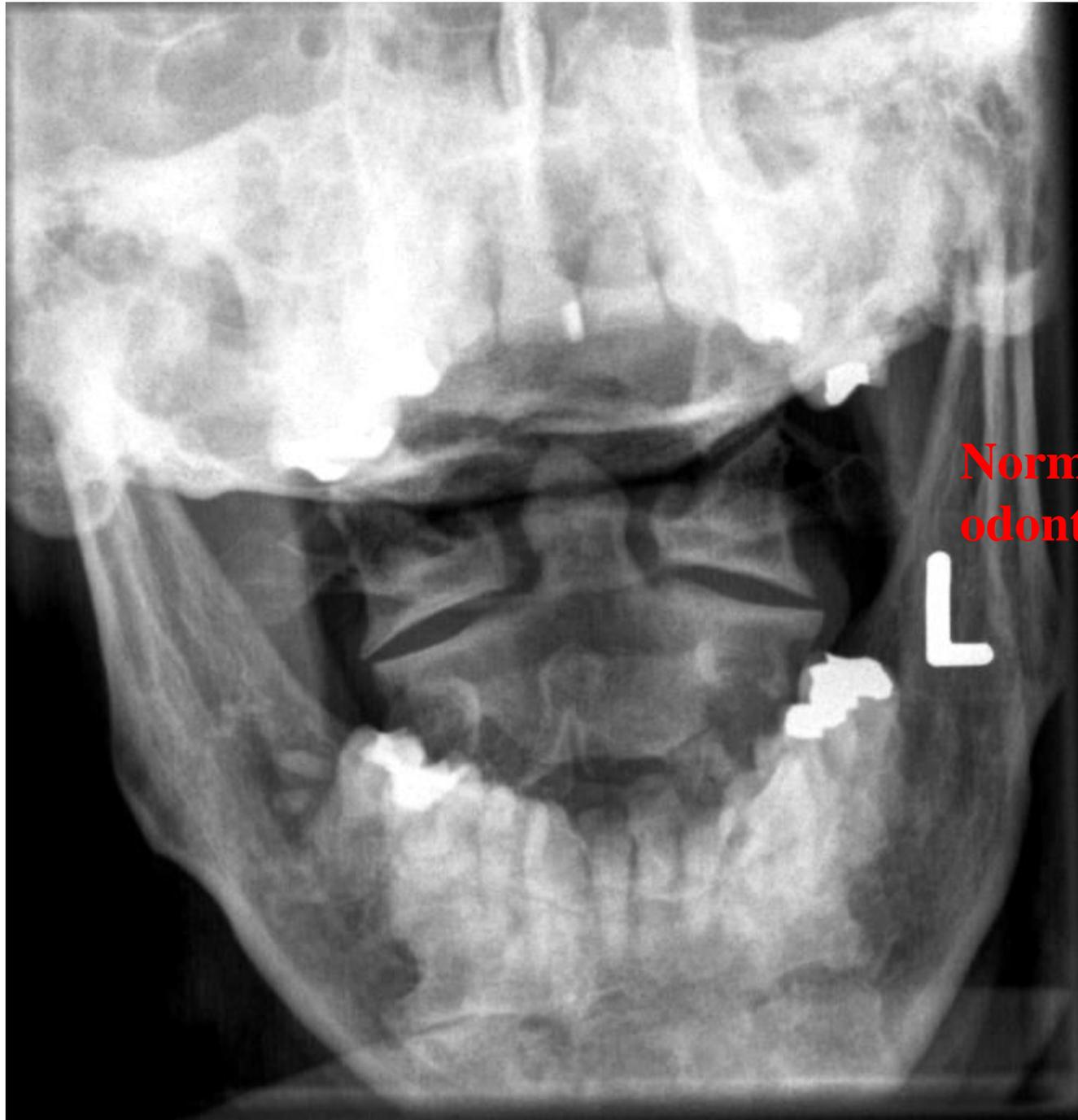

**Normal  
odontoid**

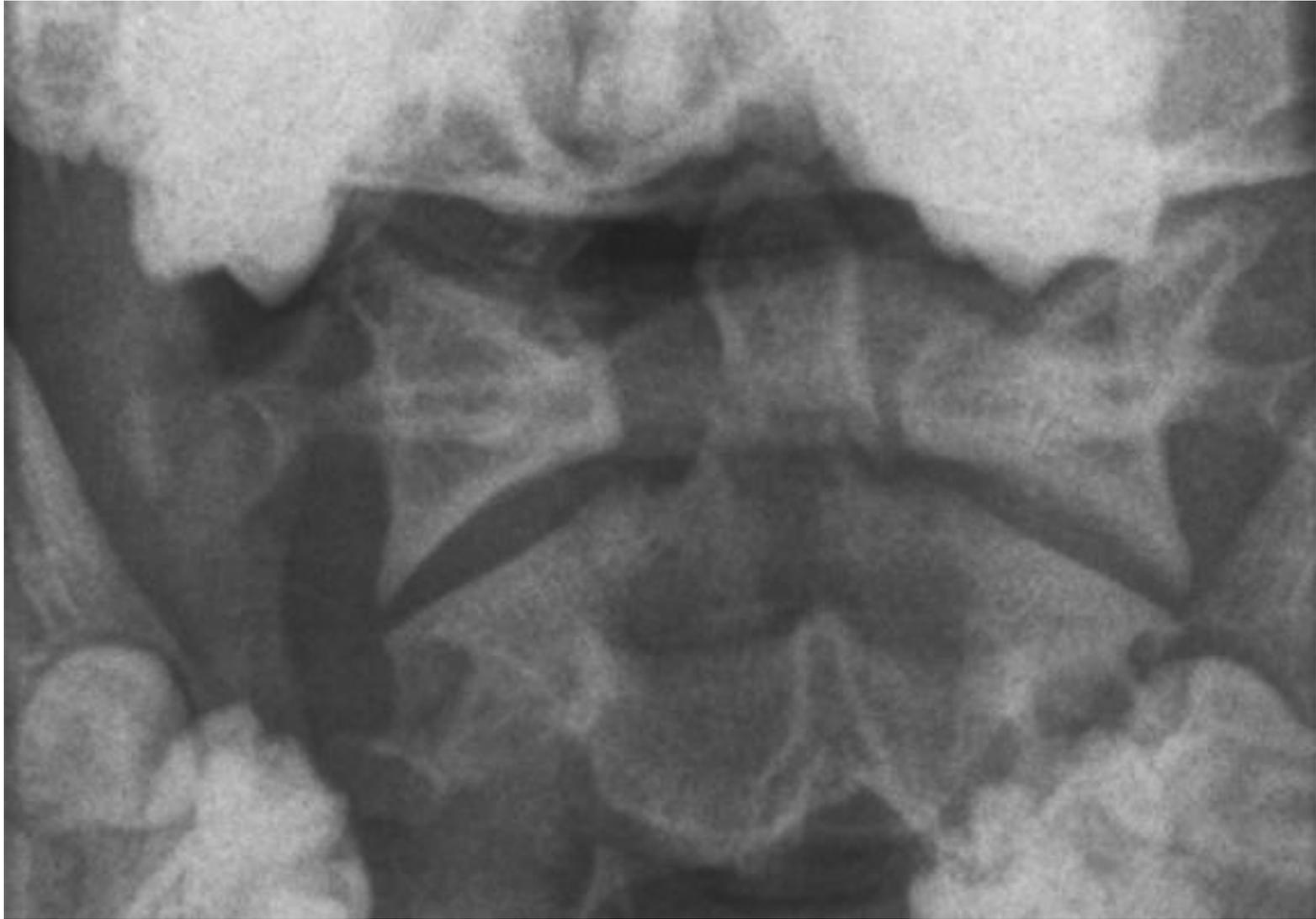

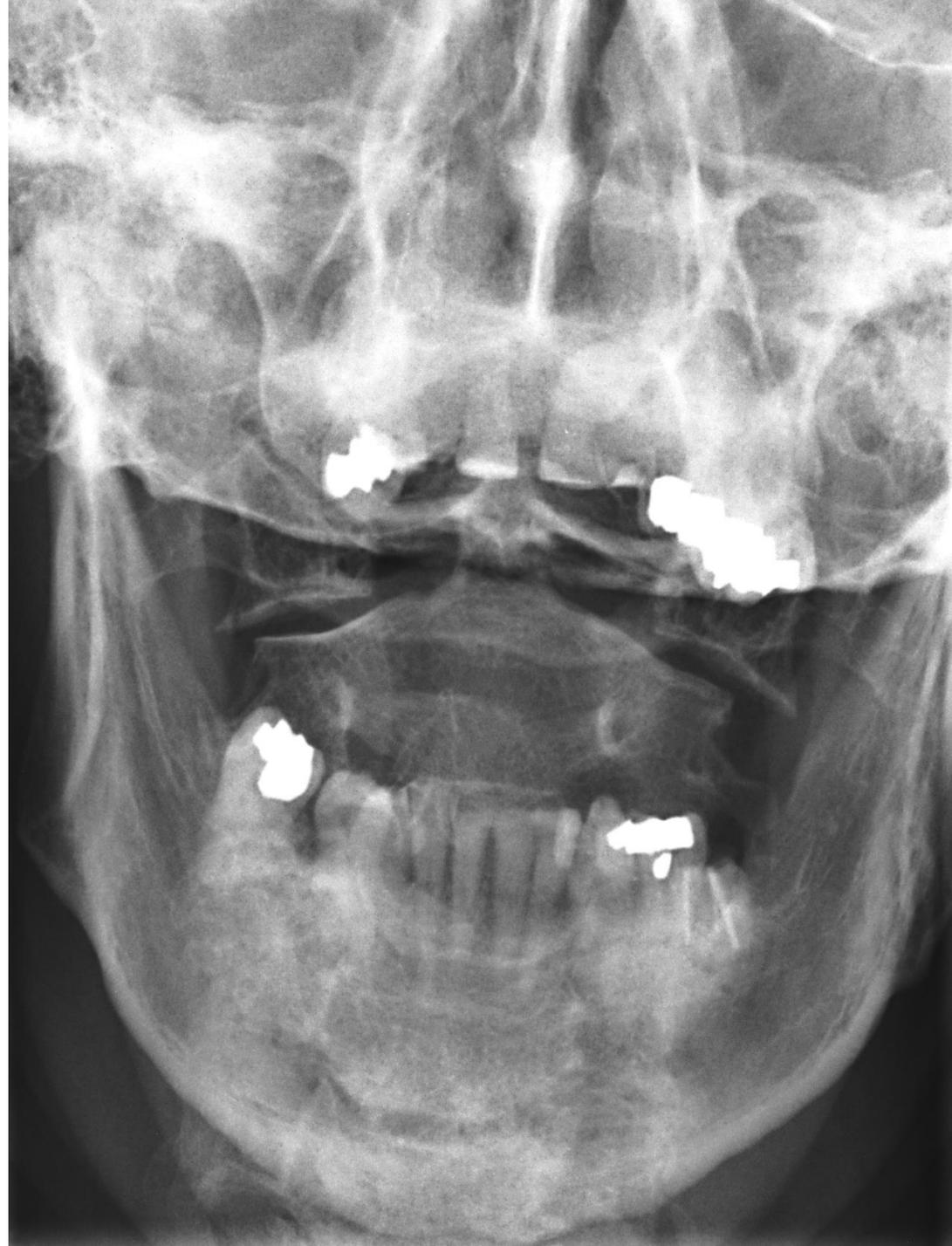

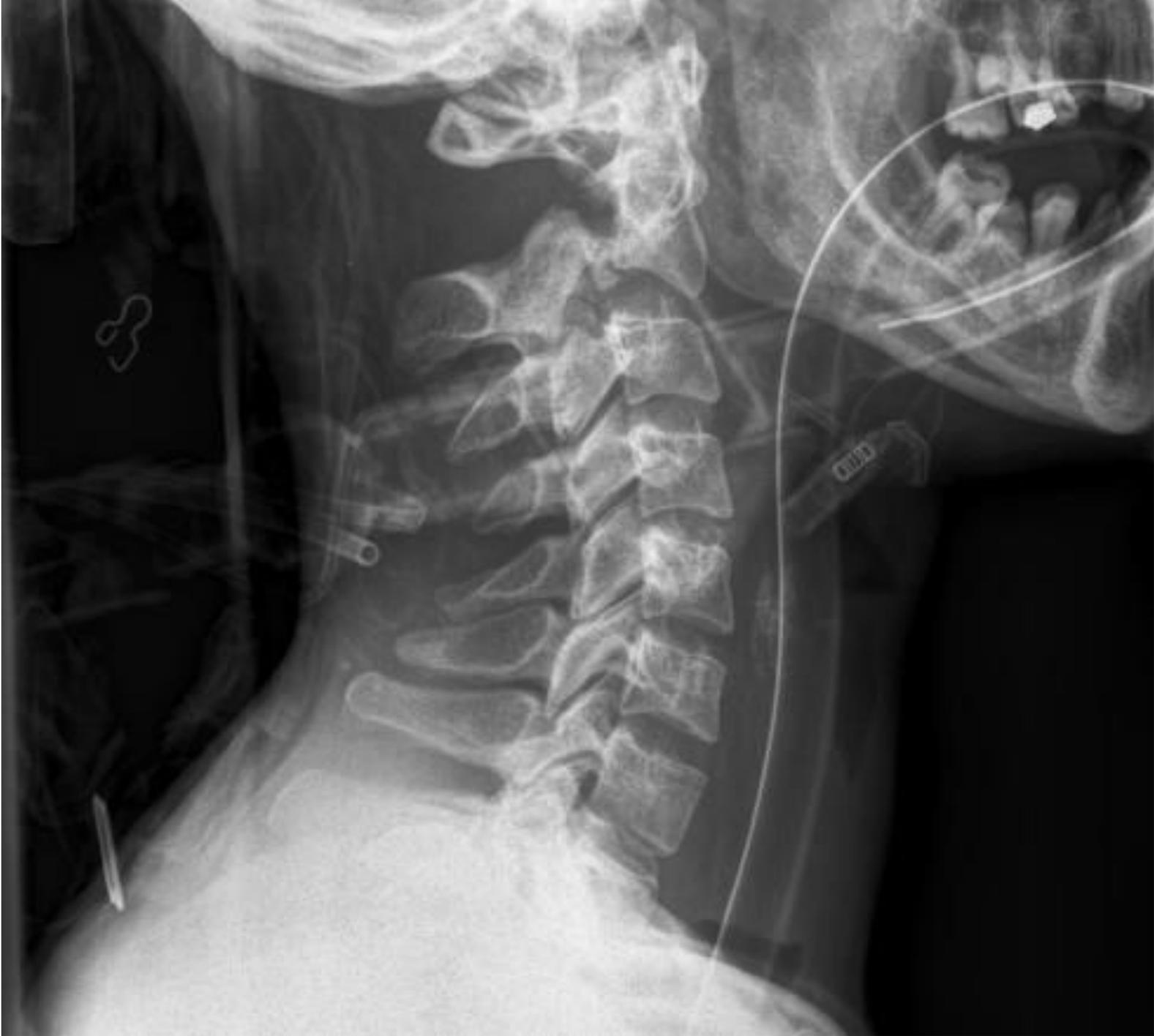

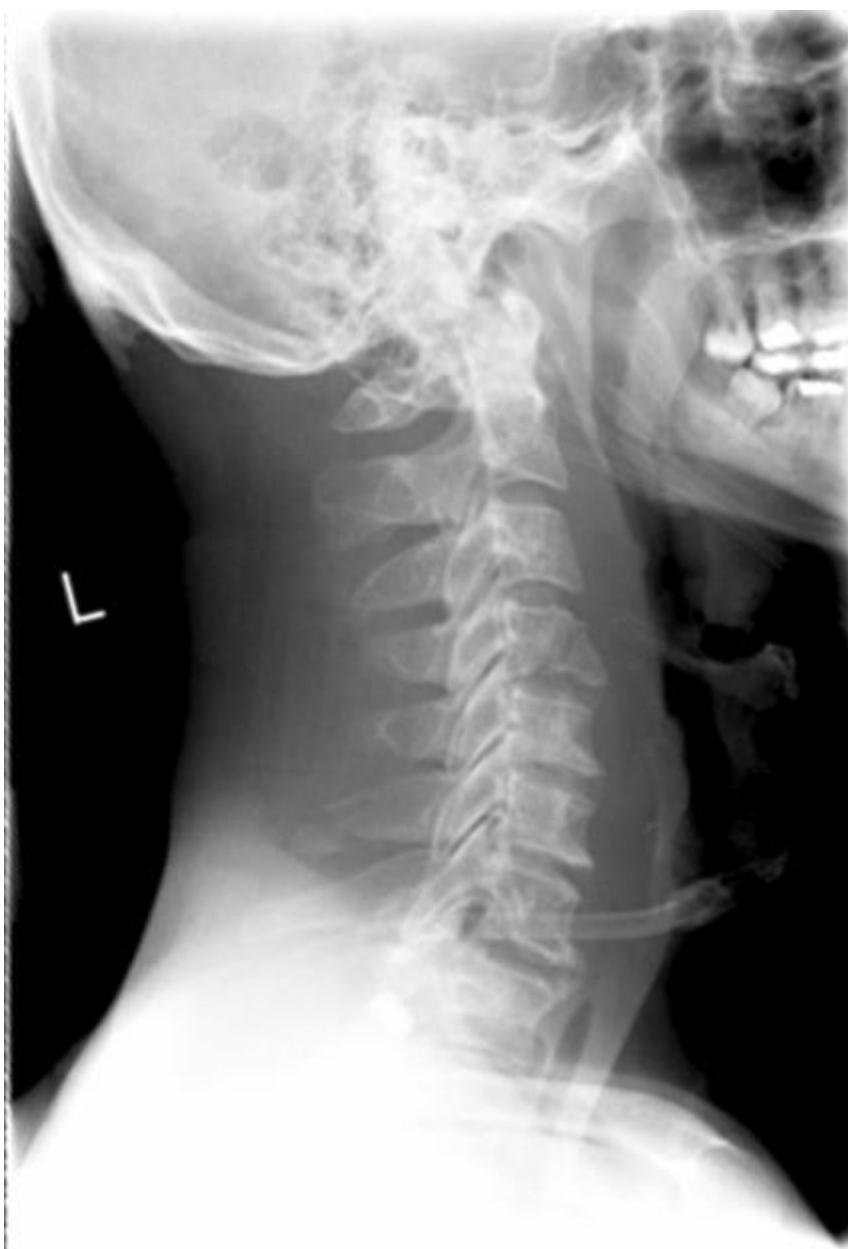

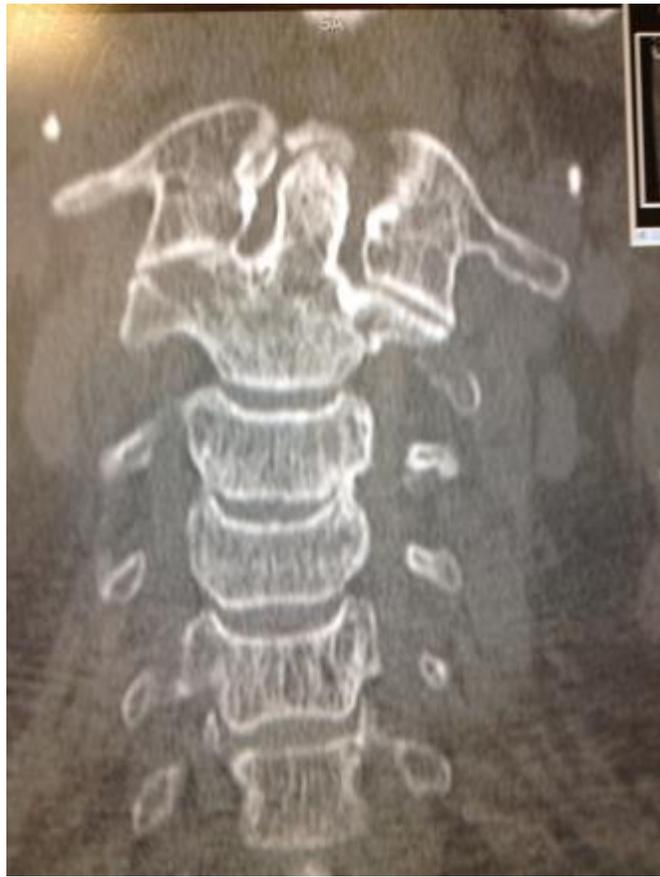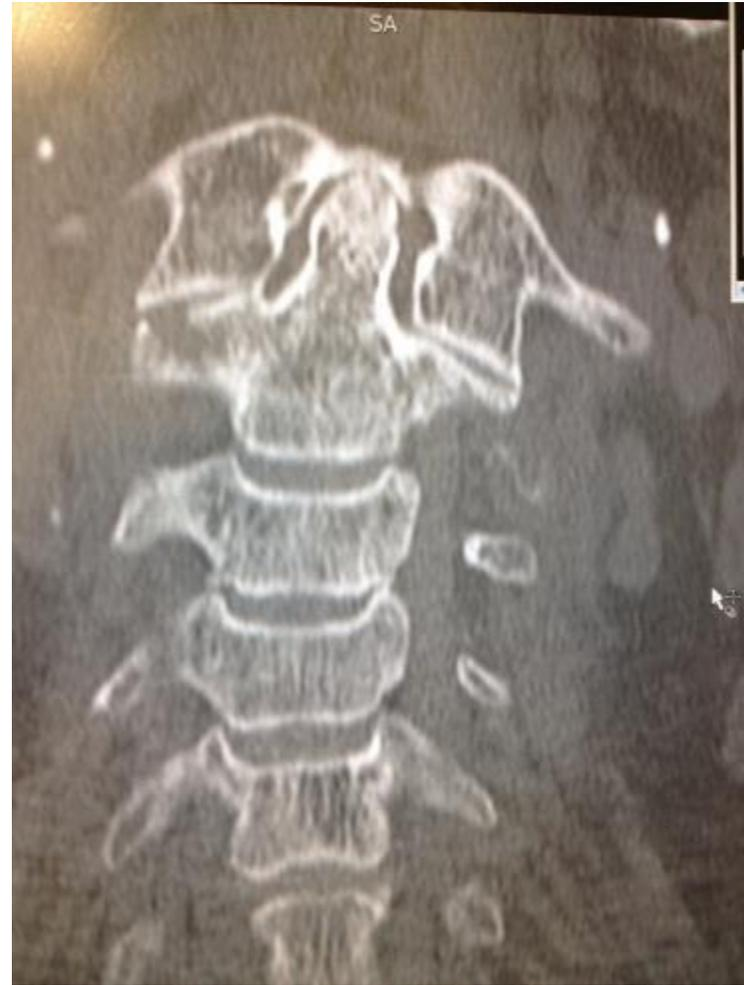



- 53 y/o female that is BIBA after a suicidal attempt
- You are working in a not trauma level hospital
- When you see the patient, she has the following injury....

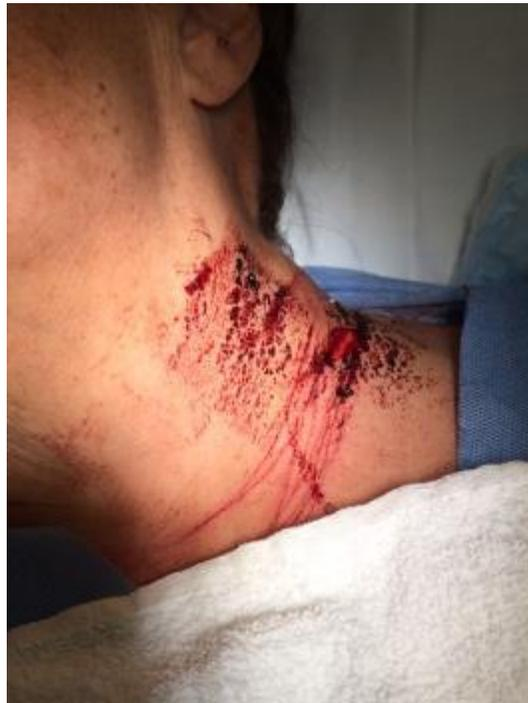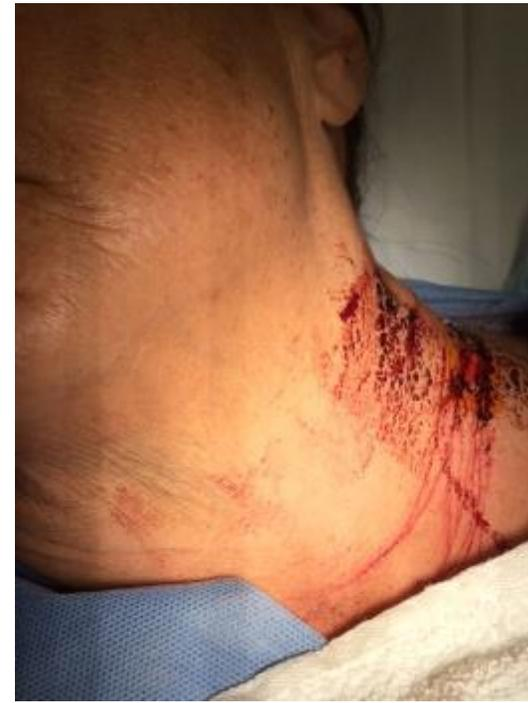

# WHAT SHOULD YOU DO NEXT?

- Explore/probe it to see how deep?
- Call surgery?
- Repair it?
- Go to the bathroom?
- By the way, she has an expanding hematoma



- Remember always AcBC's
- Intubate is needed
- Control the bleeding
- Decide what zone are the injuries
- Do not probe/explore; platysmus involved?
- Do not remove any penetrating injury that most likely is “clogging” the bleeding

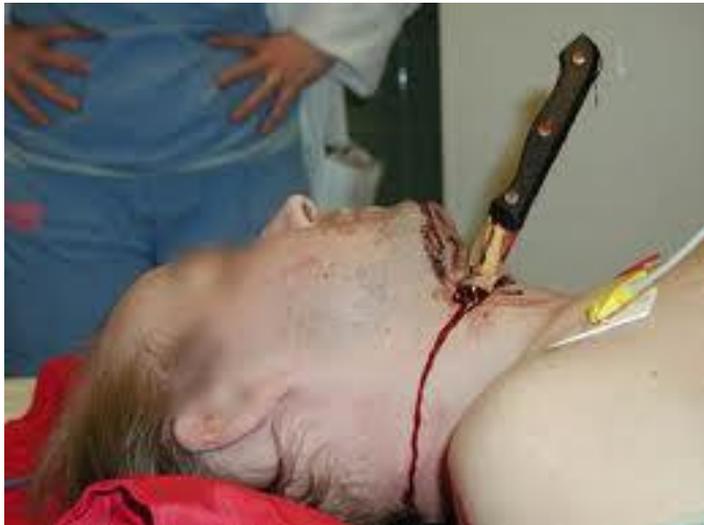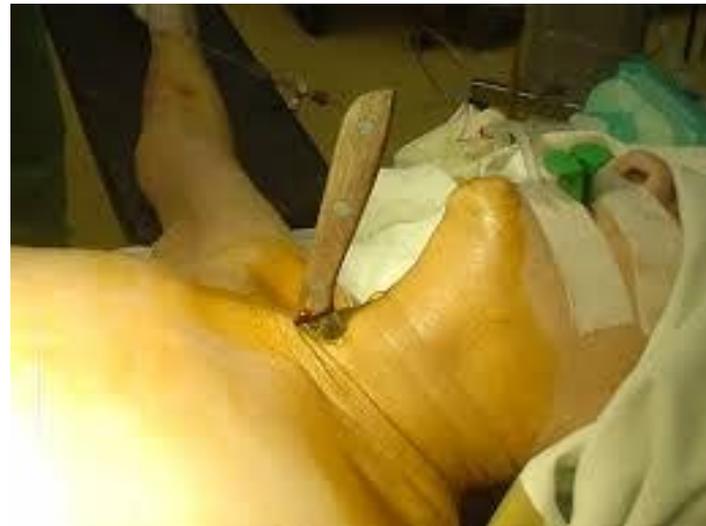

Zone 3

Zone 2

Zone 1

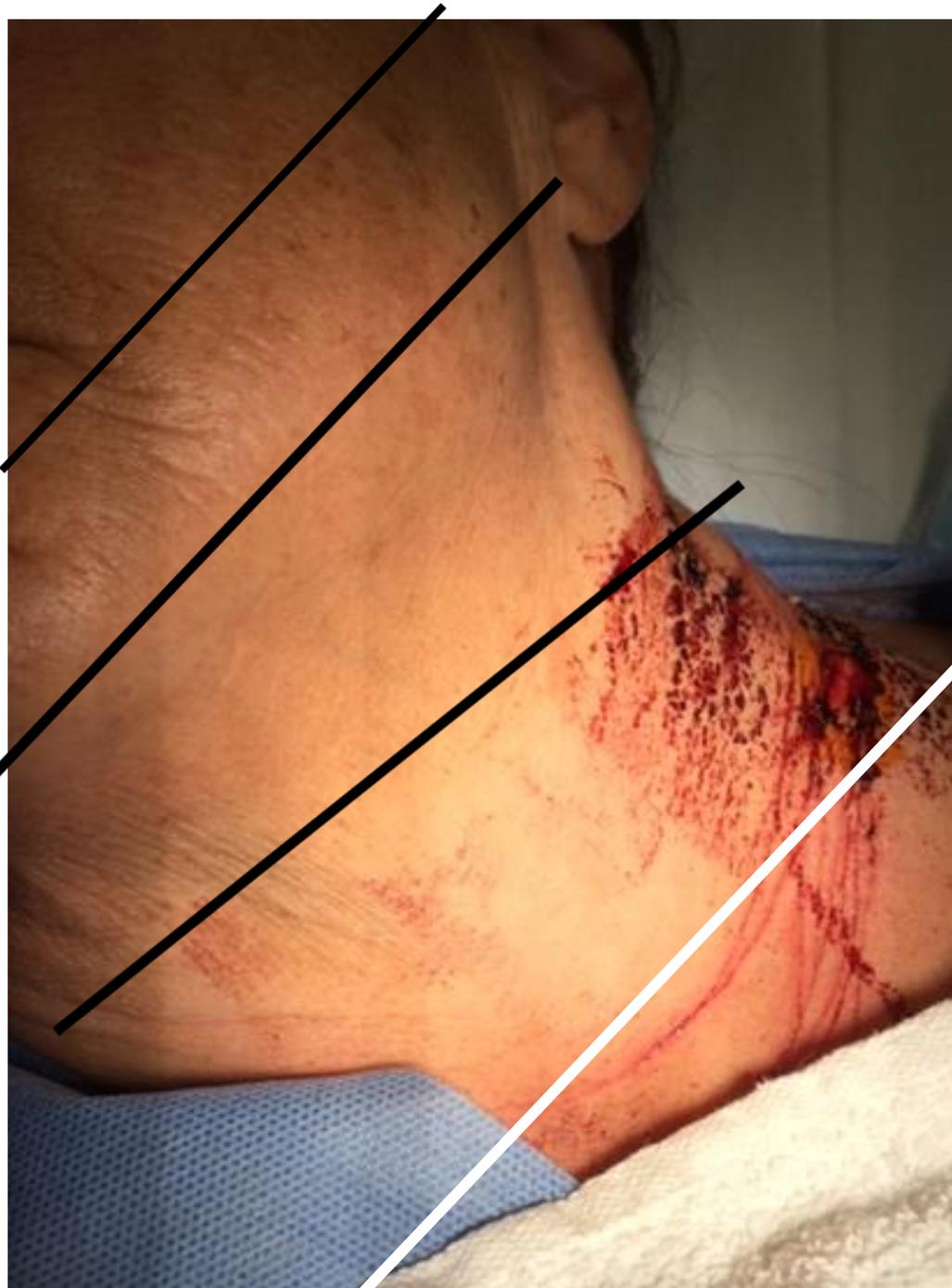

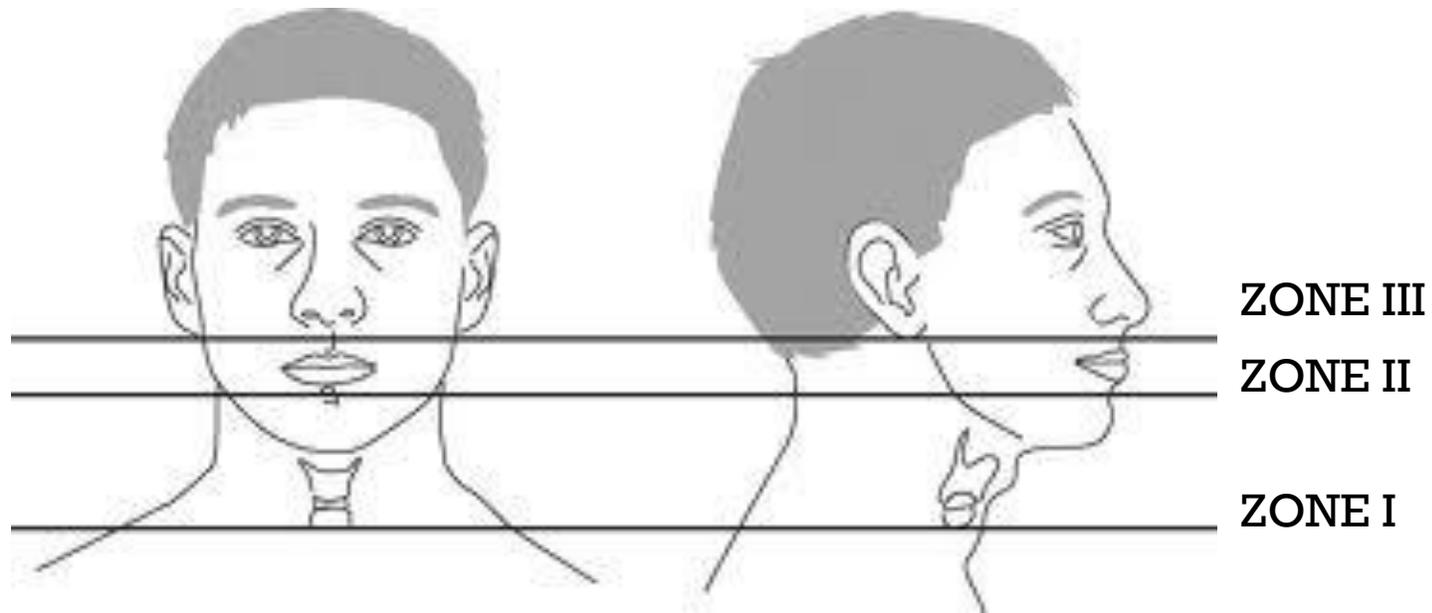

ZONE III

ZONE II

ZONE I



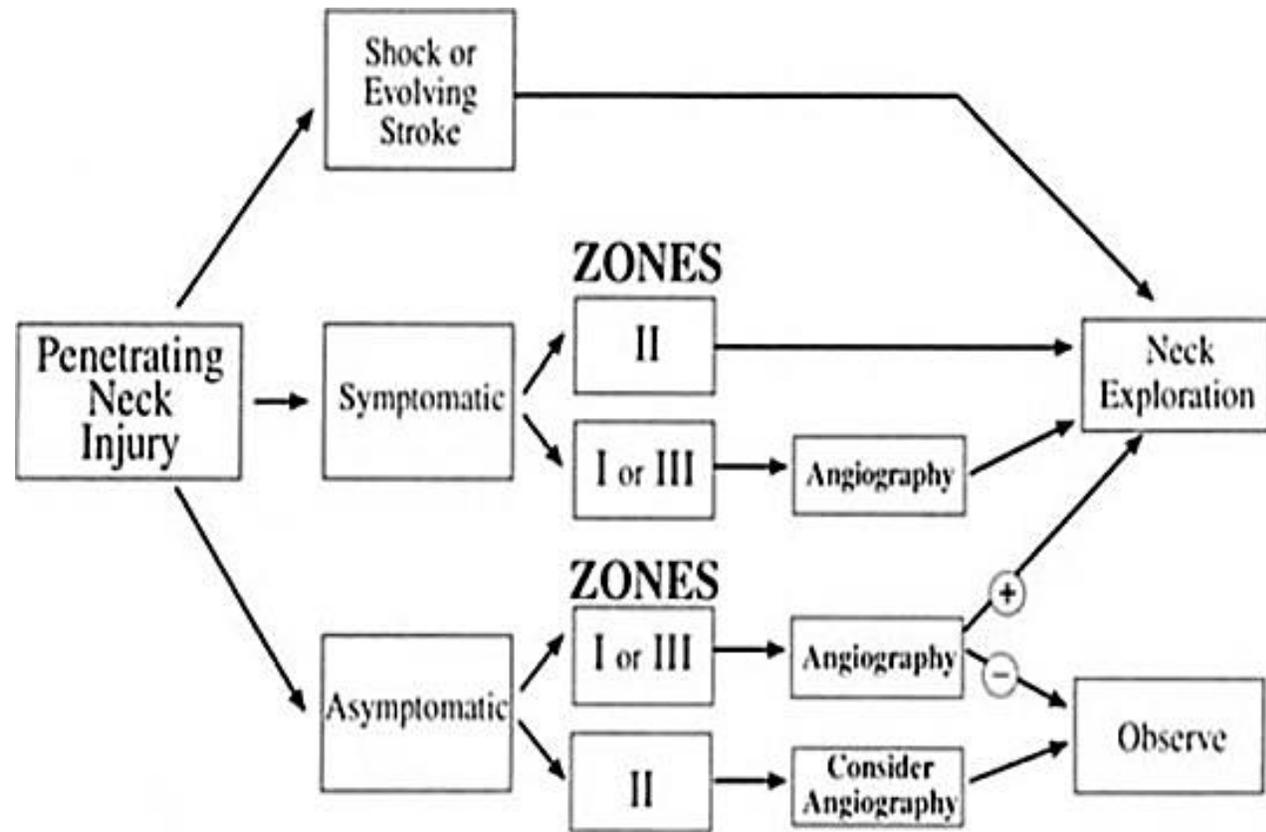

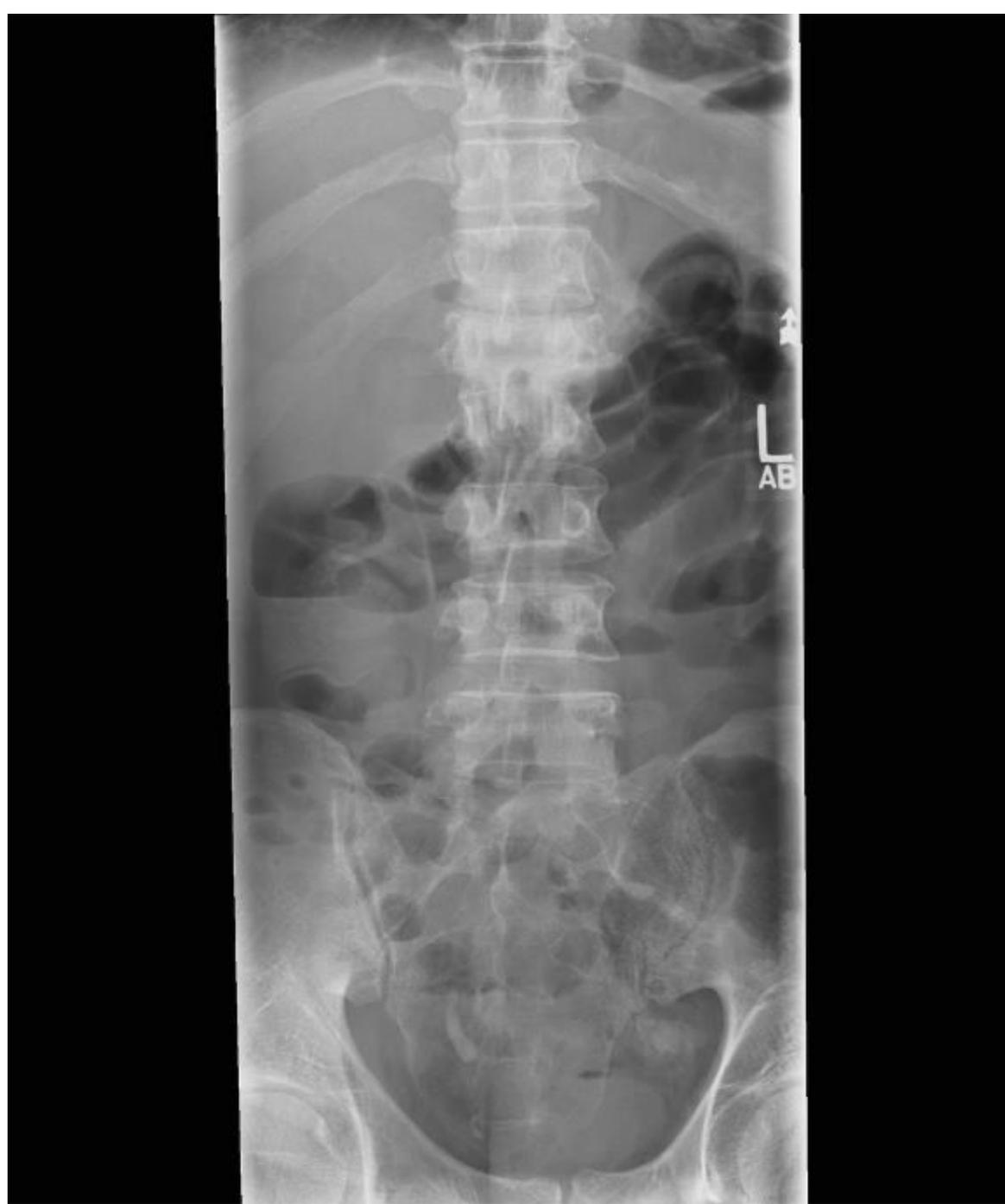

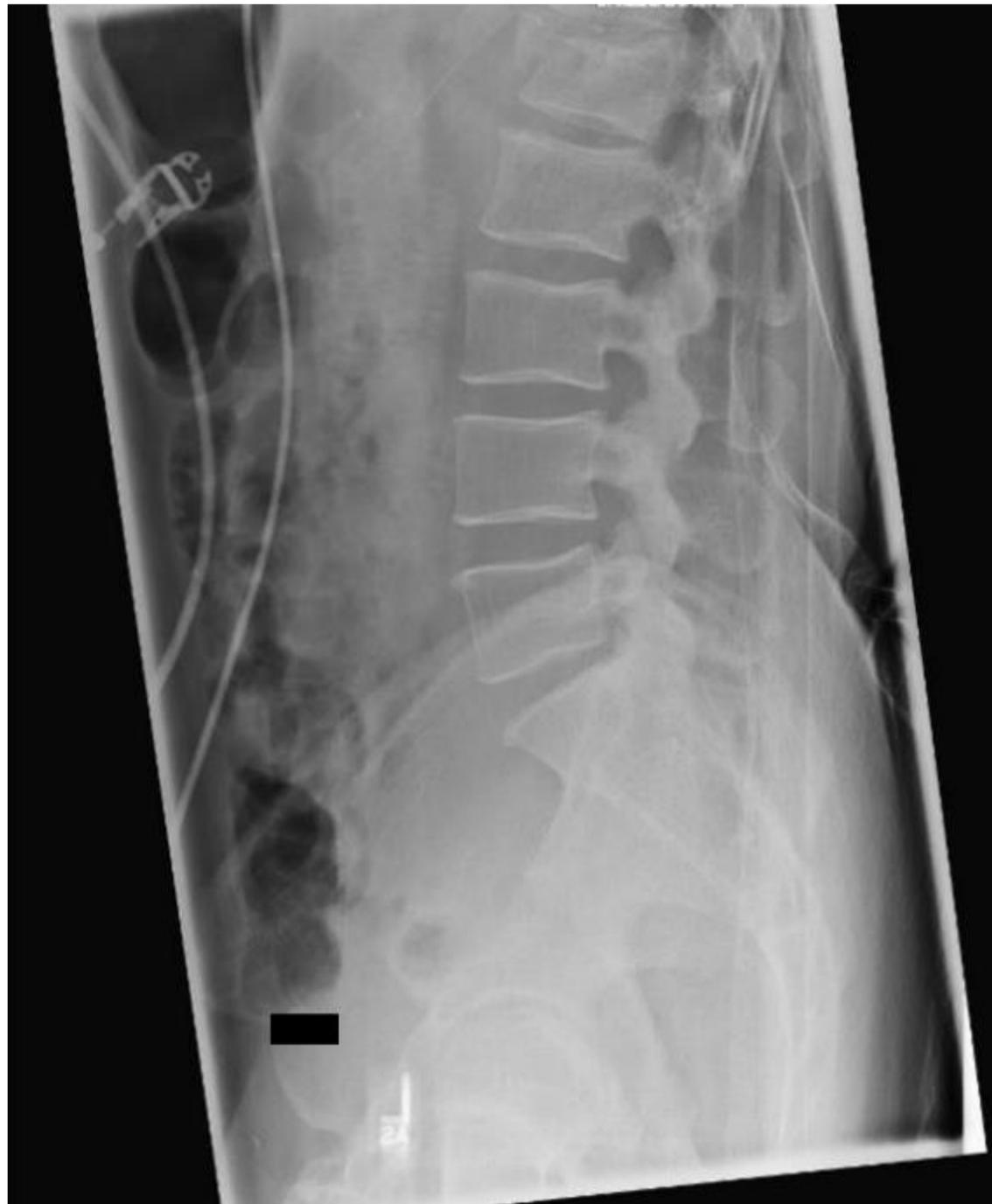



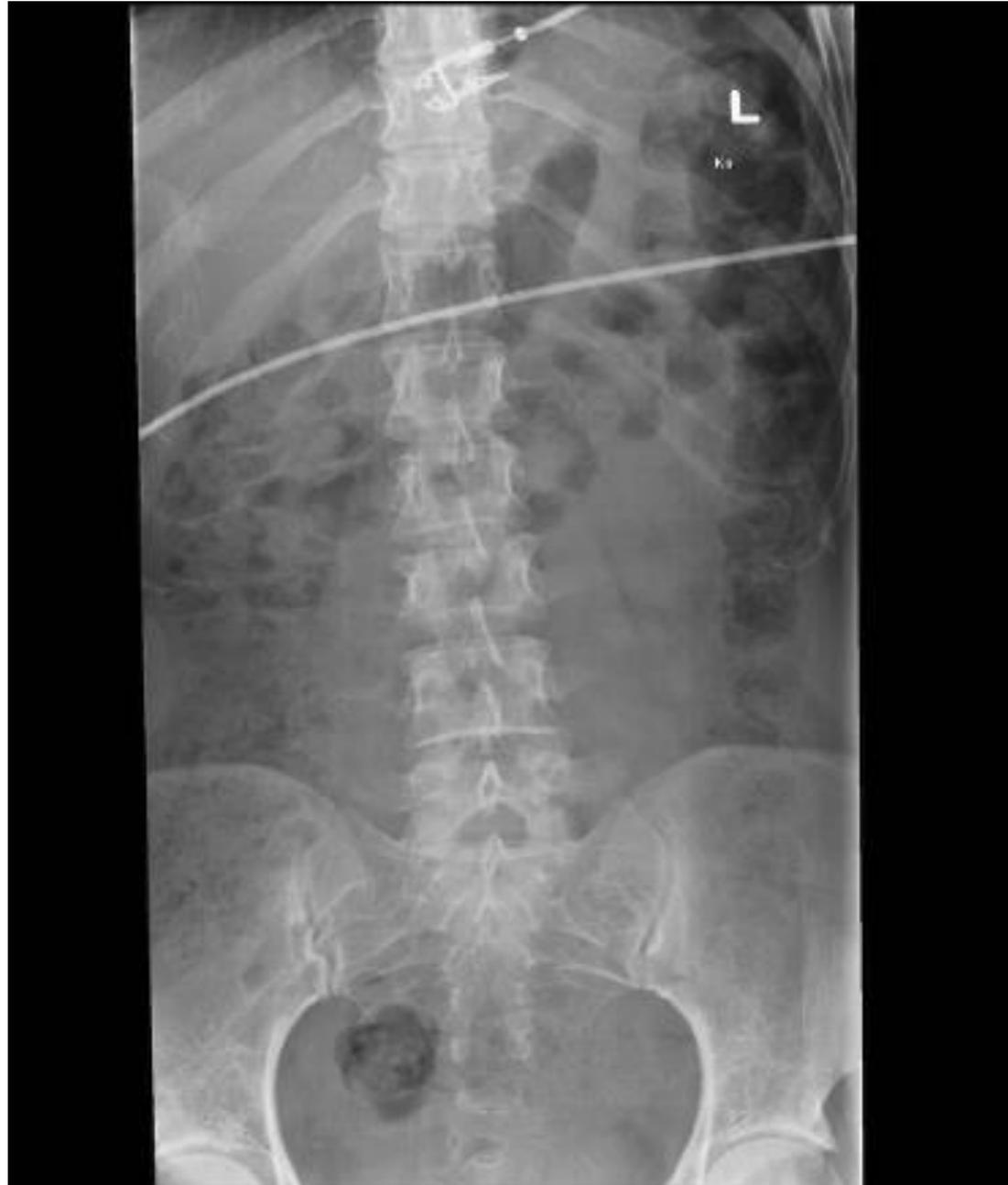

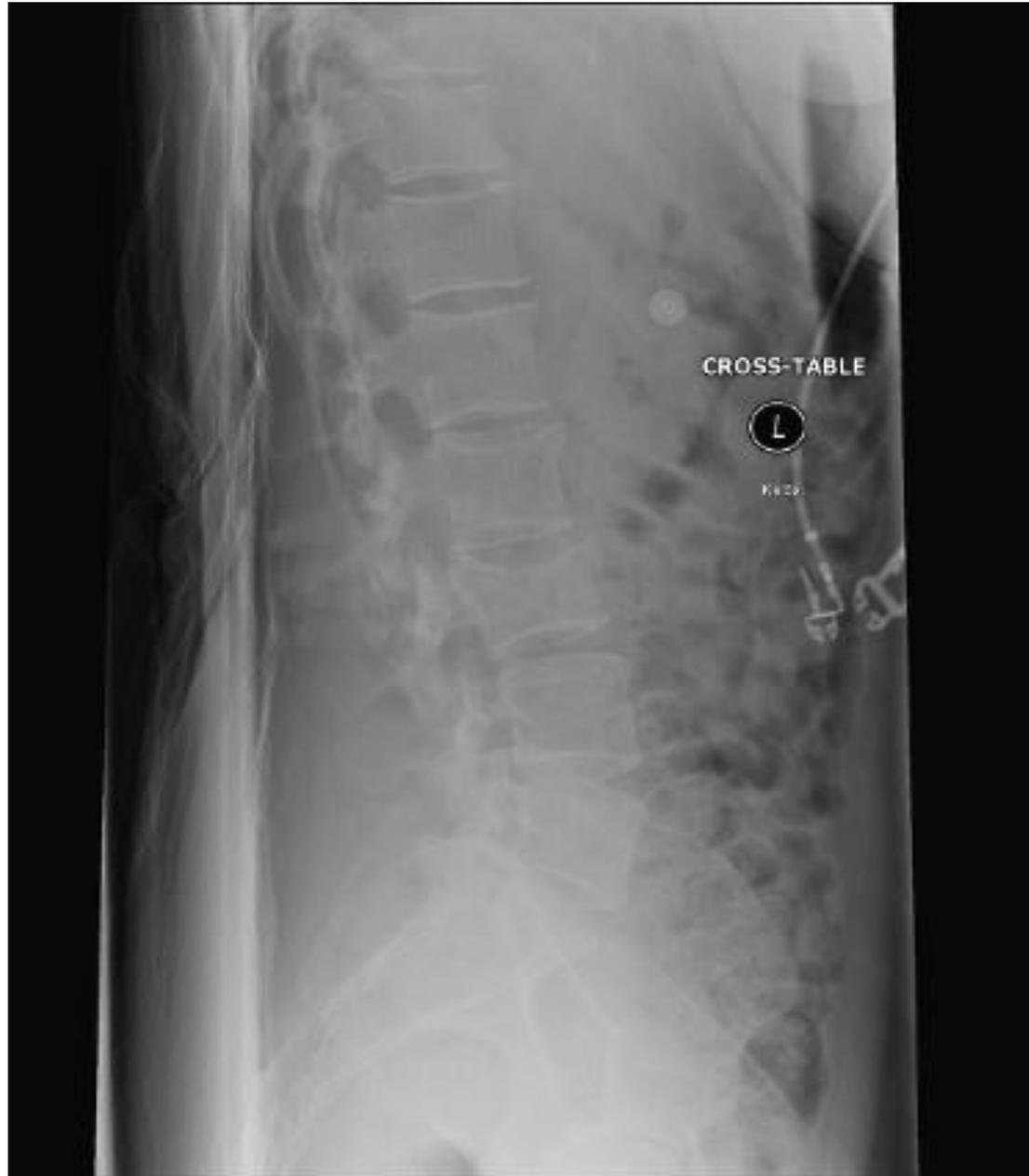

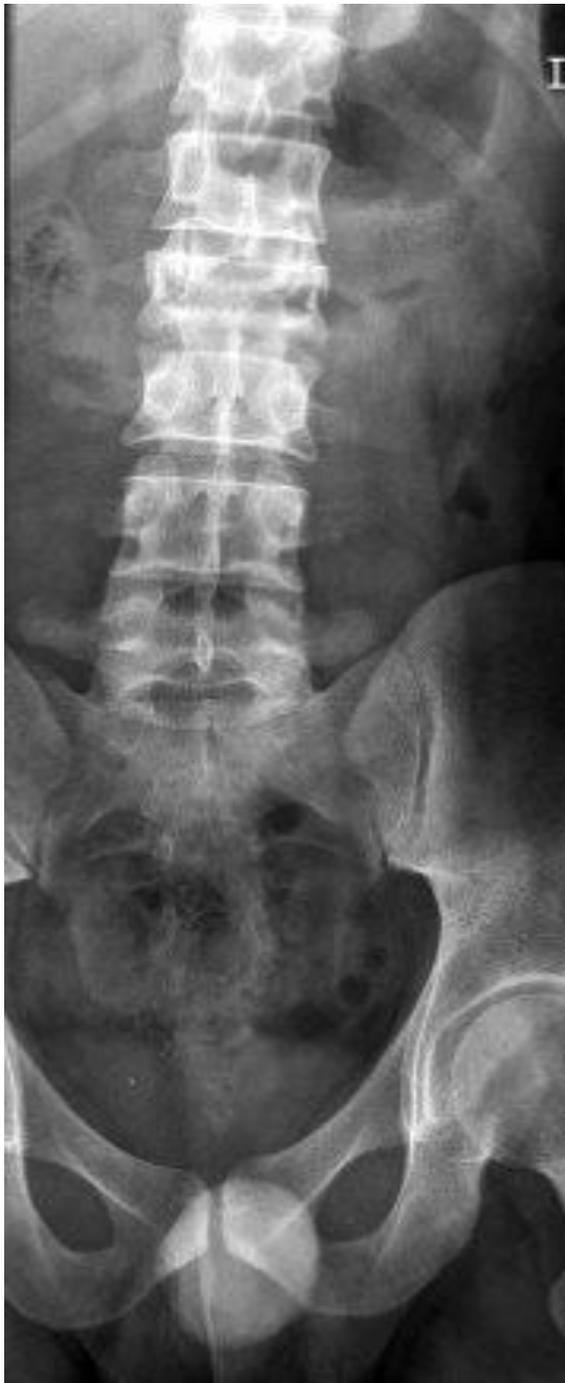

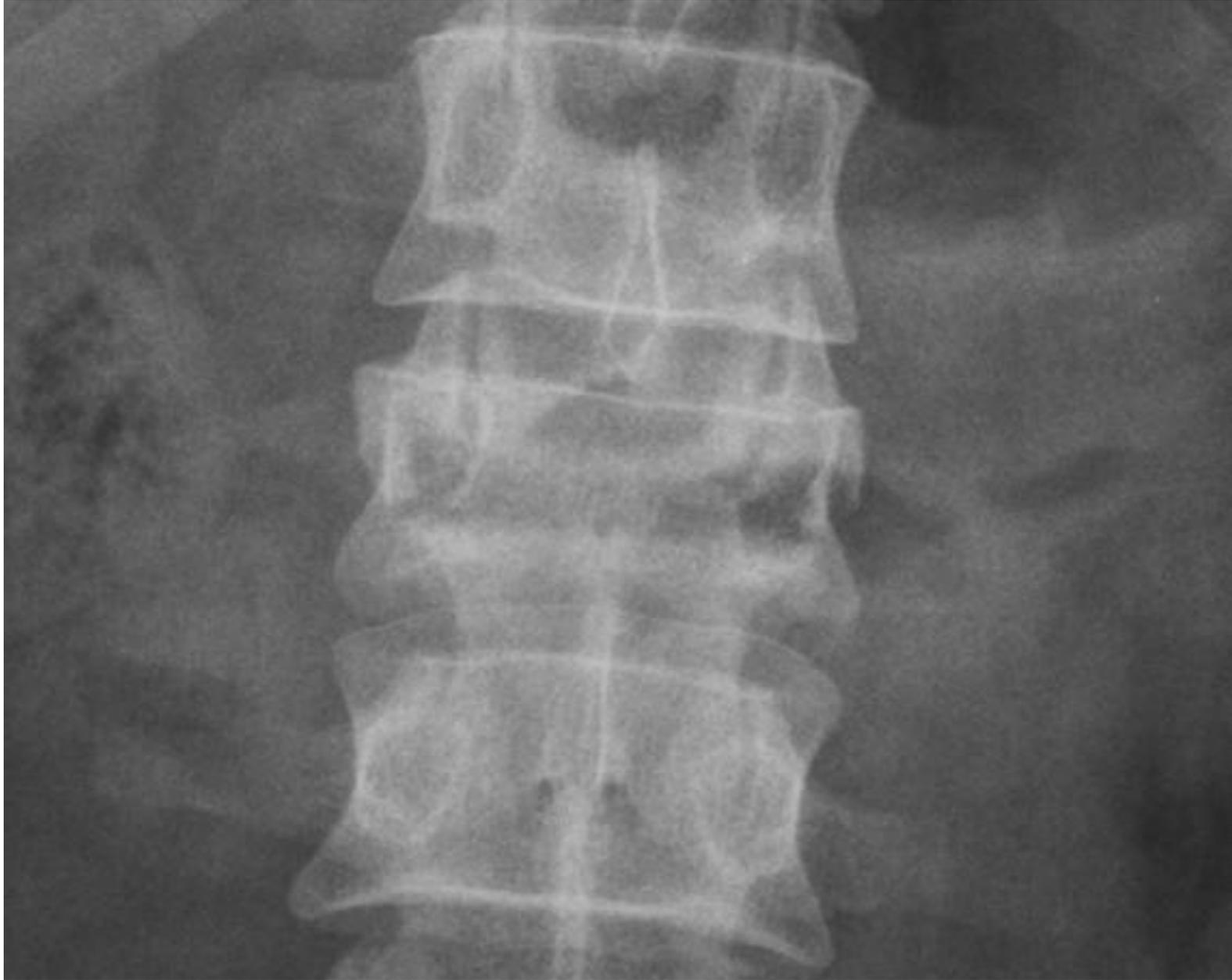

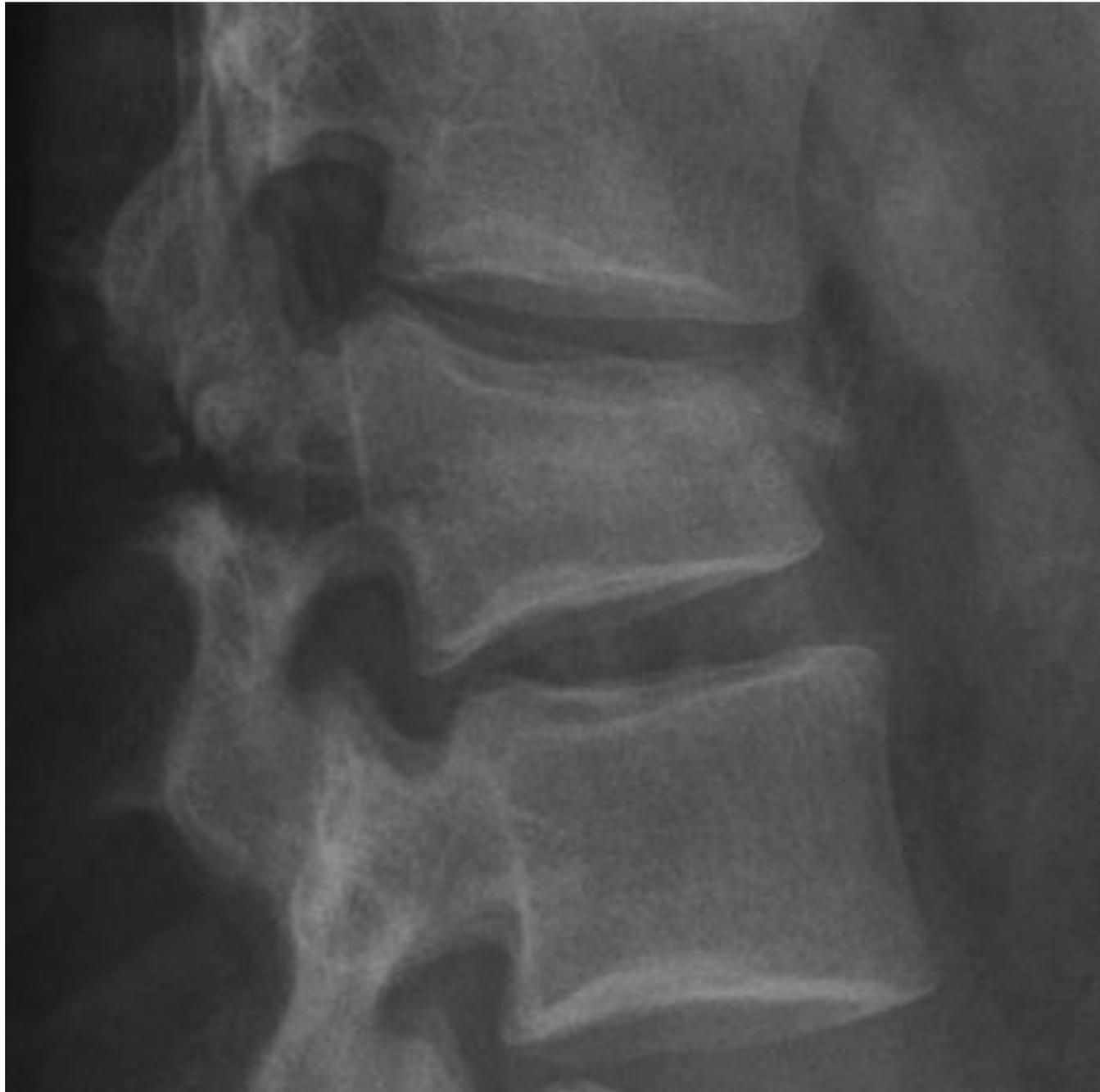

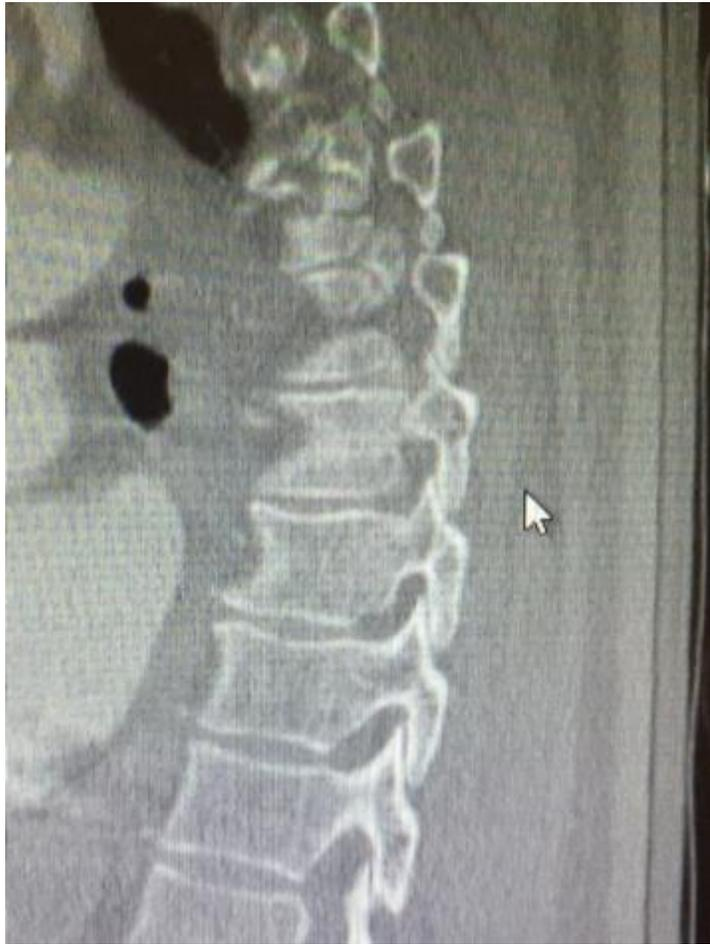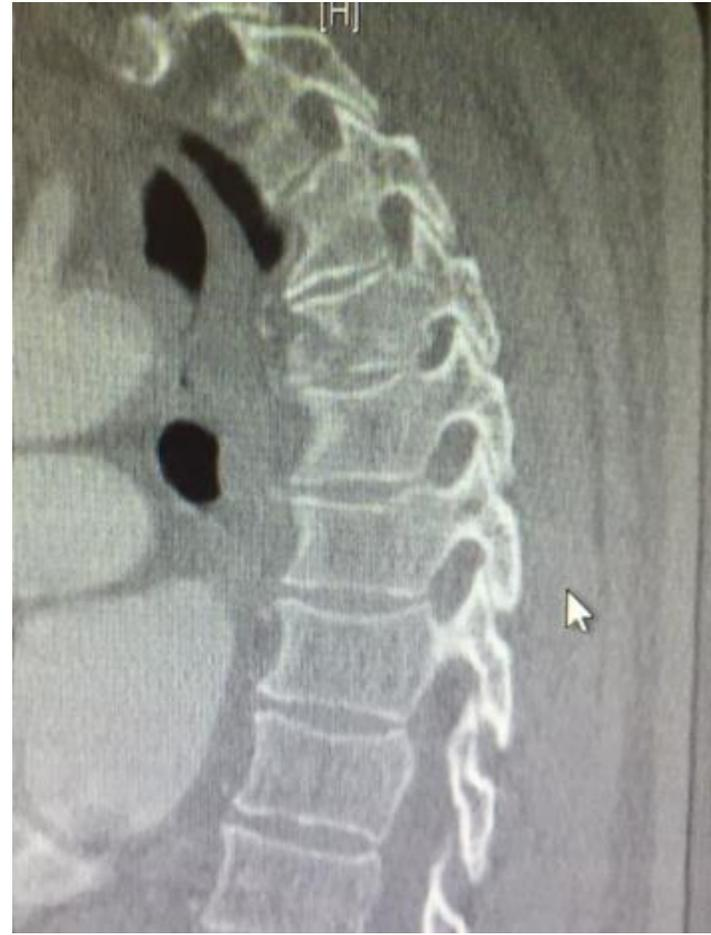



# CHEST TRAUMA

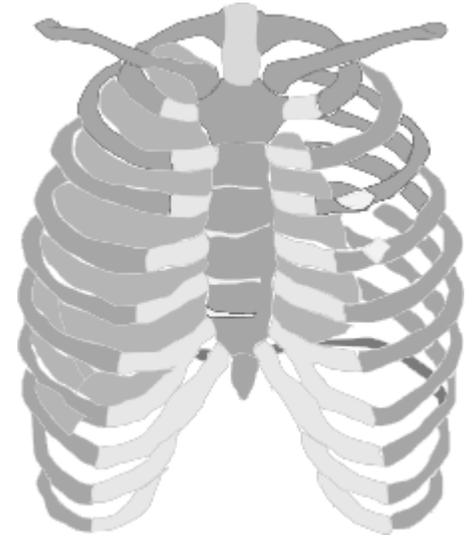

# THORACIC TRAUMA

- Life-threatening thoracic injury can result from airway obstruction, tracheal bronchial tree injury, tension pneumothorax, open pneumothorax, massive hemothorax, and cardiac tamponade.
- Patients with tension pneumothorax who are spontaneously breathing generally present with tachypnea, air hunger, and desaturation.
- Most of these injuries can be managed through relatively simple maneuvers such as airway control or decompression of the chest.





# THORACIC TRAUMA

- Successful decompression is dependent on the needle reaching the thoracic cavity, the patency of the catheter, and the correct identification of the appropriate landmarks.
- Increasing chest wall thickness has led to recommendations to use longer angiocatheters to ensure successful access to the thoracic cavity.



# THORACIC TRAUMA

- Studies of both prehospital and hospital providers have demonstrated that though landmarks can be appropriately recited, they are not always accurately identified.
- Cadaver studies have shown improved success in reaching the thoracic cavity when the fourth or fifth intercostal space mid-axillary line is used instead of the second intercostal space mid-clavicular line in adult patients.
- ATLS now recommends this location for needle decompression in adult patients.



# THORACIC TRAUMA

- Needle decompression can fail to improve clinical decompensation in patients who have hemothorax or in whom the angio-catheter has kinked.
- Performing a finger thoracostomy can ensure adequate decompression of the chest and eliminate tension pneumothorax as the cause of decompensation.



# THORACIC TRAUMA

- Evidence-based research and clinical experience indicate that size matters with respect to the optimal size chest tube required to drain a hemothorax. Prospective analysis has shown 28–32 F to effectively drain hemothorax without resulting in increased retained hemothorax.
- The focused abdominal sonography for trauma (also known as FAST) technique has been modified to include evaluation of the thoracic cavity for the presence of air. It can aid in the rapid diagnosis of pneumothorax in the emergency department.



# THORACIC TRAUMA

- The presentation and treatment of blunt aortic injury has evolved with the use of thoracic computerized tomographic angiography (also known as CTA) to evaluate for blunt aortic injury.
- Hemodynamically normal patients with partial injury are now managed with endovascular techniques. The injury is medically managed by decreasing the heart rate (<80 bpm) and mean arterial pressure (60–70 mm Hg) through the use of beta blockers.



- 27-year-old male brought to trauma center
- Unrestrained driver in high-speed, frontal-impact collision
- Prolonged extrication at scene
- Blood pressure: 90/70; heart rate: 110; respiratory rate: 36
- Initial assessment: GCS score 15, patent airway



# SECTION 5: CHEST TRAUMA

- 25% of deaths from trauma
- 85% can be treated easily
- Mechanism: Blunt and penetrating
- 15% or less requires thoracotomy



# CHEST X-RAYS

## ABCDEFGHI

- Aortic transection / dissection
- Bronchial rupture/Bone
- Cord injury
- Diaphragmatic rupture
- Esophageal tear
- Flail chest
- Gas (pneumothorax)
- Heart injury
- Iatrogenic





# Pneumothorax

**Closed**  
pneumothorax

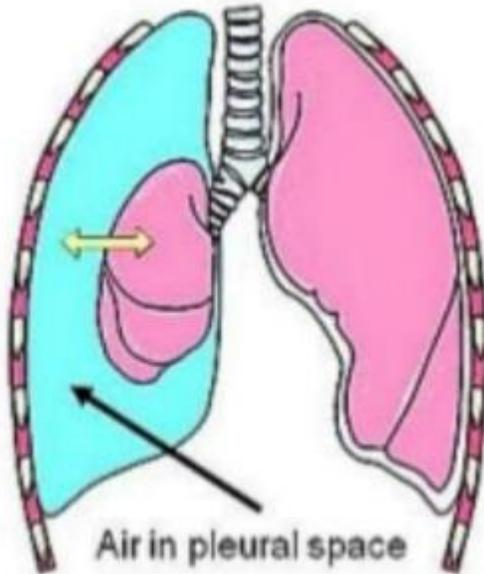

**Open**  
pneumothorax

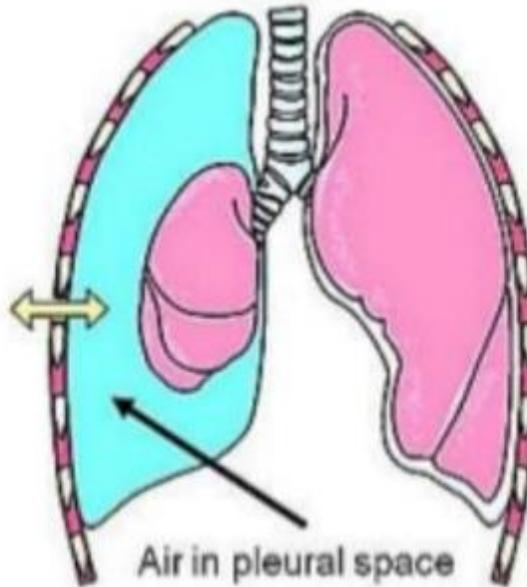

**Tension**  
pneumothorax

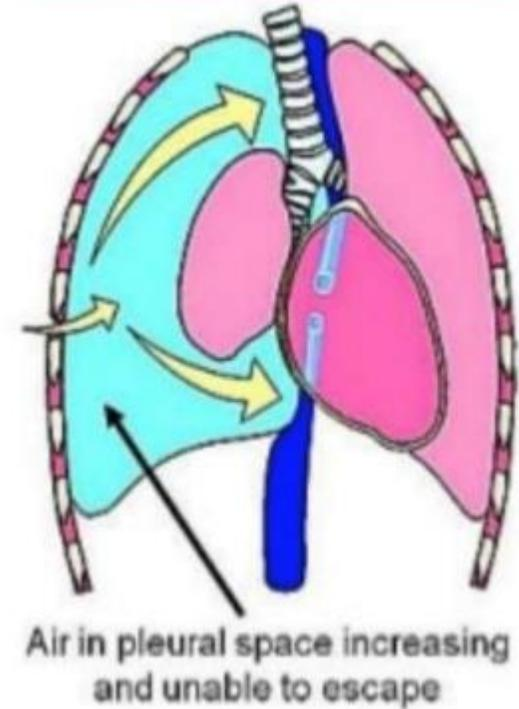

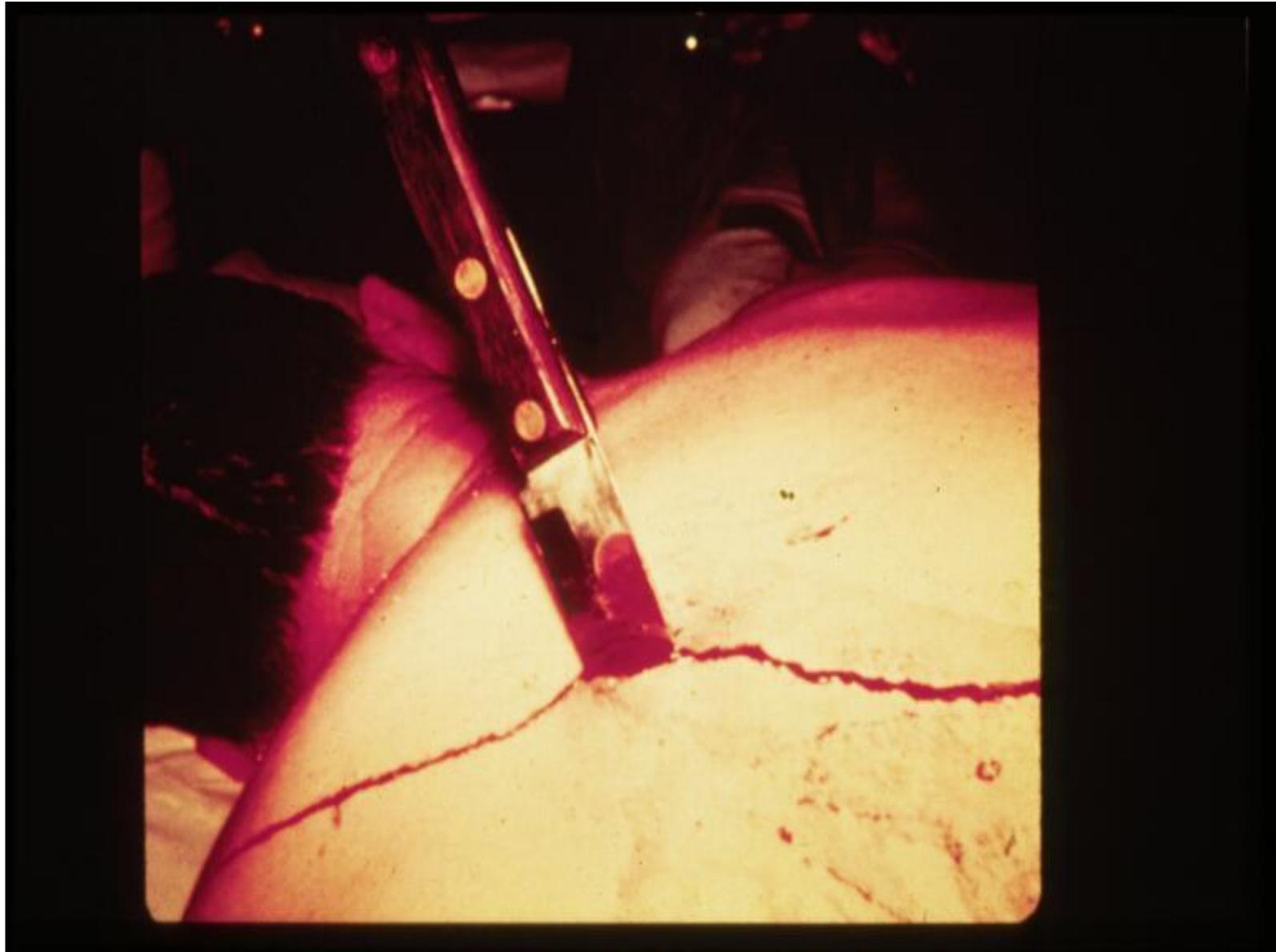

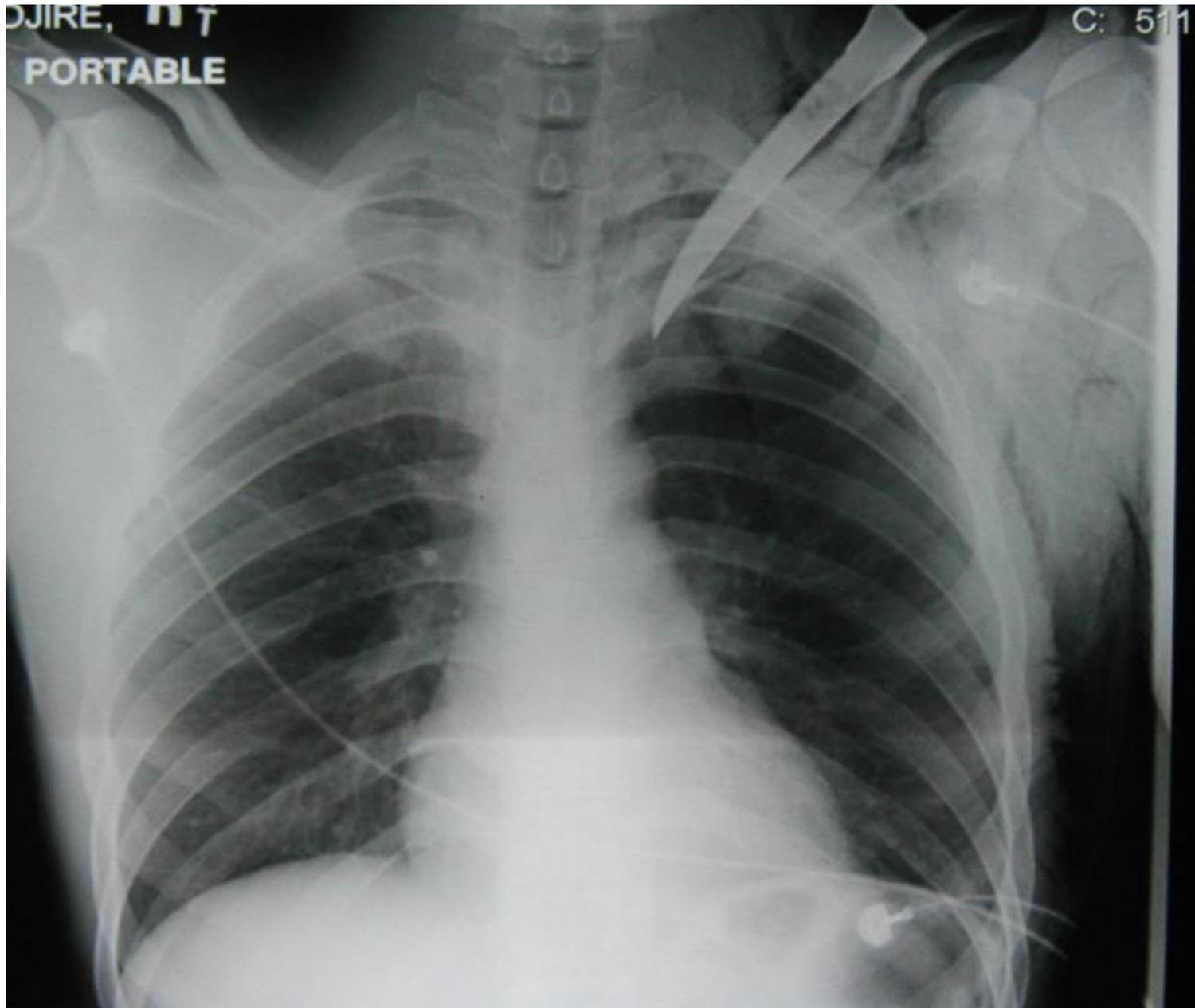

# TENSION PNEUMOTHORAX

- Signs:
  - Shortness of breath
  - Deviated trachea
  - Diminished breath sounds
  - Tympani to percussion of chest
  - Distended neck veins
  - Hypotension



# TENSION PNEUMOTHORAX

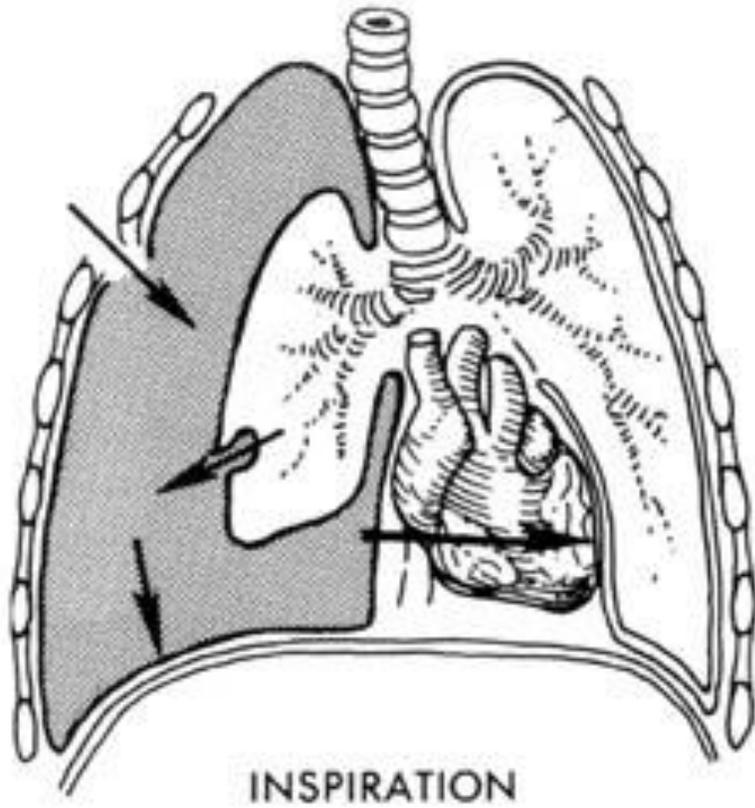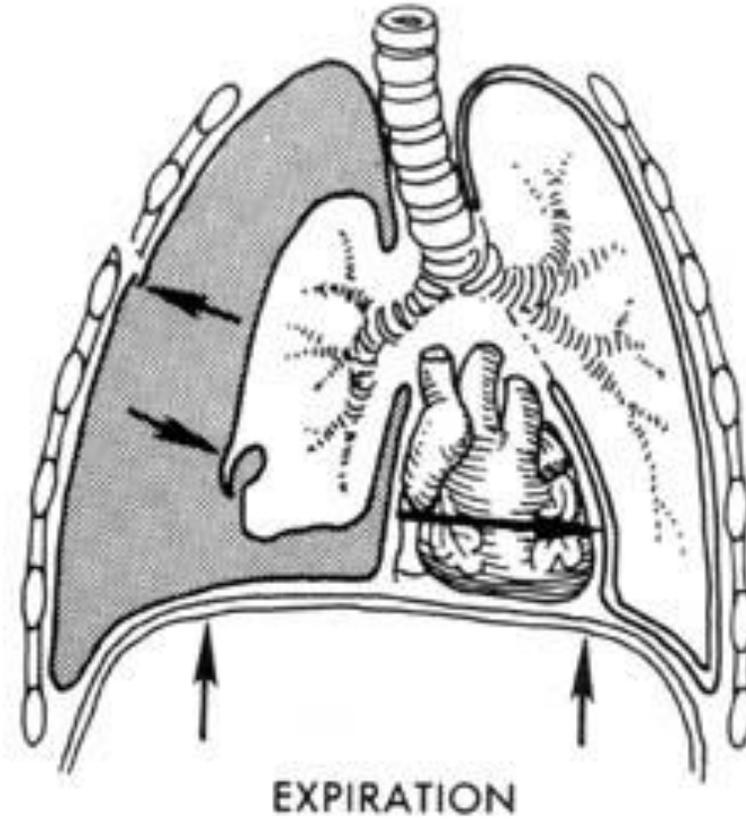

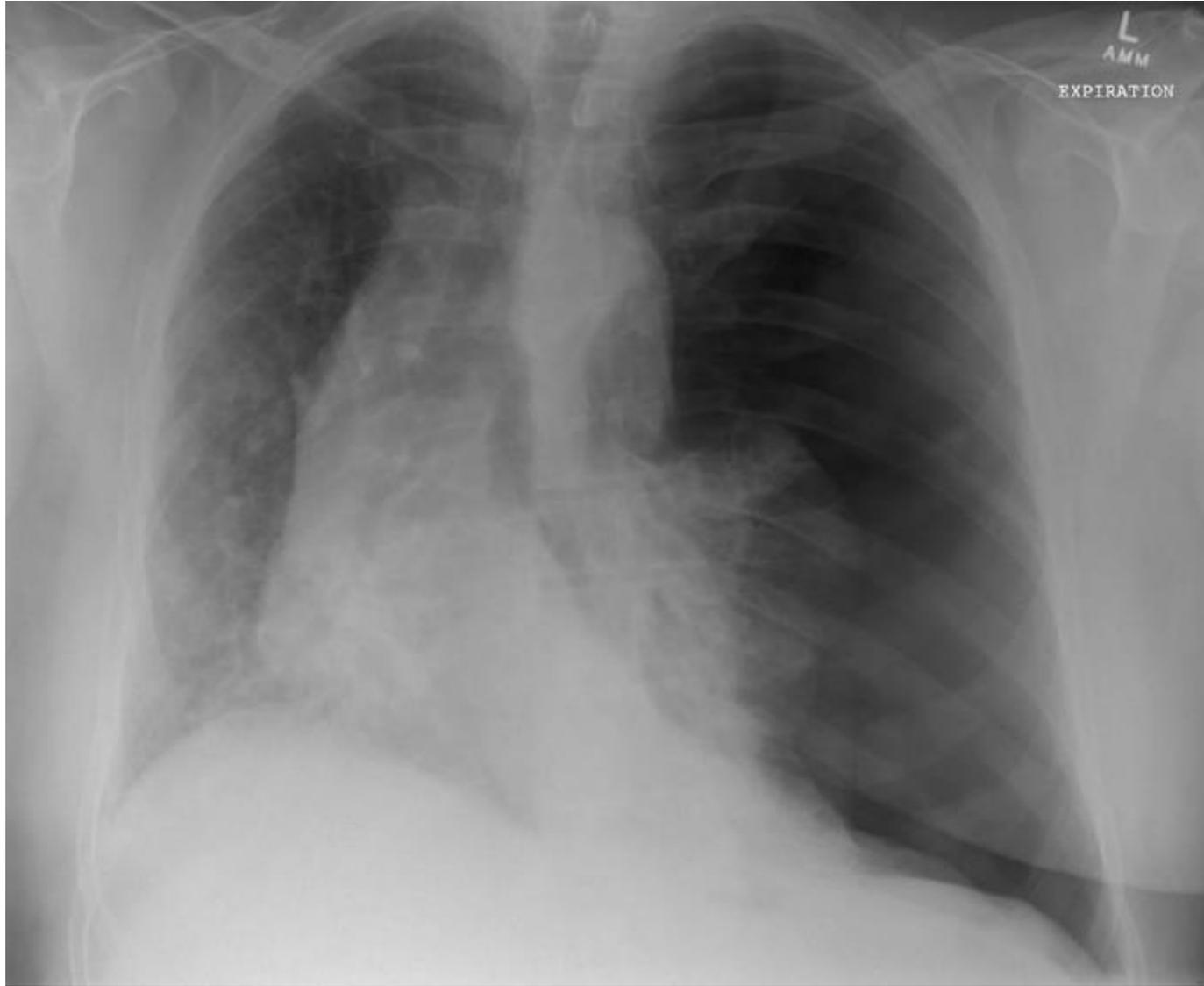

# TENSION PNEUMOTHORAX

- Treatment
  - Don't wait for x-rays
  - Needle decompression
  - Chest tube



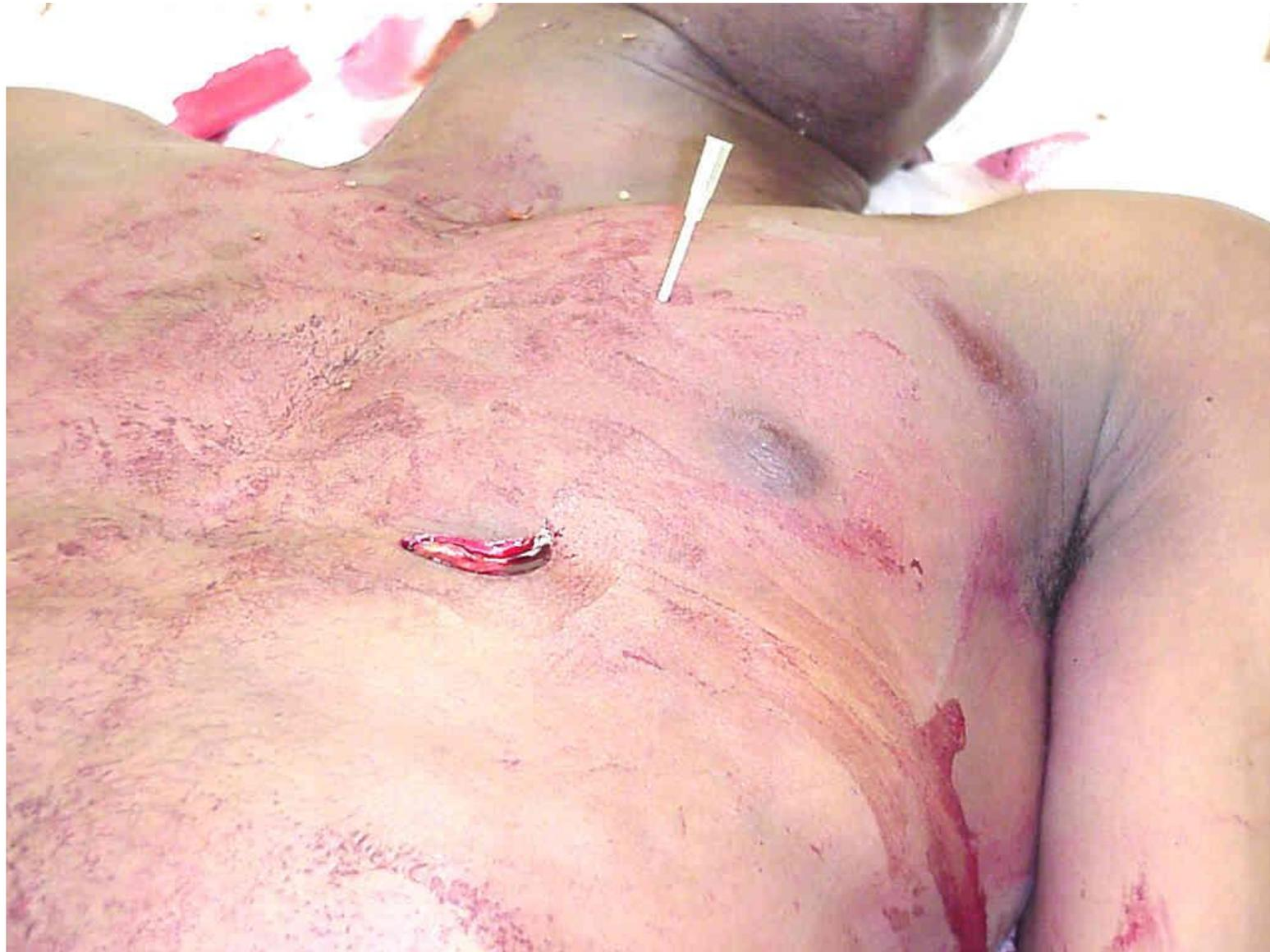



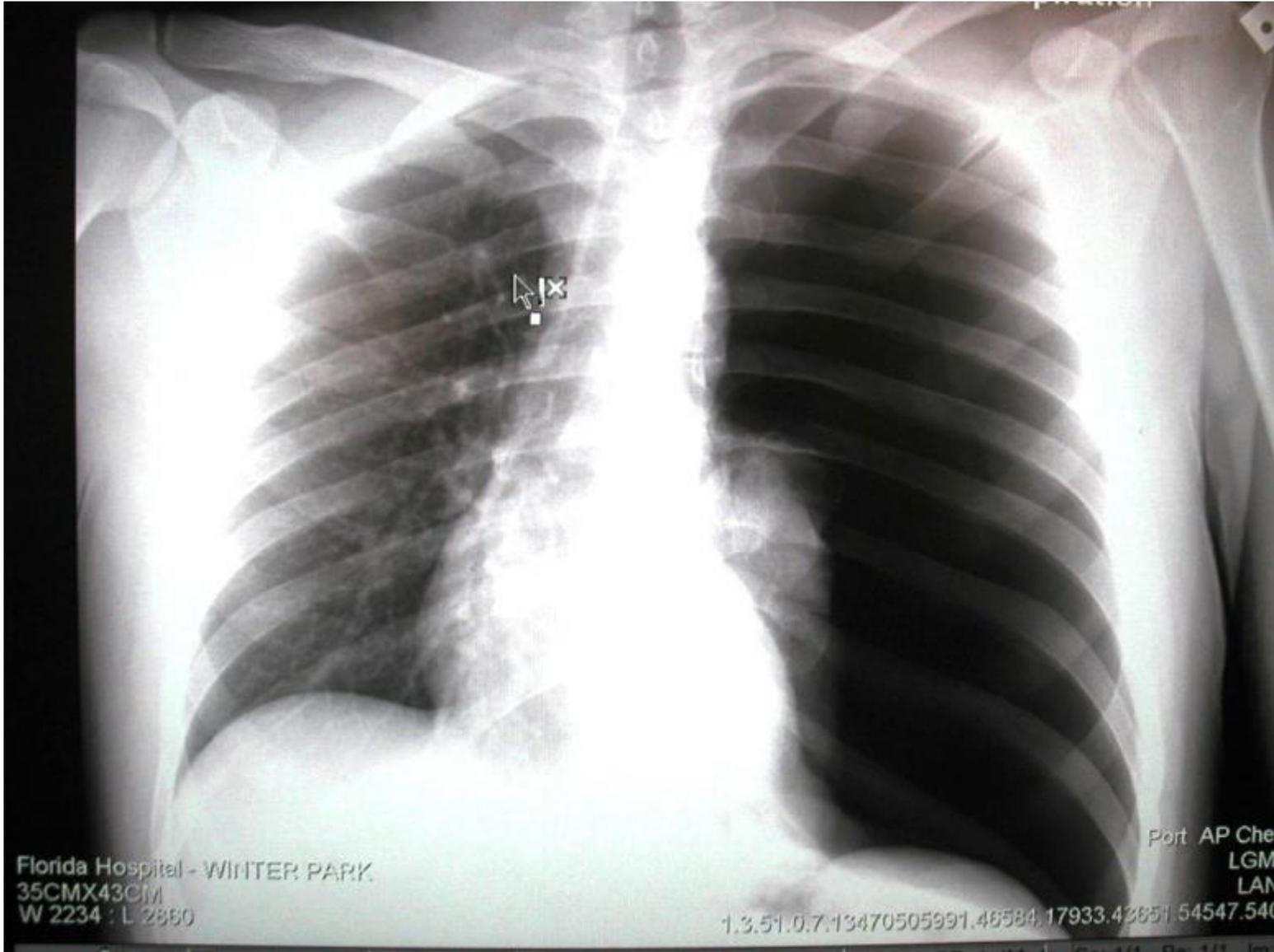

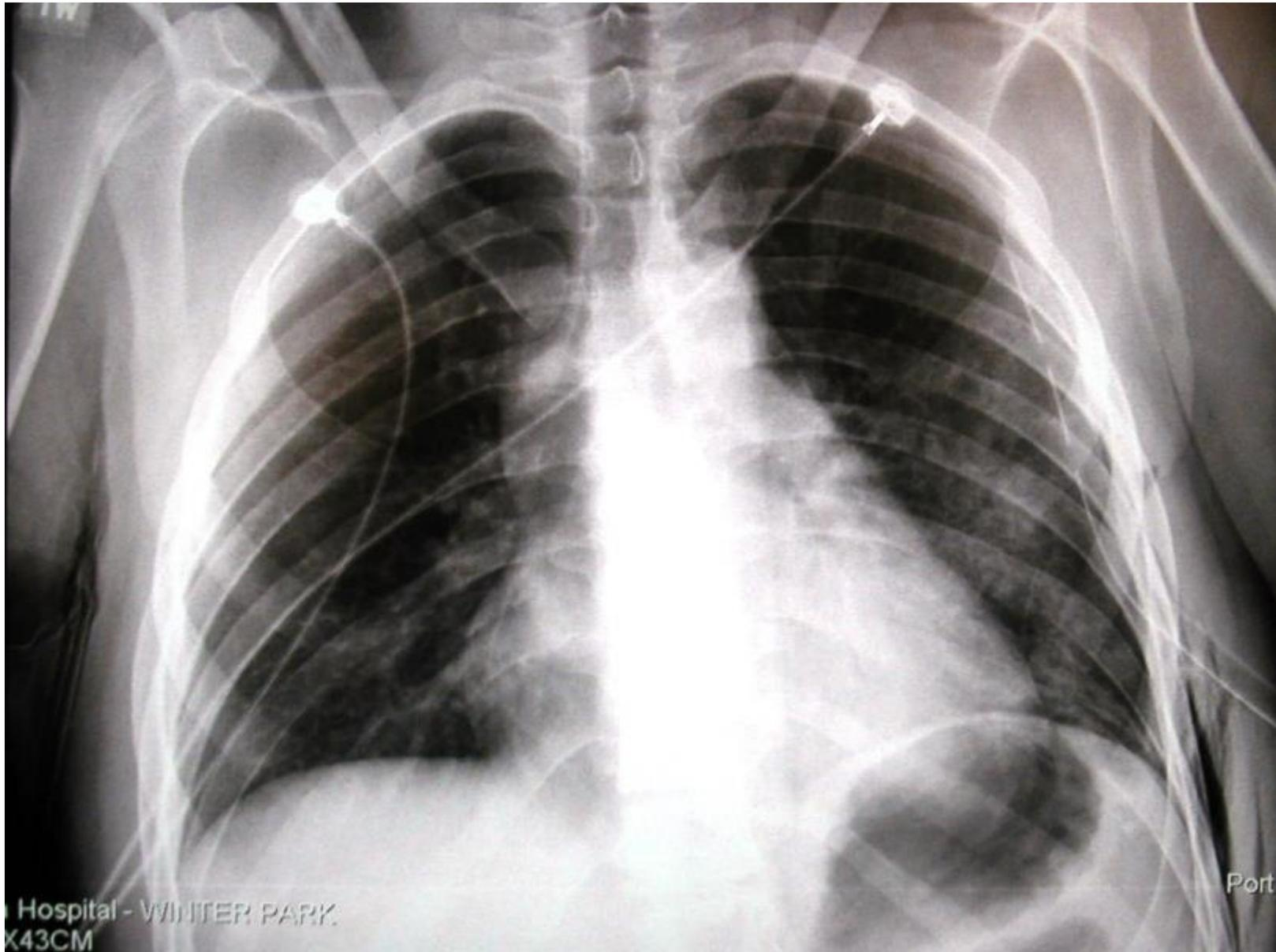

Hospital - WINTER PARK  
X43CM

Port



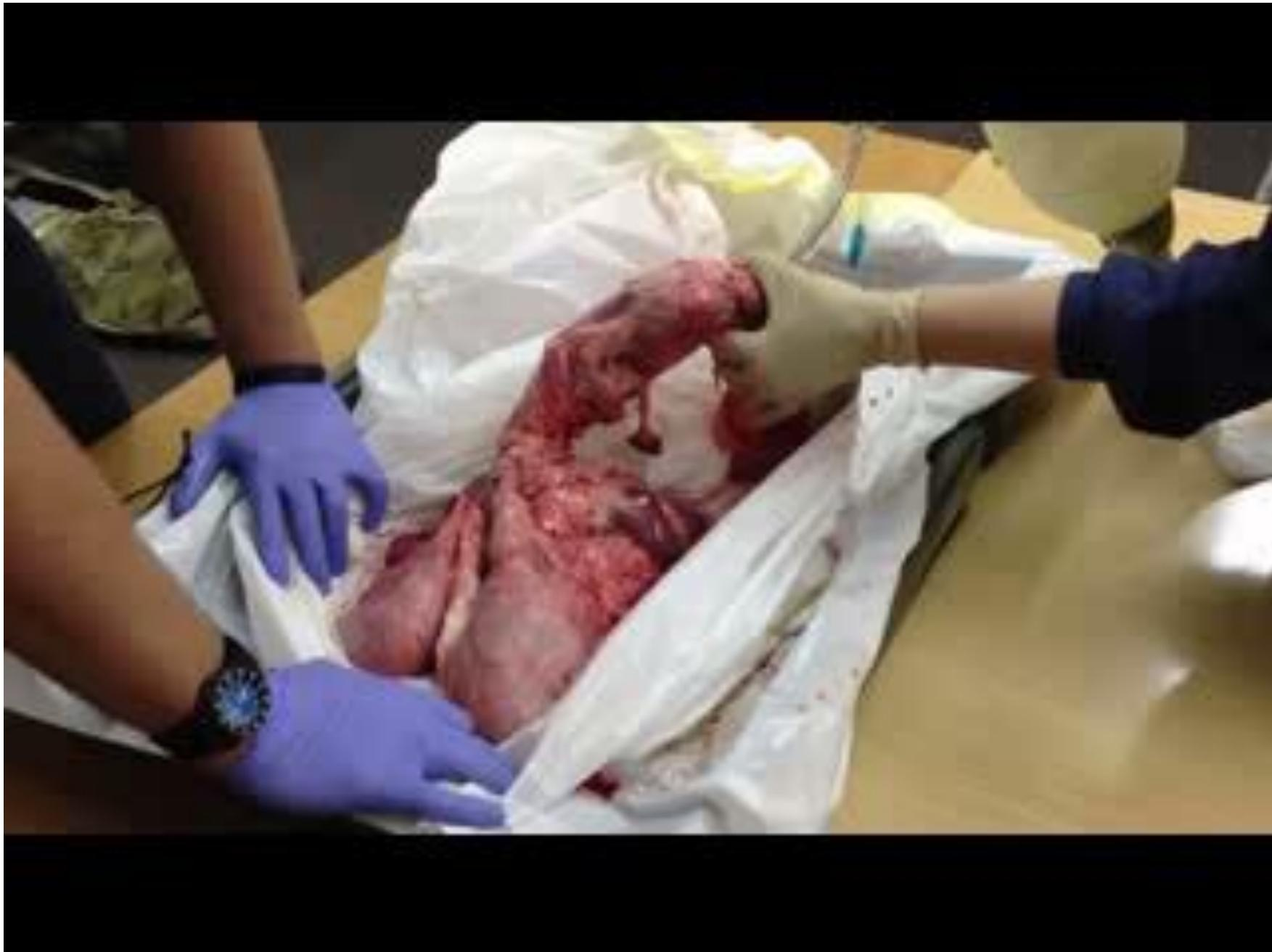



# OPEN PNEUMOTHORAX

- Can occur with large sucking chest wound
- Treatment:
  - Non-occluded dressing
  - Chest tube placement



# OPEN PNEUMOTHORAX

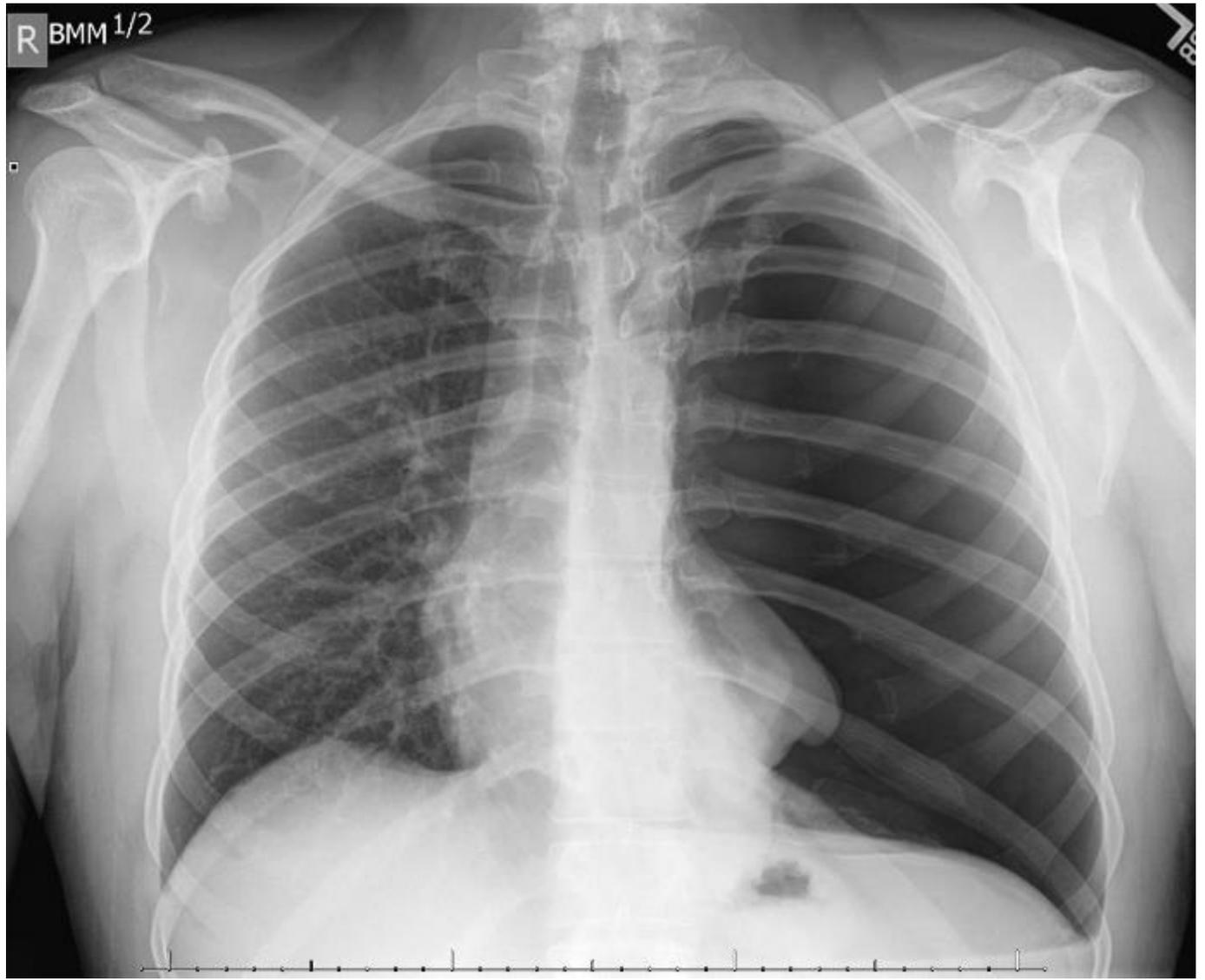

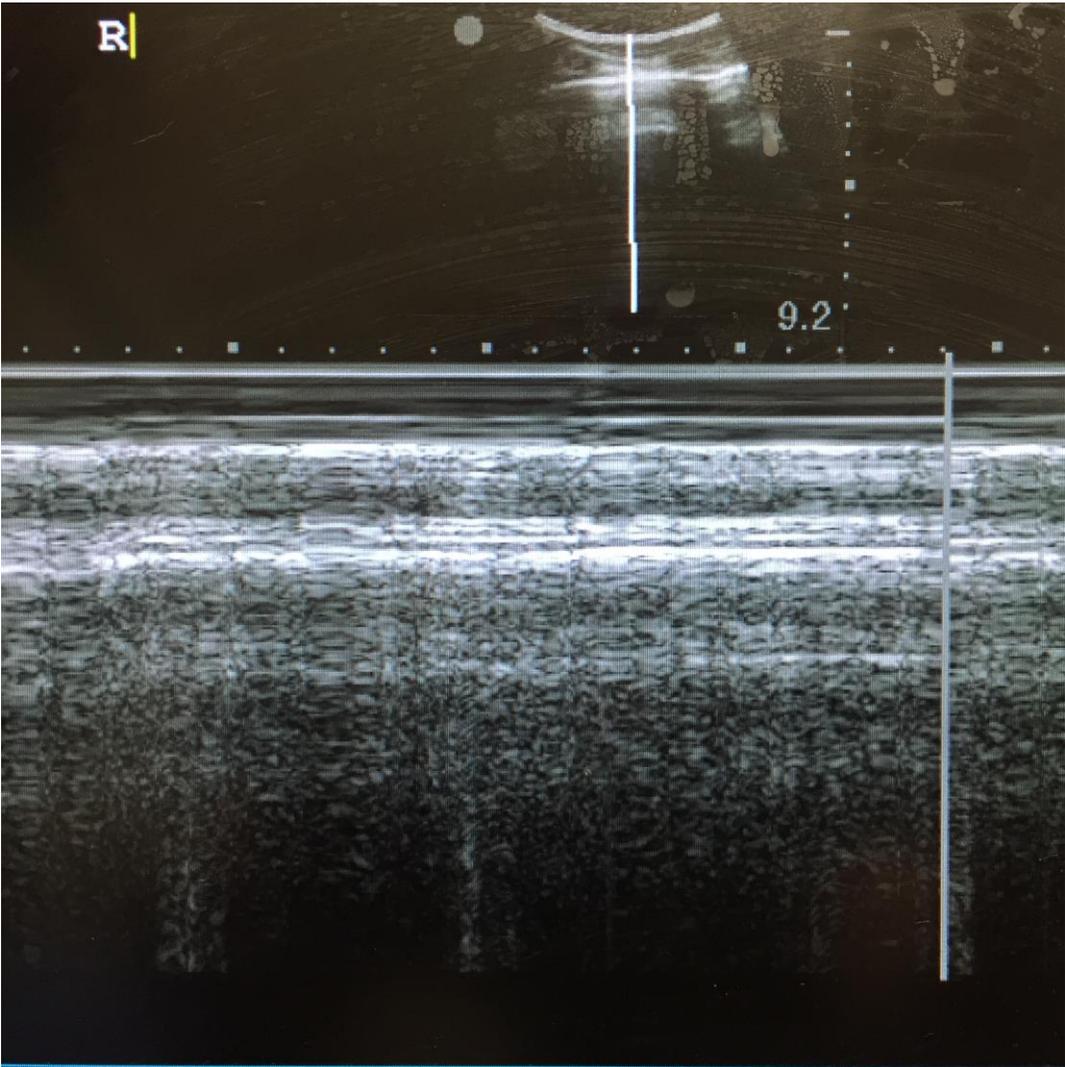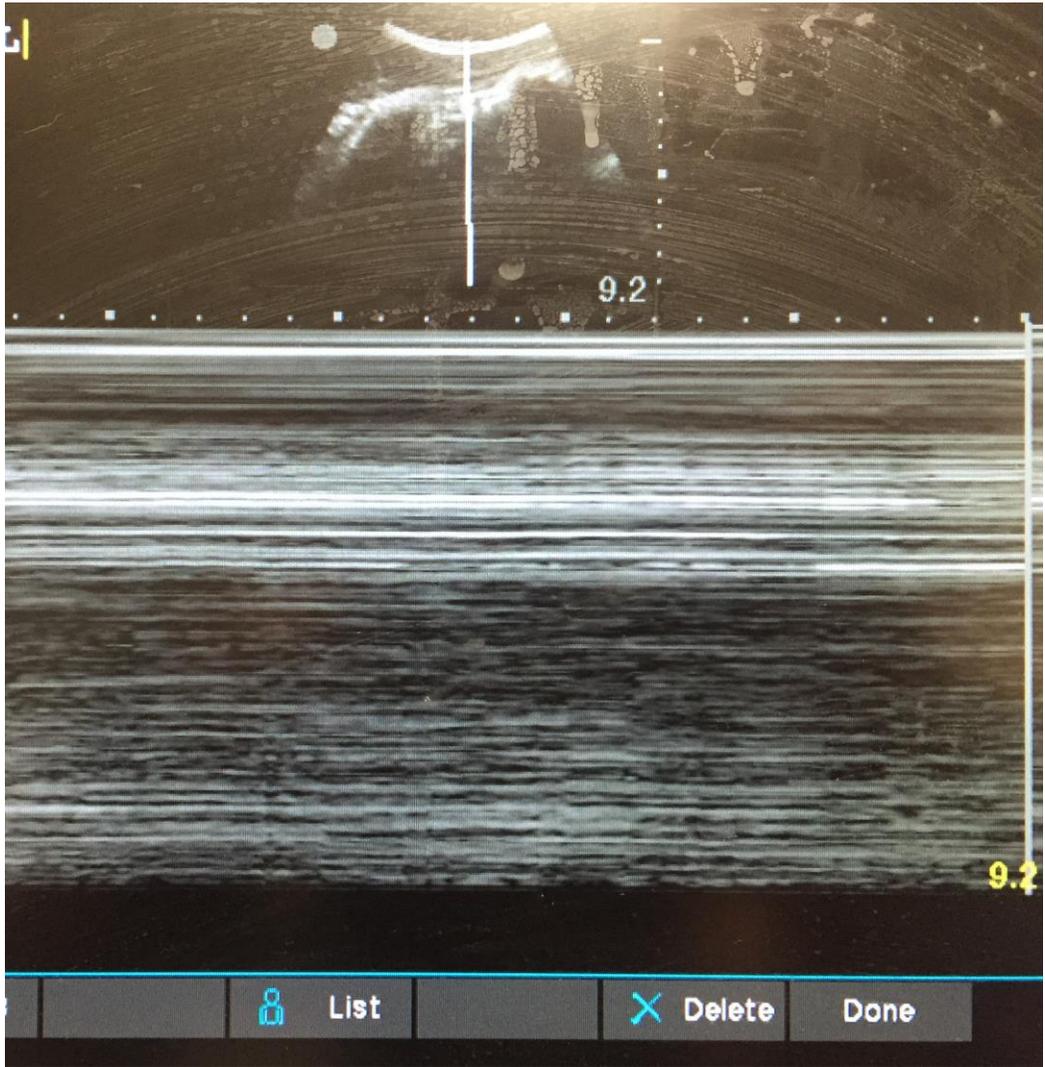

# CHEST TUBE





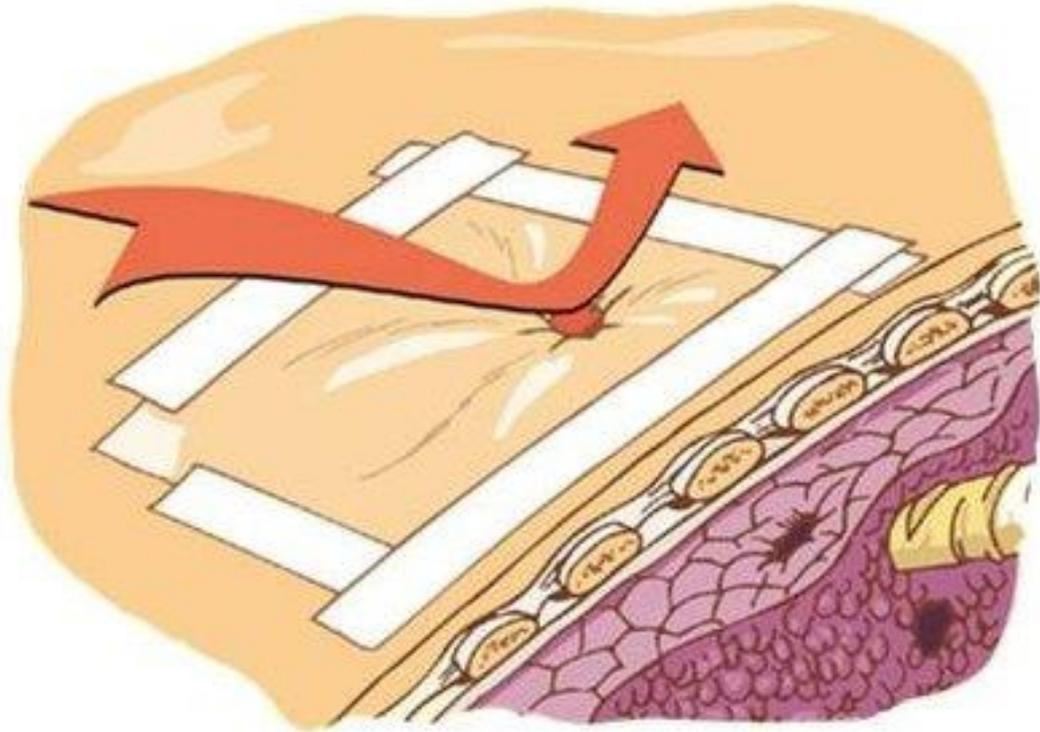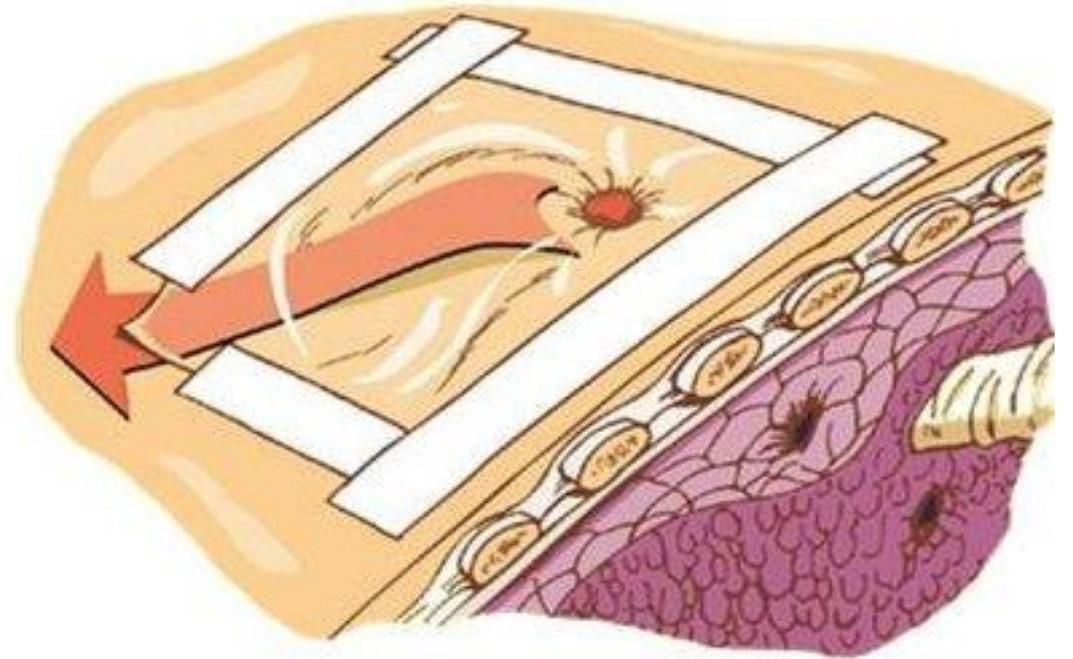

# HEMO- PNEUMOTHORAX

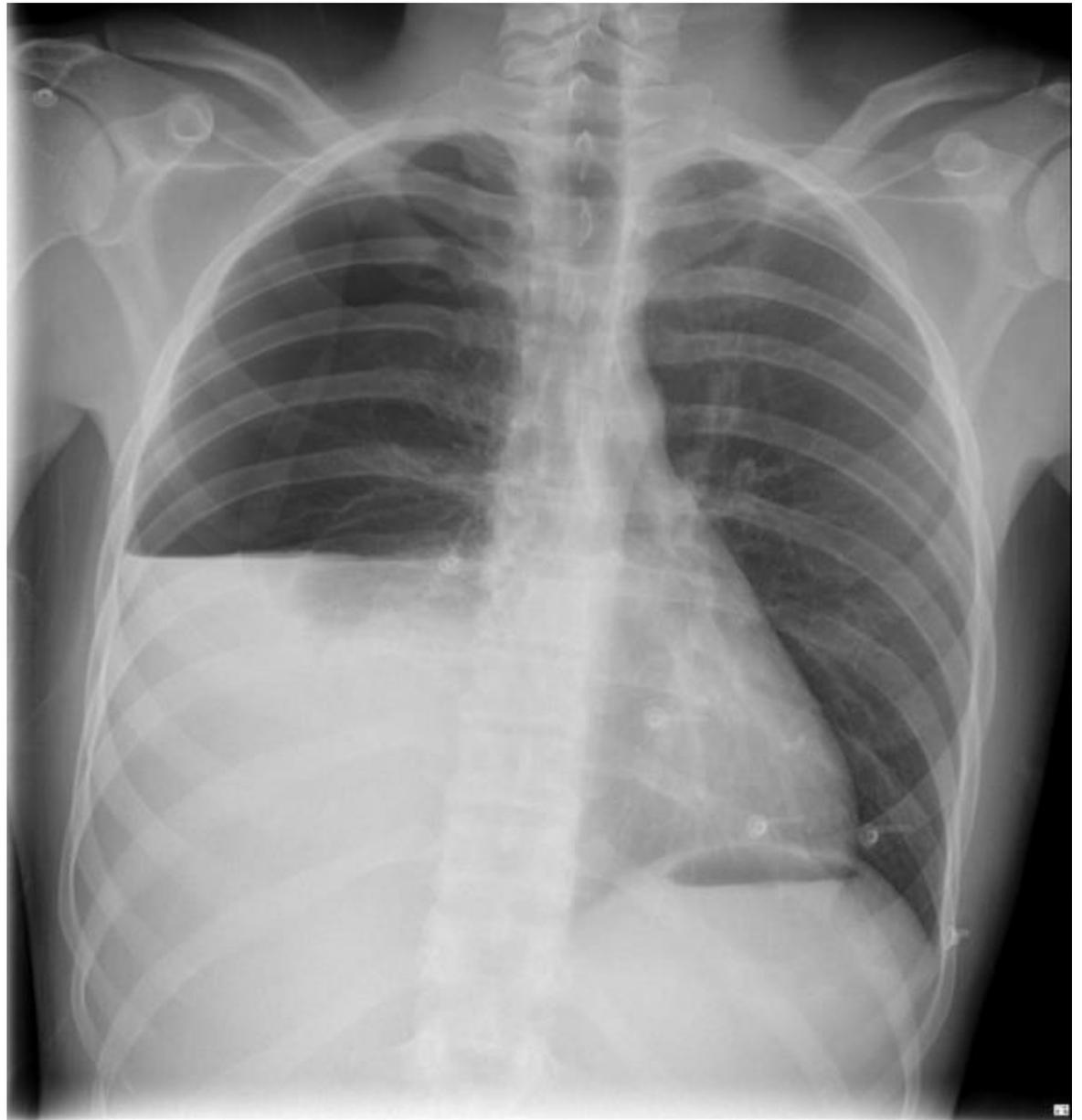

# HEMO-PNEUMOTHORAX

- Treatment:
  - Non-occluded dressing
  - Chest tube placement



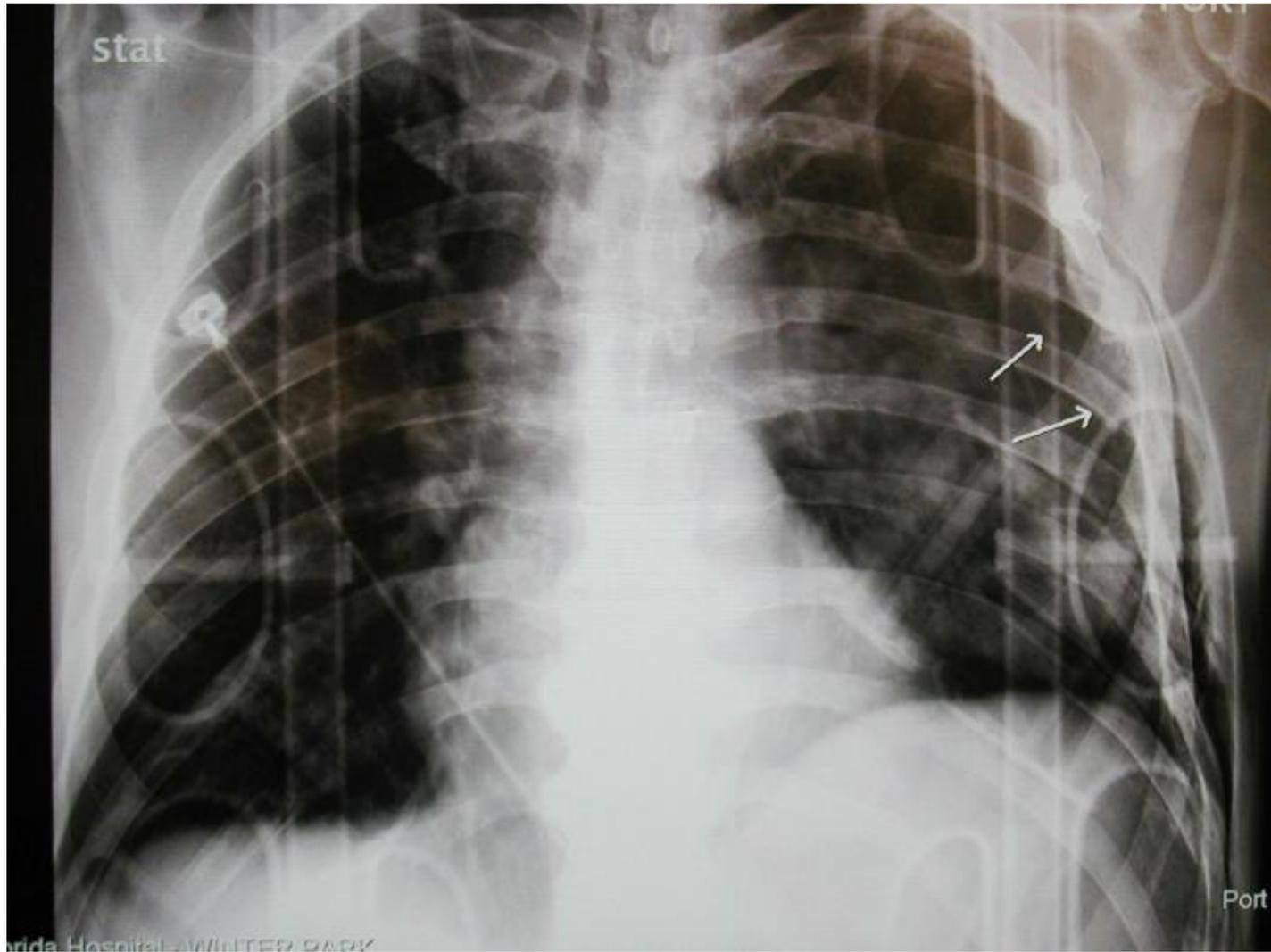

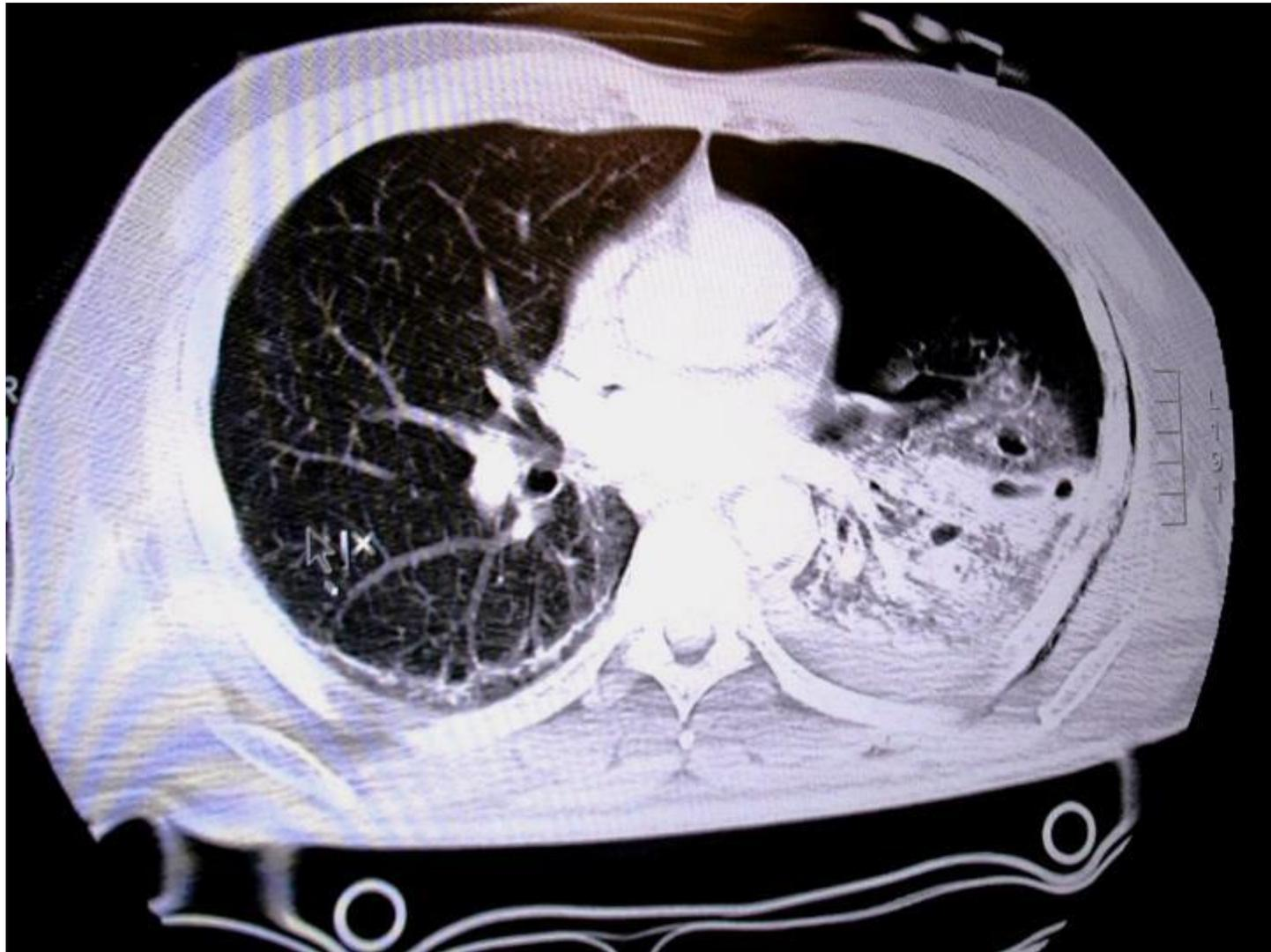

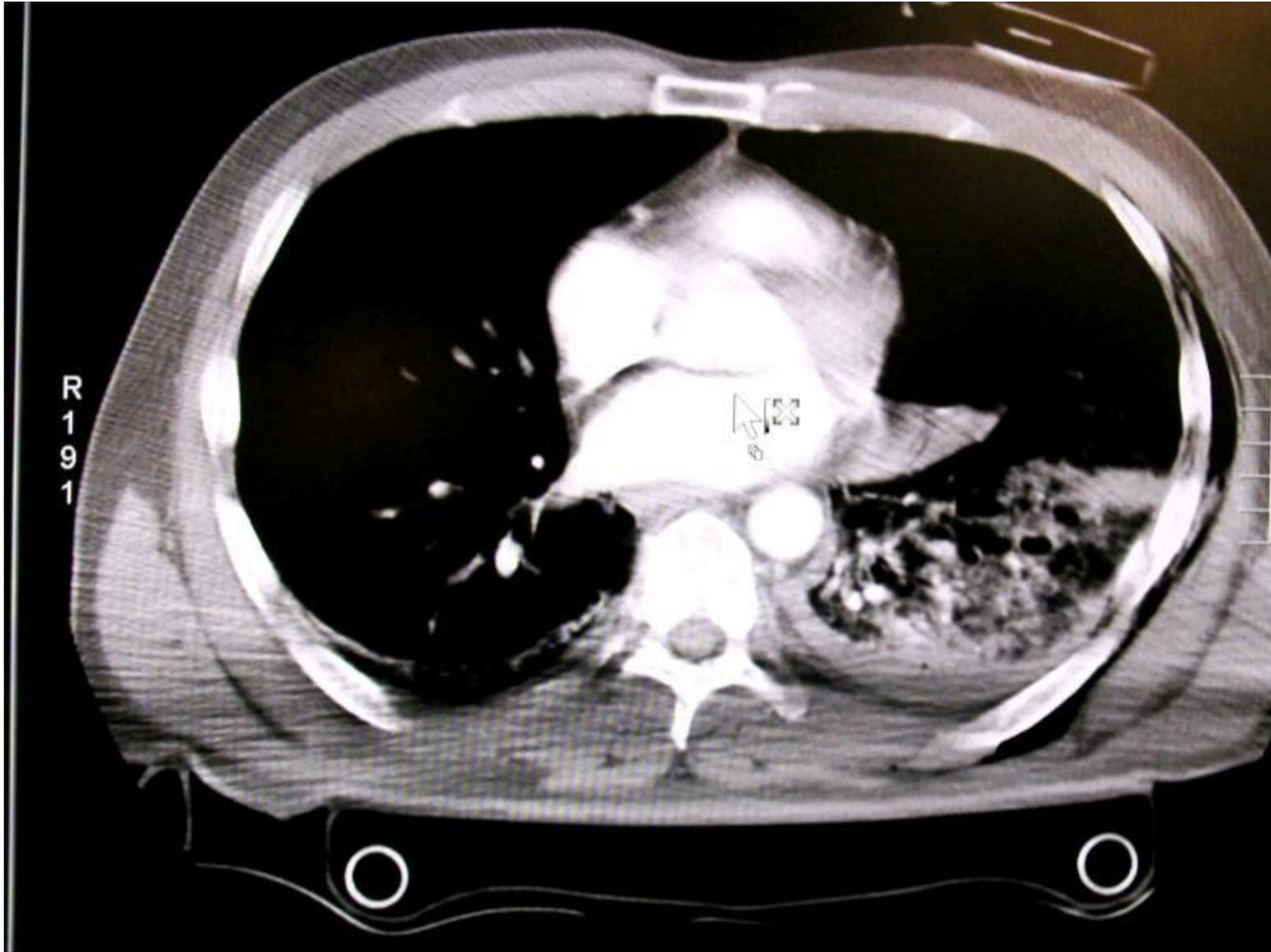

# MASSIVE HEMOTHORAX

- $> 1500$  mL of blood in the pleural cavity
- Signs:
  - “shock”
  - flat neck veins
  - diminished breath sounds
  - ‘fullness’ to percussion



# MASSIVE HEMOTHORAX

- Treatment
  - Consider losses from vascular space
  - Transfuse blood
  - Autotransfusion if possible
  - Chest tube may be needed
  - Thoracotomy/ OR





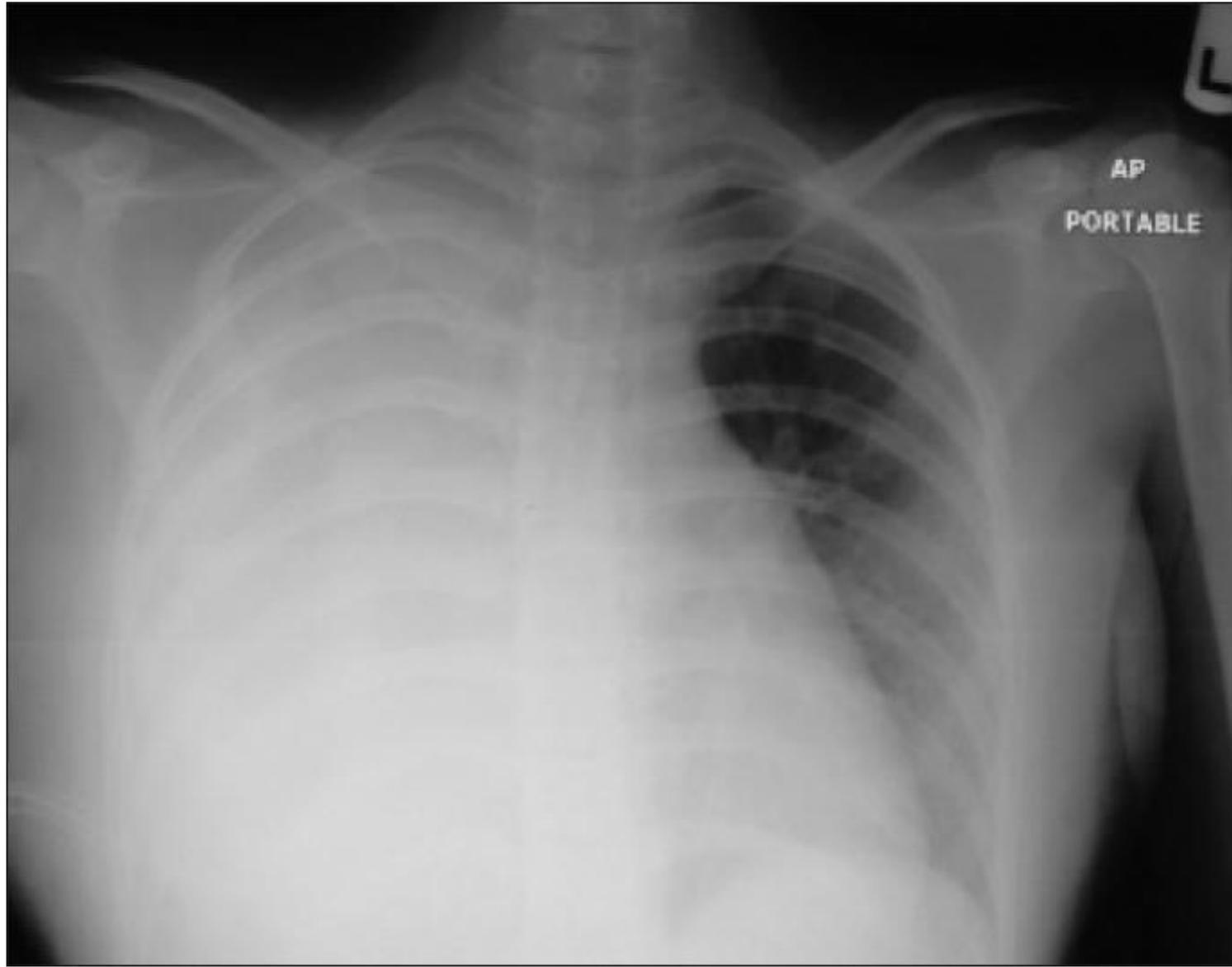

# “FLAIL CHEST”

- 3 or more adjacent ribs in two different places
- Paradoxical respirations
- Associated pulmonary contusion



# “FLAIL CHEST”

- *Prehospital stabilization*
- Conservative treatment may work
- Consider intubation if:
  - Age >65
  - Other major injuries
  - Hypoxia/hypercarbia
  - Debility from chronic disease



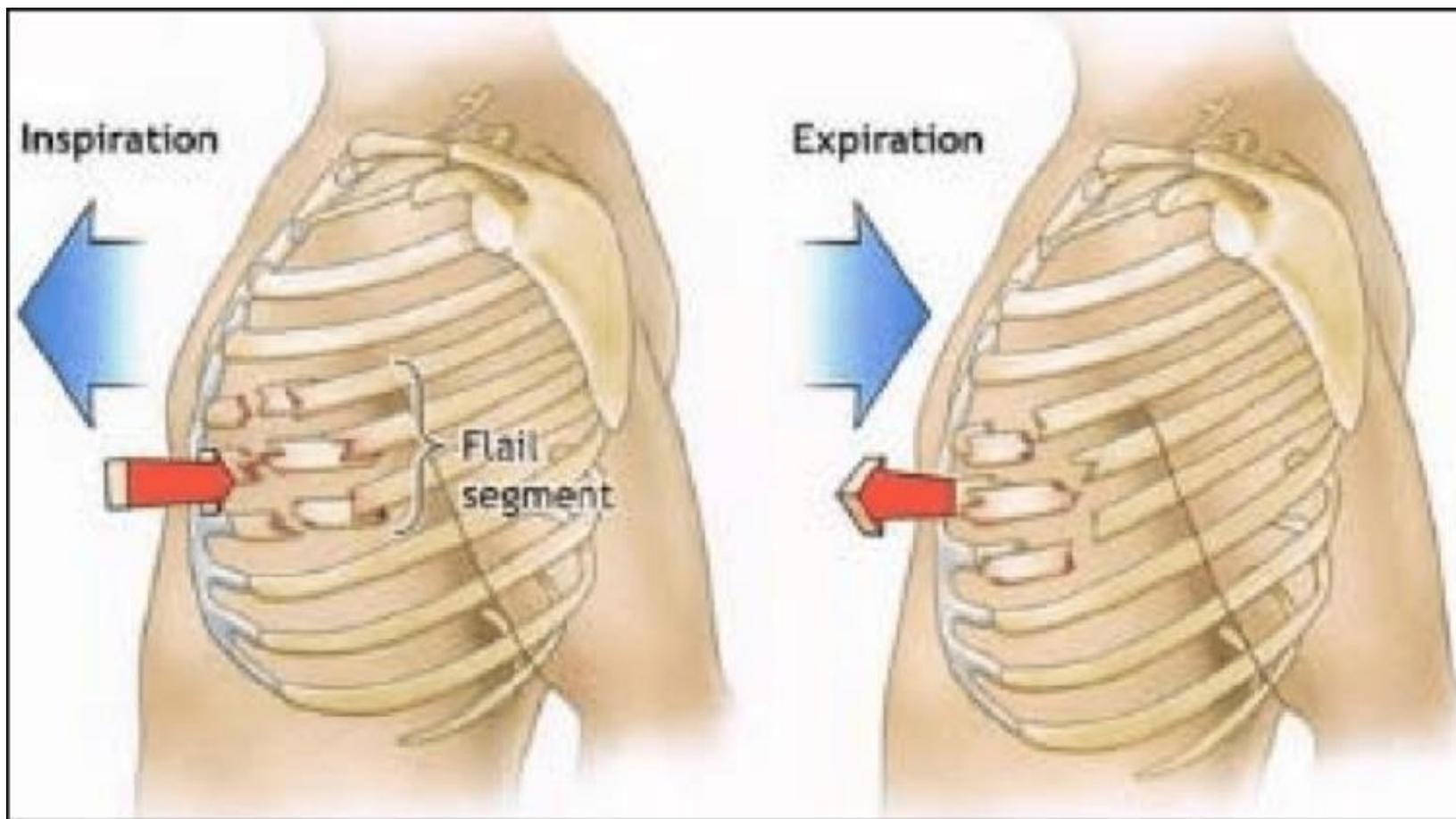

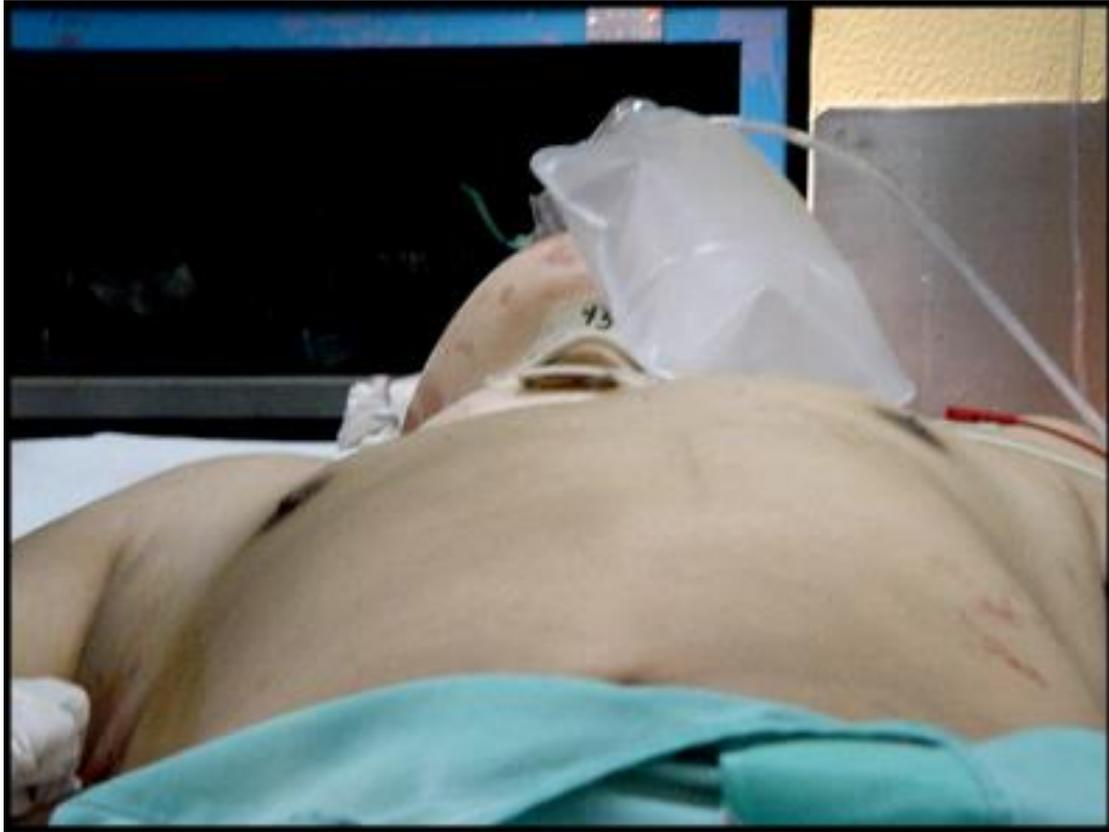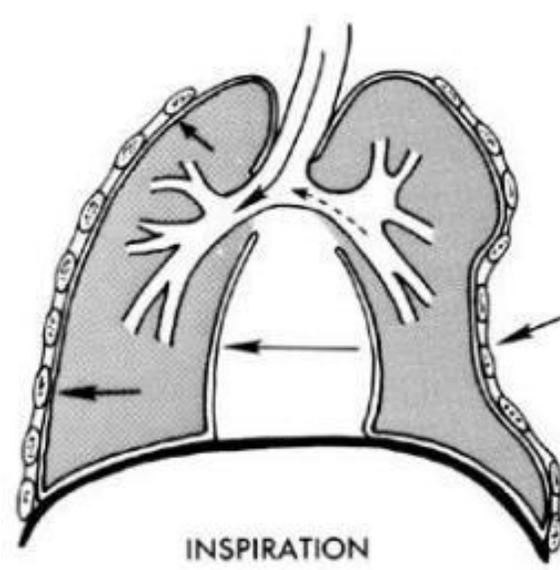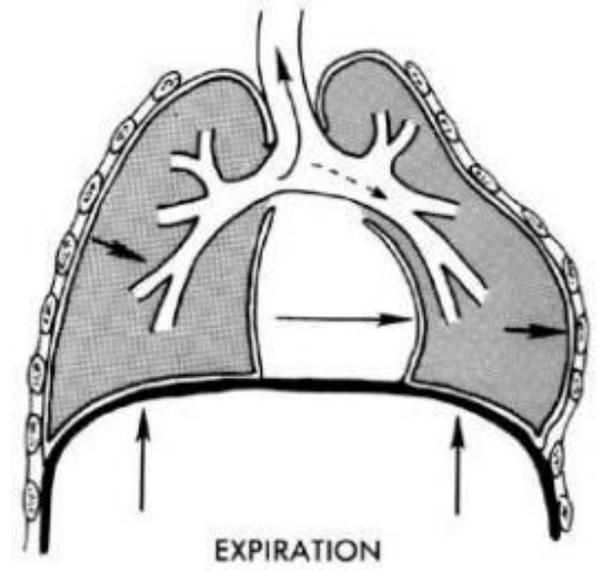

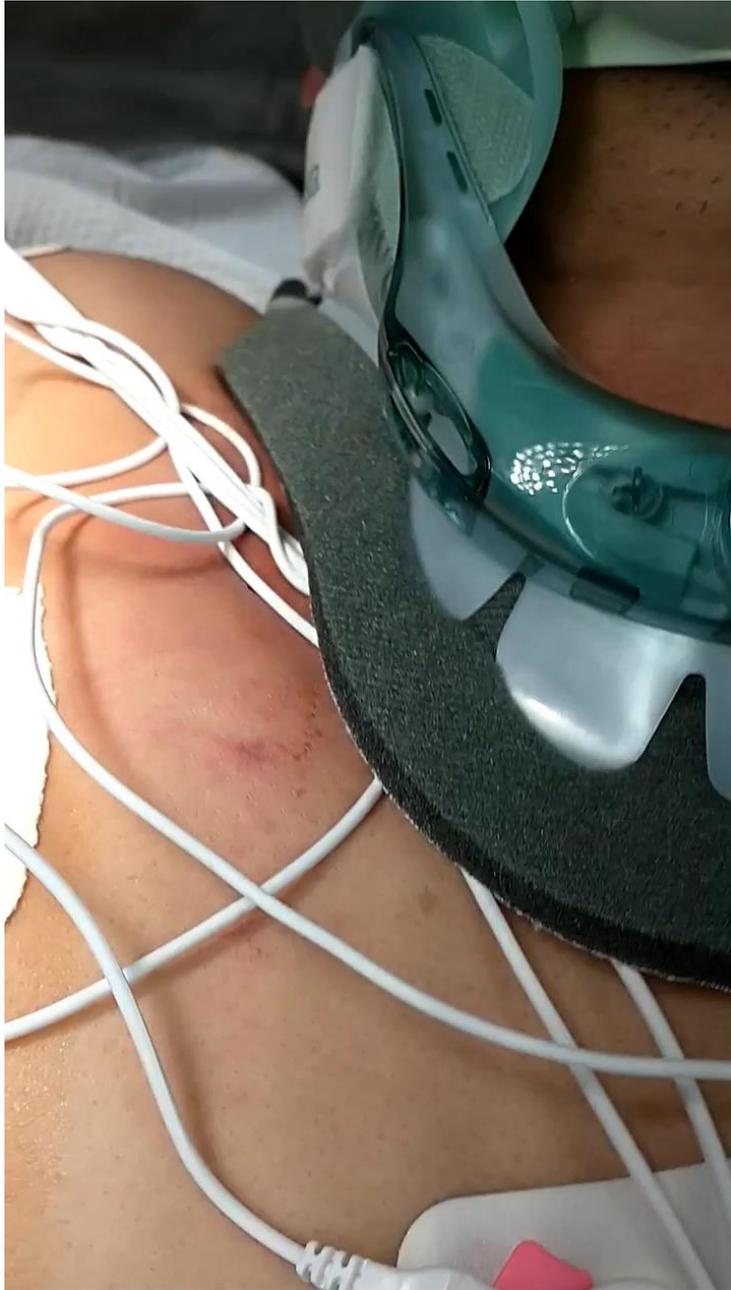

# DEEP SULCUS

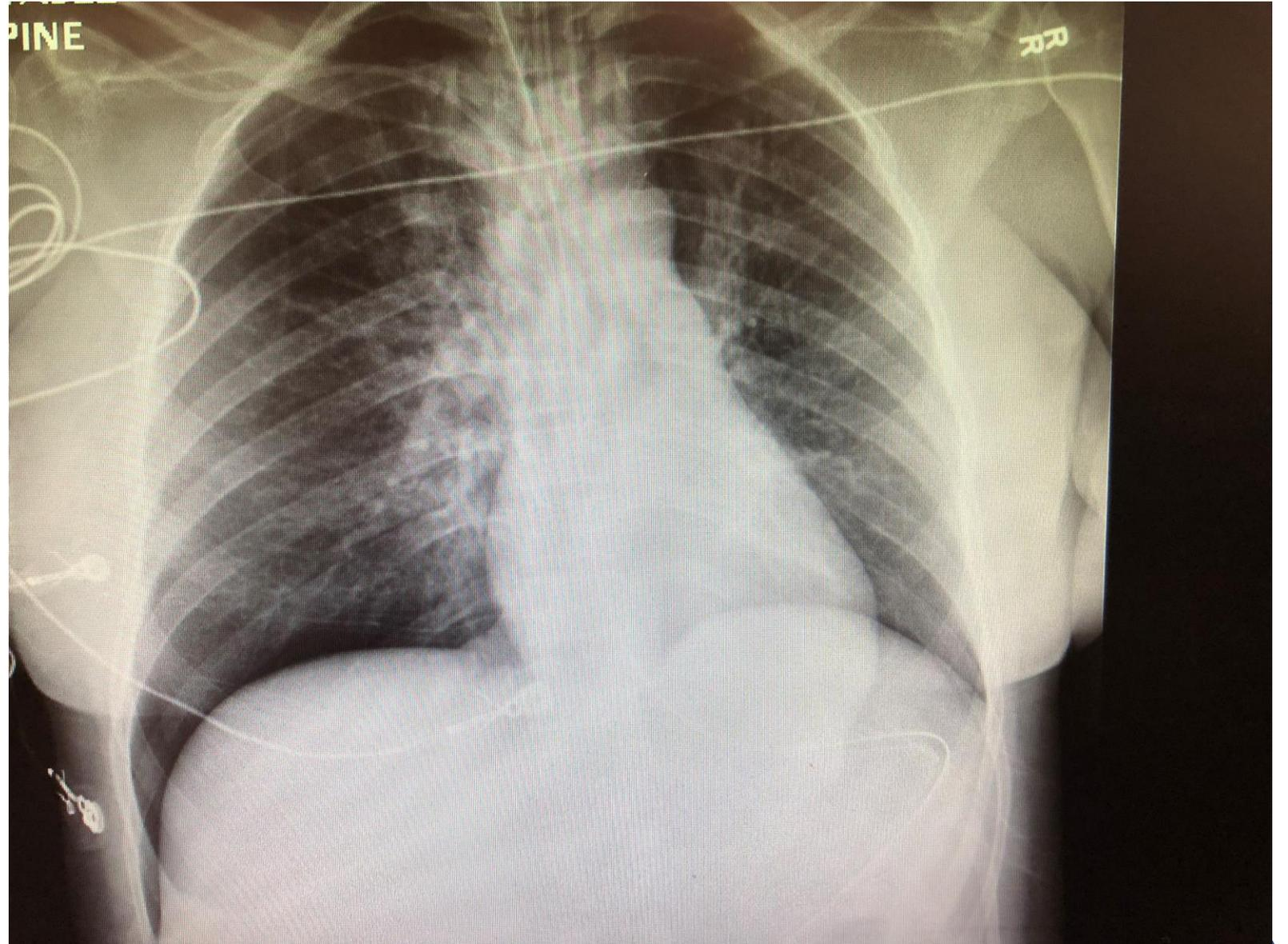

# S/P CHEST TUBE

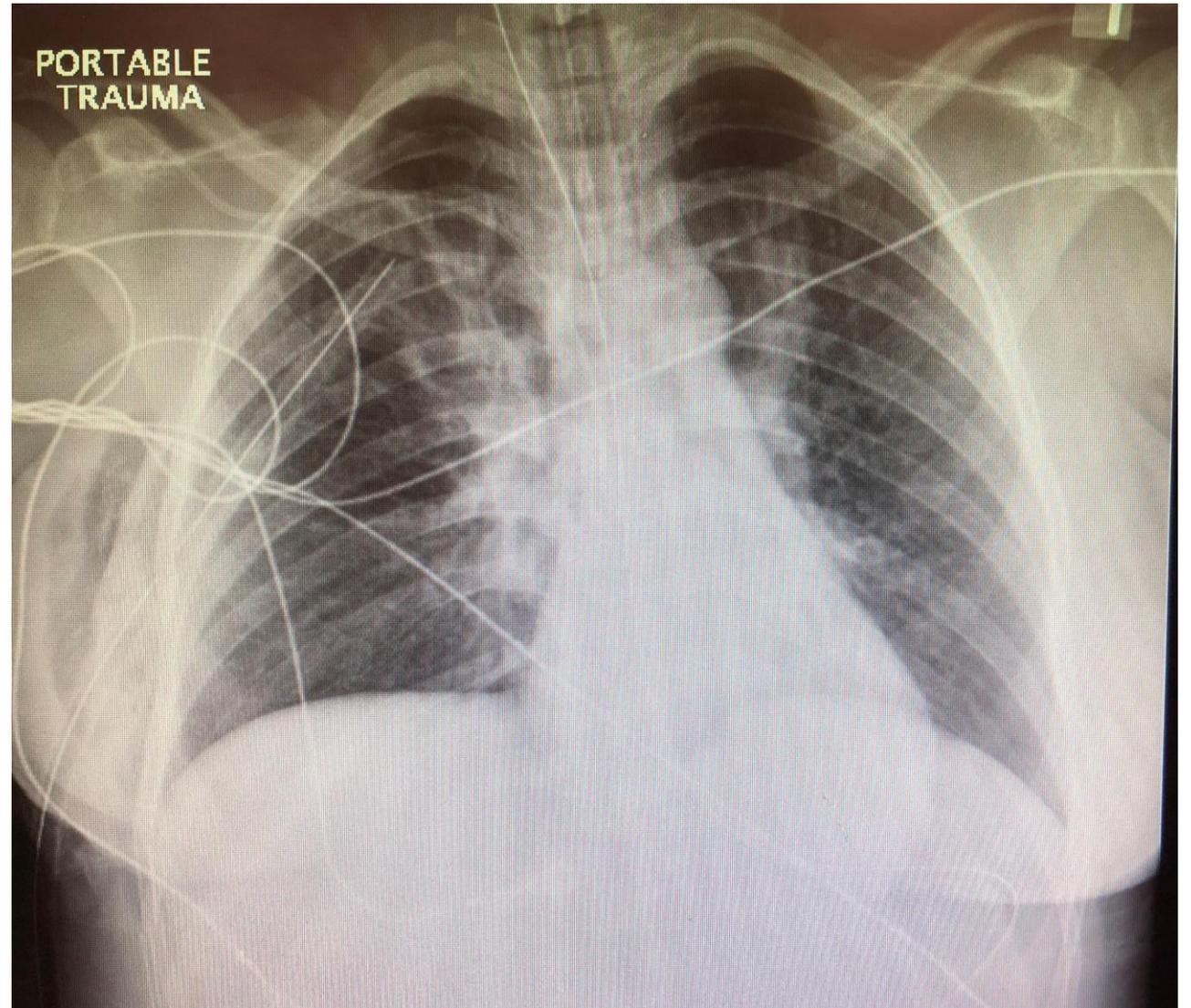



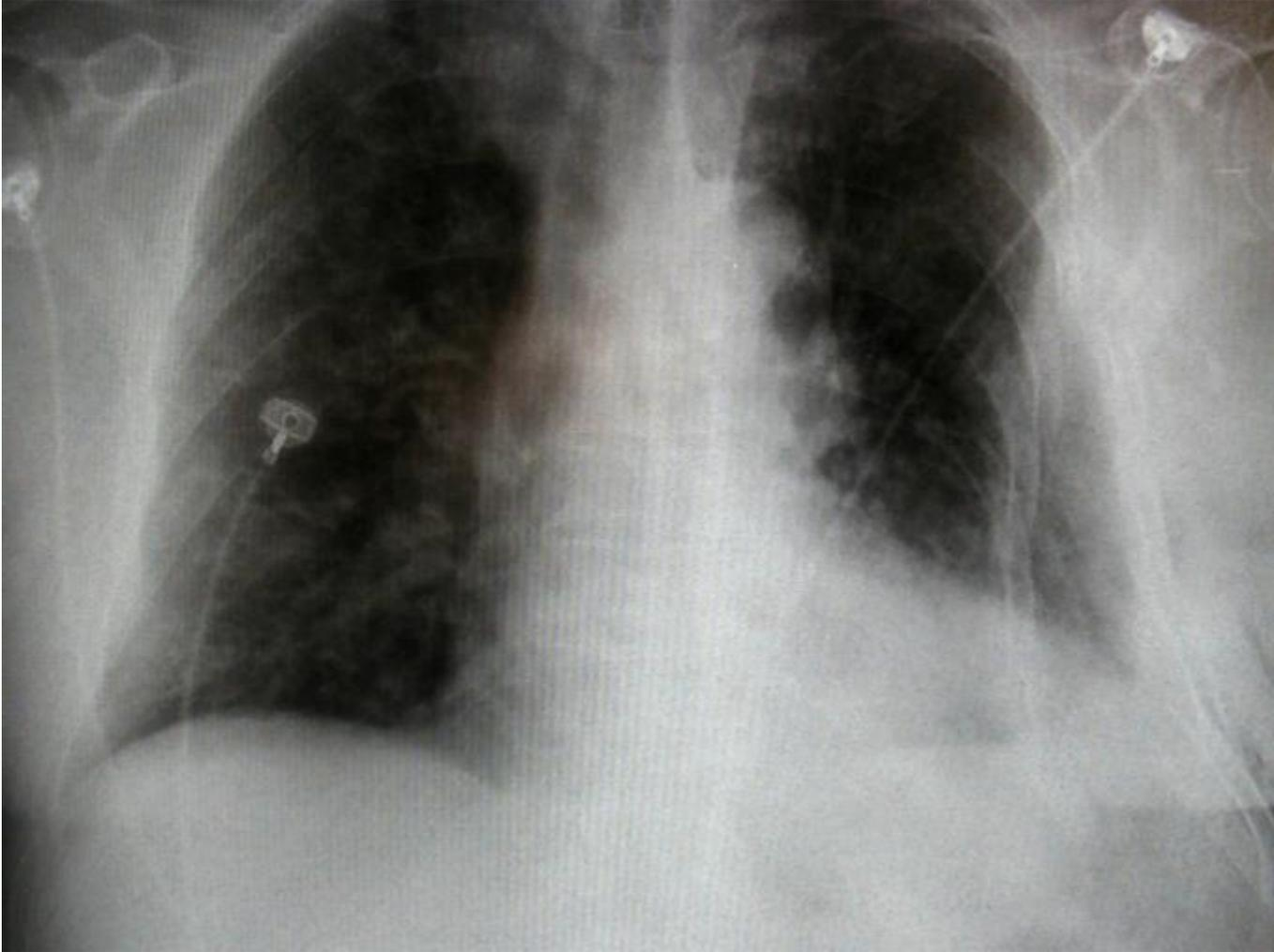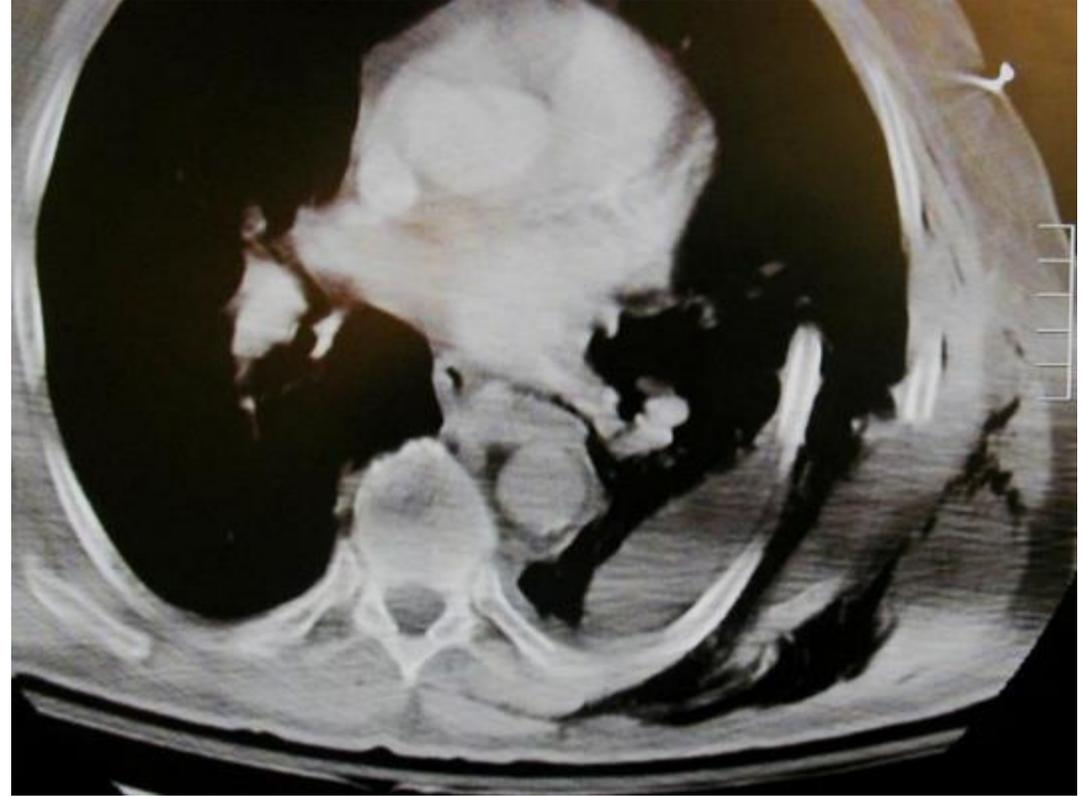

# CARDIAC TAMPONADE

- Beck's triad:
  - Hypotension
  - Diminished heart tones
  - Distended neck veins (JVD)
  - Usually not seen



# CARDIAC TAMPONADE

- Treatment
  - IVF's
  - Vasopressors
  - Pericardiocentesis
  - Pericardiac window
  - Thoracotomy



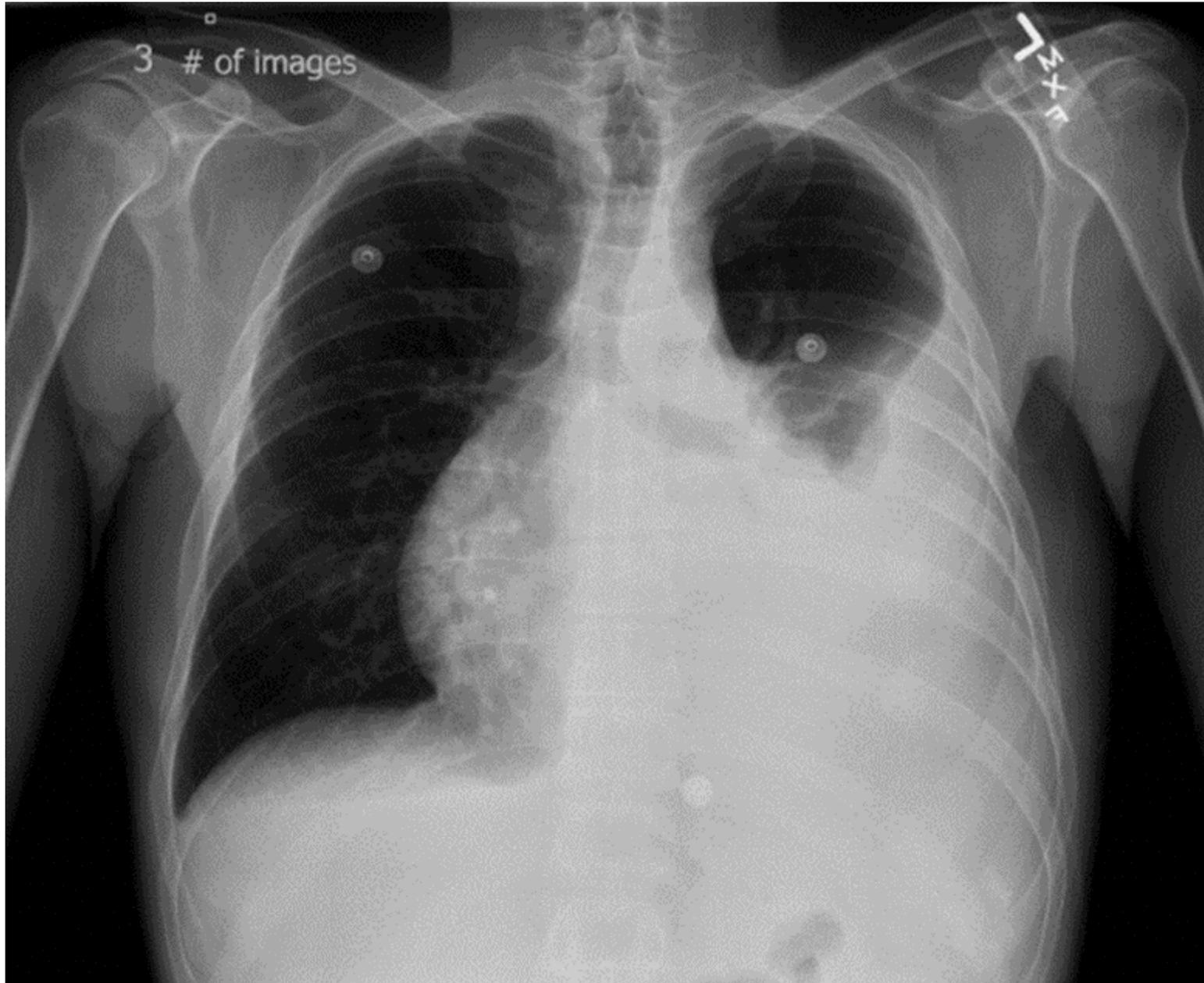

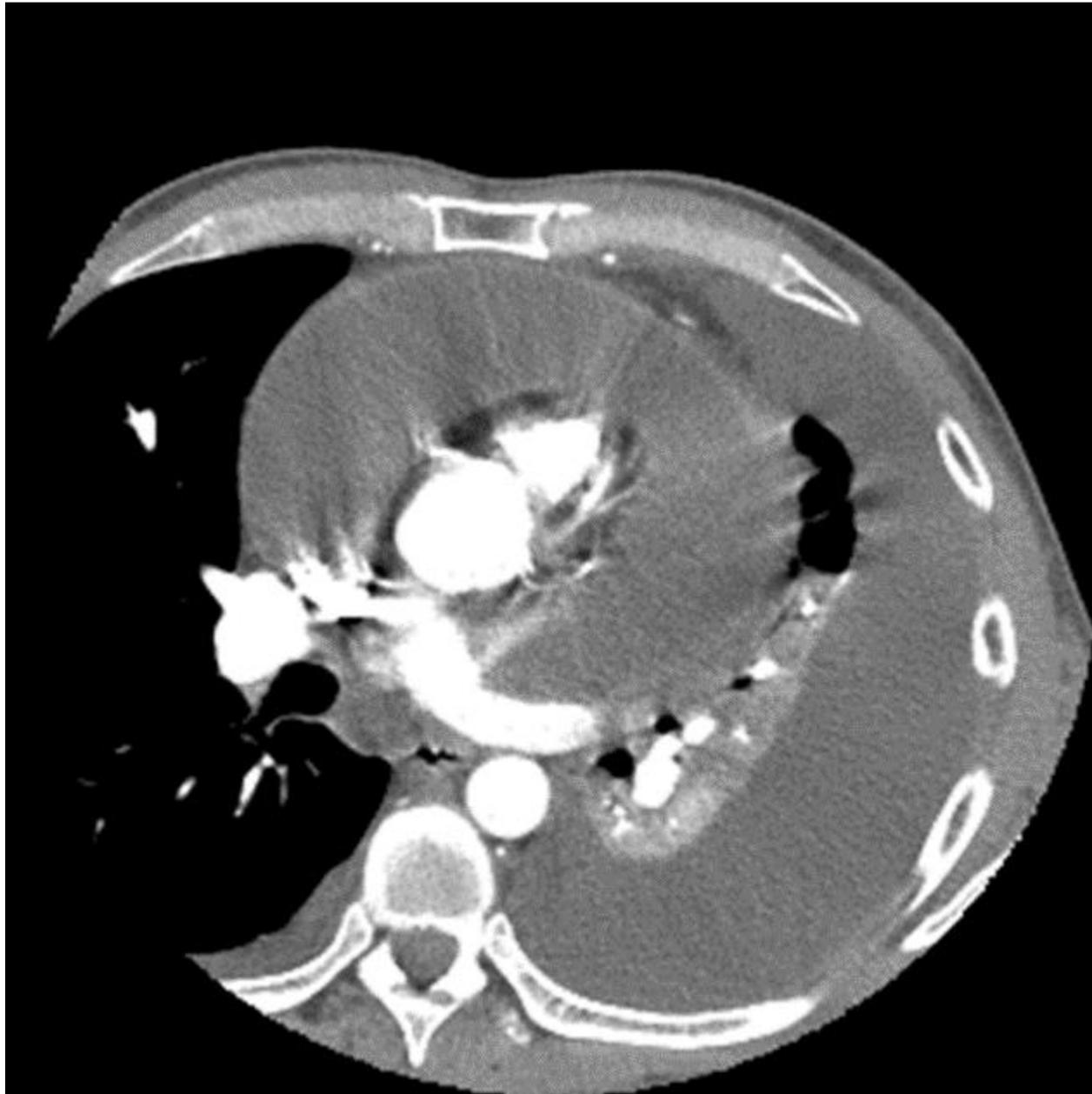

# PERICARDIAL EFFUSION

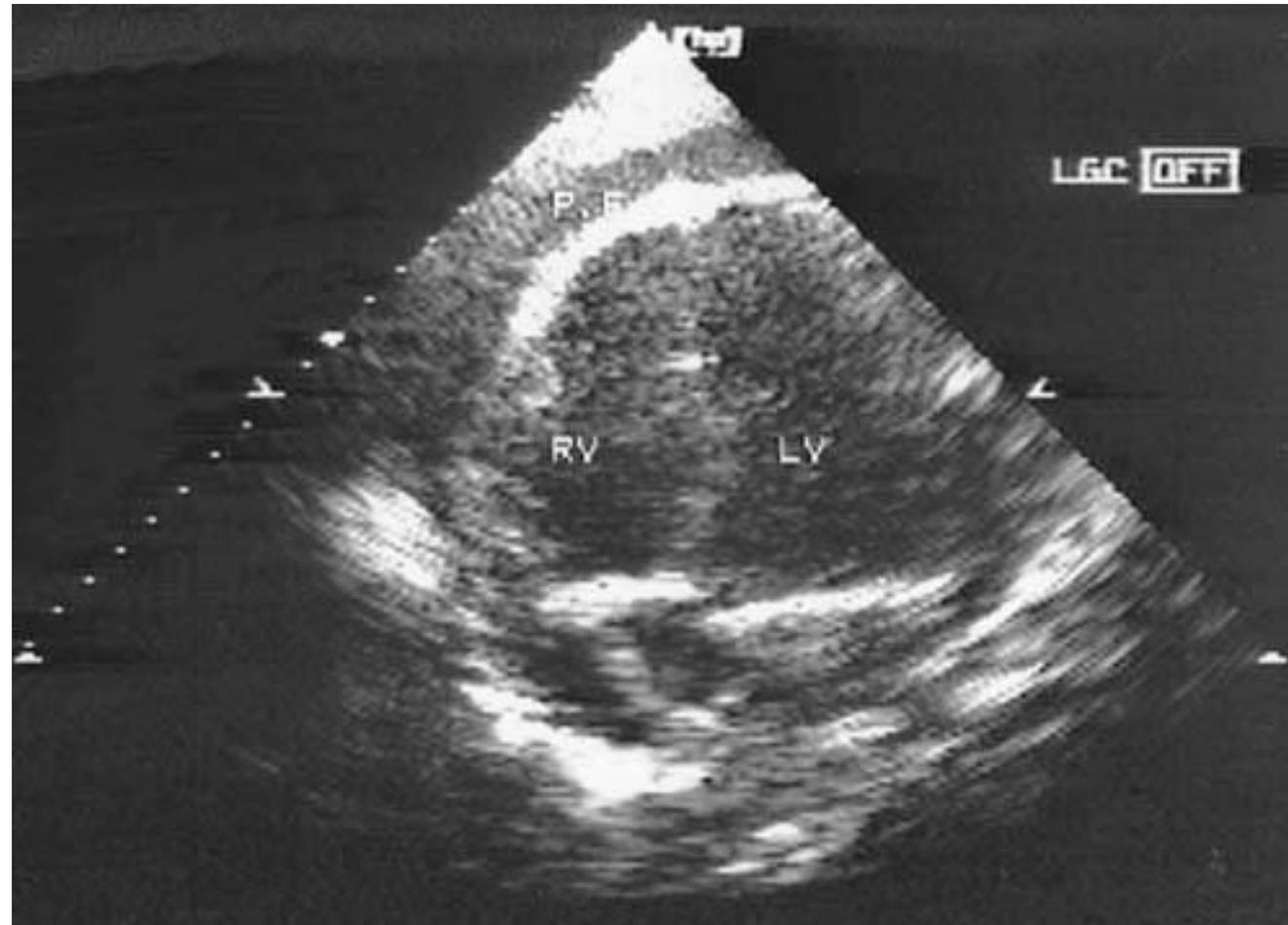

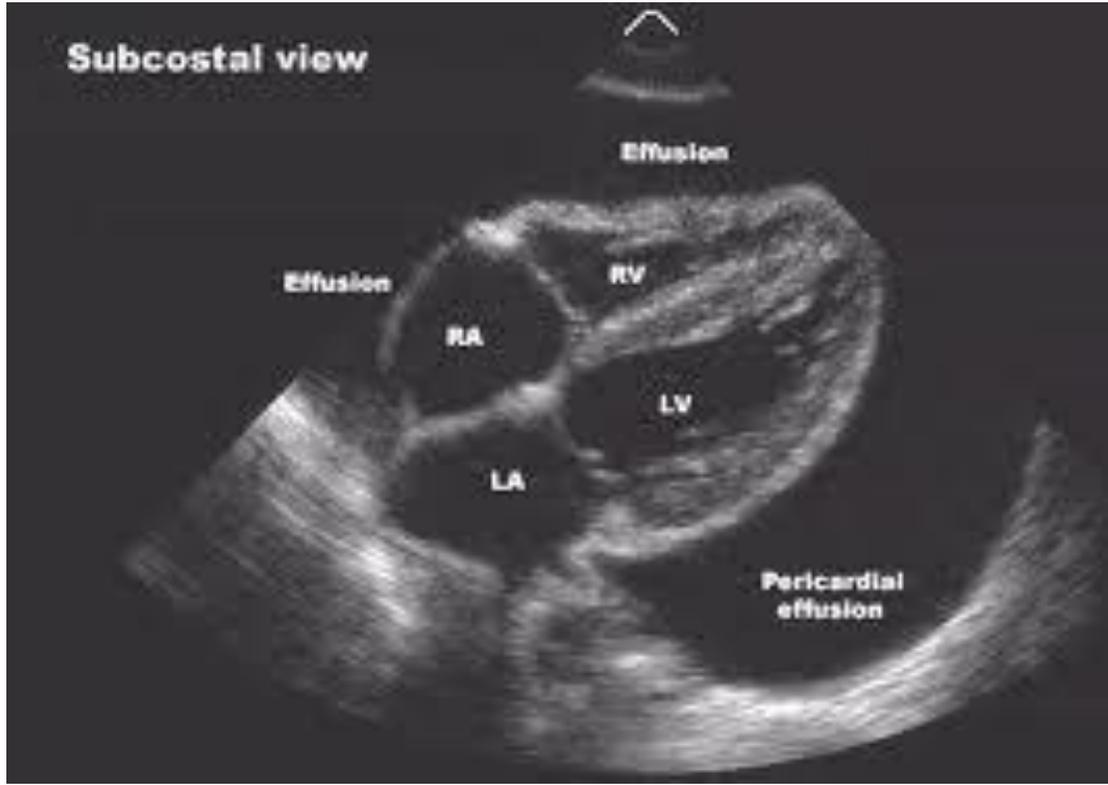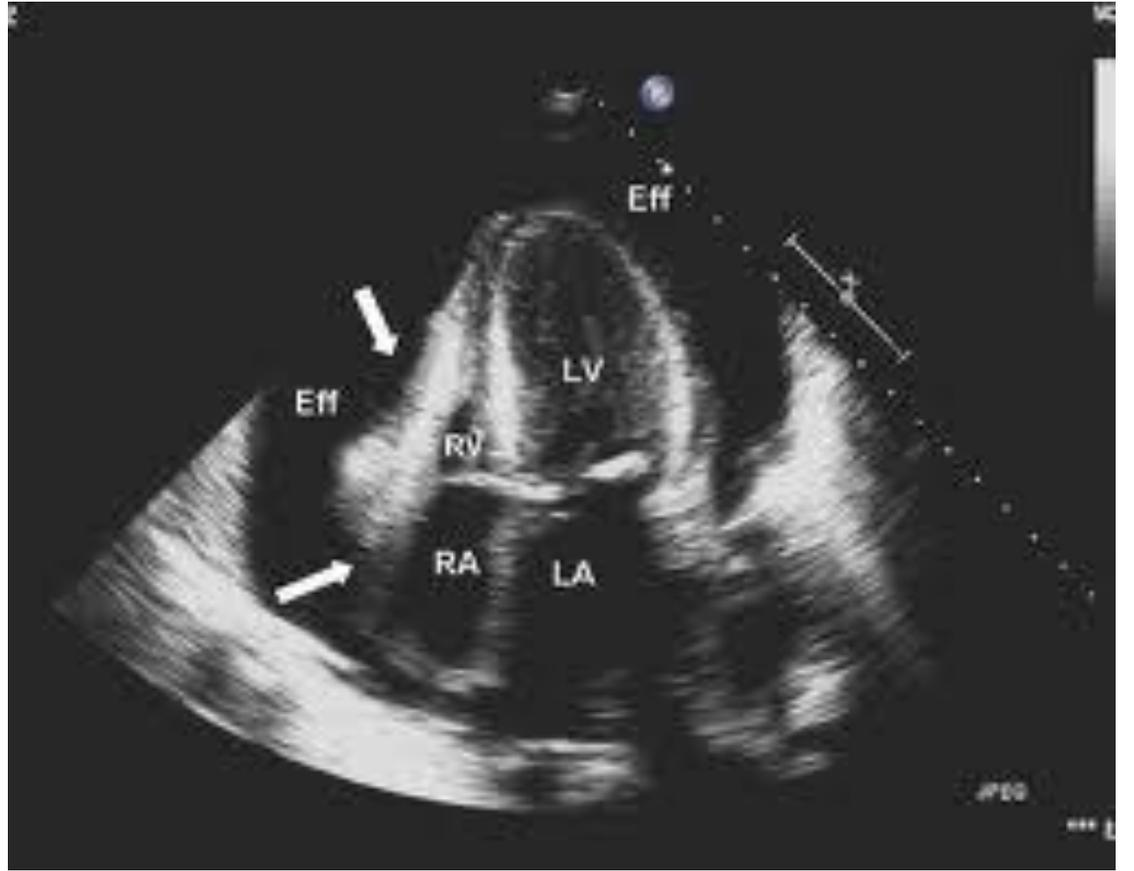

# AORTIC RUPTURE

- Main cause of death in falls and car accidents
- Signs:
  - Pulse differences
  - Paraplegia
  - Lower extremities hypotension
  - Acute severe back/chest pain





# AORTIC RUPTURE

- Chest X-ray findings
  - Wide mediastinum
  - Loss aortic knob
  - Left pleural effusion
  - Deviated trachea or NG tube



# AORTIC RUPTURE

- Is usually a tearing injury near the ligamentous artery
- Diagnostic studies:
  - Angiography is the hallmark study
  - TEE
  - CT Scan



# AORTIC RUPTURE

- Treatment:
  - Be careful to overload on fluids
  - Control hypertension
  - T+C
  - Surgery



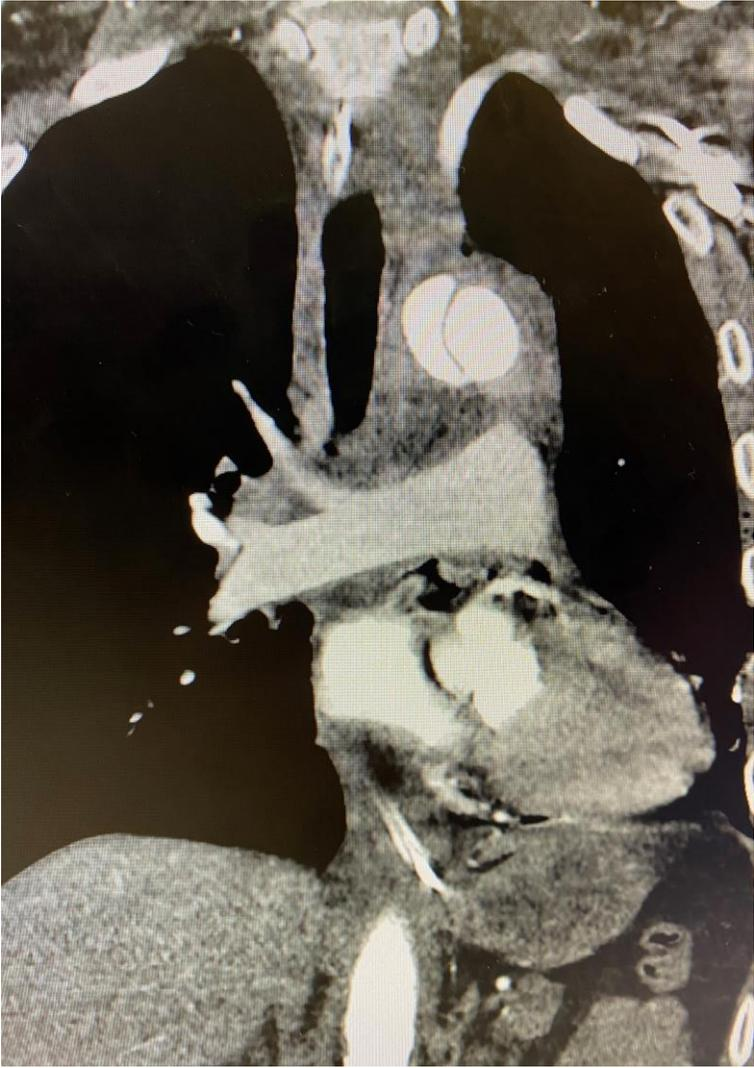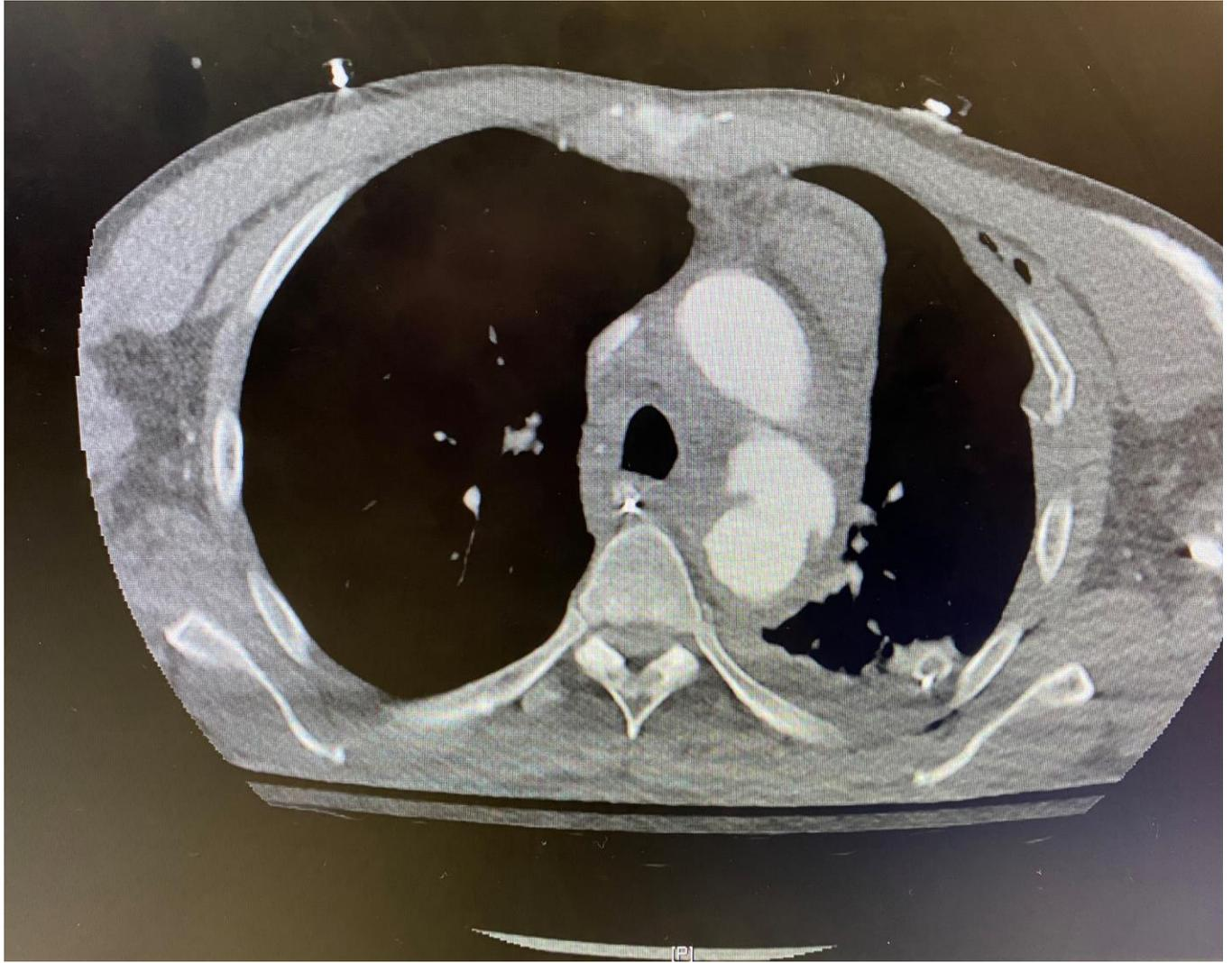

# PULMONARY CONTUSION

- In adults usually seen with rib fractures
- Signs:
  - Hemoptysis
  - Diminished breath sounds
  - Dullness to percussion
  - Shortness of breath
  - Hypoxia
  - Infiltrates on chest film



# PULMONARY CONTUSION

- Steroid contraindicated
- Antibiotics are no of help
- Treatment
  - Oxygen
  - Incentive spirometry
  - Fluids restriction
  - Bronchodilators
  - Supportive care



# PULMONARY CONTUSION

## PNEUMOPERICARDIUM/PNEUMOMEDIASTINUM

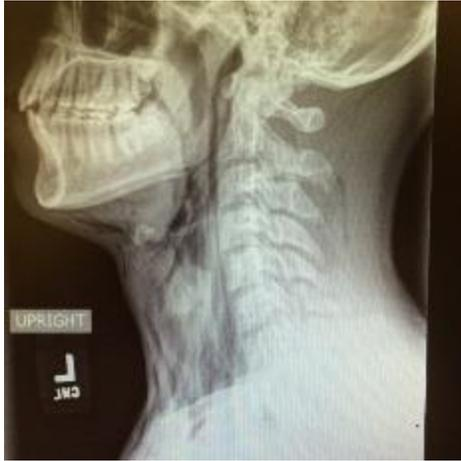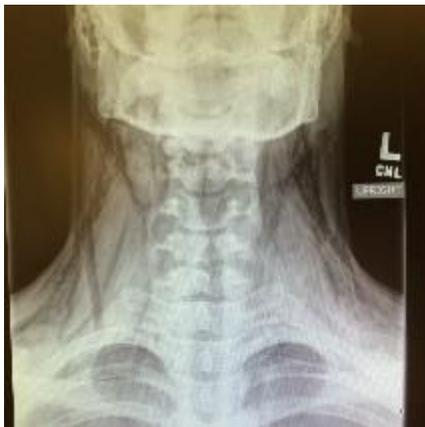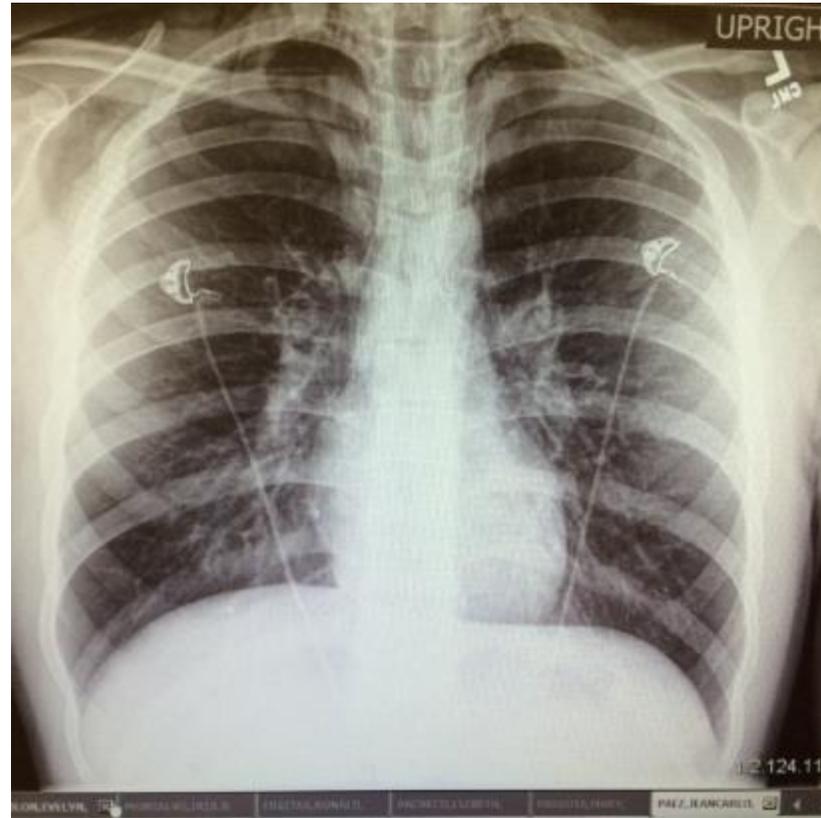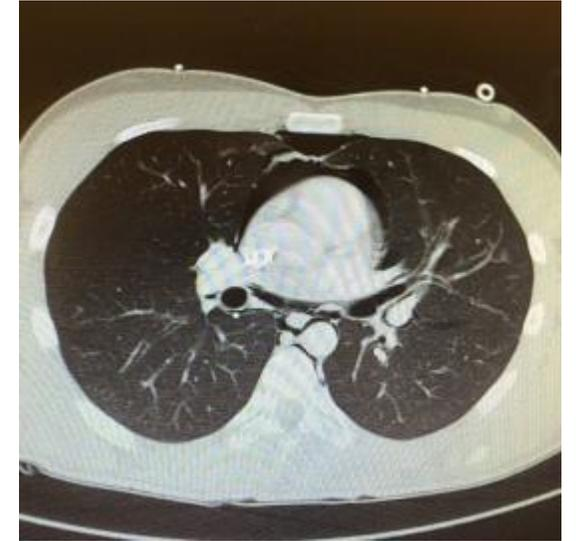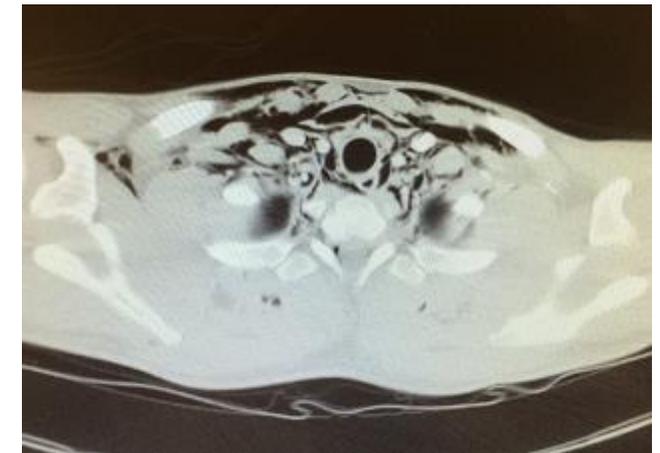

# TRACHEOBRONCHIAL RUPTURE

- Due to tracheal/bronchial major laceration
- Usually diagnosed by a persistent air leak from chest tube
- Treatment
  - 2<sup>nd</sup> chest tube
  - Selective intubation
  - Bronchoscopy, thoracotomy or surgery





FORD, JEROME  
1920922  
LINCOLN, BX, NY  
18:FEB:00  
06:02

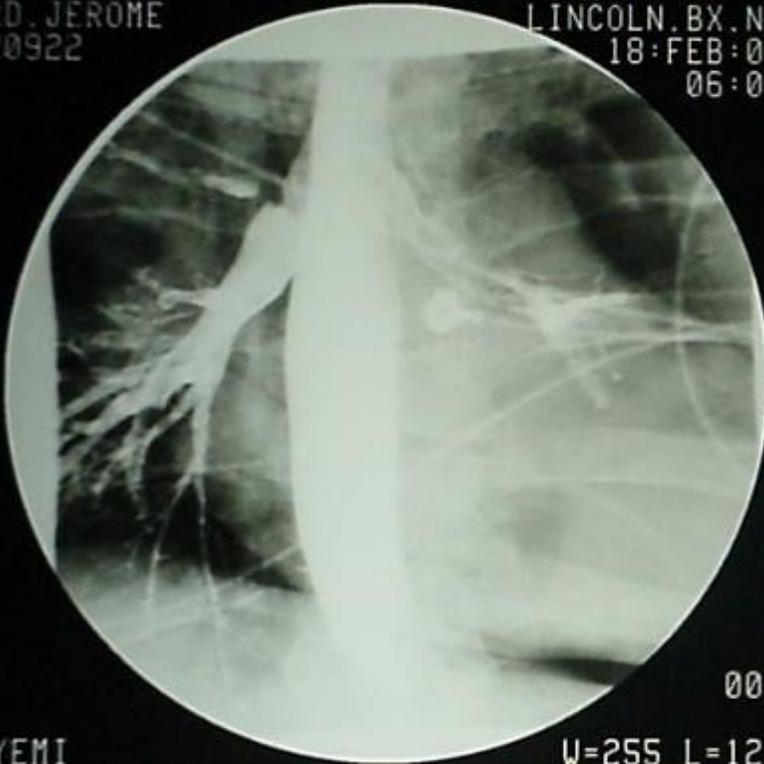

009

FAYEMI

W=255 L=127

FORD, JEROME  
1920922  
LINCOLN, BX, NY  
18:FEB:00  
06:03

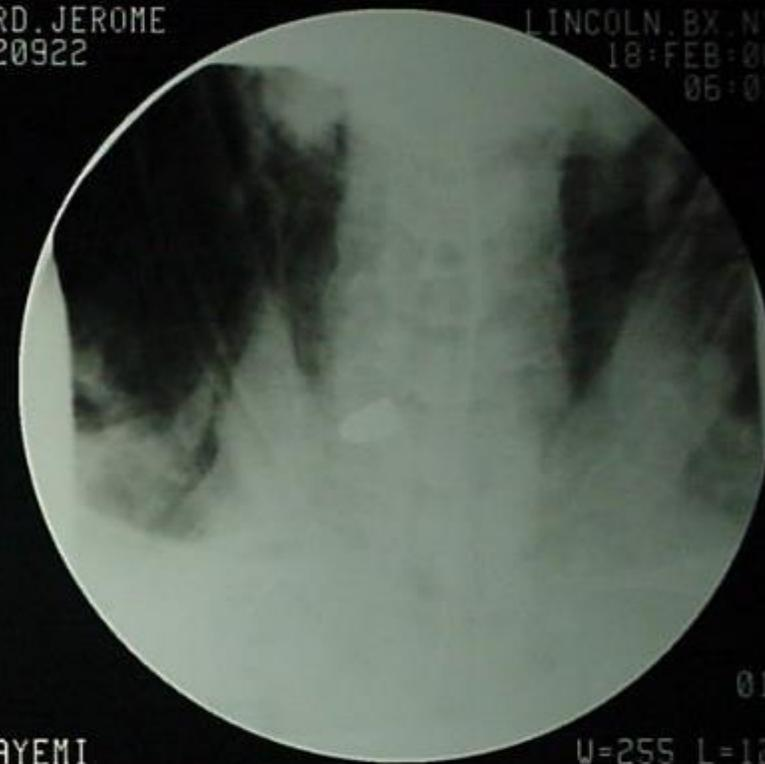

010

FAYEMI

W=255 L=127

FORD, JEROME  
1920922  
LINCOLN, BX, NY  
18:FEB:00  
06:03

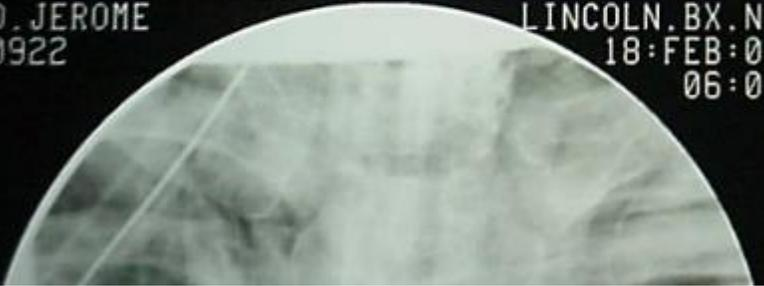

FORD, JEROME  
1920922  
LINCOLN, BX, NY  
18:FEB:00  
06:05

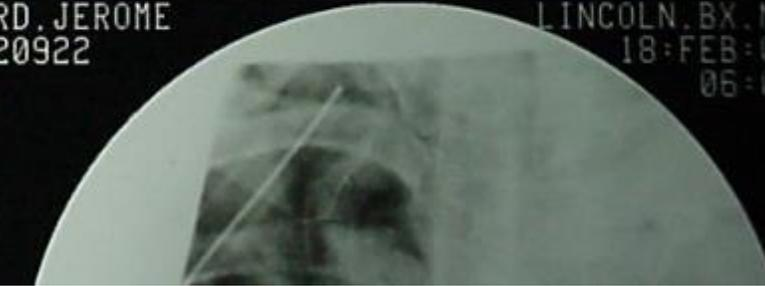

# ESOPHAGEAL RUPTURE

- Usually results from penetrating injury; sometimes blunt
- Signs
  - Dysphagia
  - Chest pain
  - Air under skin/mediastinum
  - Pneumothorax
  - Amylase or cloudy fluid in chest tube



# SUBCUTANEOUS EMPHYSEMA

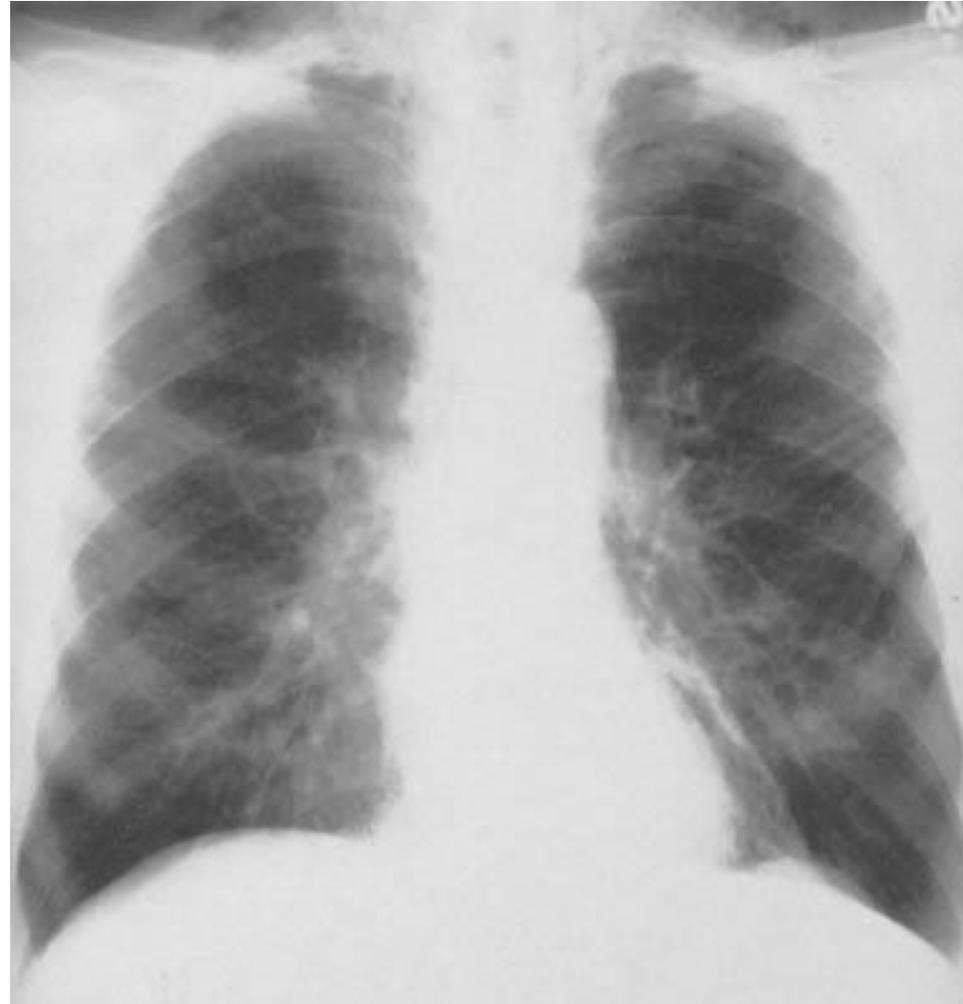

# ESOPHAGEAL RUPTURE

- **Suspect:**
  - esophagoscopy or esophagogram
- **Treatment:**
  - Chest tube
  - Broad spectrum antibiotics



# DIAPHRAGMATIC RUPTURE

- Herniation of abdominal content to the chest with possible strangulation
- More often diagnosed on the left side
- Respiratory insufficiency
- Small penetrating injuries often missed



# DIAPHRAGMATIC RUPTURE

- Suspect diagnosis if:
  - Elevated hemidiaphragm on chest film
  - Dense infiltrate over diaphragm
- Confirms diagnosis:
  - Intestines/NG tube in thorax
  - Peritoneal fluid draining from chest tube
  - CT



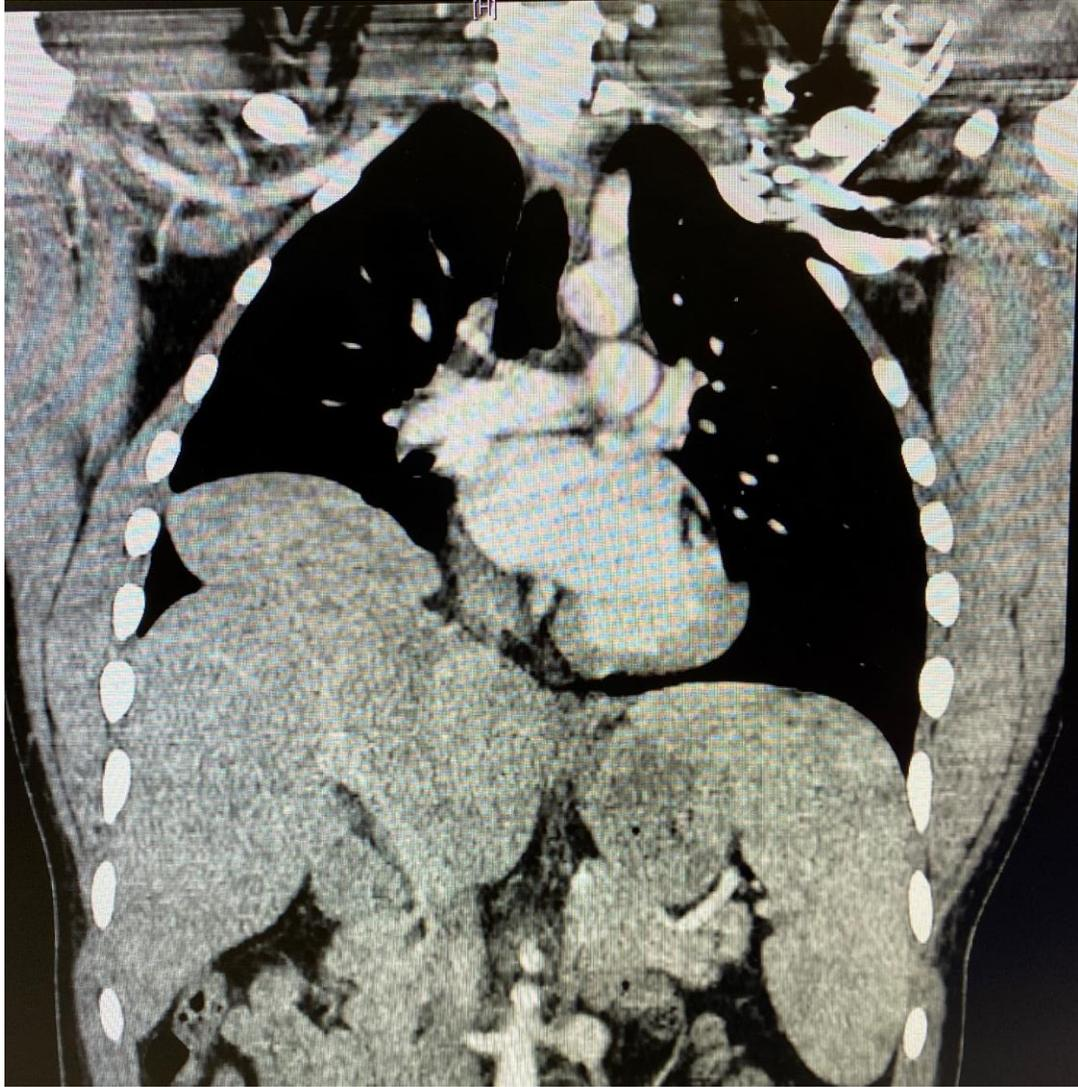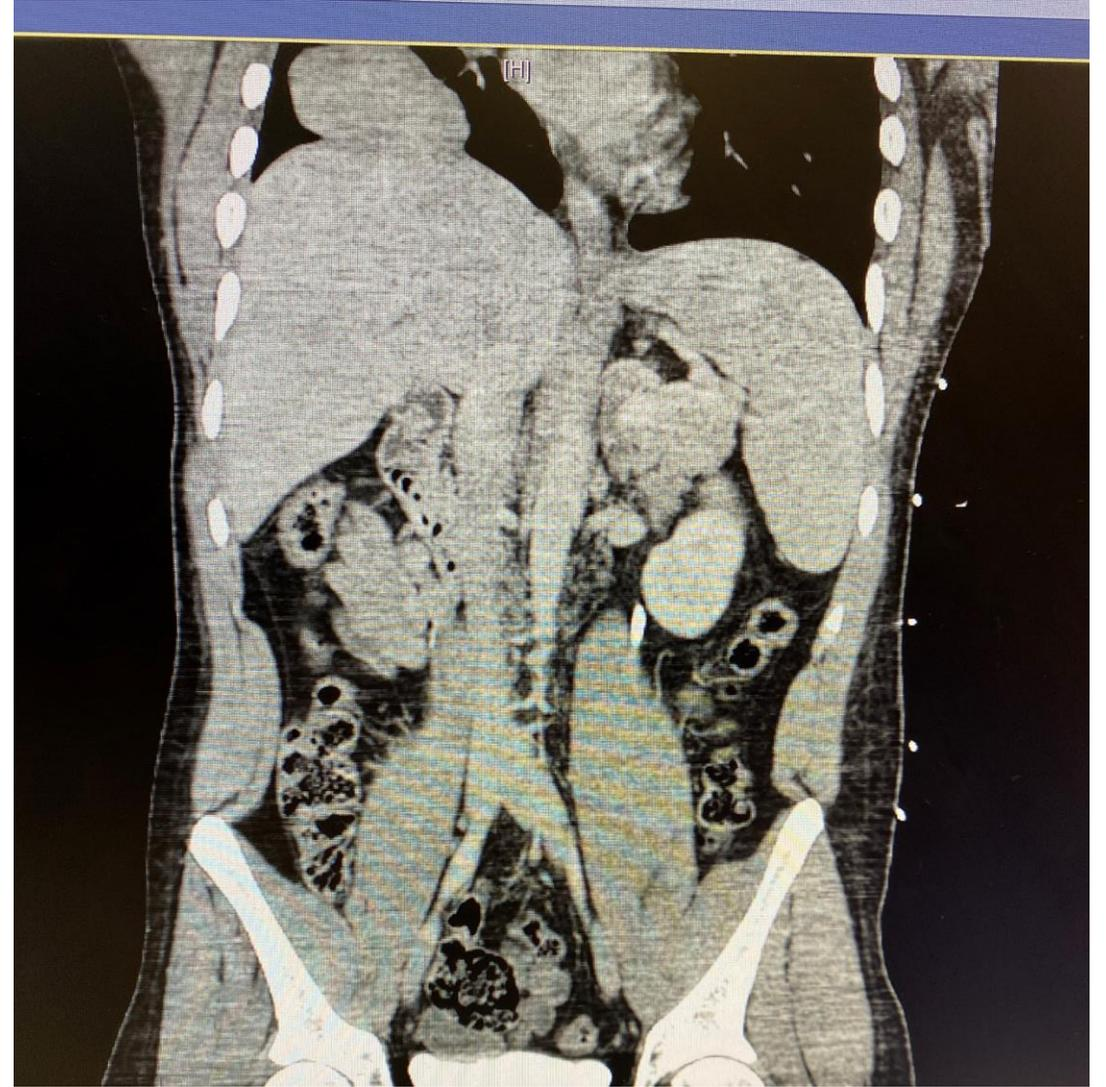

# DIAPHRAGMATIC RUPTURE

- Treatment:
  - Surgery
  - NGT





# INTESTINE IN CHEST

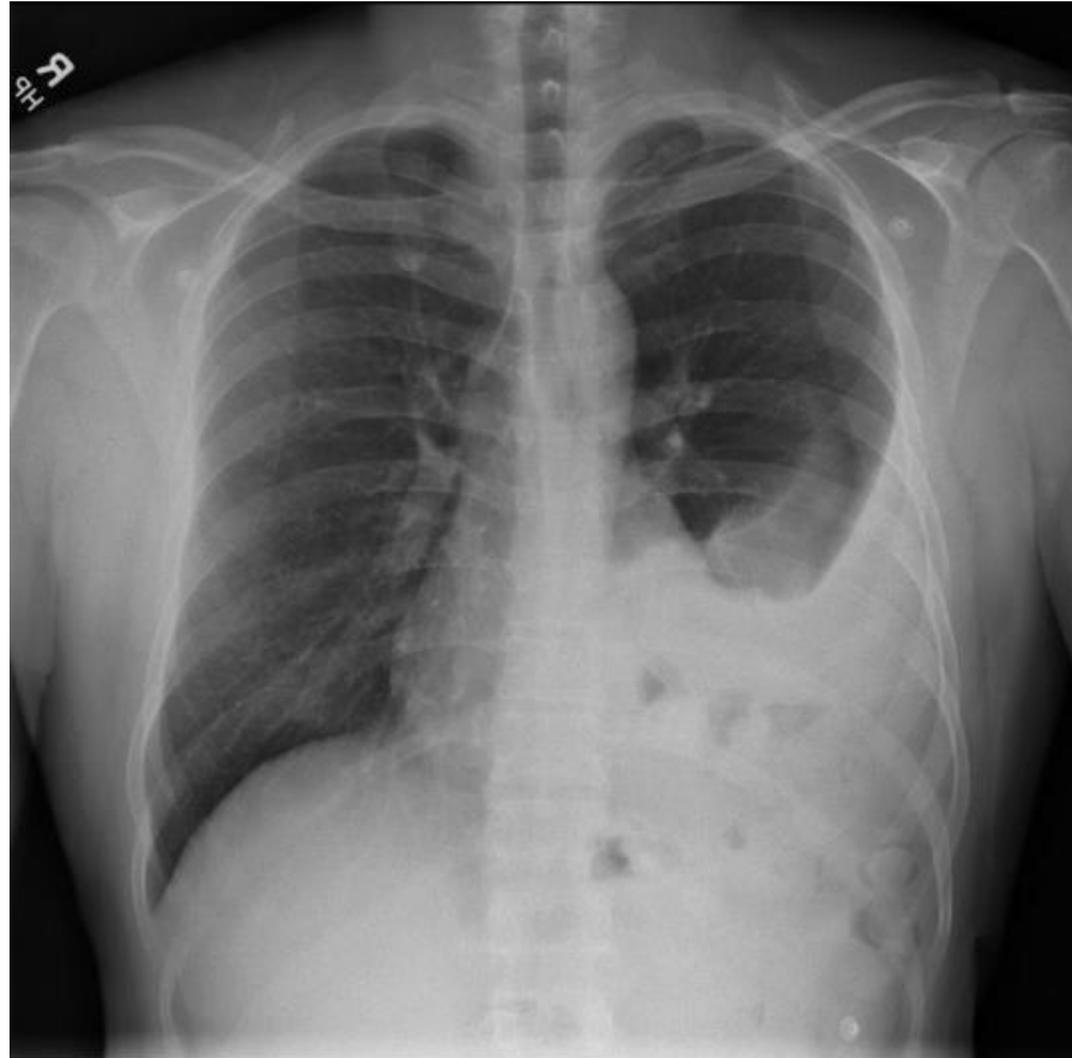

# STOMACH IN CHEST

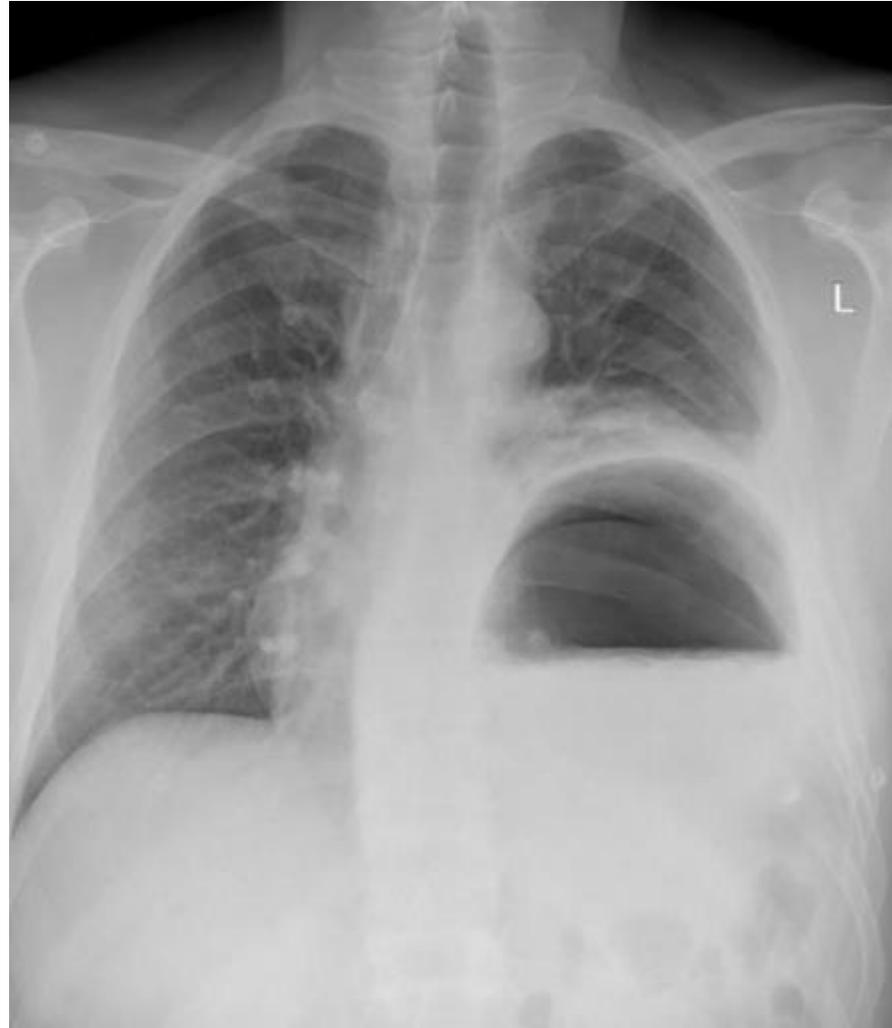

# DIAPHRAGMATIC RUPTURE

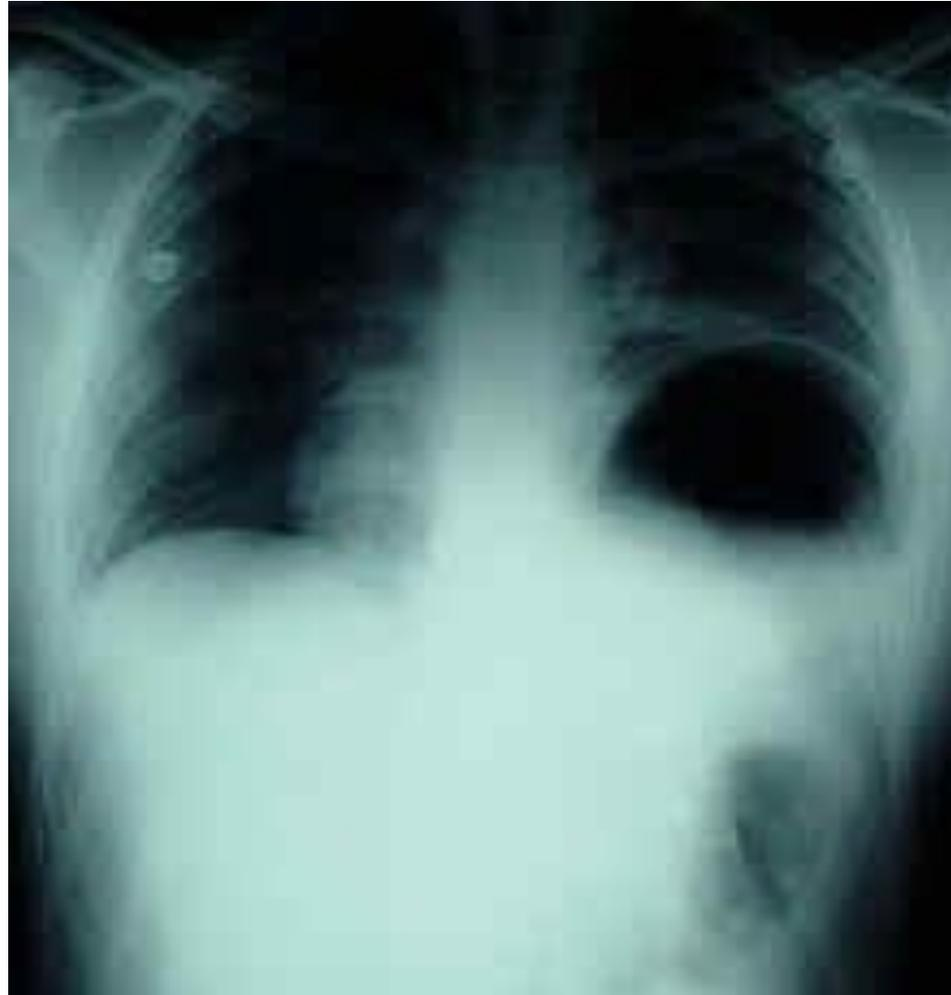

# MYOCARDIAL CONTUSION

- True or not
- Not common
- Diagnosis:
  - EKG - CVP's; CAP's; "T" waves inverted; "ST" segments elevated; A Fib or BBB
  - Echocardiogram – abnormal wall movements; pericardial fluid
  - Cardiac enzymes- CPK-MB; CK's; Troponin I



# MYOCARDIAL CONTUSION

- Treatment:
  - Cardiac monitor
- Prognosis:
  - Complete resolution if no fatal arrhythmias occur < 24 hours



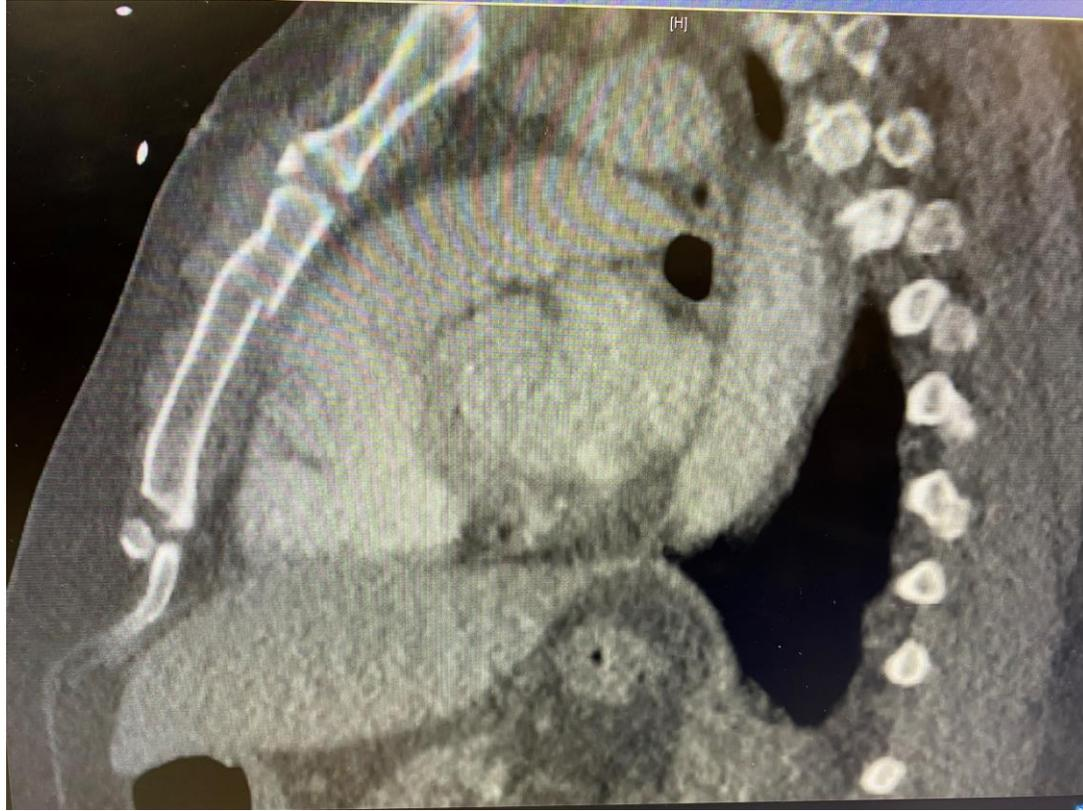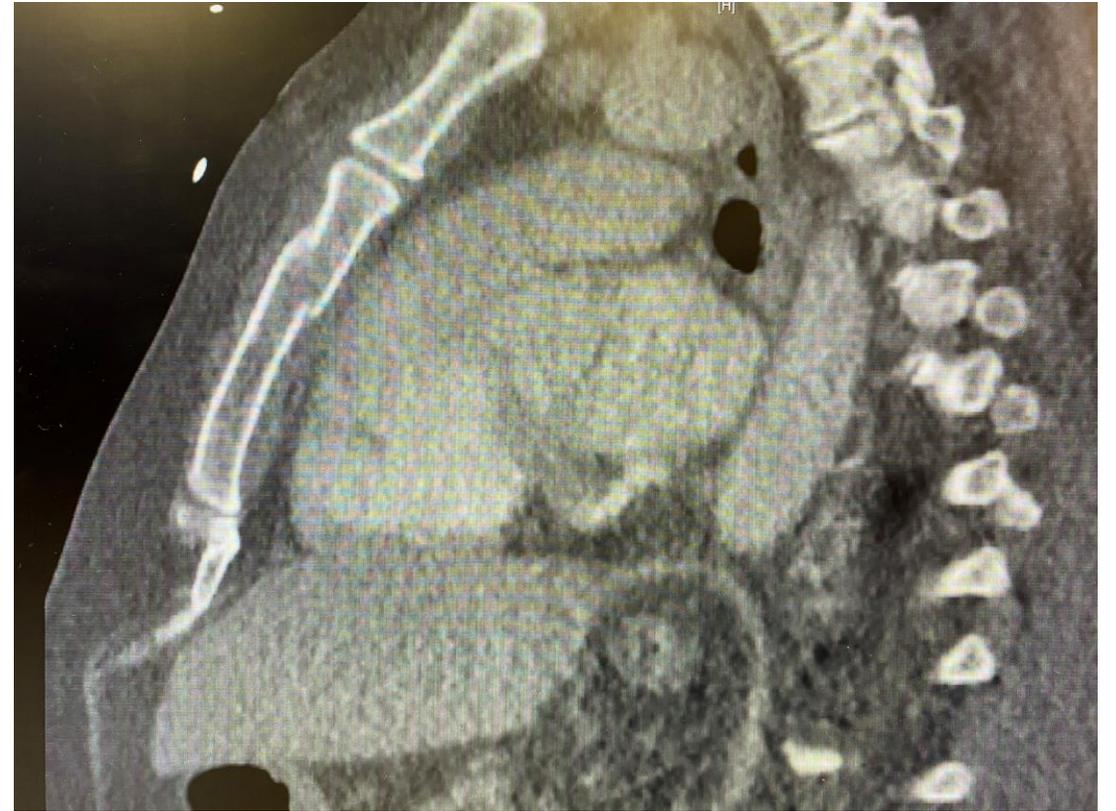

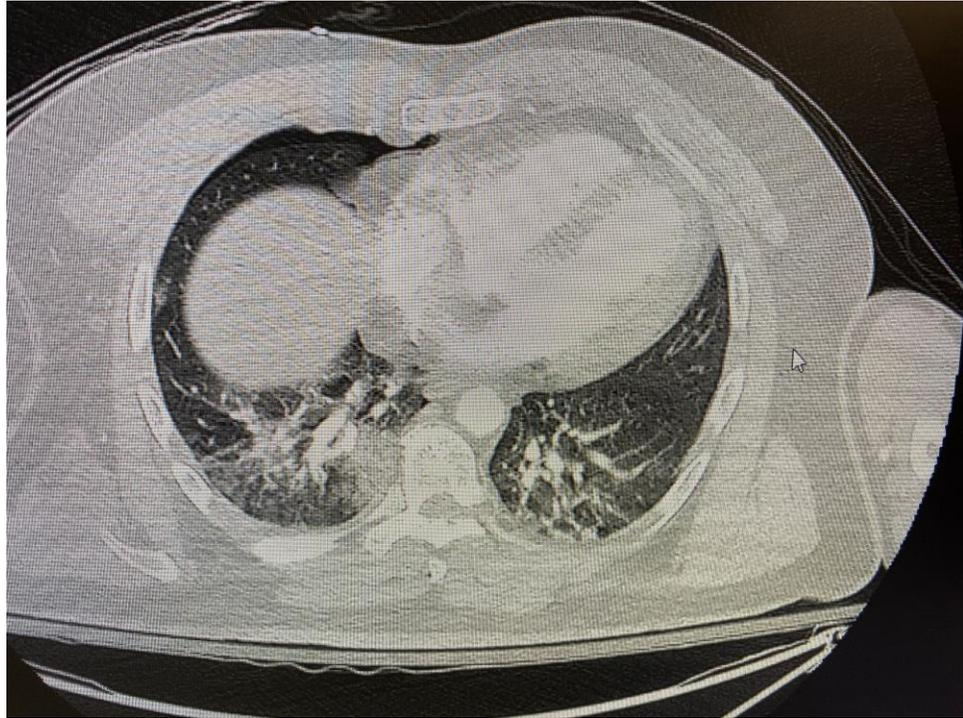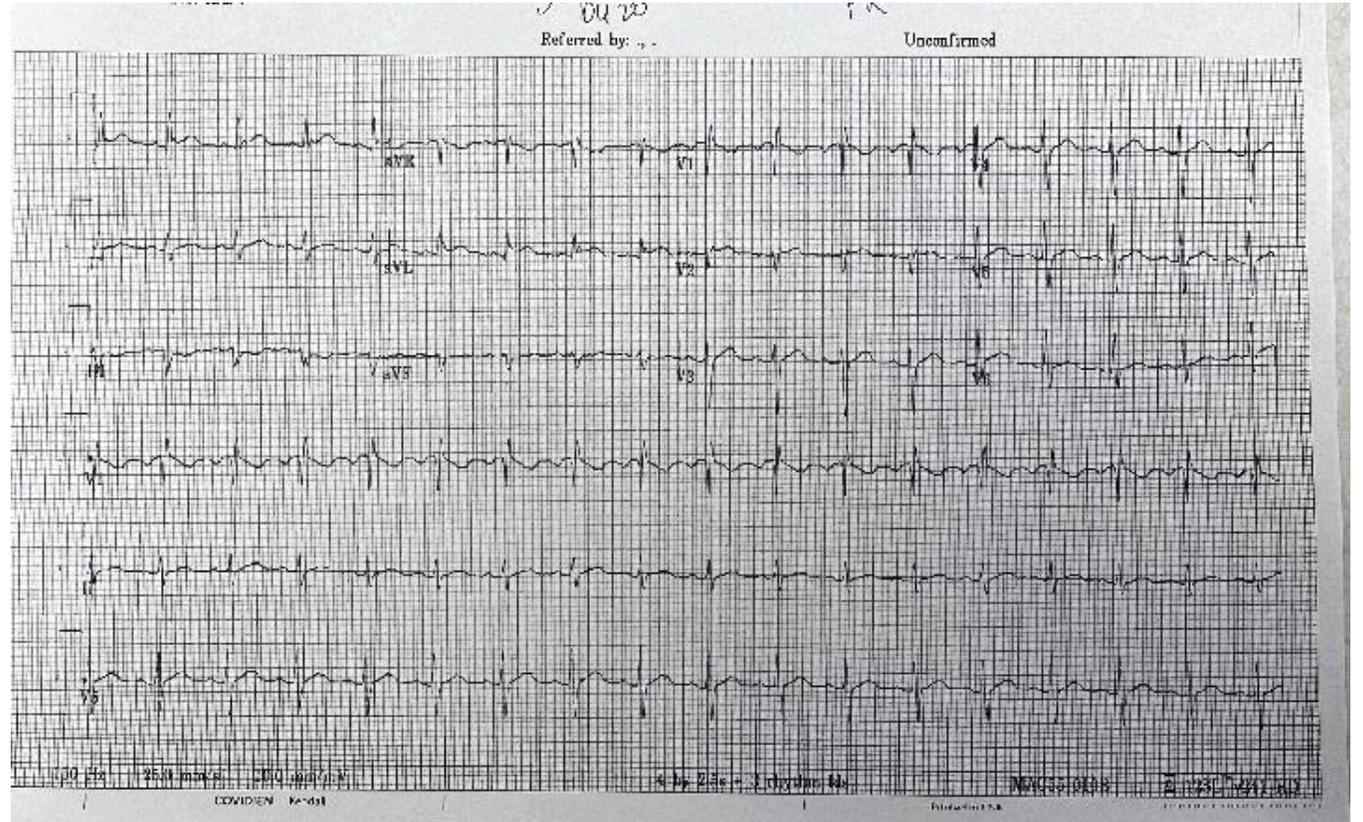

# INDICATIONS FOR ED THORACOTOMY

- Penetrating trauma to trunk with some sign of life in the field
- Impending cardiovascular collapse as a result of trauma to trunk
- Suspicion cardiac tamponade
- More than 1500 mL of blood in chest or more than 200 mL/hour for > 2 hours in selected patients??





# ED-THORACOTOMY



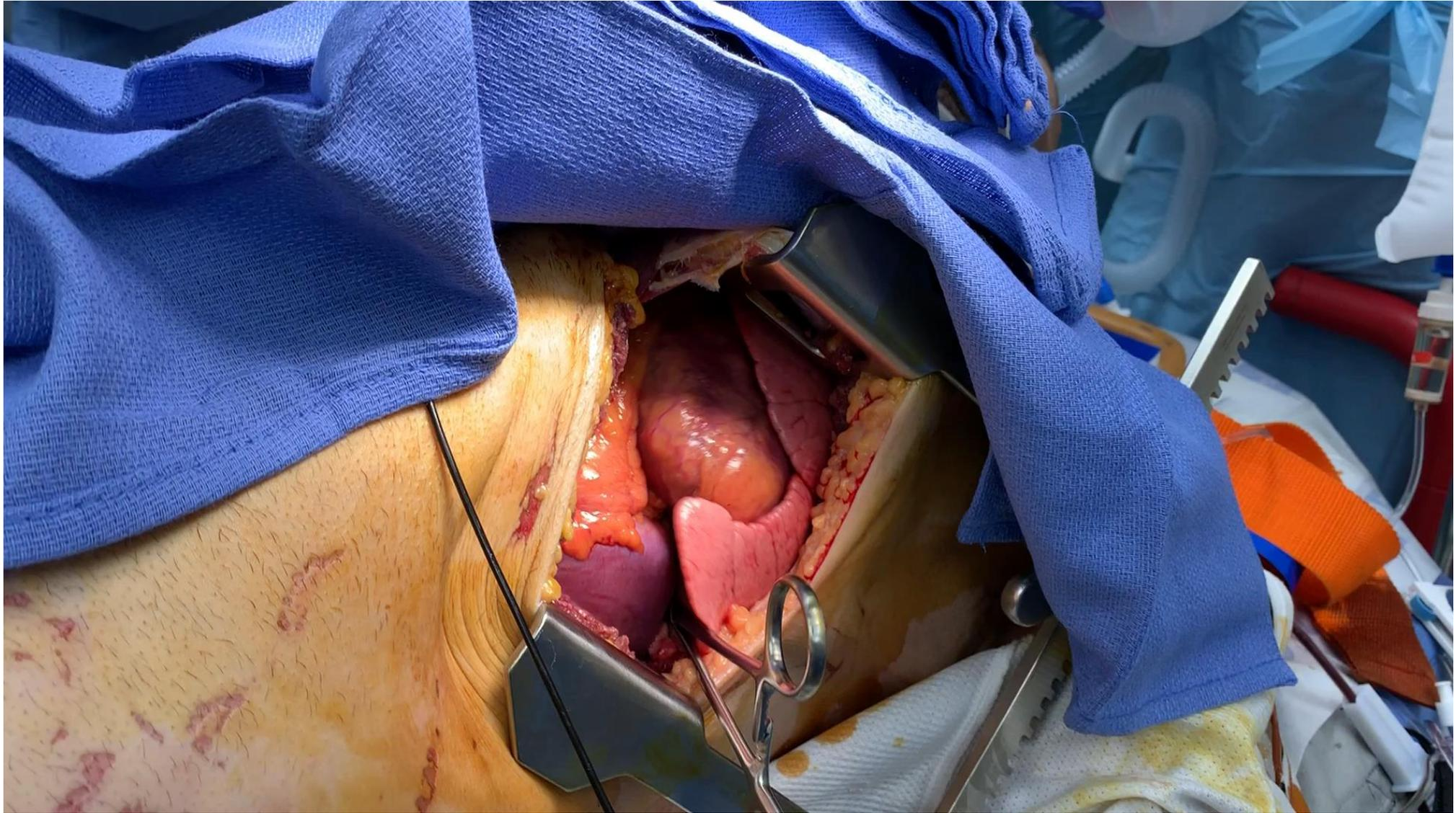

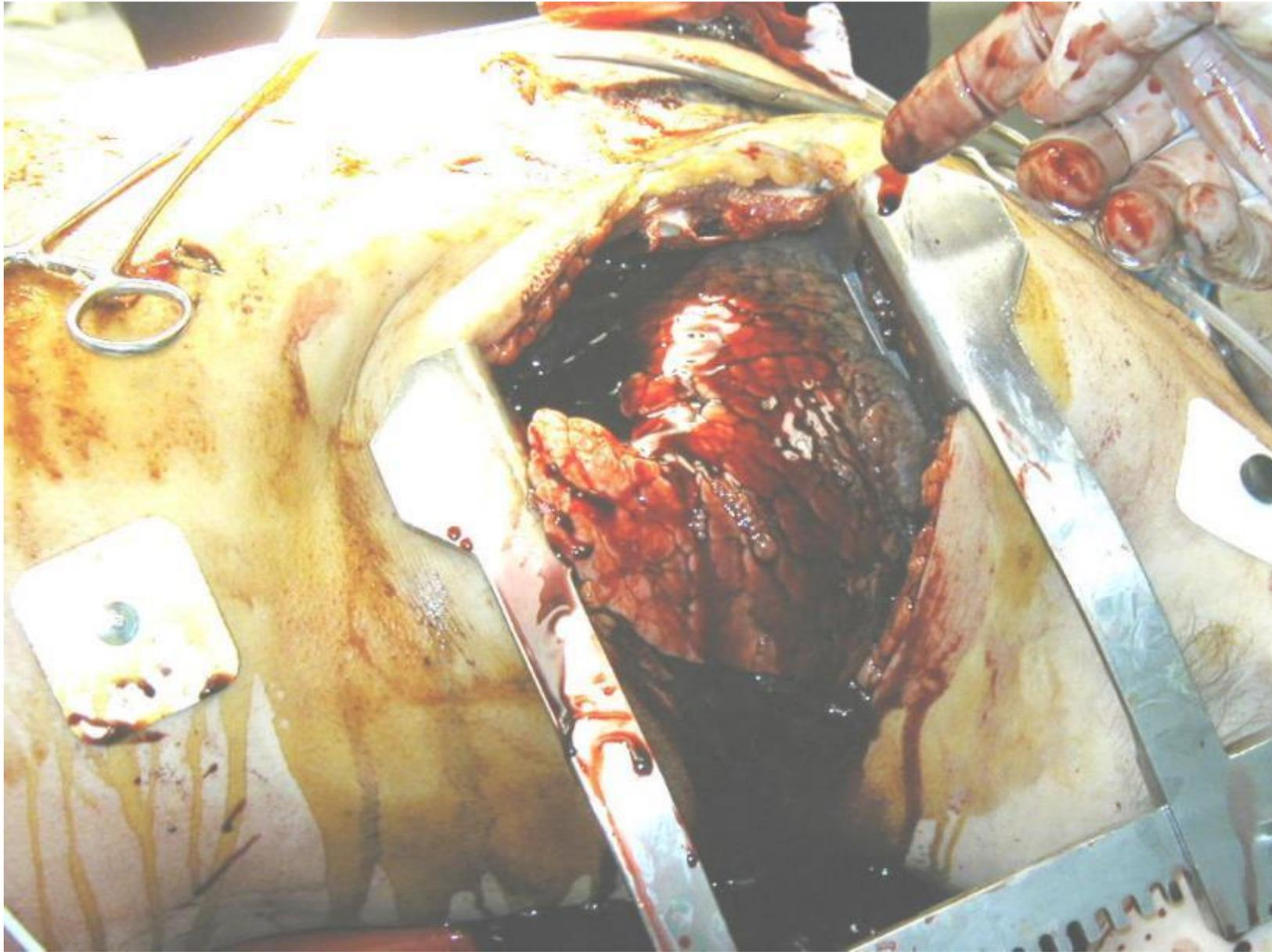

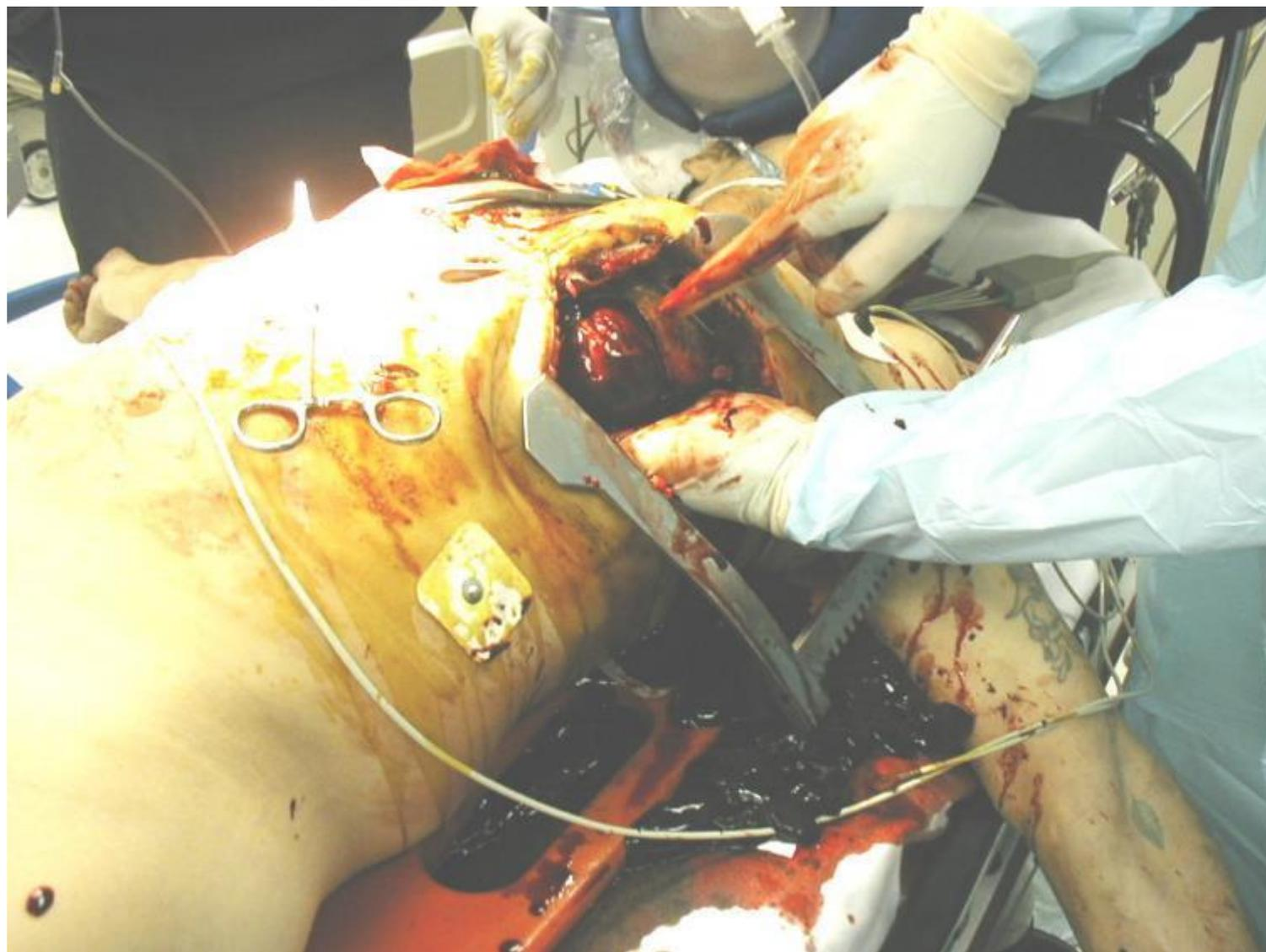

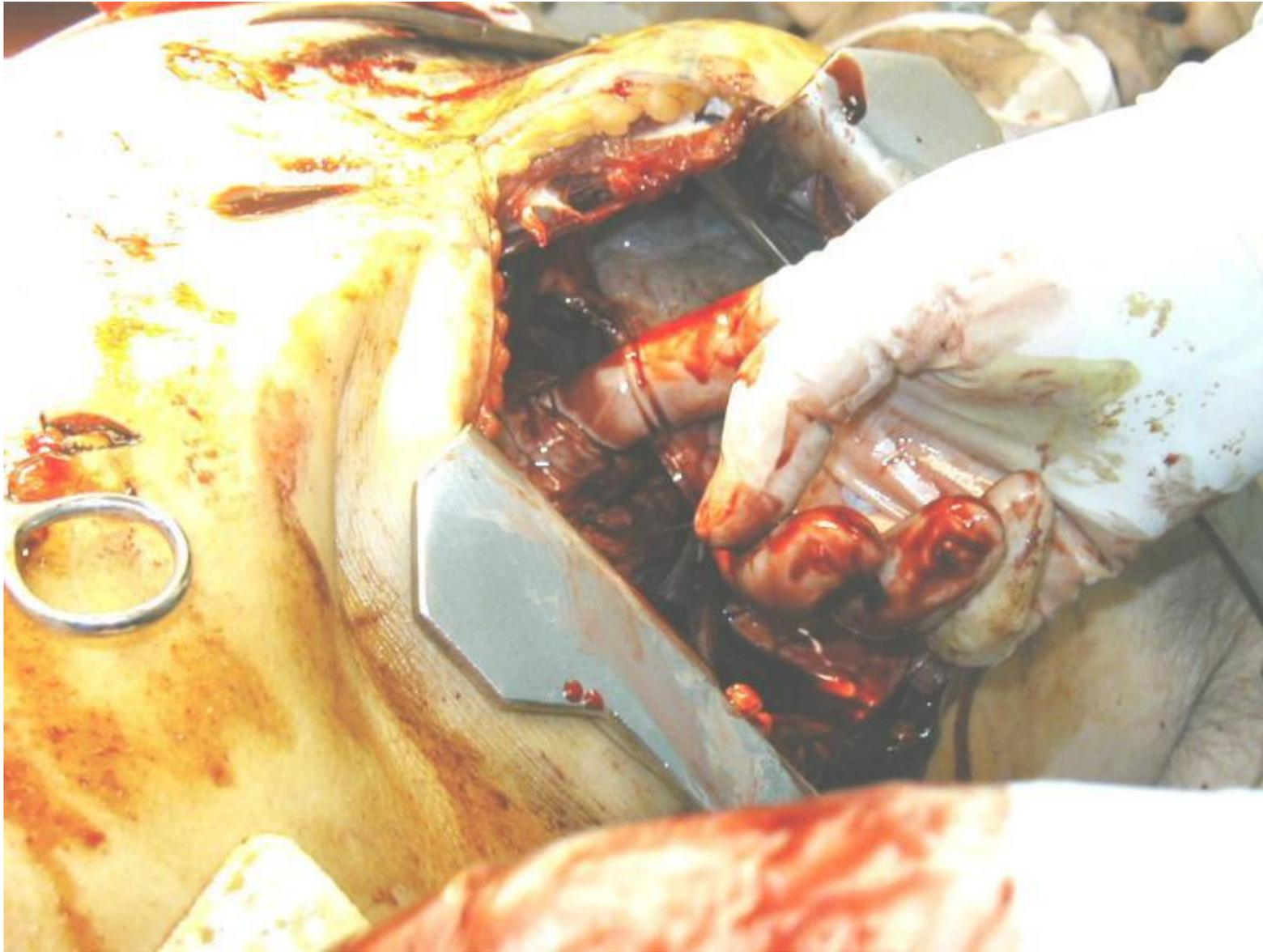

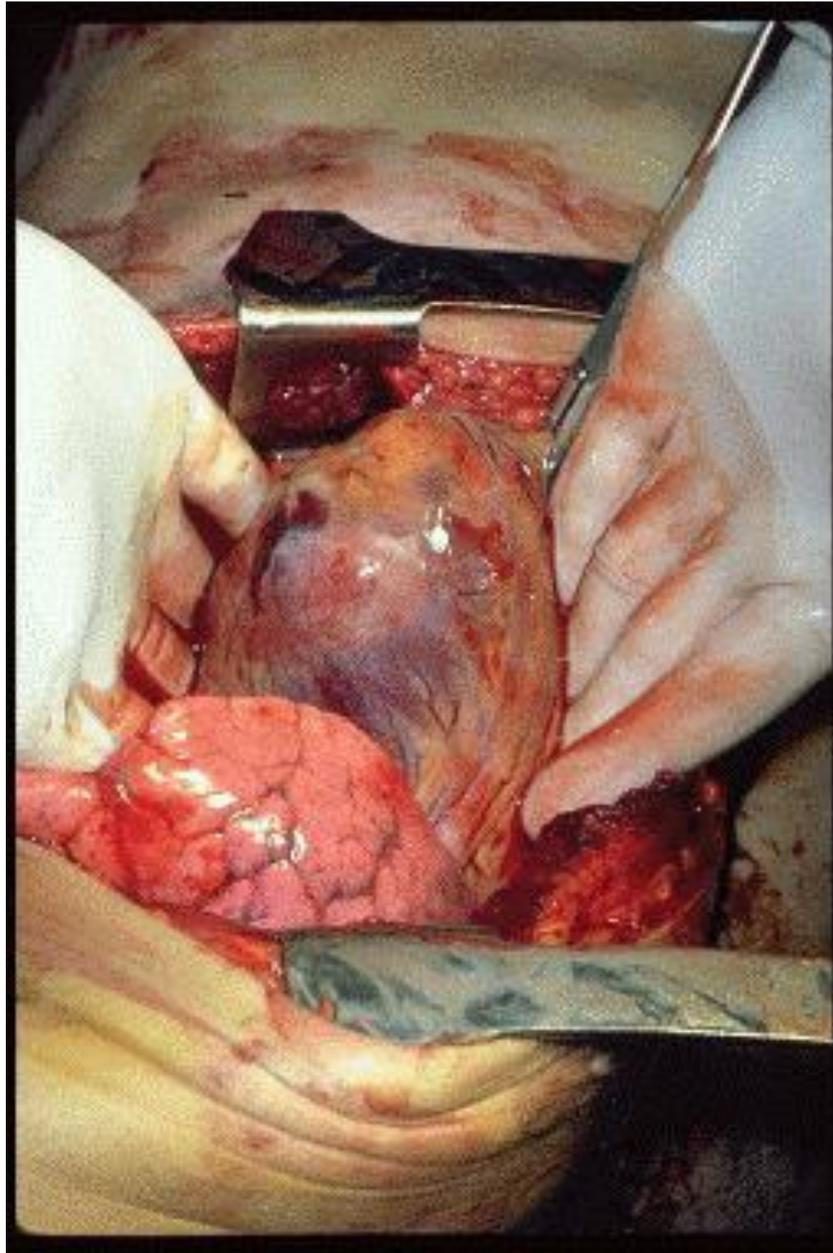

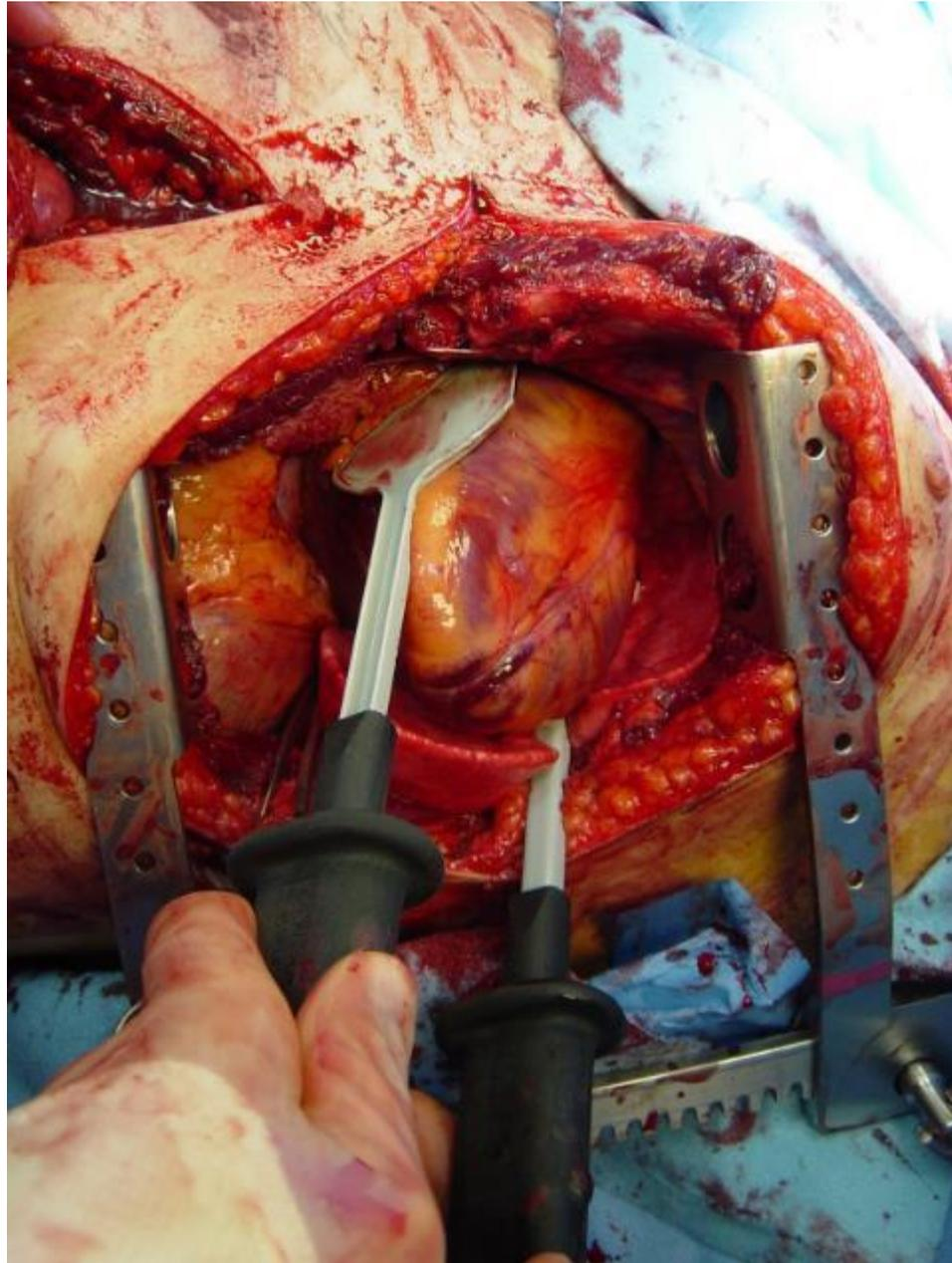

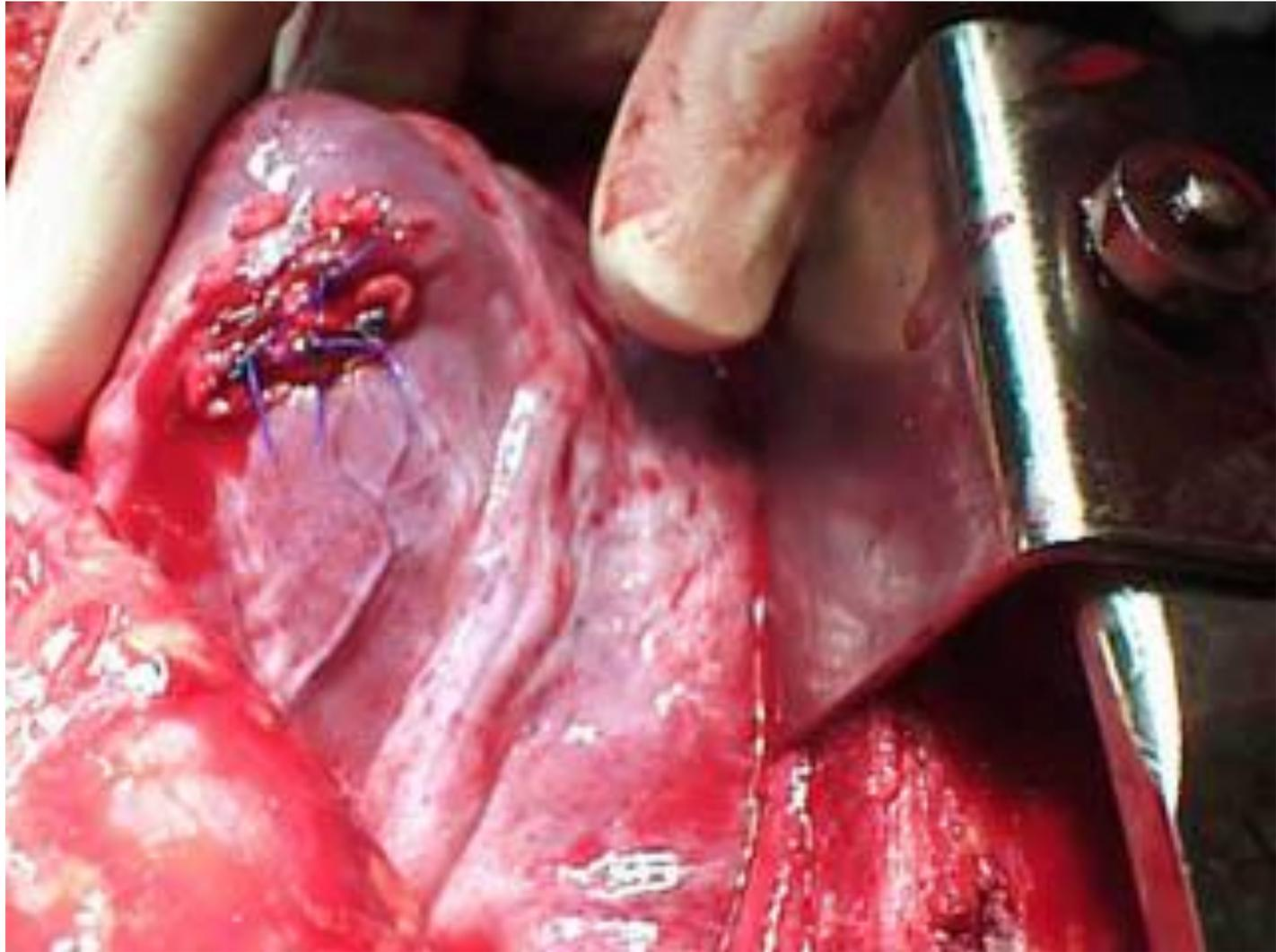



# INDICATIONS FOR THORACOTOMY IN THE OR

- $> 1500$  mL/hr of bleeding when inserting chest tube
- Continues bleeding of  $> 200$  mL/hr thru the chest tube
- Air leak despite of two chest tube
- Suspected cardiac tamponade



# CHEST TUBE PLACEMENT

- Always indicated
  - Tension pneumothorax
  - Massive hemothorax
  - Suspected tracheobronchial laceration
  - Esophageal rupture
  - Intubated patients with chest trauma in those being air transport
  - OR for other reasons
- Not always indicated
  - Small pneumo/hemothorax
  - “Flail chest”



# DPL IN CHEST TRAUMA

- Indicated for:
  - Penetrating trauma below 4<sup>th</sup> intercostal space
  - Suspected diaphragmatic rupture
- RBC 5,000 - 10,000 in penetrating and >100,000 in blunt trauma require exploratory laparotomy





# ABDOMINAL AND PELVIC TRAUMA

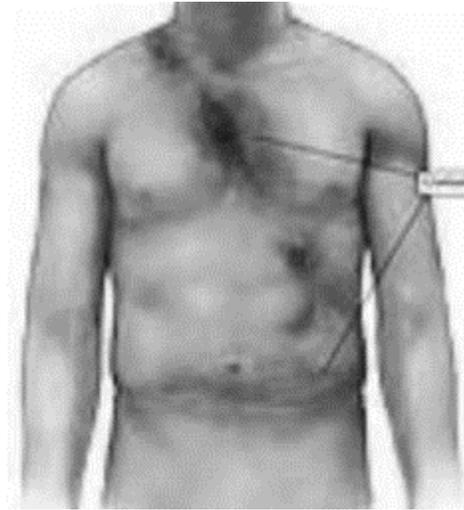

- 35-year-old male passenger in high-speed motor vehicle collision
- BP: 105/80; Pulse: 110; RR: 18
- GCS score: 15
- Complaining of pain in chest, abdomen, and pelvis



# ABDOMINAL TRAUMA: INCIDENCE AND MORTALITY

- Incidence
  - MVA's: 7-20%
  - Falls: 5-15%
- Mortality
  - Major trauma: 4-30%
  - GSW: 5-15%
  - Stab wounds: 1-2%



# **ABDOMINAL TRAUMA: DIAGNOSIS AND TREATMENT PRIORITY**

- Recognize shock or intra-abdominal bleeding
- Start resuscitative measurements
- Determine if the abdomen is the source of the shock
- Determine if OR is needed



# ABDOMINAL TRAUMA: DIAGNOSIS AND TREATMENT PRIORITY

- Complete secondary survey; review all the diagnostics studies
- Re-evaluate





# ABDOMINAL AND PELVIC TRAUMA

- The signs of bladder injury have historically included blood at the urethral meatus, perineal ecchymosis, and a high-riding prostate on physical examination. Today, the high-riding prostate indicator is considered unreliable and not useful in determining which patients should undergo further investigation.
- Given the successful use of preperitoneal pelvic packing to control pelvic hemorrhage from pelvic fractures, this section was updated to include this option.



# ABDOMINAL TRAUMA: PHYSICAL EXAM

- Inspection
- Auscultation
- Percussion
- Palpation
- Genital exam
- Rectal exam



# ABDOMINAL TRAUMA

- EKG
- Laboratories
- Radiography



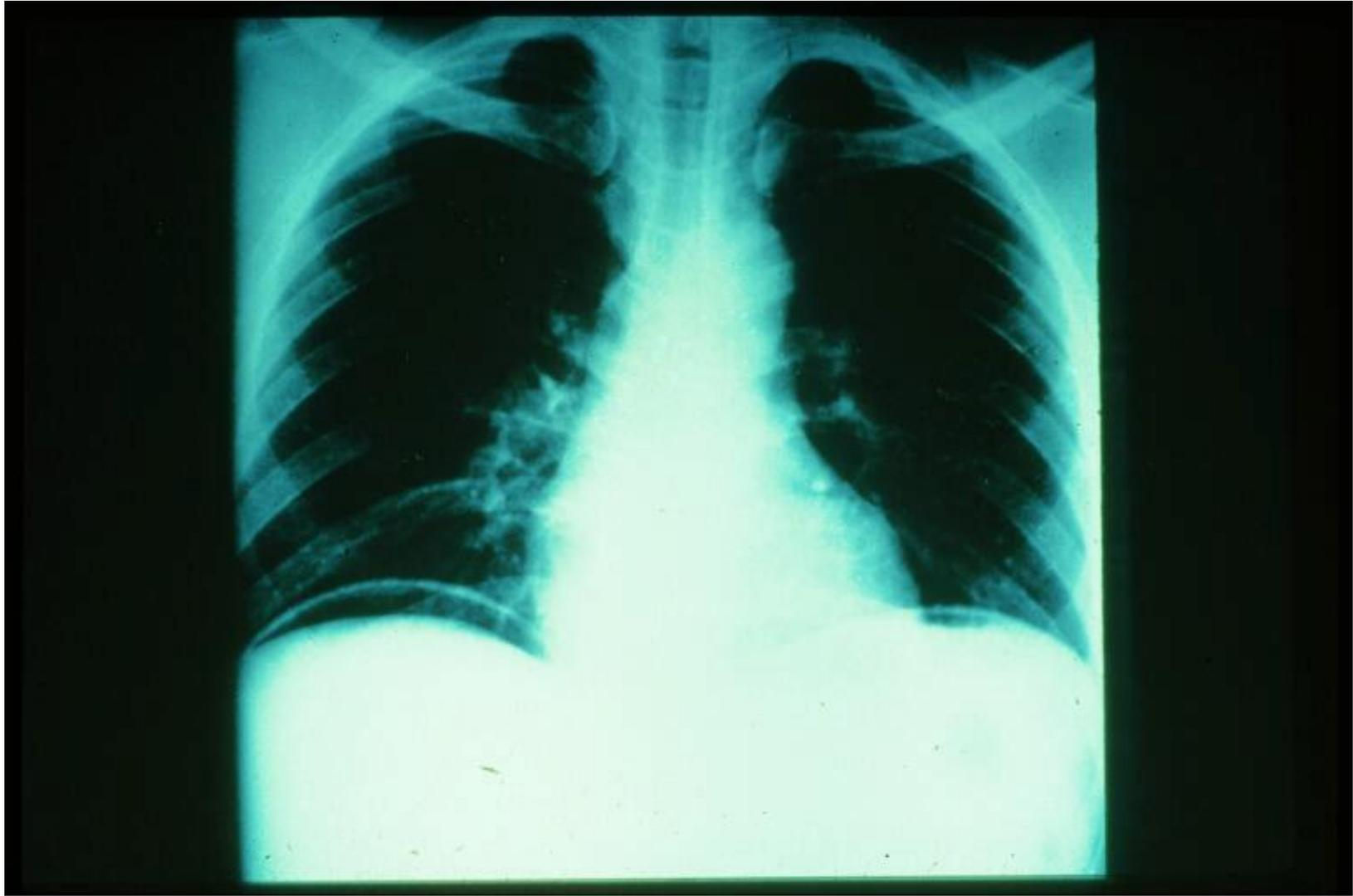

# HEMOPERITONEUM

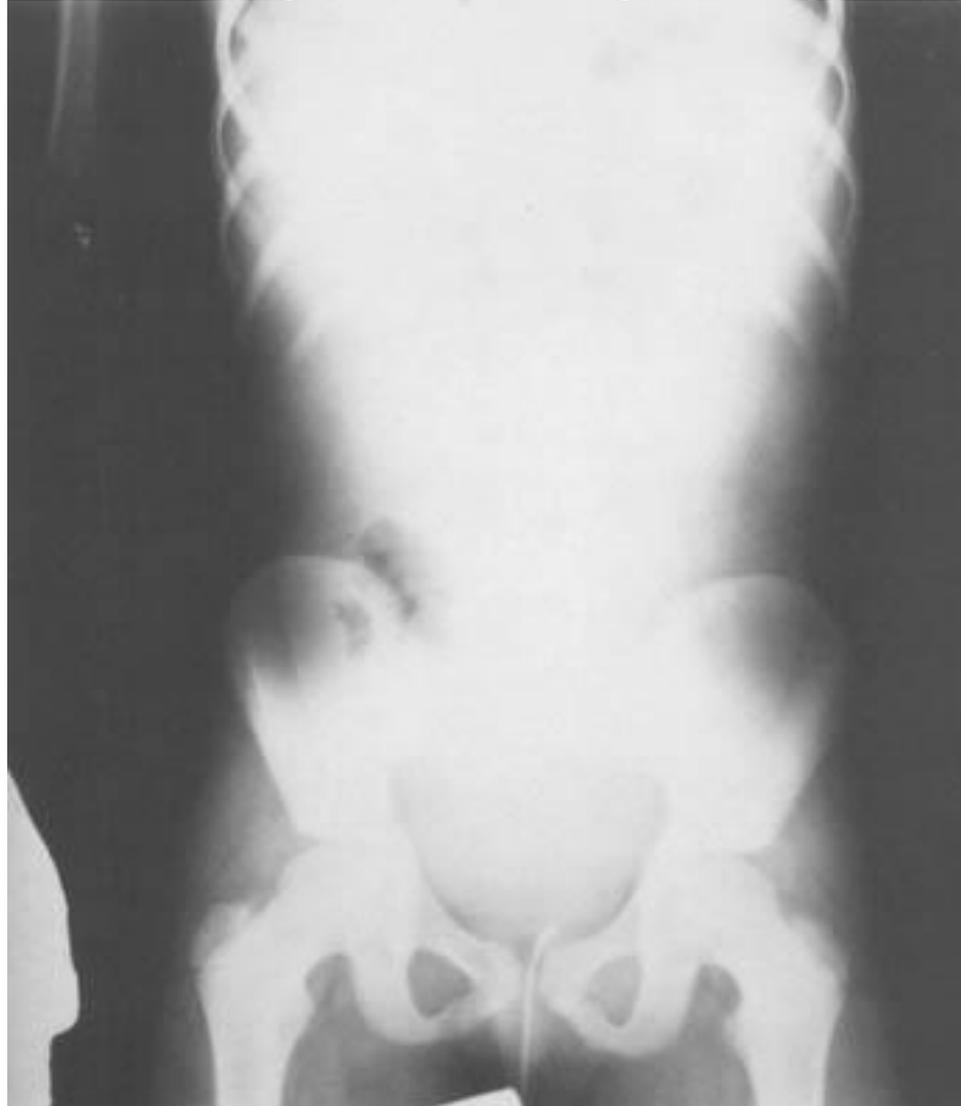

# ABDOMINAL TRAUMA: NGT

- Decompress stomach
- Decrease risk for aspiration
- Reveal UGI bleed
- Required prior to DPL
- Remove toxins
- Contraindicated in cribriform plate fracture, nasal fracture, or facial bleeding (use OGT)



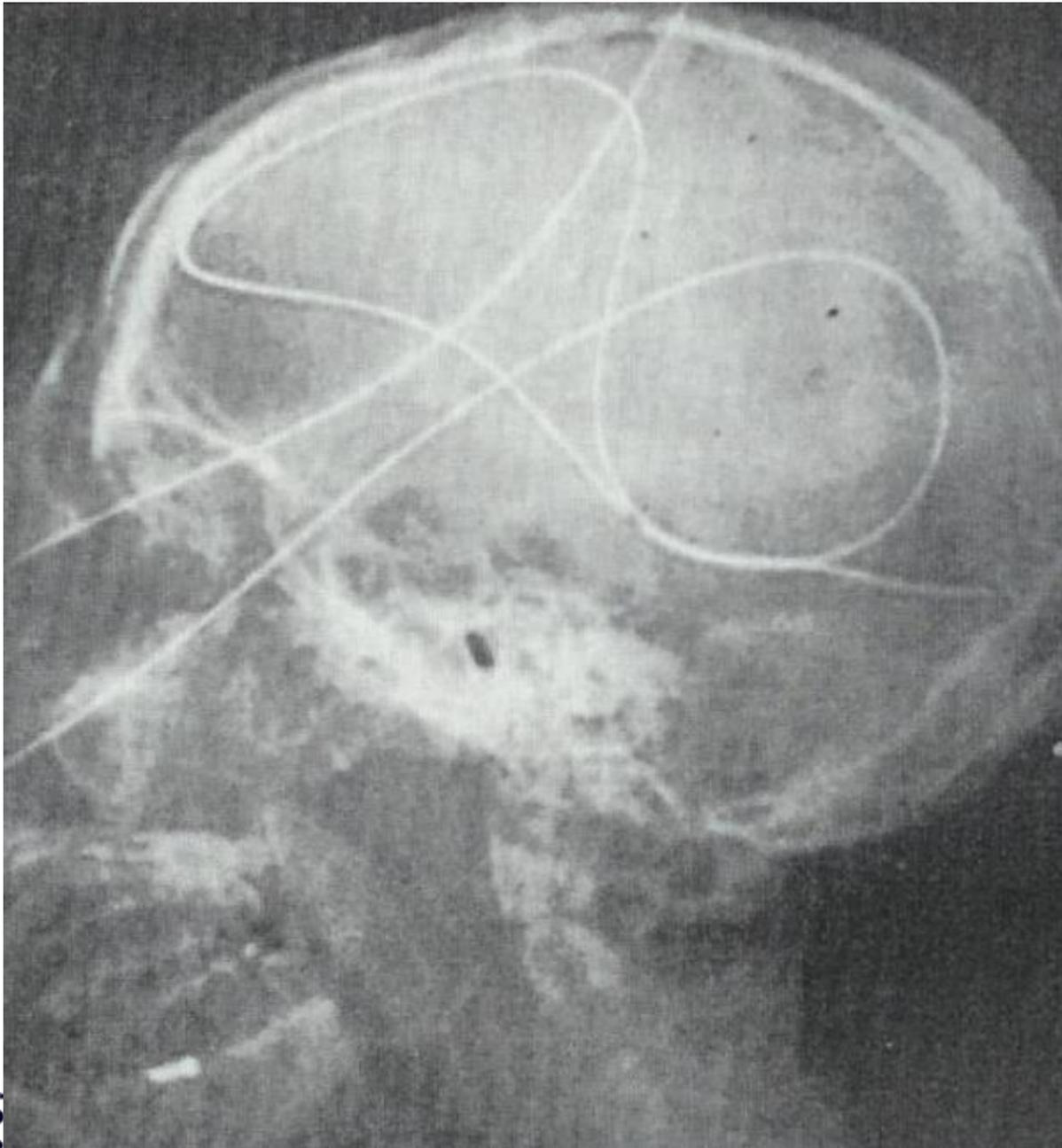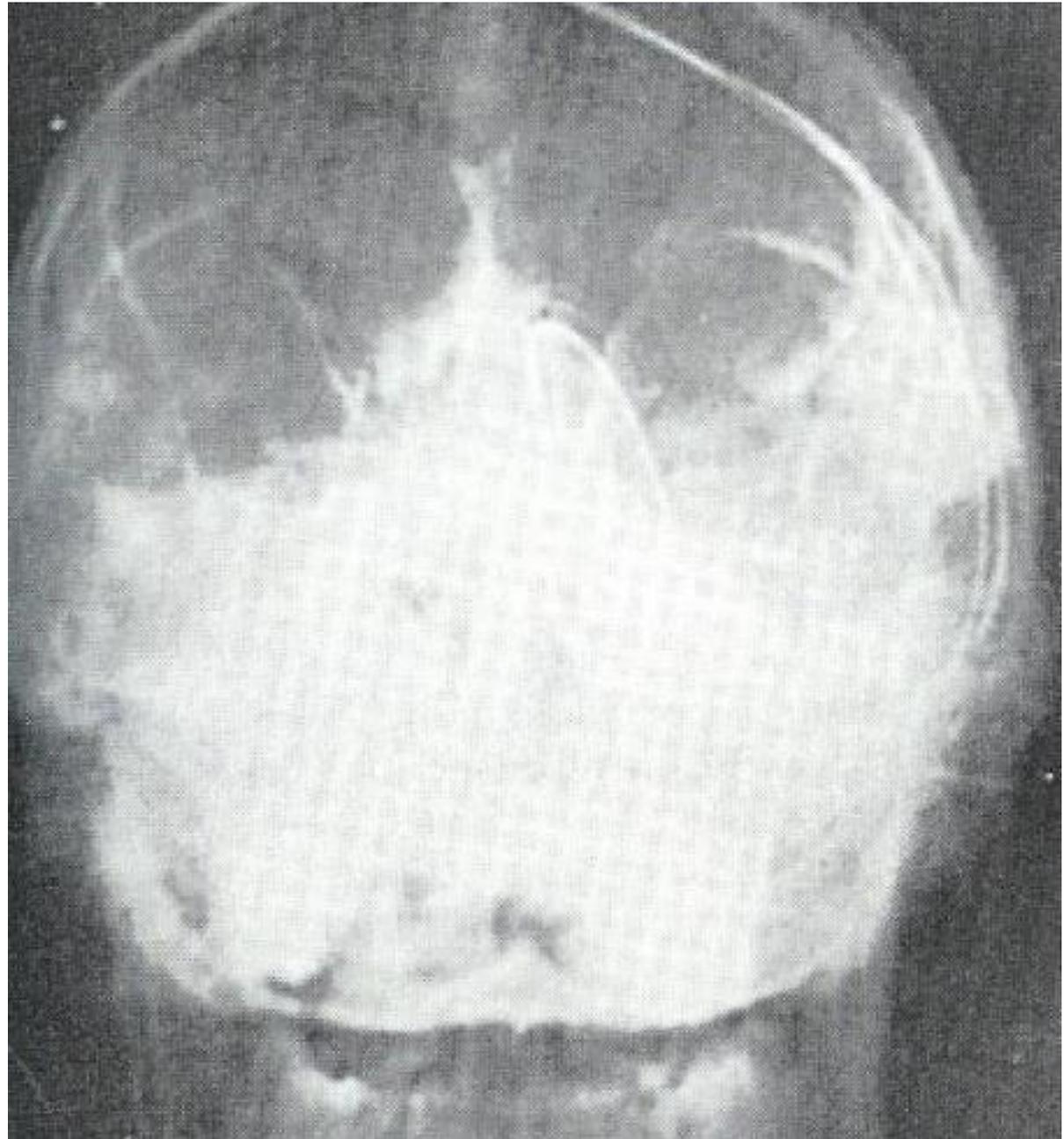

# ABDOMINAL TRAUMA: FOLEY CATHETER

- Check prostate and urethral meatus prior to insertion
- Insert prior DPL





# SONOGRAPHY / ULTRASOUND

- No invasive
- Fast
- Painless



# E-FAST: EXTENDED FOCUSED ASSESSMENT SONOGRAPHY IN TRAUMA

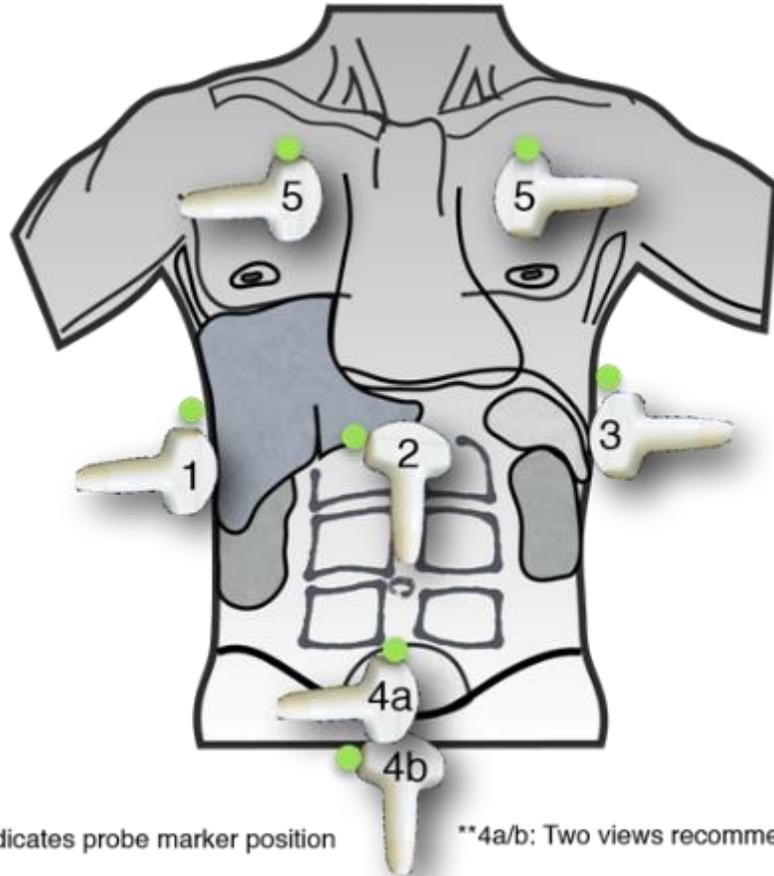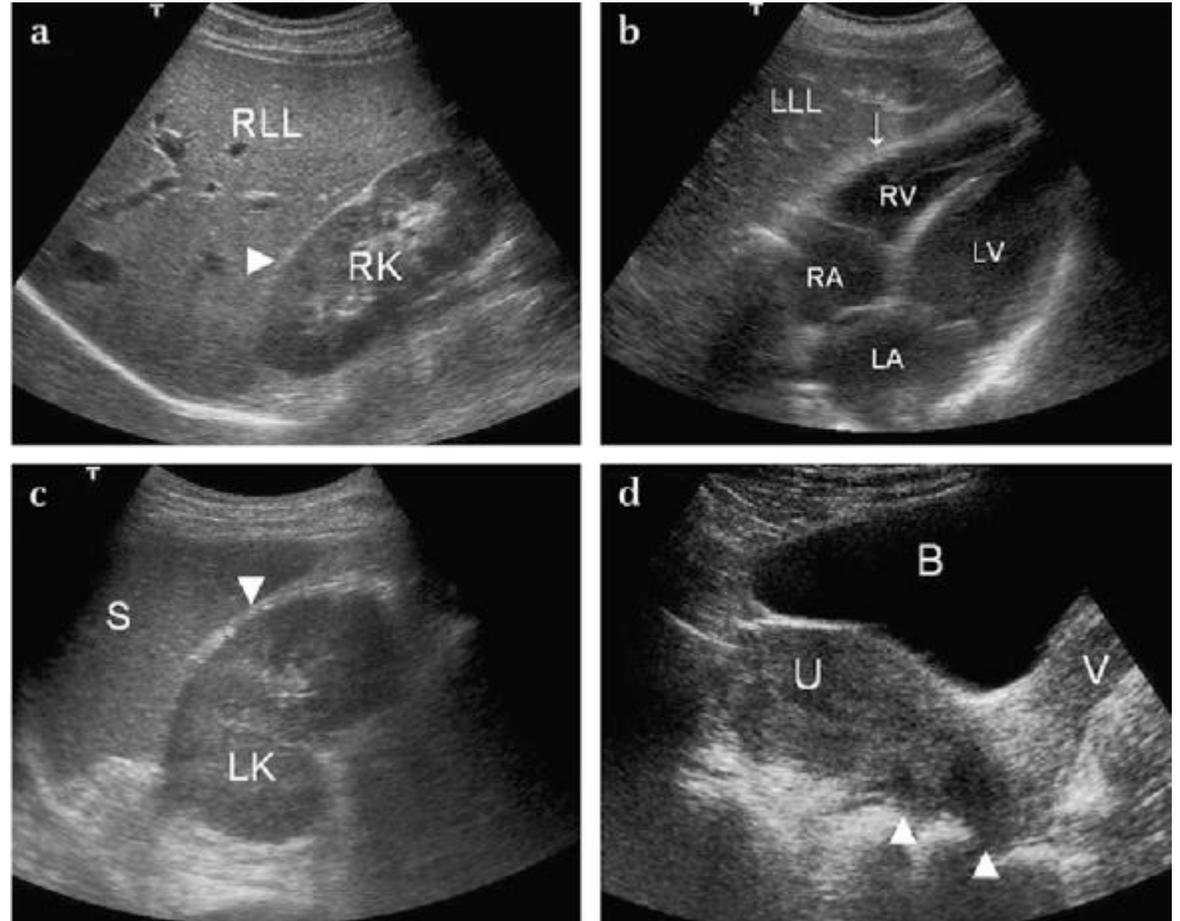

# PERICARDIAL FLUID

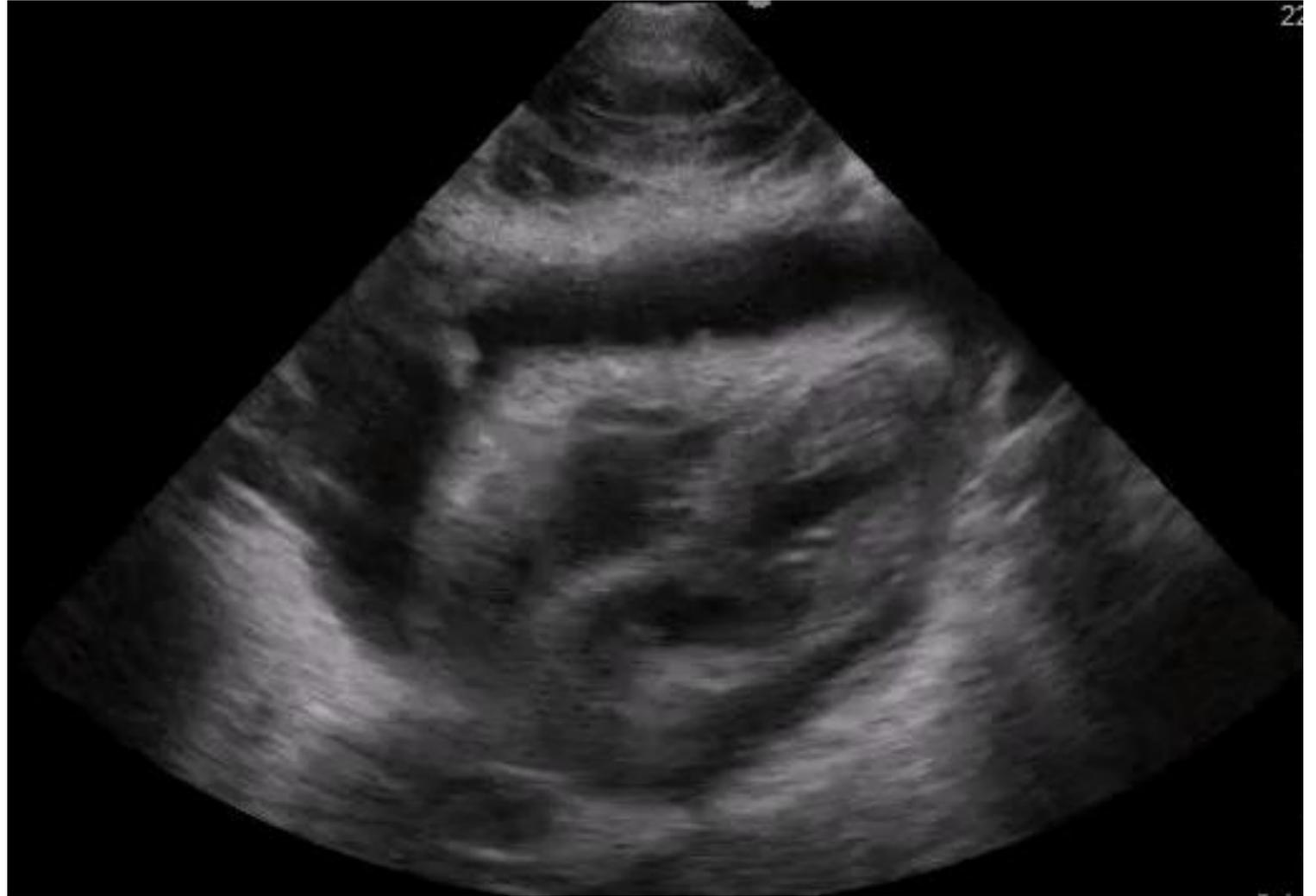

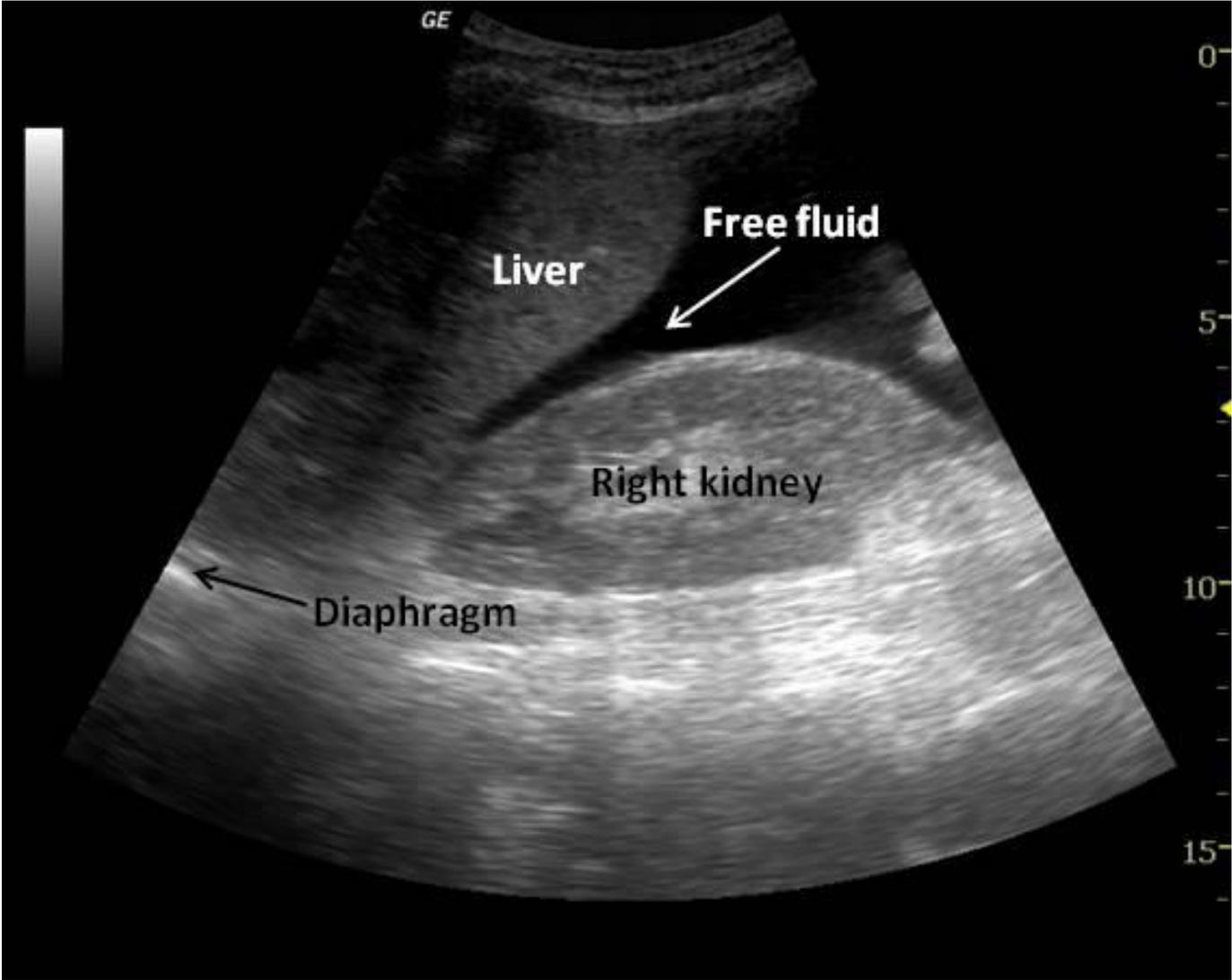

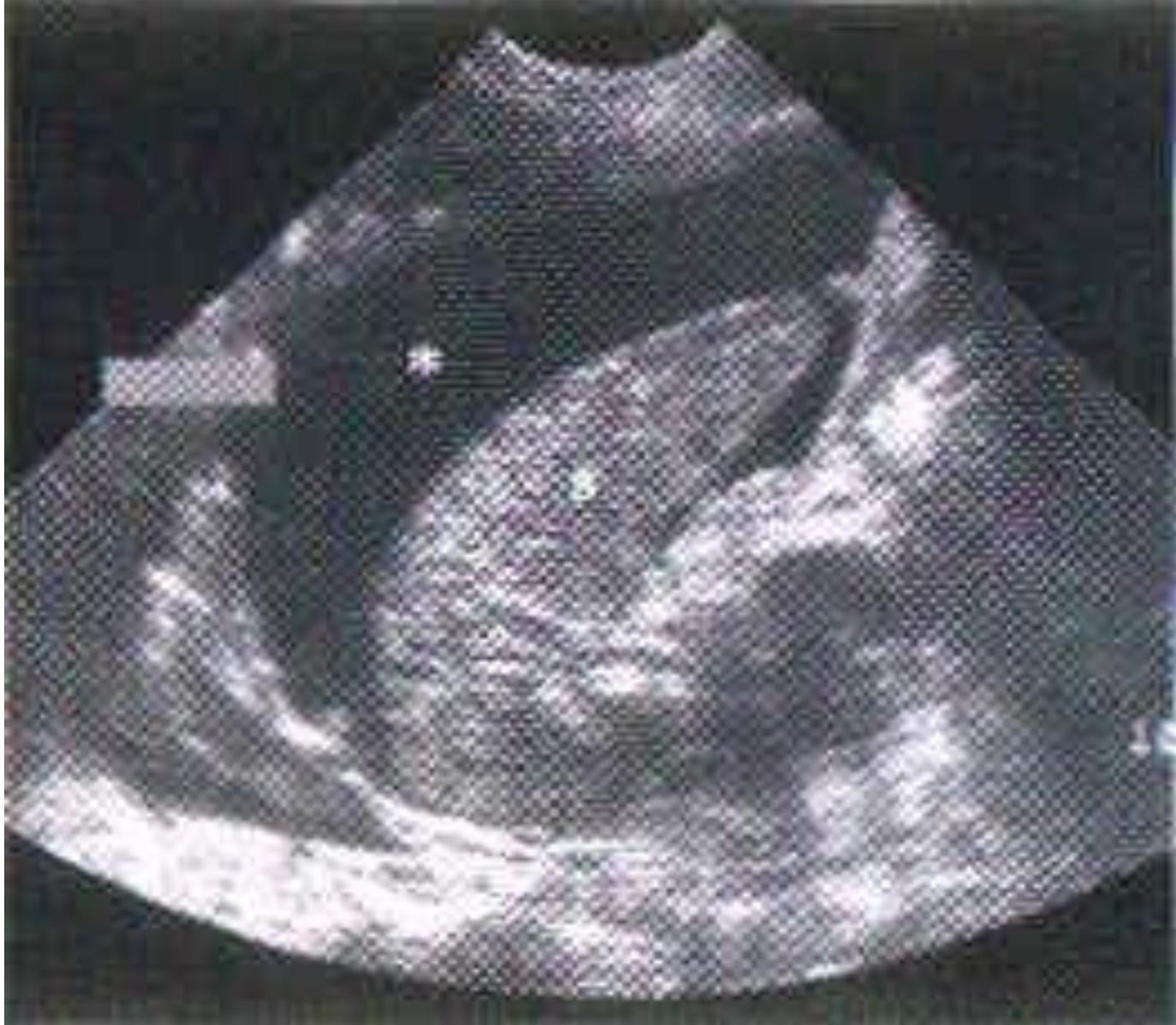

# DOUGLAS POUCH

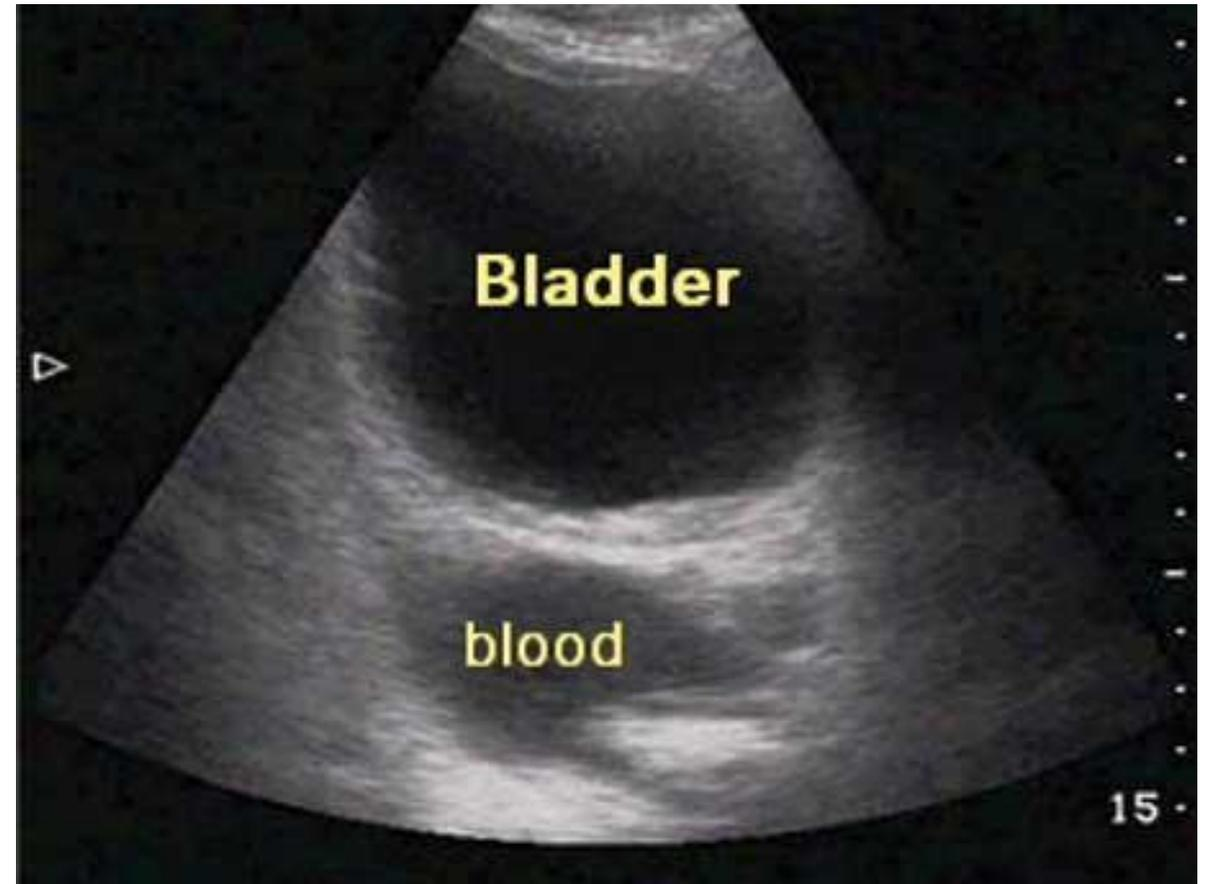

### Seashore sign

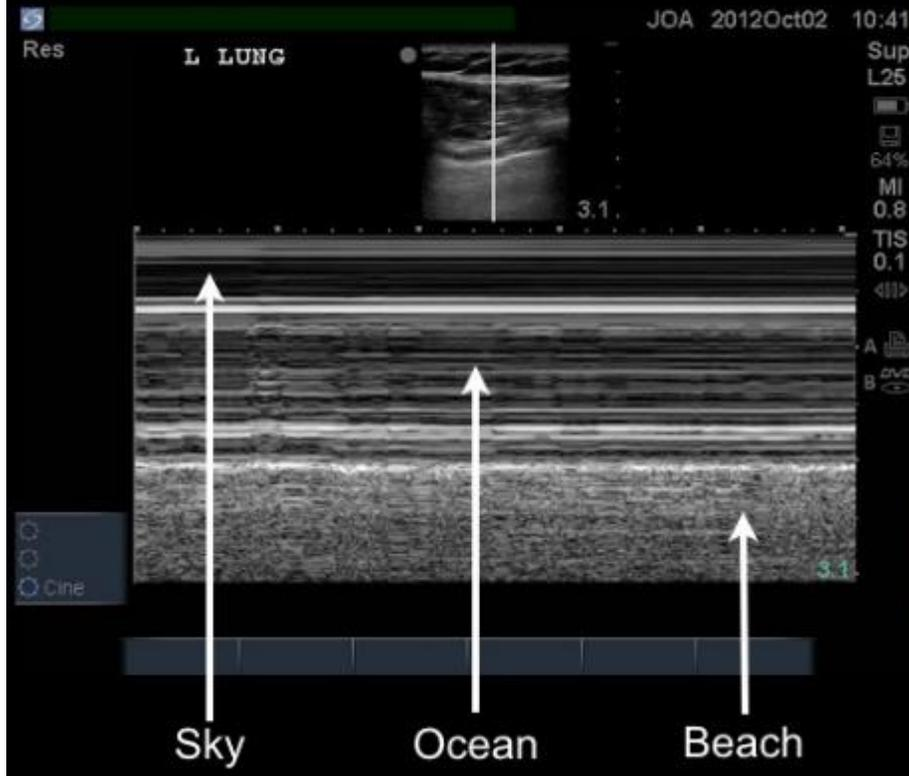

### "Barcode" or "stratosphere" sign

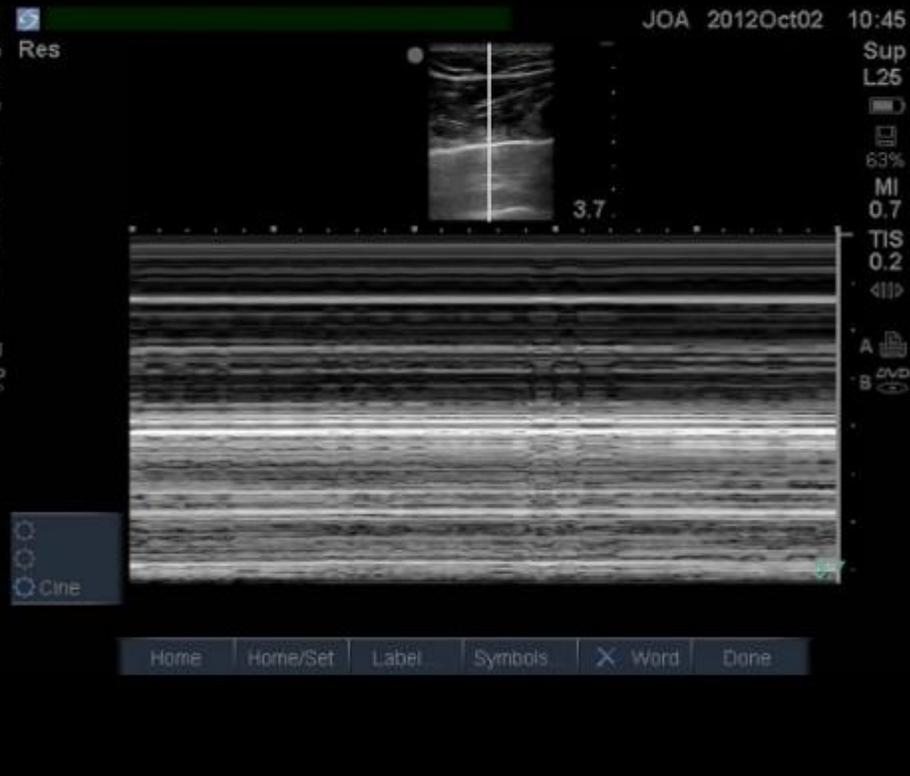

# INDICATIONS FOR EMERGENT LAPARATOMY

- Hypotension / “shock”
- Penetrating peritoneal / retroperitoneal injury
- Positive DPL
- Unstable
- Fast abdominal distention





# INDICATIONS FOR URGENT LAPARATOMY

- GSW
- Evisceration
- Penetrating FB
- Signs of peritoneal irritation
- GI/GU bleeding



# INDICATIONS FOR LAPARATOMY

- Due to secondary survey
  - X-rays
    - Free air, intraperitoneal or retroperitoneal
    - SBO
    - signs of diaphragmatic rupture
  - Elevated amylase
  - CT
  - Extravasation of contrast from GI/GU study
  - Angiography with intra-abdominal vascular injury



# NON-SURGICAL ABDOMINAL TRAUMA

- Some of the liver or splenic lacerations
  - Stable BP
  - <50 y/o
  - Monitoring setting
  - Available blood transfusion
  - Serial exams and CBC's



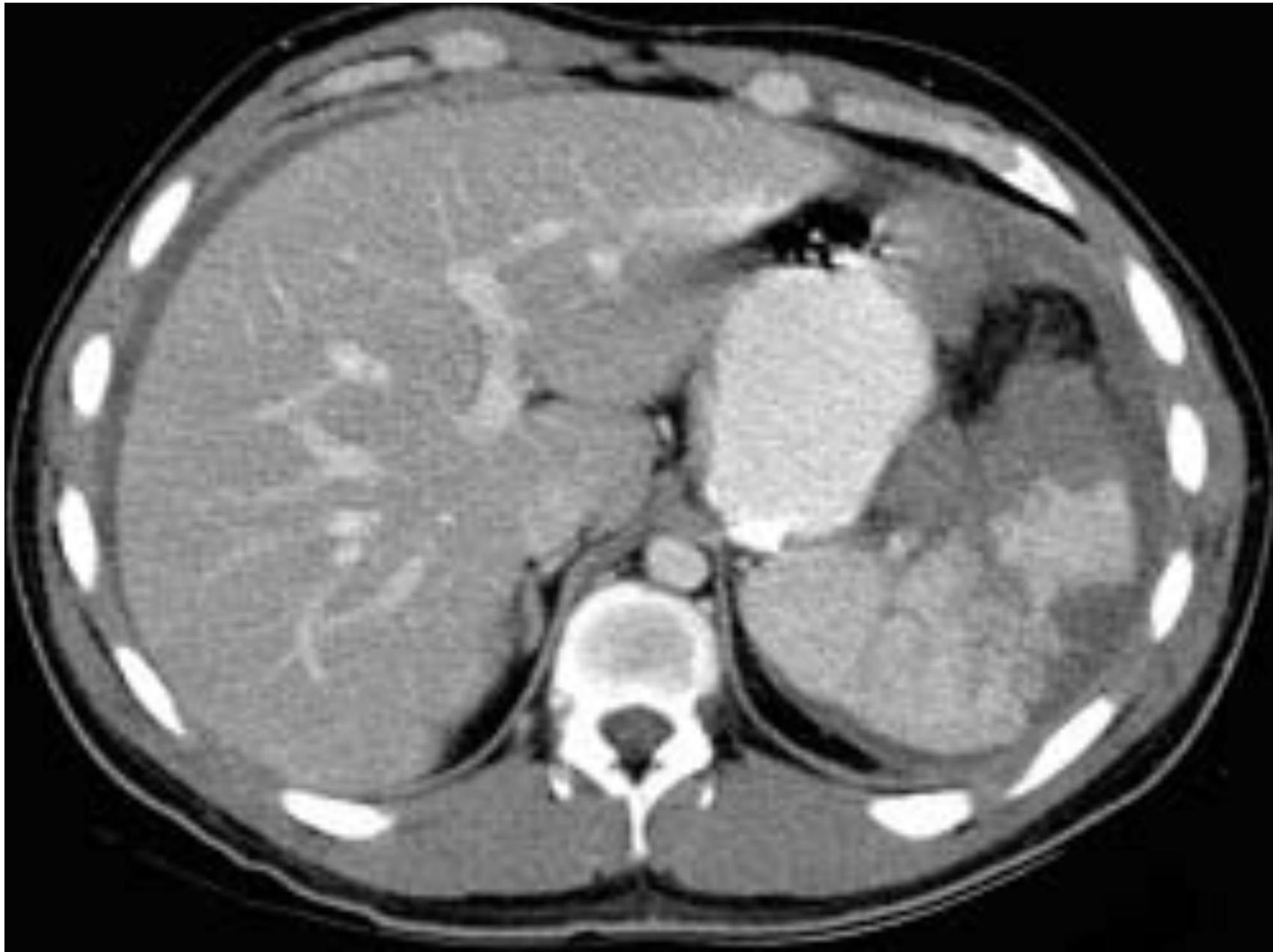

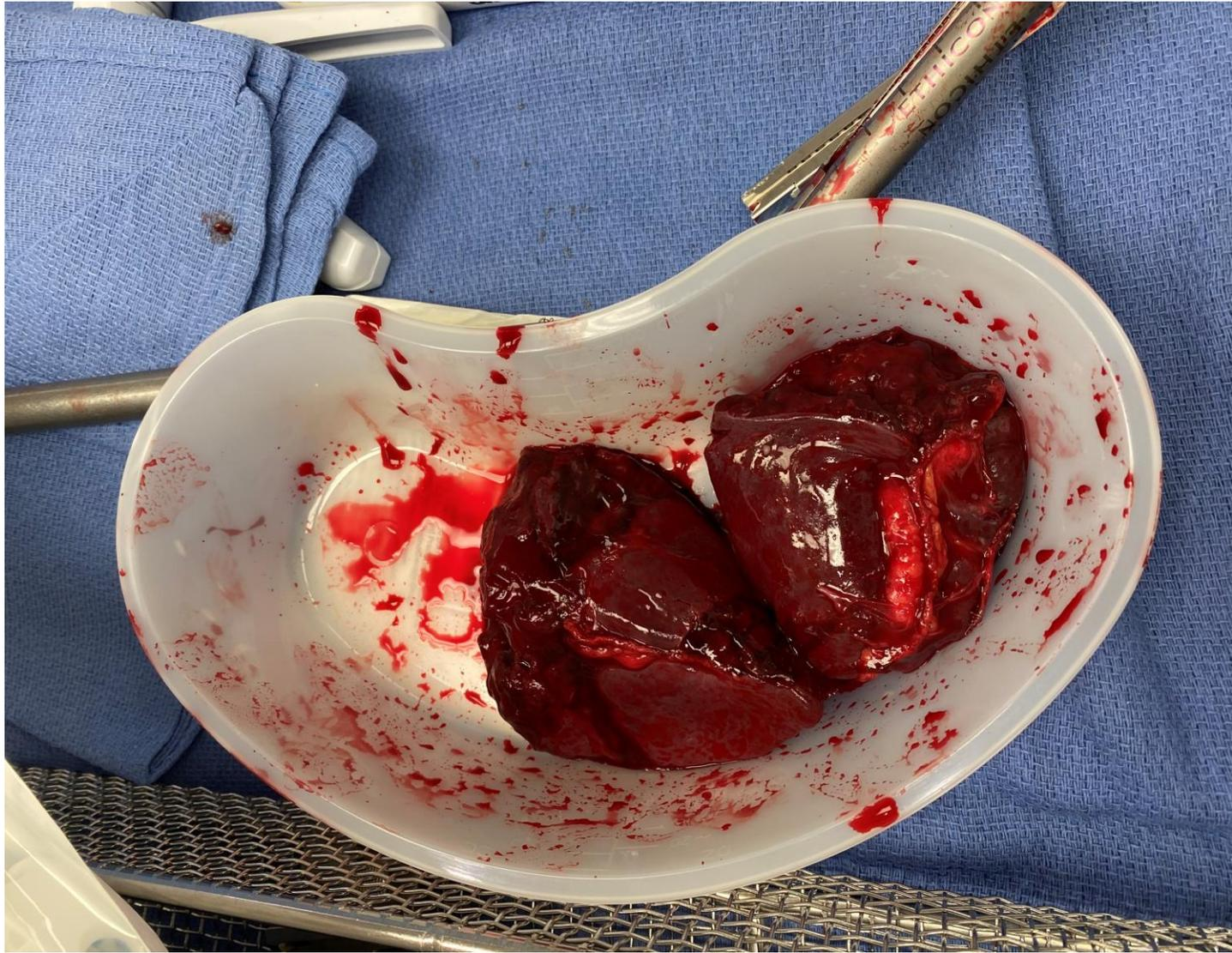

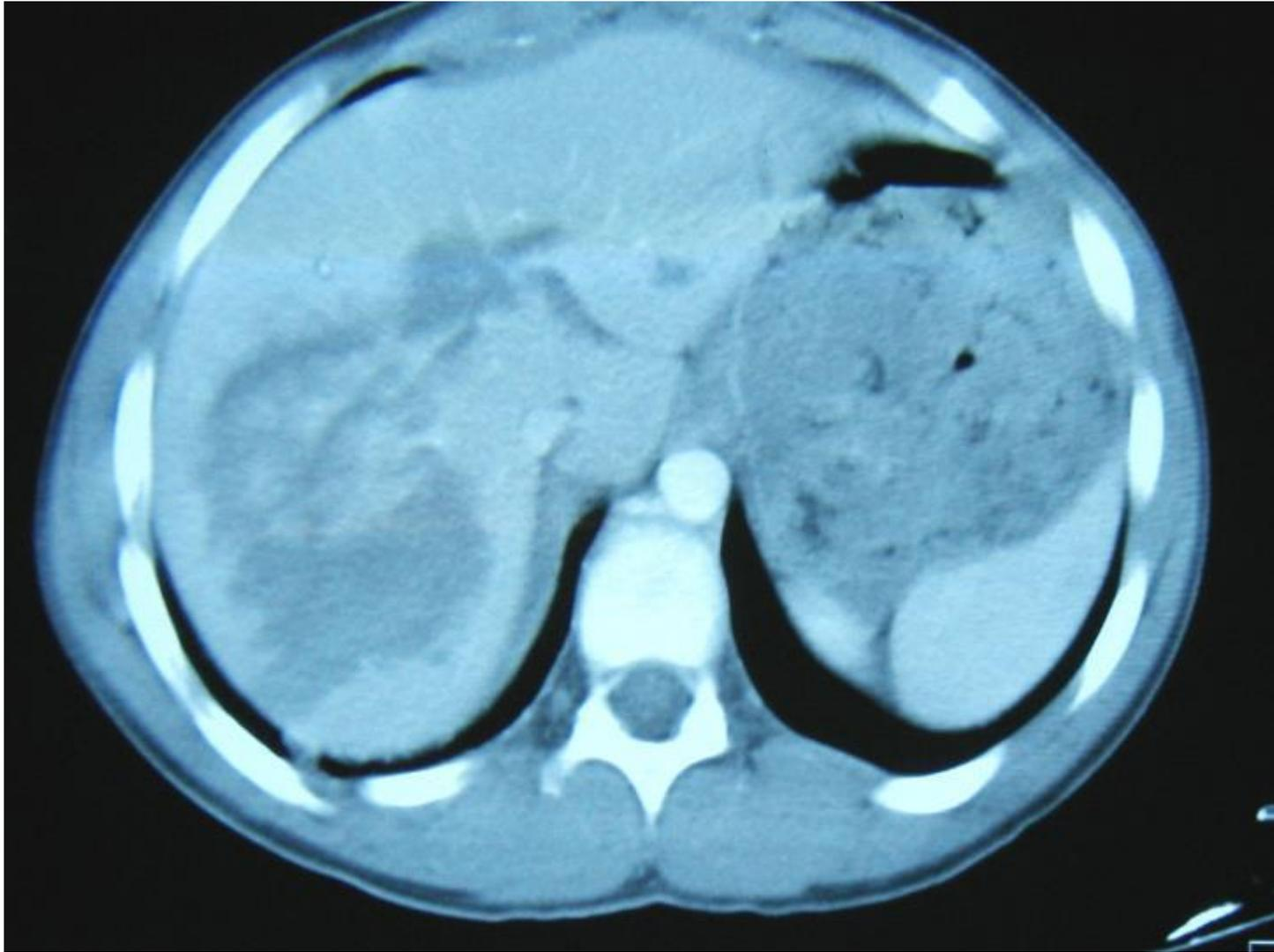

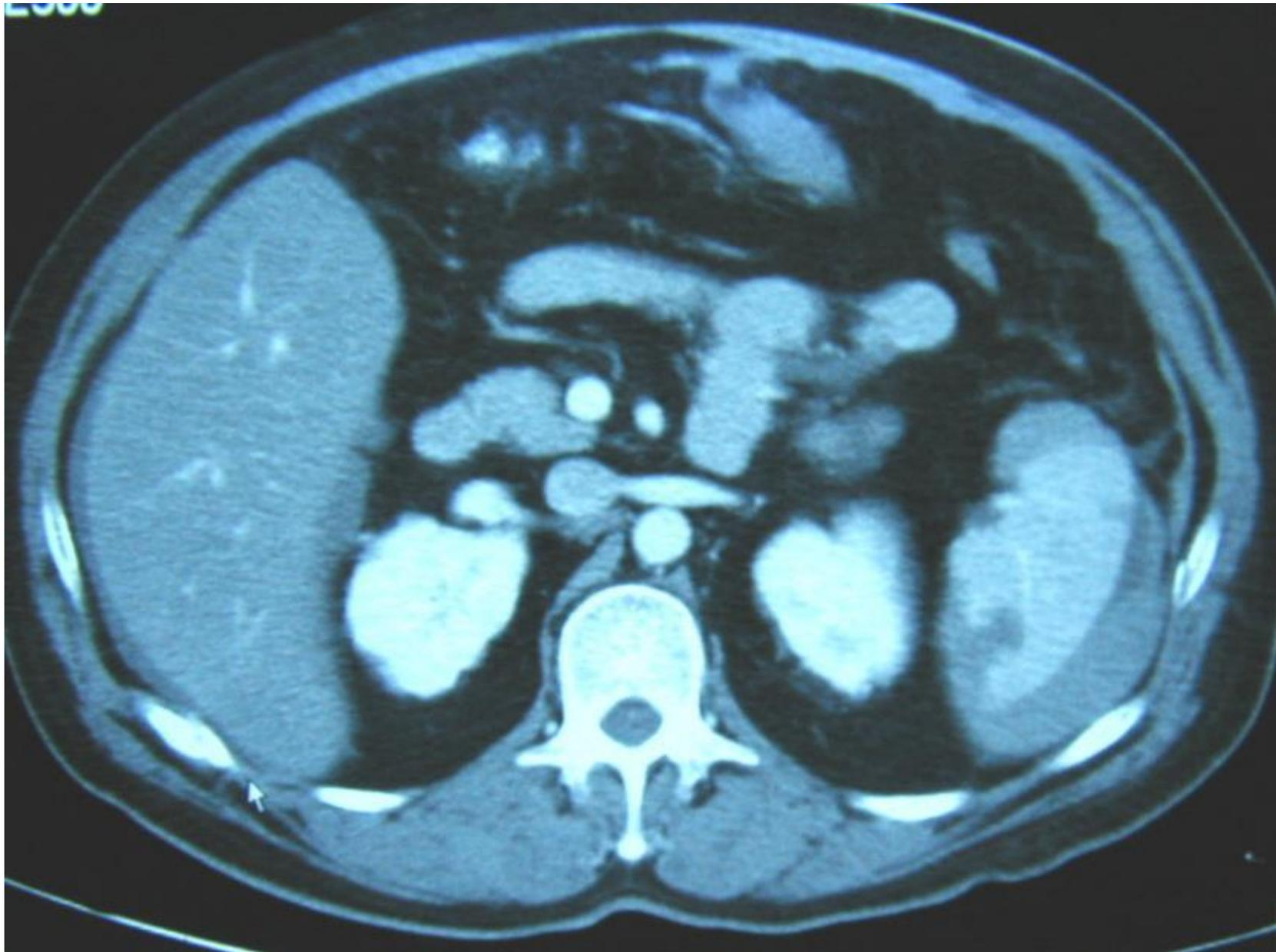

# BOWEL TRAUMA

- Handlebar injury → duodenum
- Seatbelt injury → small bowel

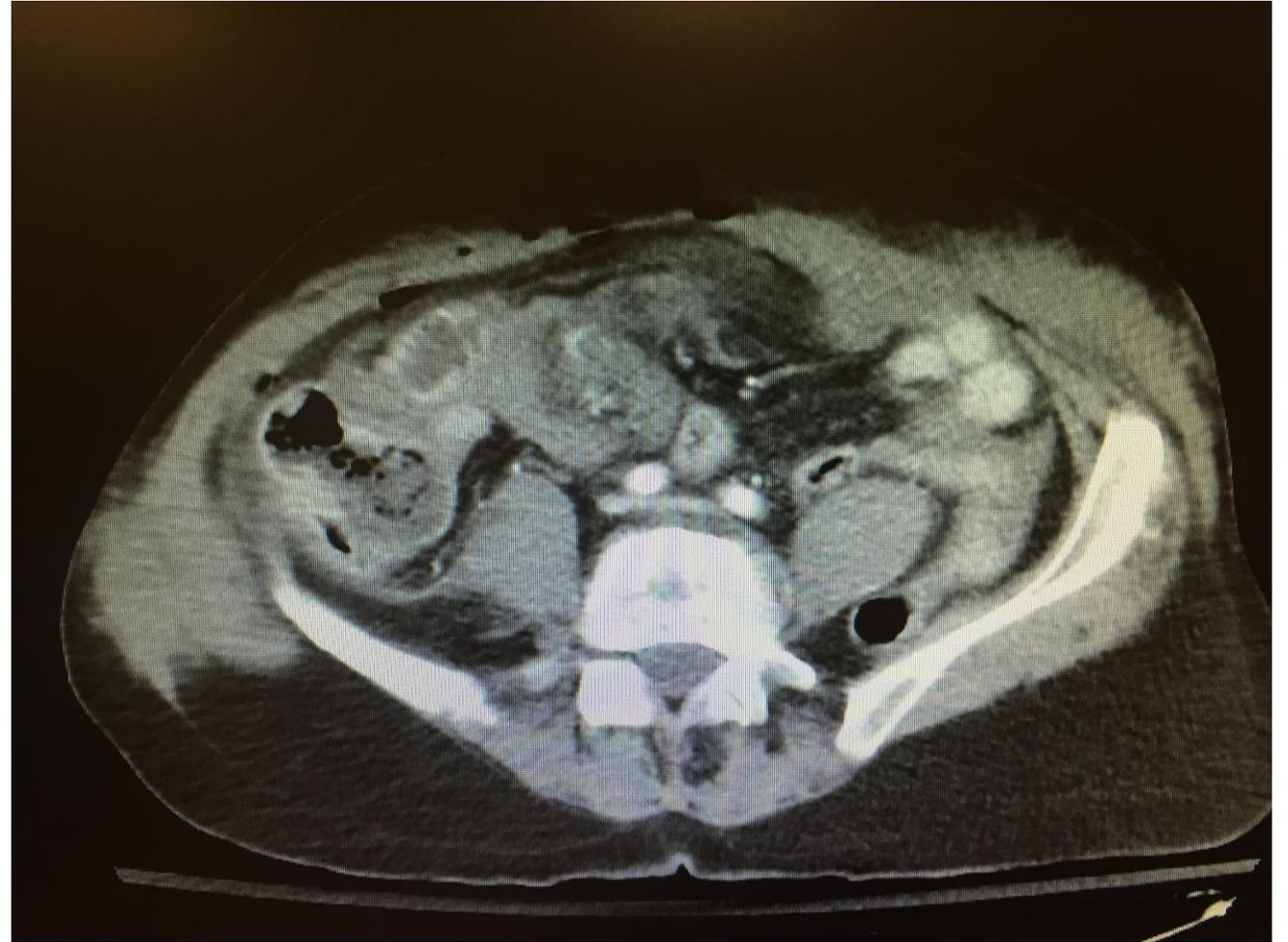



# FINAL CONSIDERATIONS

- Antibiotics
  - Penetrating injury
  - Suspected viscous injury
  - Emergent surgery
- Td
- Analgesia



# PELVIC TRAUMA

- Falls, MVA, blunt trauma
- Mortality of 6-19%
- If hypotension, mortality increased to 40-50%
- 60% due to MVA
- 30% due to falls
- 65% of the death due to hemorrhage



# POSSIBLE ASSOCIATED INJURIES

- Massive hemorrhage
- Boney destruction
- Vascular injuries
- Urologic injuries
- Neurologic injuries
- GI or vaginal perforation



# X-RAYS

- Single AP view shows most fractures
- Inlet view may show inward ring disruption
- Outlet view for disruptions from vertical shearing
- Oblique view for sacral fx or sacroiliac separation
- CT is best for significant ring fx



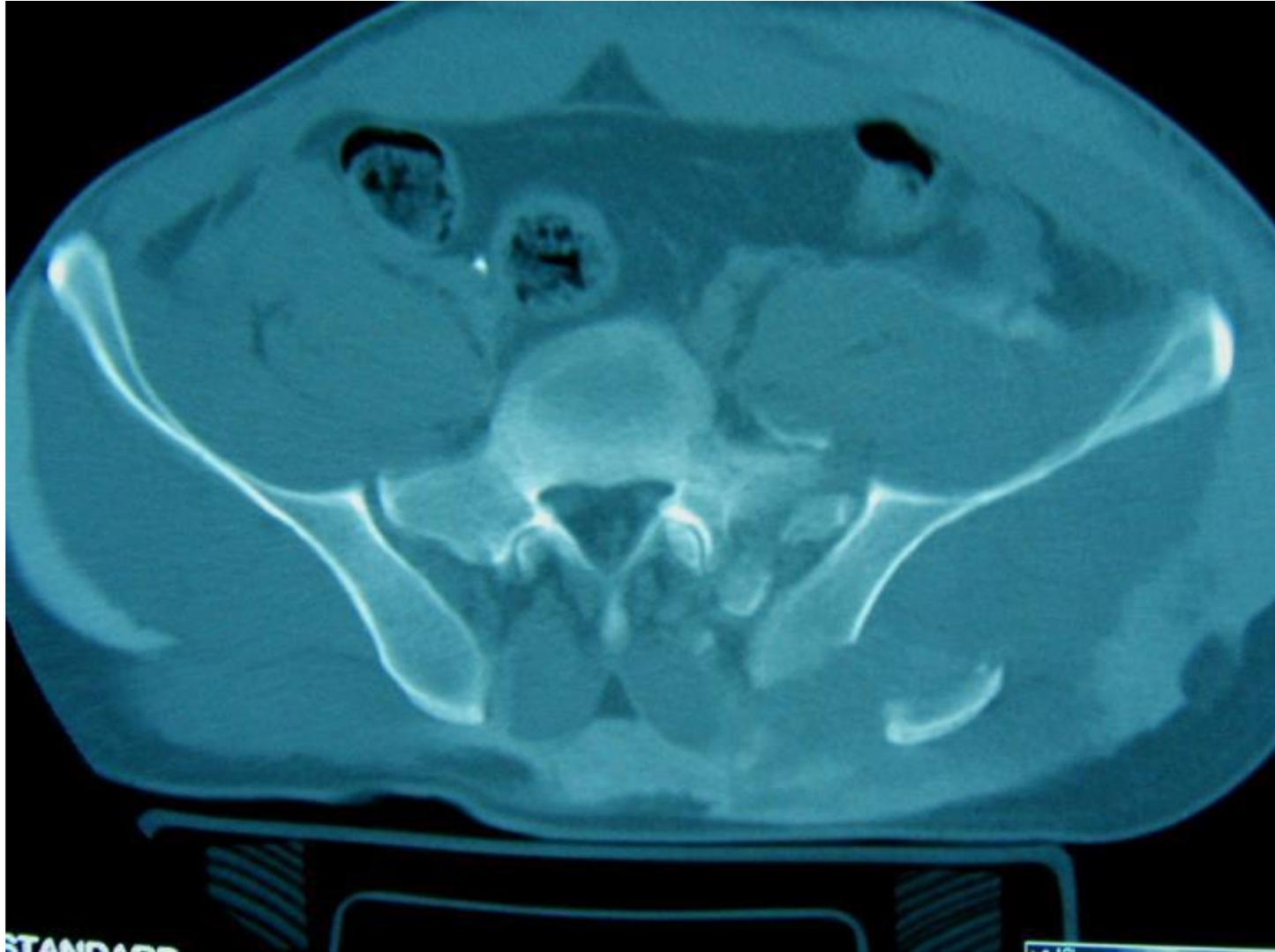

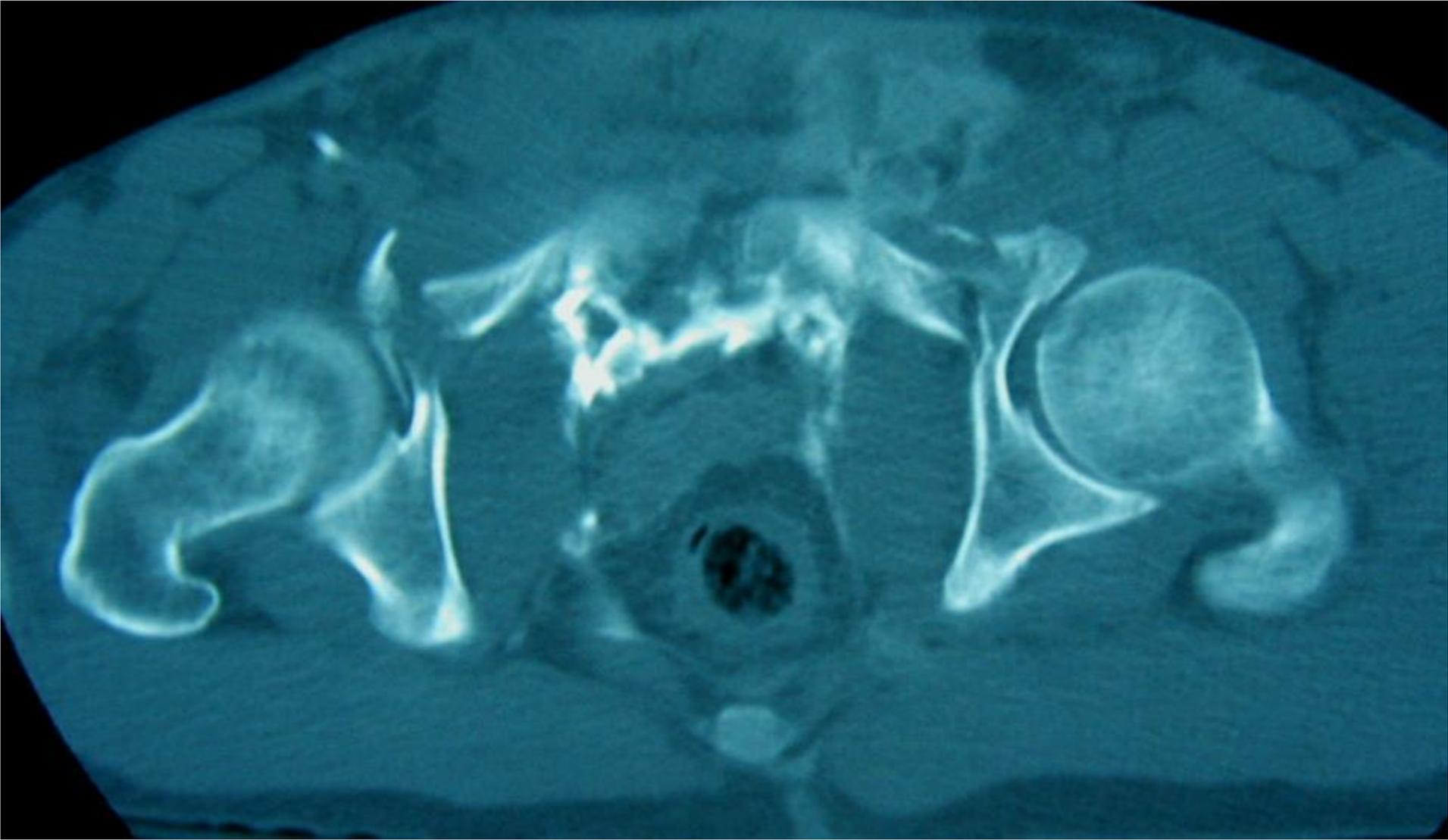

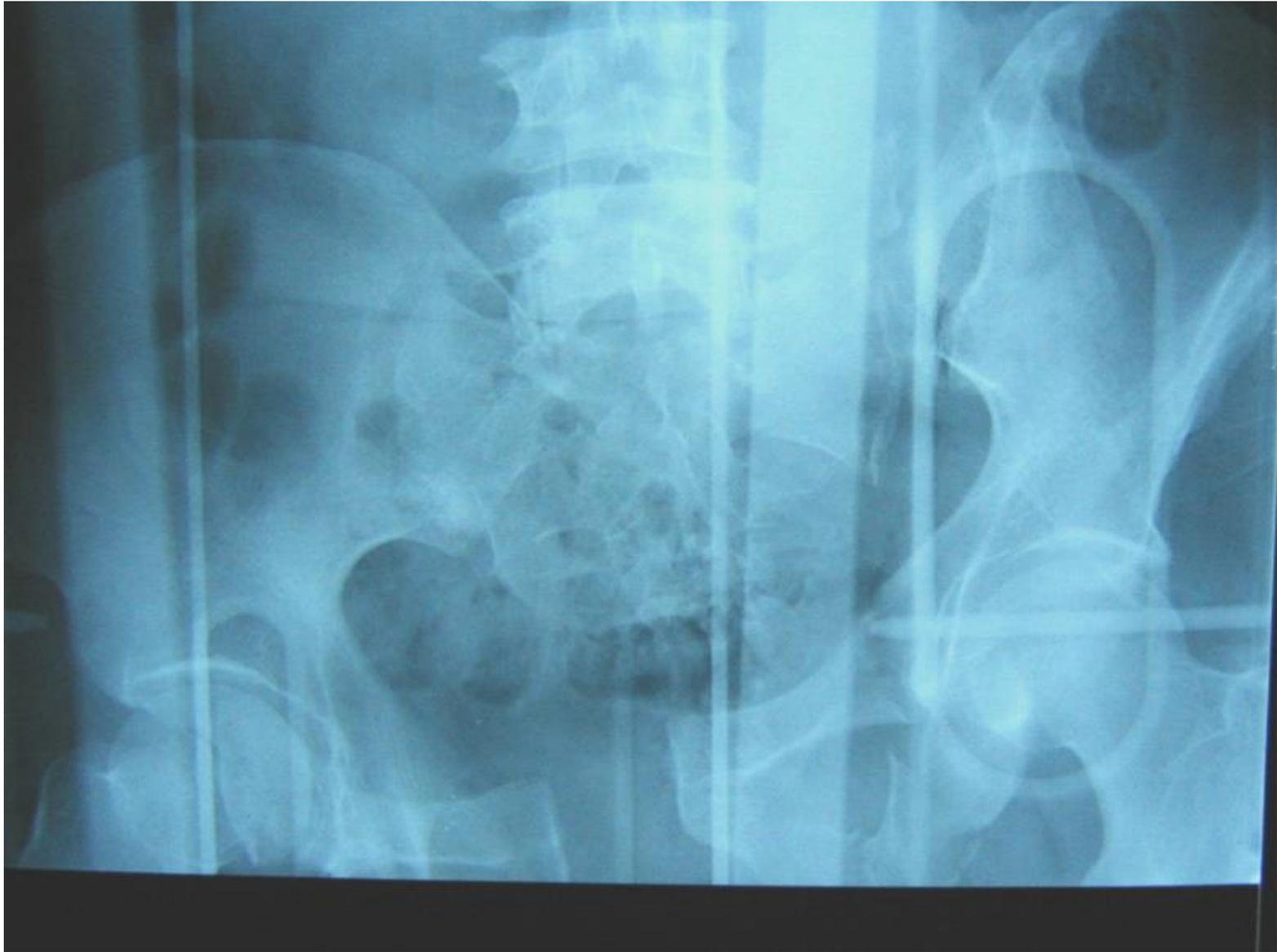

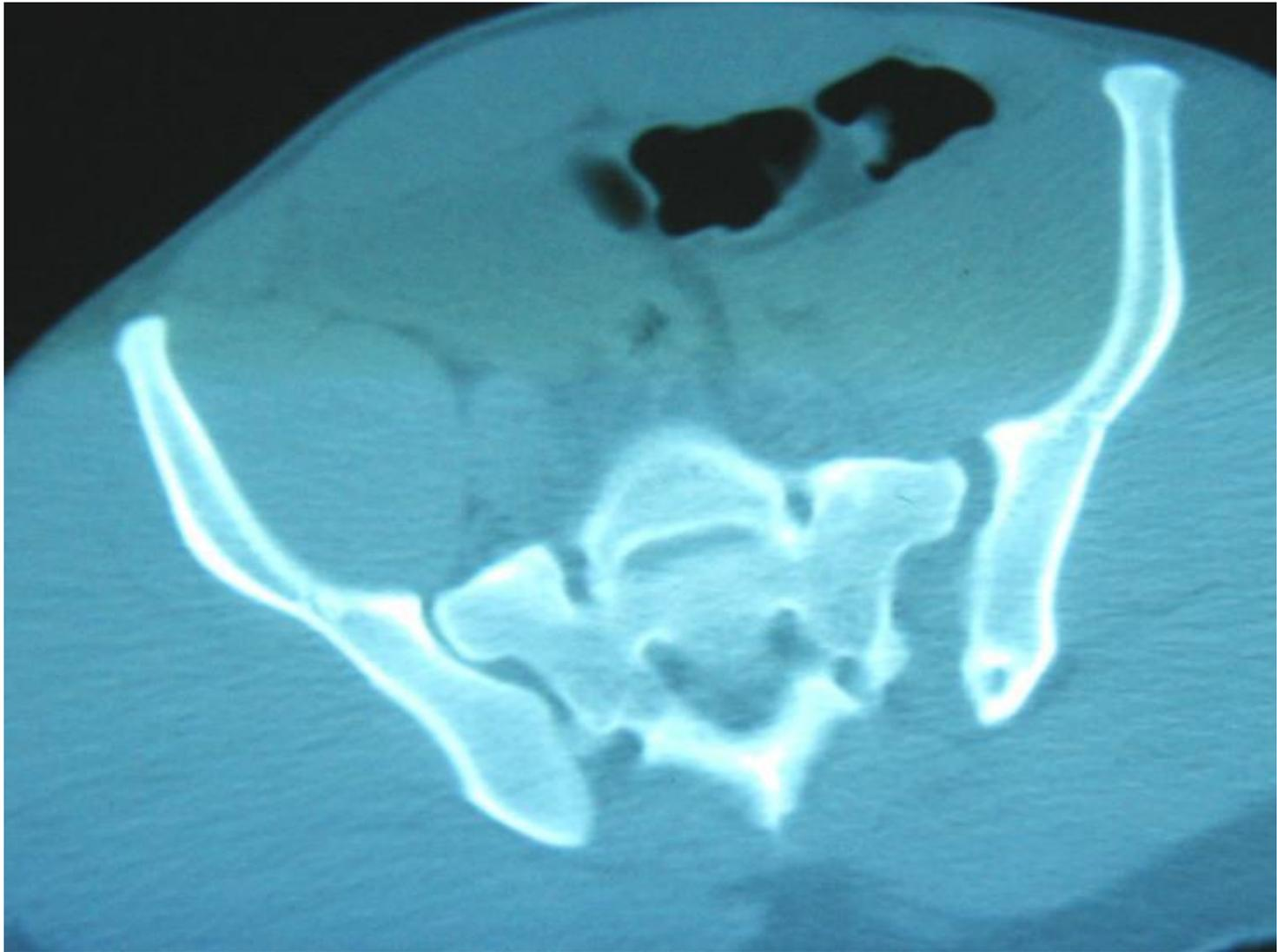



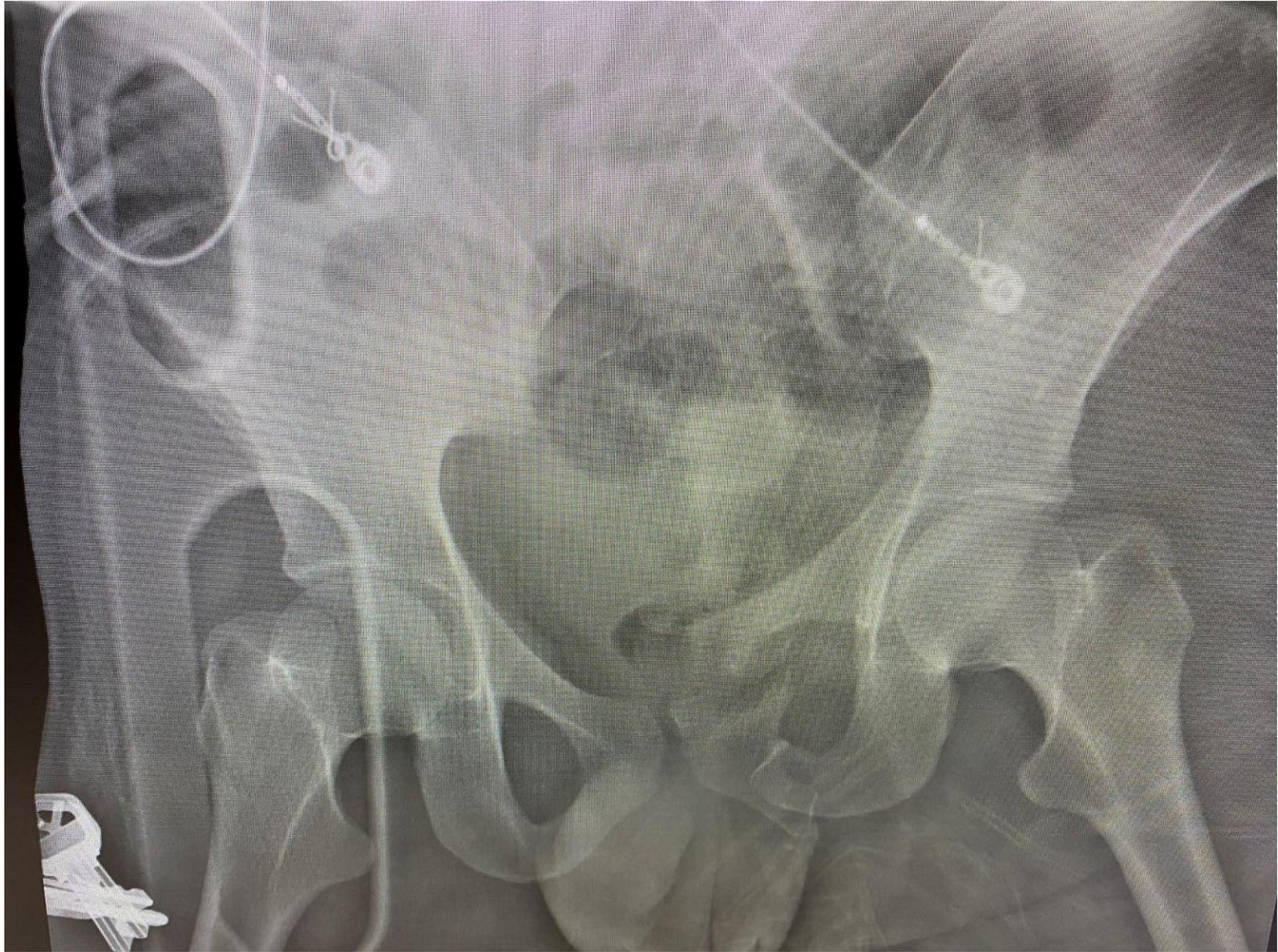

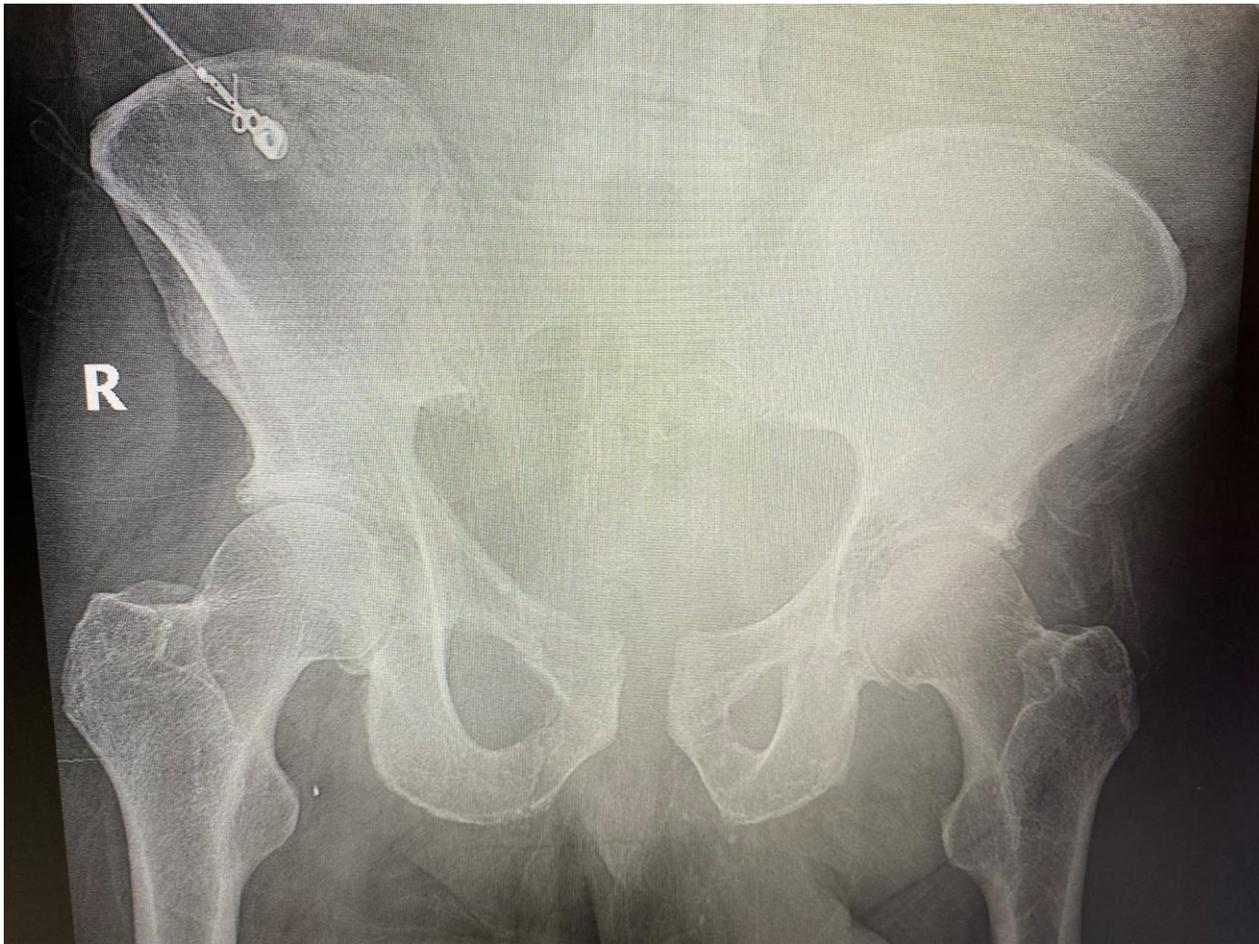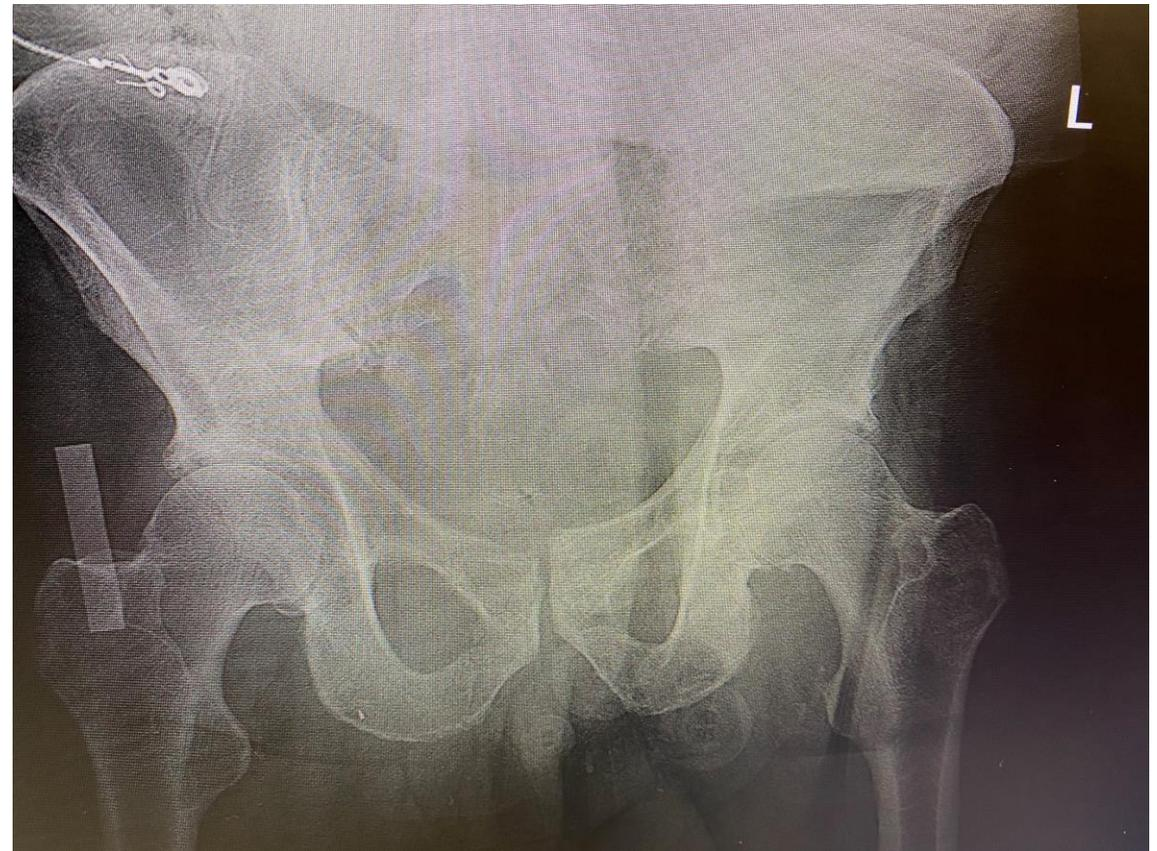

# MASSIVE HEMORRHAGE

- Major cause of mortality are pelvic Fx (60-80%)
- 50-60% of the death from pelvic fractures occurred in the first 9 hours
- Bleeding depends of the type of fracture (major posterior Fx)
- Retro peritoneum can hold large amount of blood in an open Fx
- Immediate surgery if there is a vascular lesion after angiography



# ANGIOGRAPHY

- Persistent hypovolemia not due to intra-abdominal bleeding
- Posterior pelvic fractures
- Permit embolization of bleeding vessels



# GENITOURINARY TRAUMA

- External genitalia to kidneys
- Hematuria is not indicative of location or severity of injury



# **SIGNS AND SYMPTOMS OF GU TRAUMA**

- Hematuria
- Decreased urination
- Abdominal mass
- Appropriate mechanism of injury
- Associated injuries



# PHYSICAL EXAM

- Inspect perineum
- Rectal, meatus, vaginal exam
- Flank/back ecchymosis & tenderness
- Evidence pelvic fracture



# SEQUENCE FOR EVALUATION

- PE
- Decide if Foley catheter should be inserted
  - If none, insert
  - If there is, do retrograde ureterogram
- Consider if cystogram is needed, IVP or CT
- Consider if suprapubic catheter is needed





# CONTRAINDICATIONS FOR FOLEY

- Blood at meatus
- Boggy or high riding prostate
- Perineal ecchymosis
- Pelvic fracture



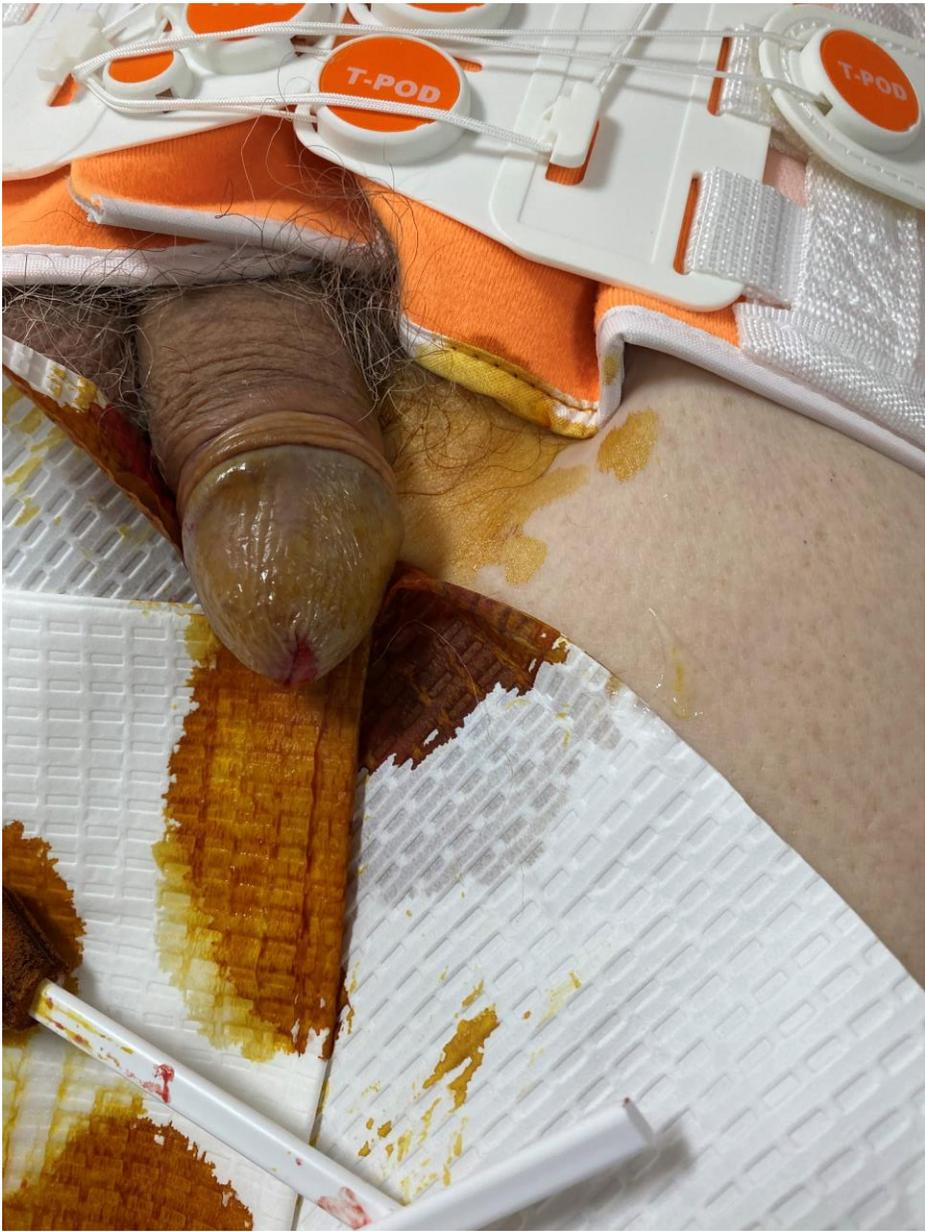

# INDICATIONS FOR CT

- Low velocity penetrating injury
- Blunt injury with flank tenderness / mass / ecchymosis
- Micro hematuria in children
- Resolved hypotension + micro - hematuria
- Gross hematuria with negative urethrogram and cystogram in adults



# IVP VS. CT

- CT is more precise for kidney trauma, but less precise for ureter trauma
- CT with sagittal reconstruction you will be able to see ureters



# PERINEAL HEMATOMA

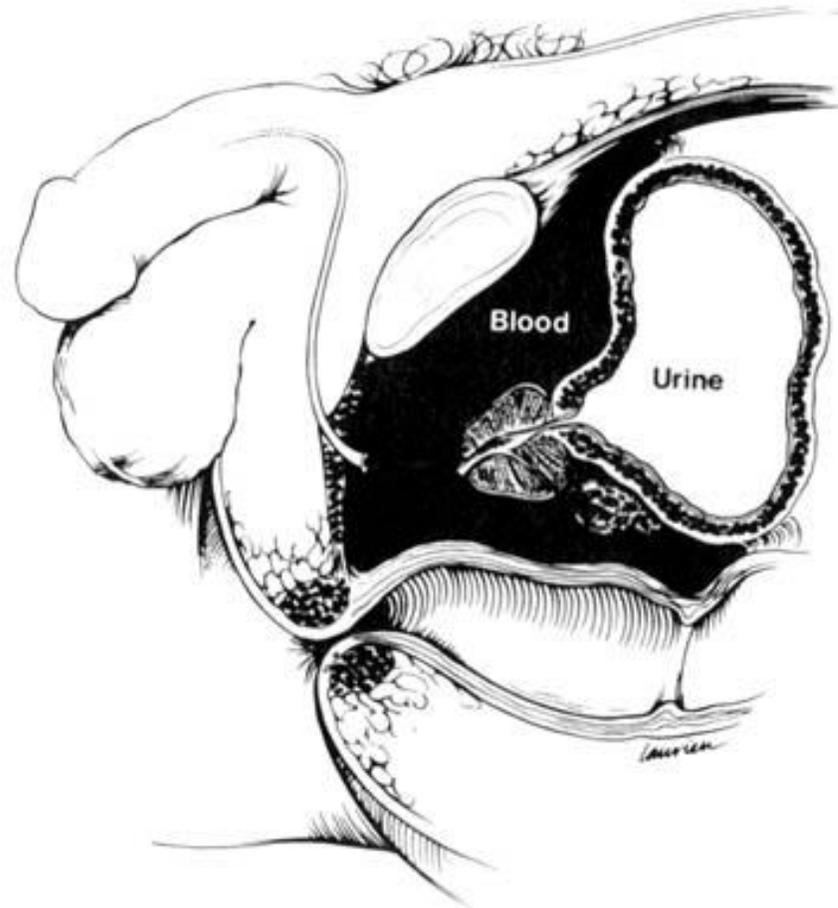

# SCROTUM TRAUMA

- Look for torsion
- Order testicular sonogram
- Use antibiotics if penetrating



# SCROTAL HEMATOMA

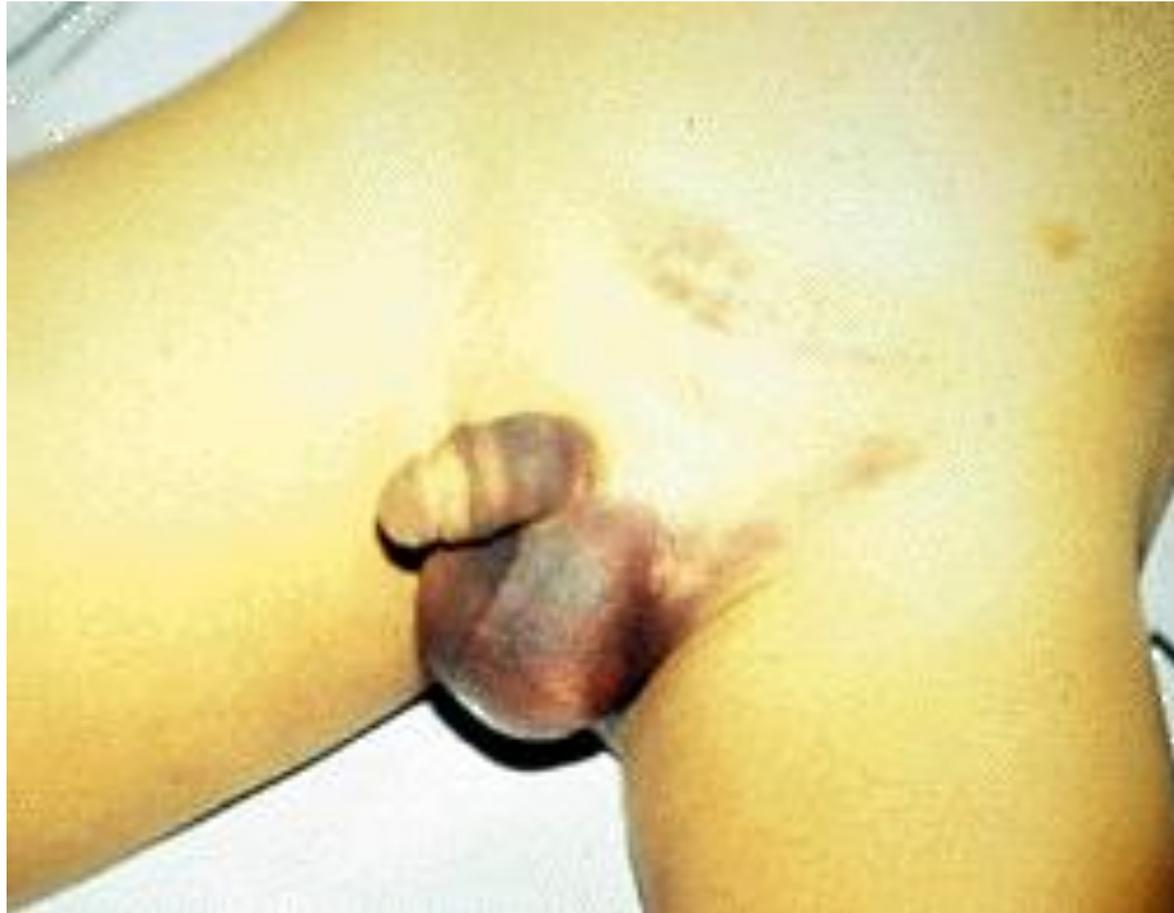

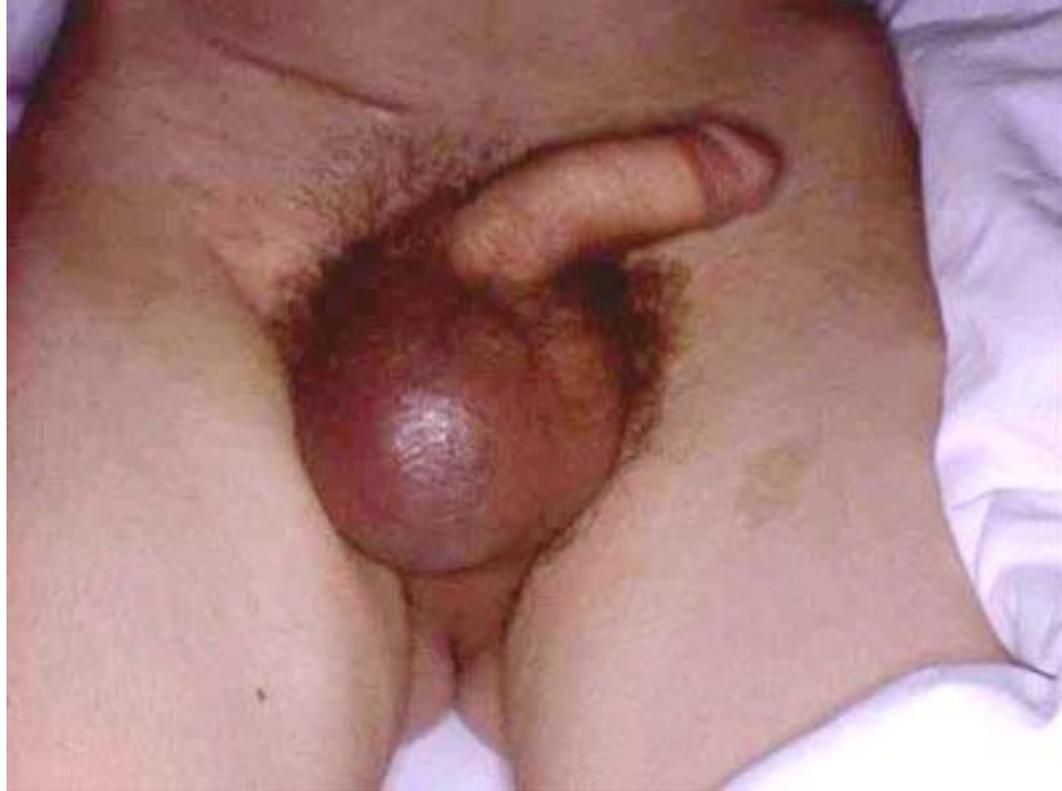



# SCROTAL HEMATOMA

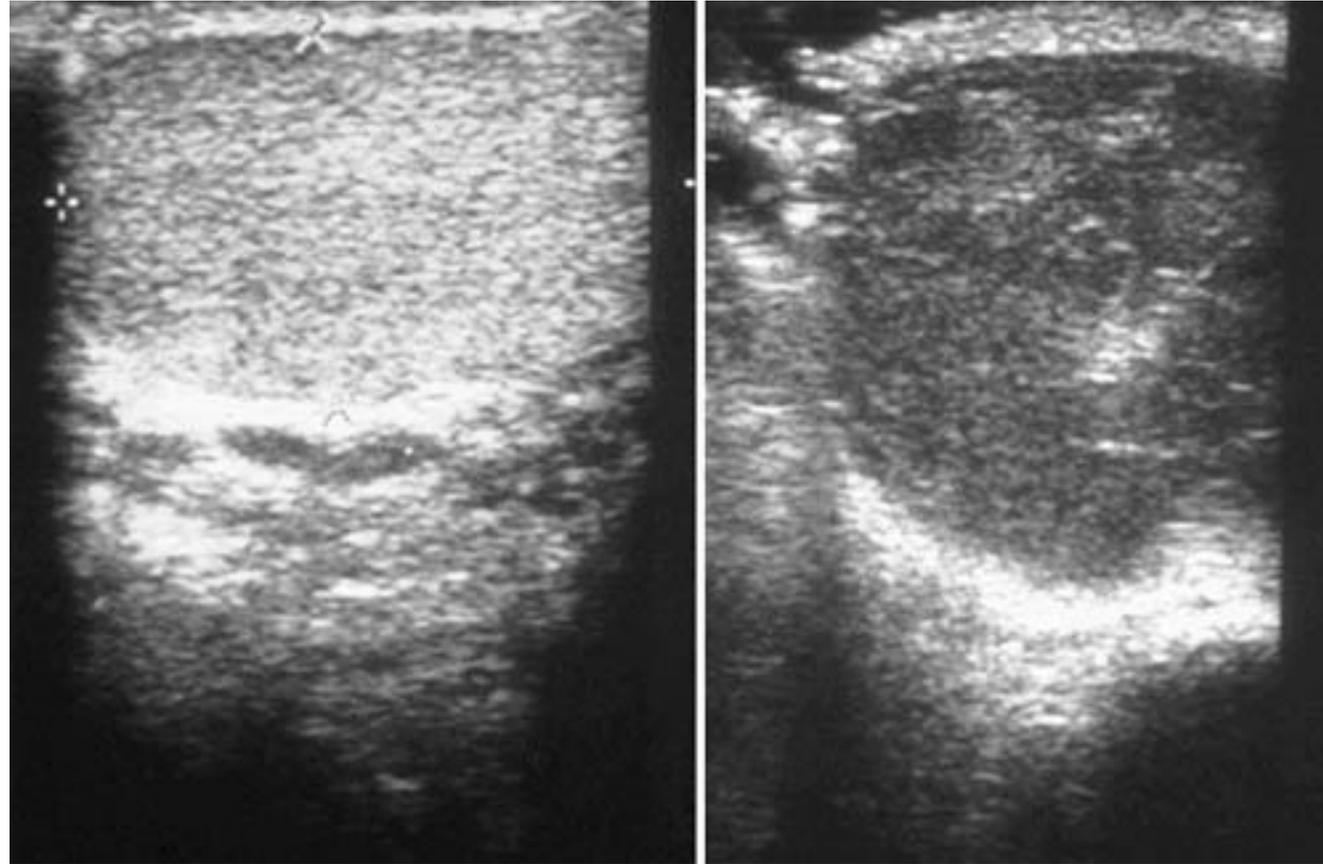

# SCROTAL FRACTURE

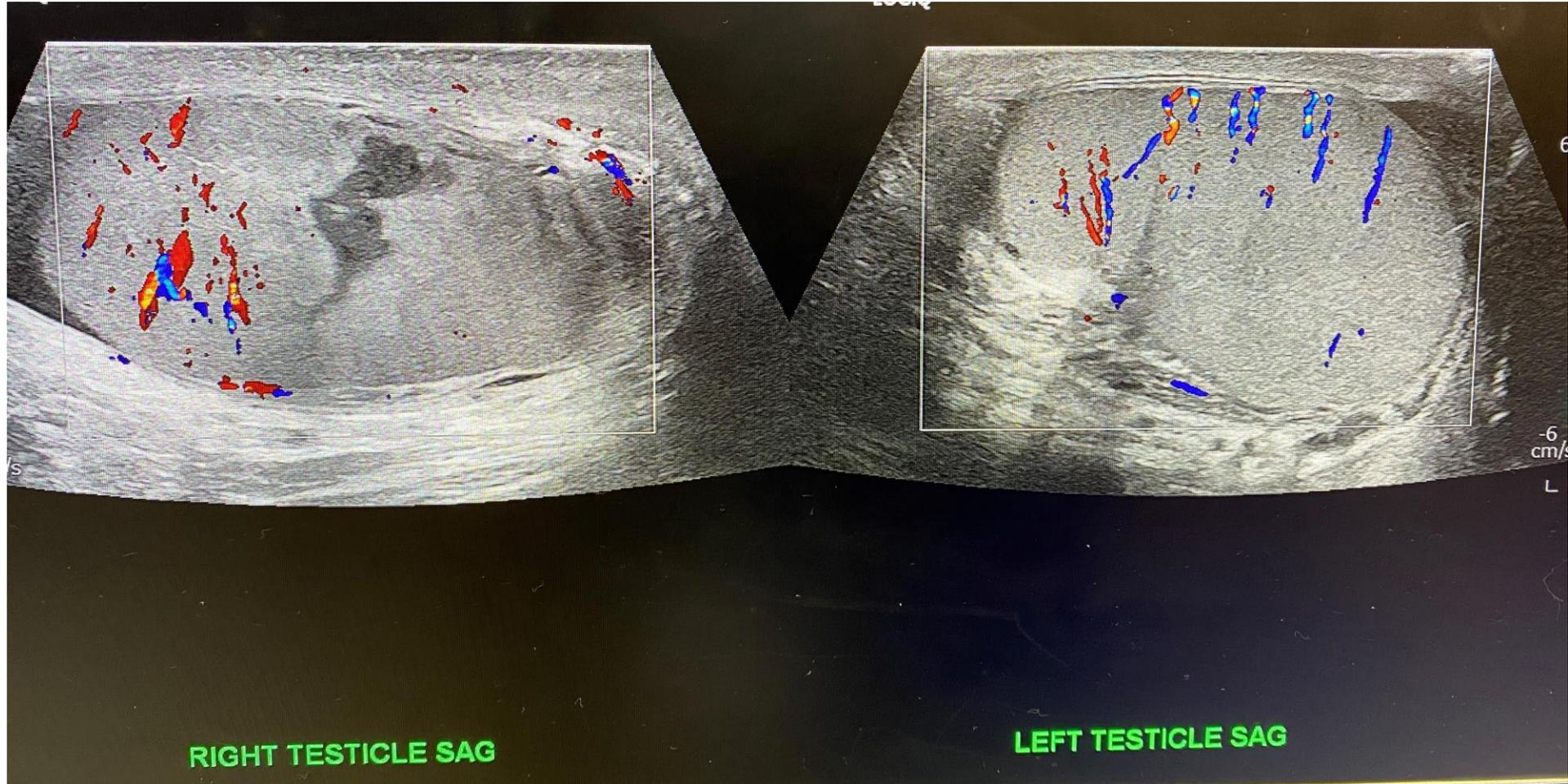

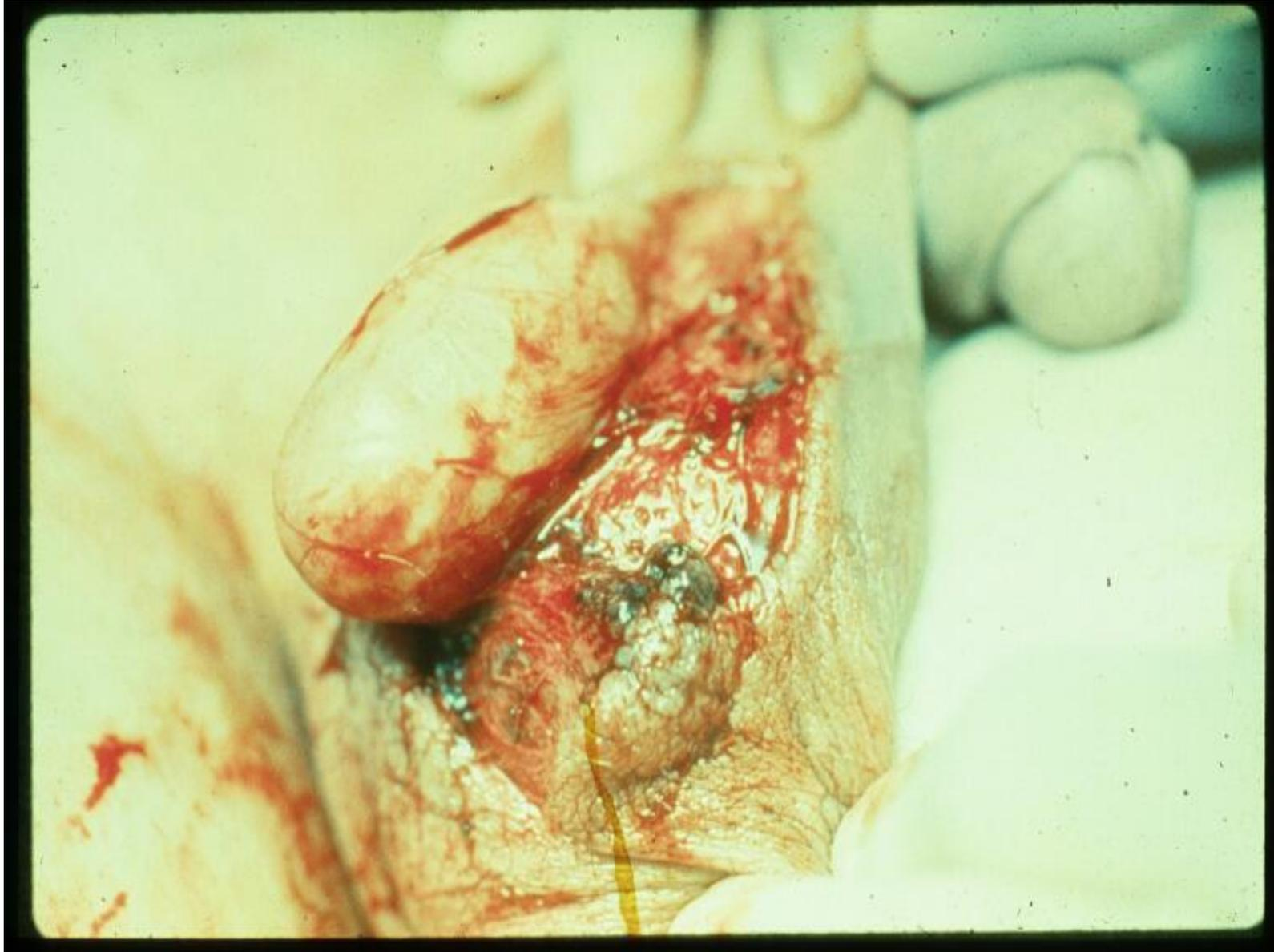

# PENIS TRAUMA

- Retrograde urethrogram
- Surgical repair of rupture or laceration of corpus cavernosum
- Contusions treated conservatively—may need Foley catheter
- Analgesia
- Antibiotics



# PENILE FRACTURE

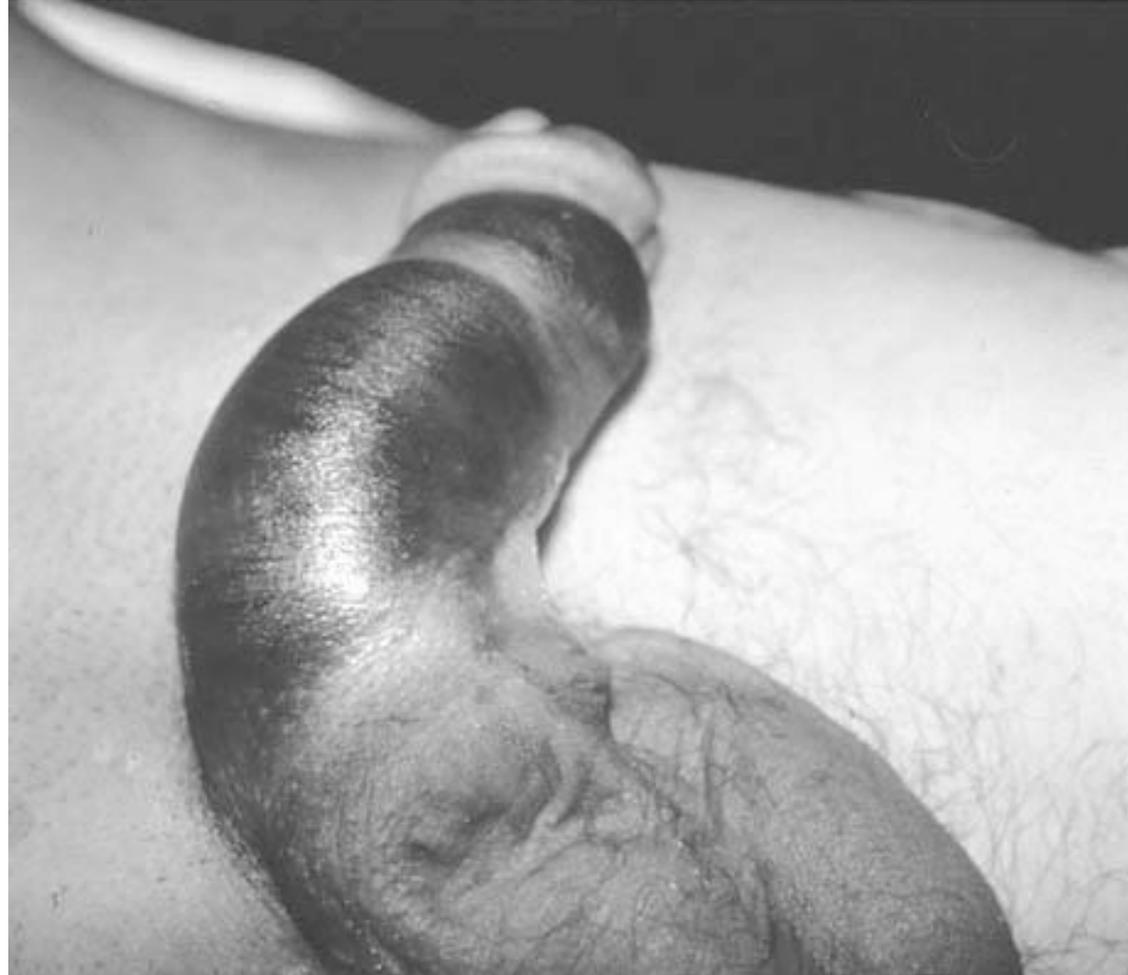

# PENILE STRANGULATION

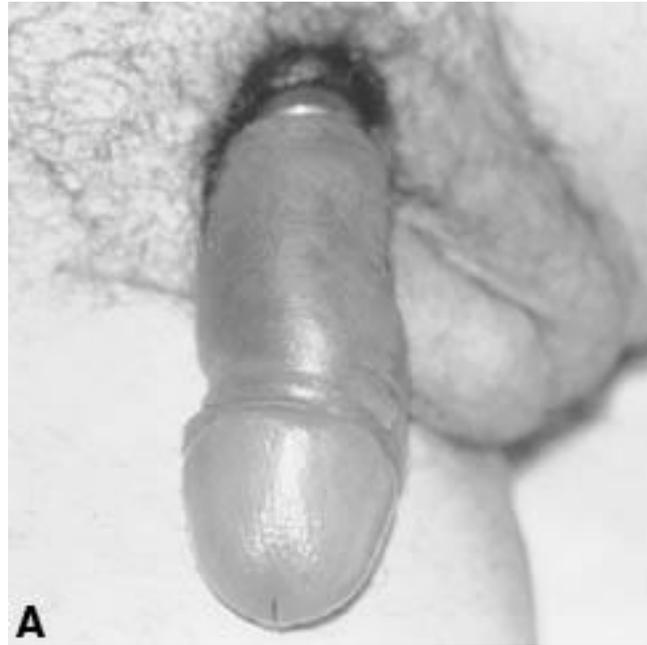

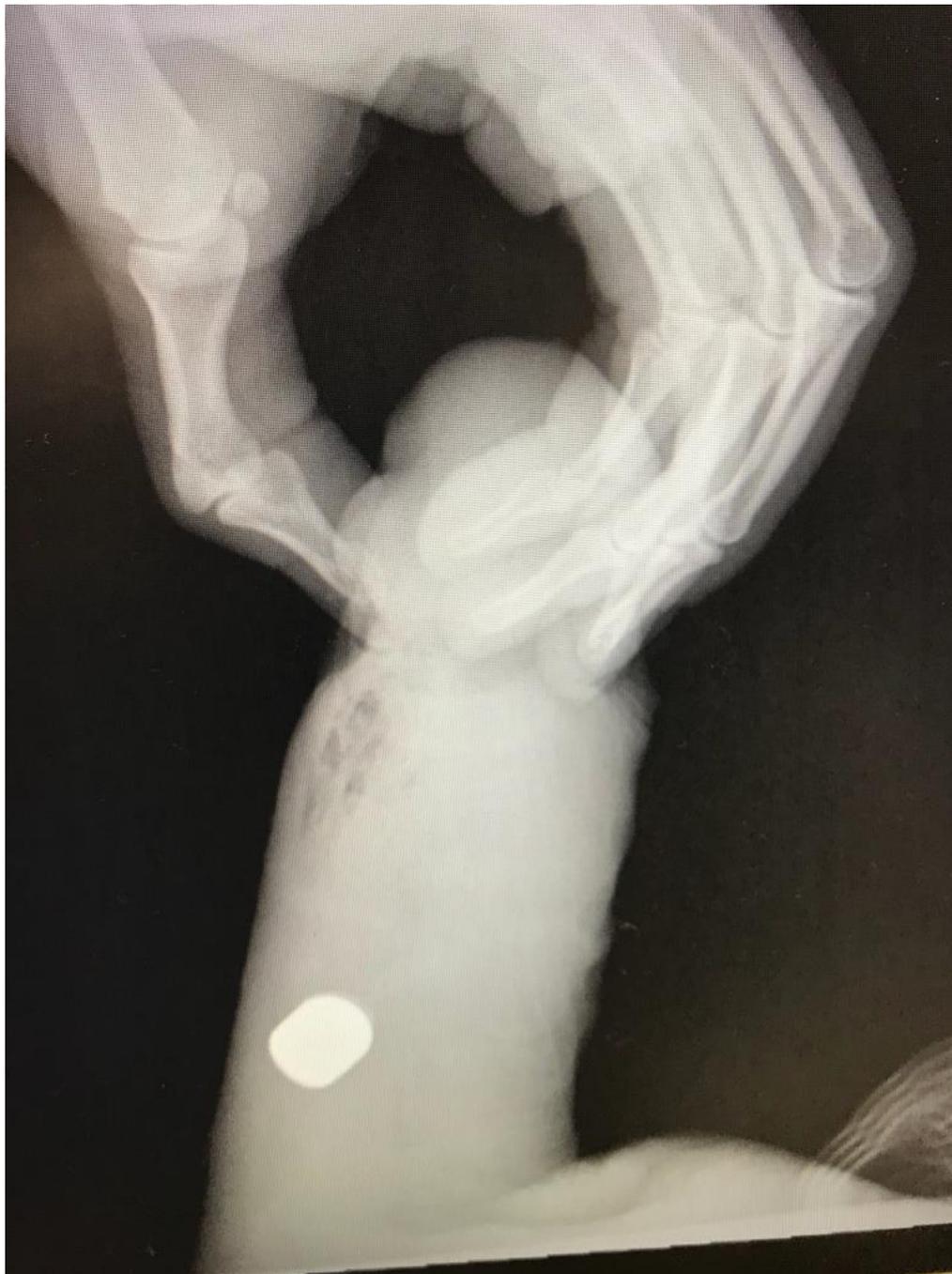

# VAGINAL TRAUMA

- Superficial lacerations may not need repair
- Use absorbable sutures
- Antibiotics?





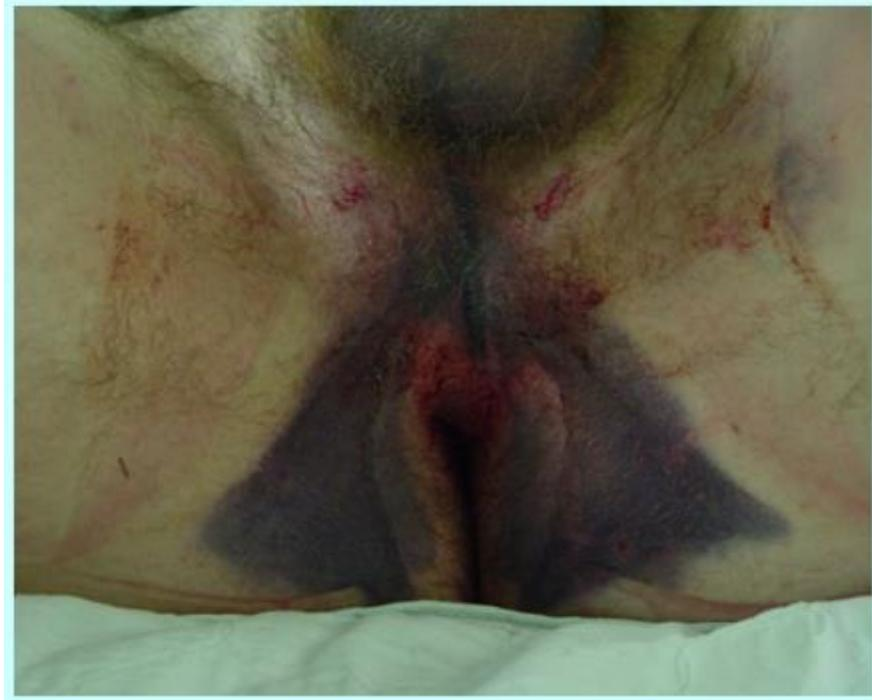

# URETHRAL TRAUMA

- Diagnosis by urethrogram
- If posterior to the urogenital diaphragm
  - Use suprapubic catheter
- If anterior to the urogenital diaphragm
  - Partial, use urinary catheter
  - Complete, use surgery or stent



# BLADDER TRAUMA

- 2 types
  - Extra peritoneal rupture
    - If small, it will heal with catheter
    - Sometimes, may need suprapubic catheter and antibiotics
  - Intraperitoneal rupture
    - Surgery and suprapubic catheter



# EXTRAVASATION

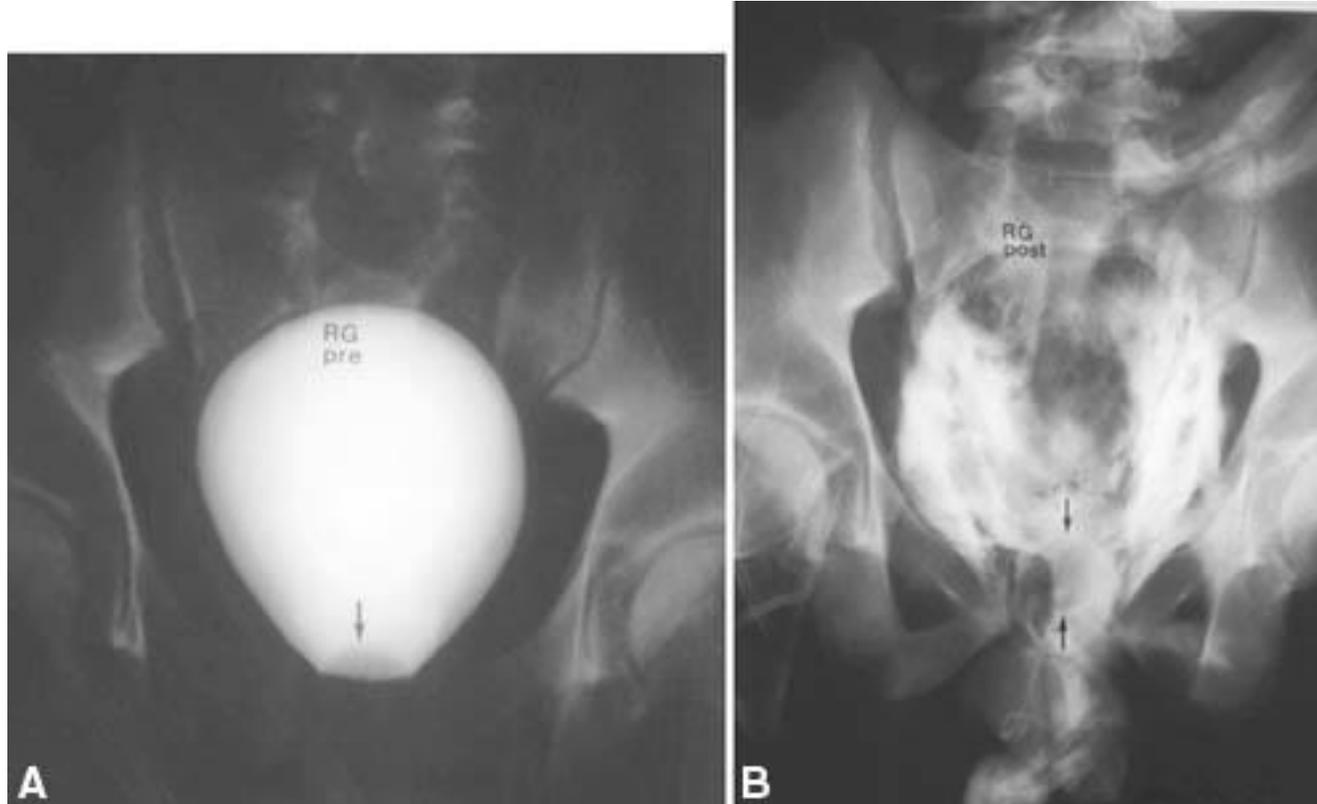

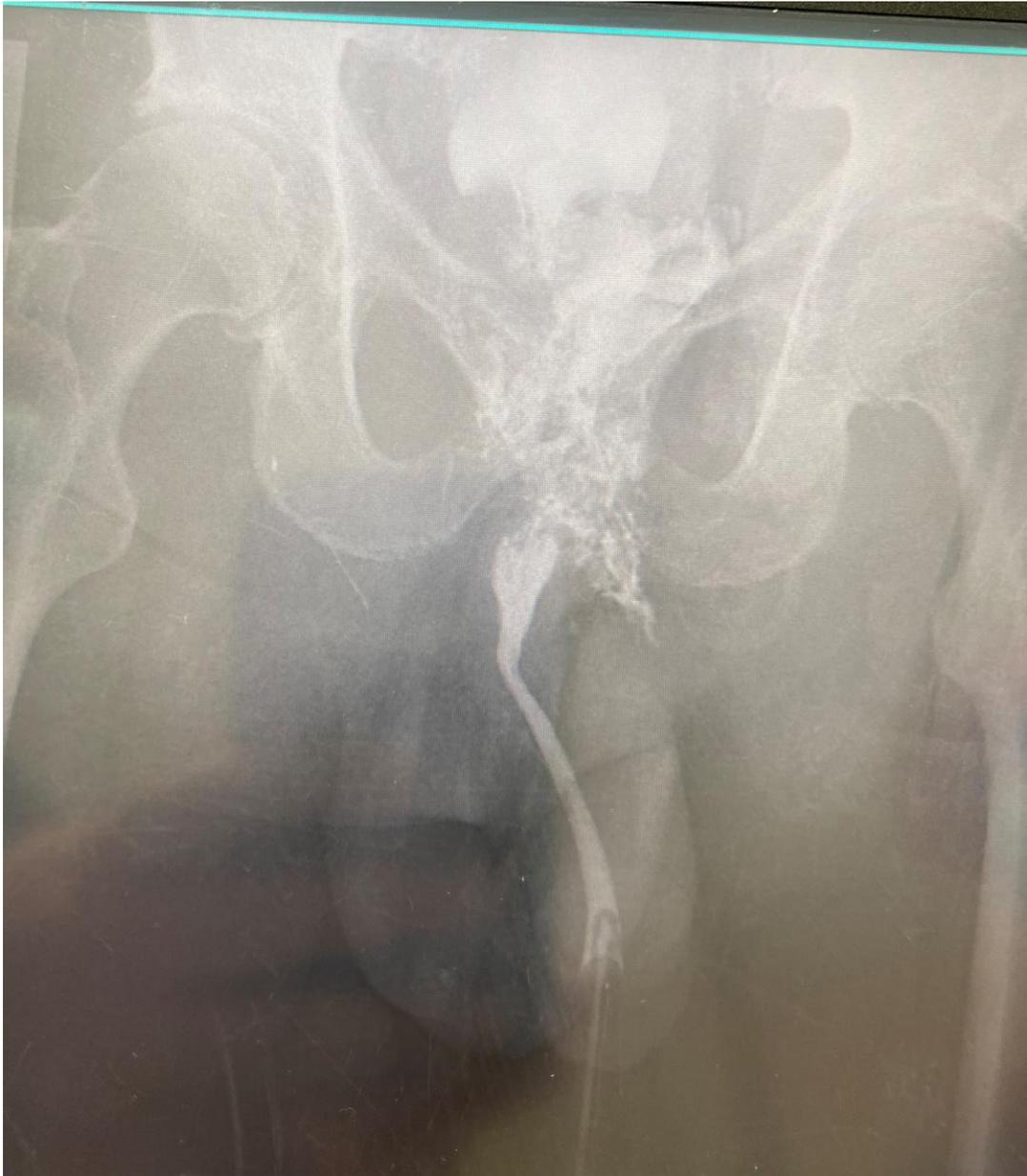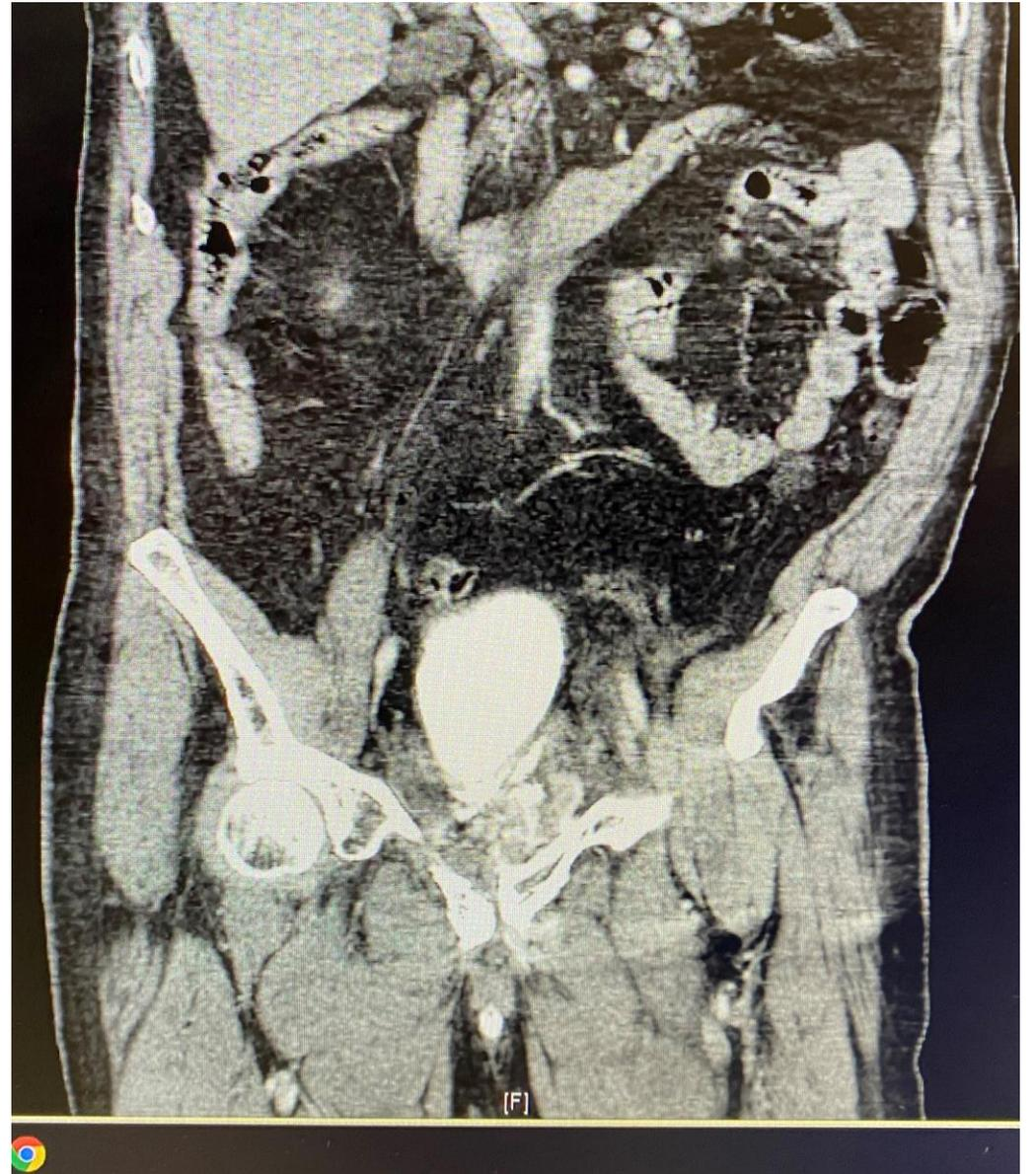

# URETER TRAUMA

- Most common if penetrating retroperitoneal trauma
- Not common in blunt trauma
- May need surgery



# EXTRAVASATION

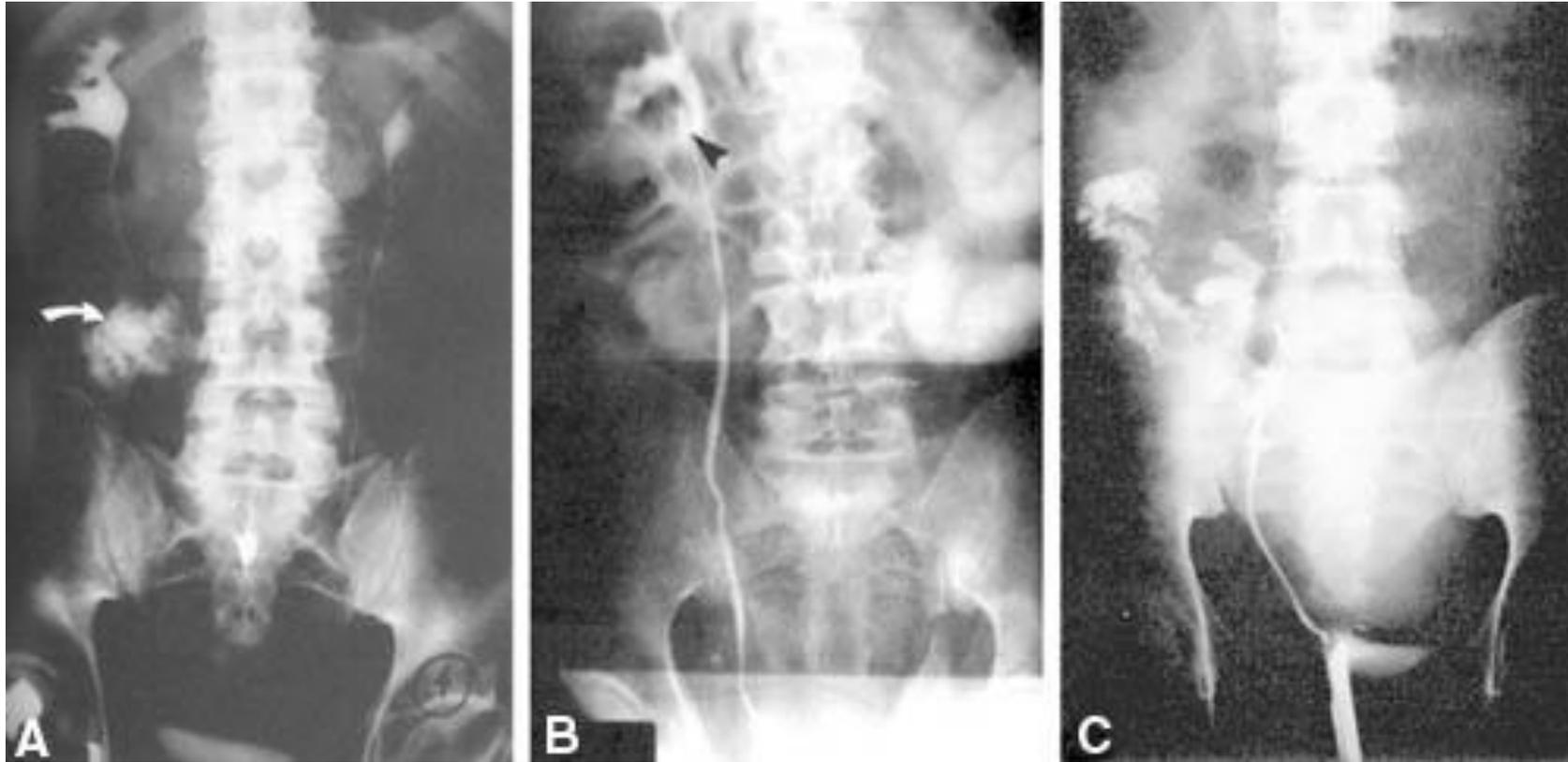

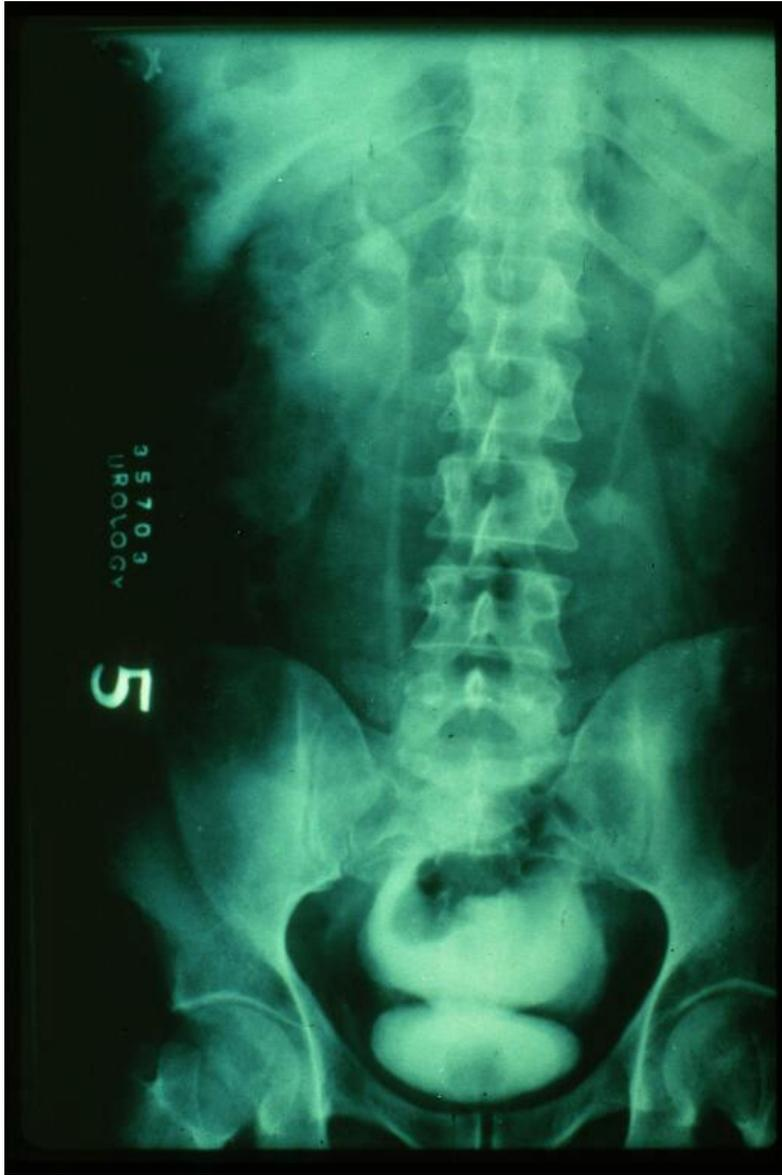



# RENAL TRAUMA: CLASSIFICATION

- **Class I**
  - Cortical contusion
- **Class II**
  - Cortical laceration
- **Class III**
  - Calyx laceration

No surgery



# RENAL TRAUMA: CLASSIFICATION

- **Class IV**
  - Complete renal fracture
    - May need nephrectomy
- **Class V**
  - Vascular pedicle trauma
    - Loss of kidney



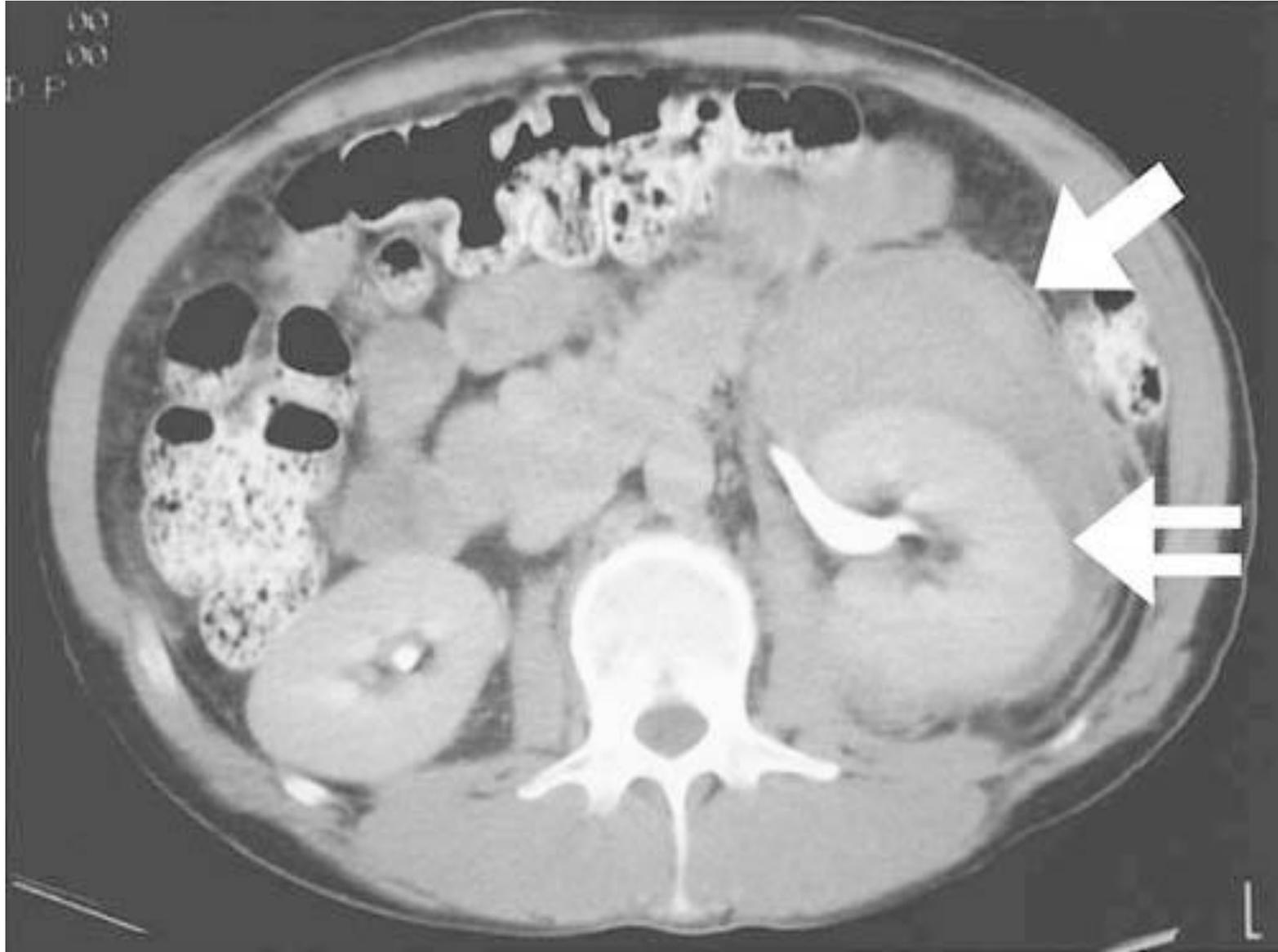

# KIDNEY TRAUMA

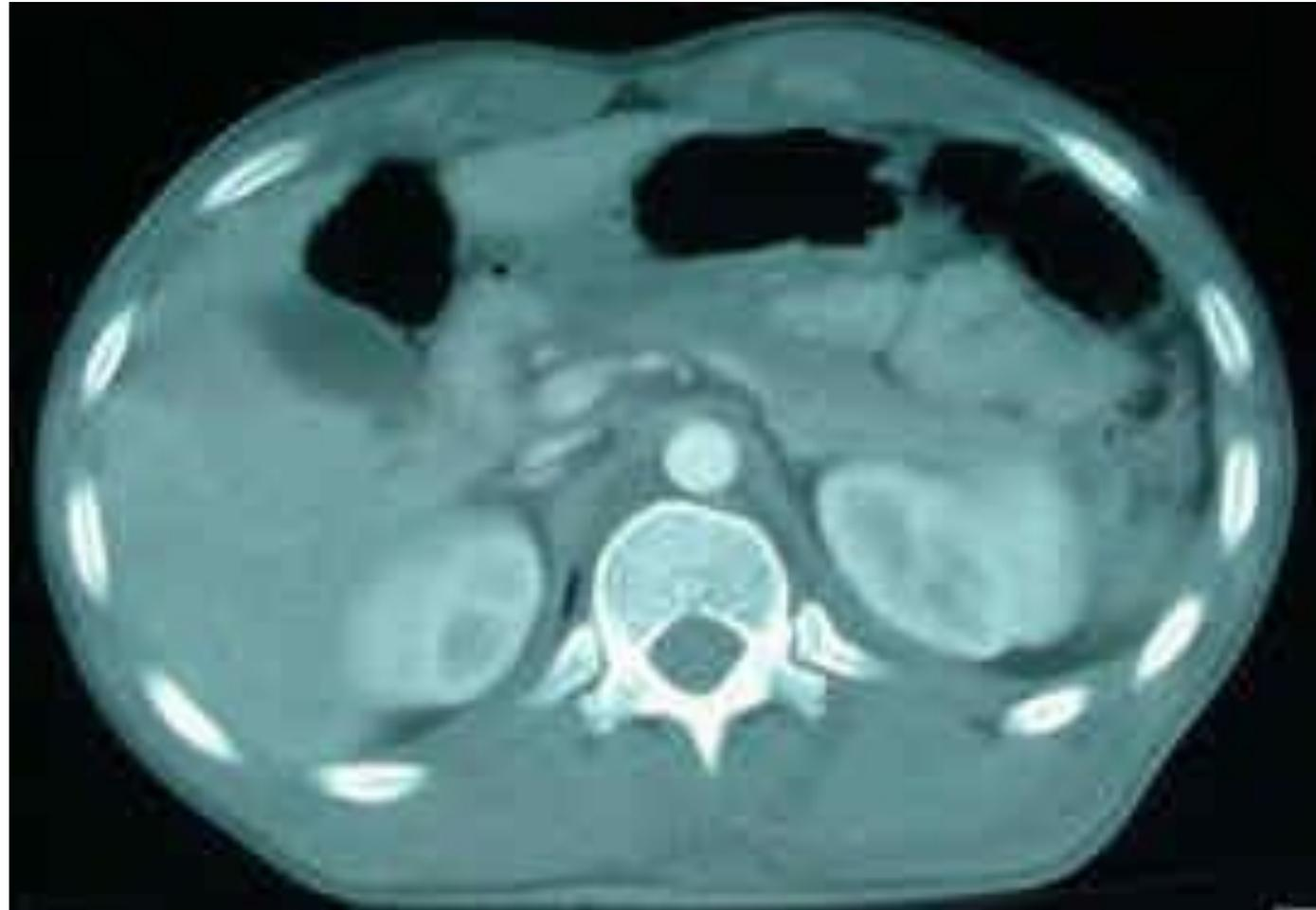

# TRAUMA TO THE EXTREMITIES



# MUSCULOSKELETAL TRAUMA

- Bilateral femur fractures are markers of significant energy mechanism and are risk factors for complications and death in blunt trauma.
- Antibiotics used to treat open fractures should be dosed based on the patient's weight to ensure adequate tissue levels are achieved.
  - Ancef
  - Clindamycin
  - Gentamycin
  - Zosyn



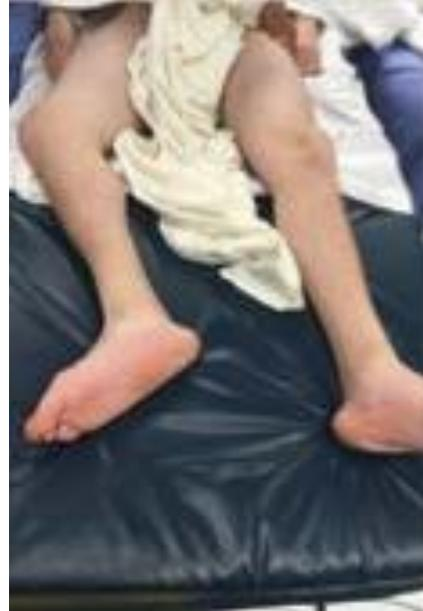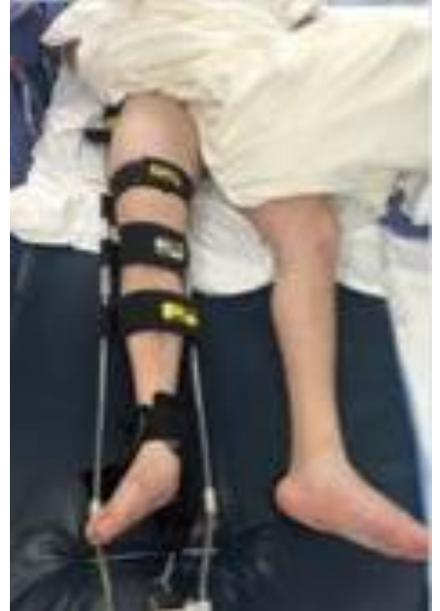

# DISLOCATIONS THAT CAN RESULT IN VASCULAR INJURY

- Knee – popliteal
- Elbow - brachial
- Ankle – dorsalis pedis, posterior tibialis
- Hip – femur head ischemia
- Immediate reduction prior to X-ray if vascular insufficiency is present





# SIGNS OF ARTERIAL INJURY

- Location of injury
- Type: stab, gsw, fx
- Presence or absence of pulse?
- Vascular injuries should be suspected:
  - Distal ischemia
  - Pulsatile bleeding
  - Pallor
  - Large, expanding, or pulsatile hematoma
  - Bruit or palpable thrill



# COMPARTMENT SYNDROME

- Suspect with:
  - Crush injuries
  - Compound fractures
  - GSW
  - Circumferential burns
- Pathologic increase in compartment pressure resulting in limb ischemia



# COMPARTMENT SYNDROME

- Need to distinguish early from late
  - Pain
  - Paresthesia
  - Pallor
  - Paralysis
  - Pulse loose later
- Diagnosis
  - Direct pressure measurement of compartment
- 30-40 mmHg usually means fasciotomy



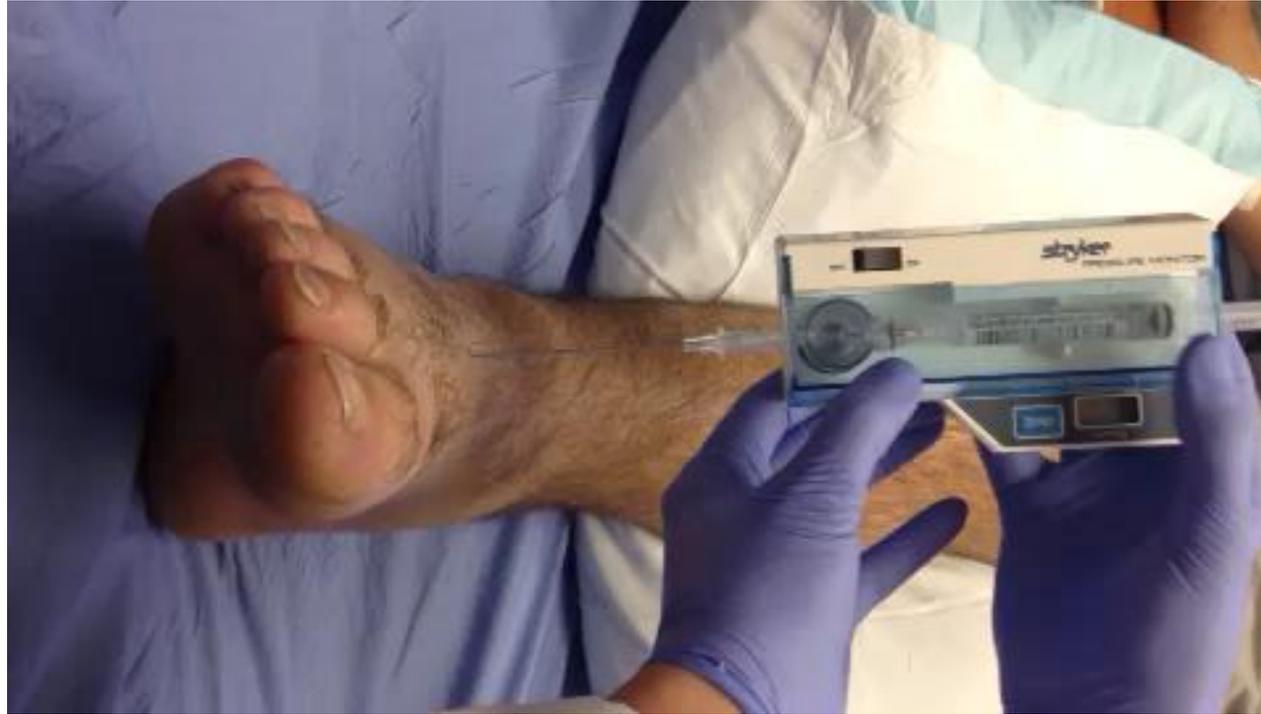

# Signs and symptoms of compartment syndrome

- Pain greater than expected and out of proportion to the stimulus or injury
- Pain on passive stretch of the affected muscle
- Tense swelling of the affected compartment
- Paresthesias or altered sensation distal to the affected compartment



# RHABDOMYOLYSIS

- Muscle breakdown
- Deposition of proteins in renal parenchyma
- Diagnosis
  - + blood and no RBC in UA
- Treatment
  - IVF of NS with Bicarb to at least 50cc/hour urine



# TRAUMATIC AMPUTATION

- Direct pressure to site - never clamp blindly
- Amputated part in cool saline
- Incision *vs.* crush or tear
- Antibiotics and hemorrhage control in ED
- Proximal has better prognosis
- Re-attachment decision by surgeon



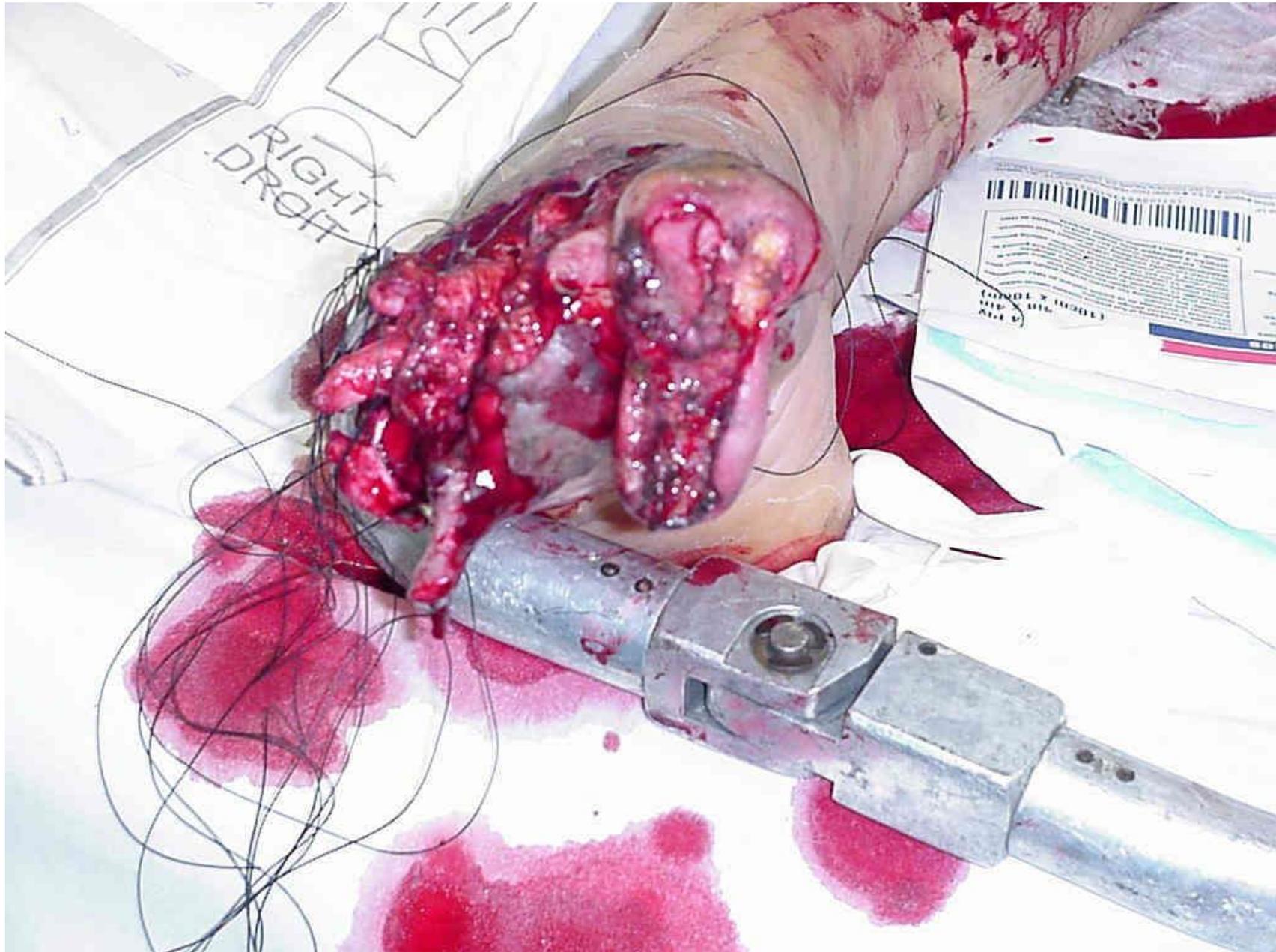



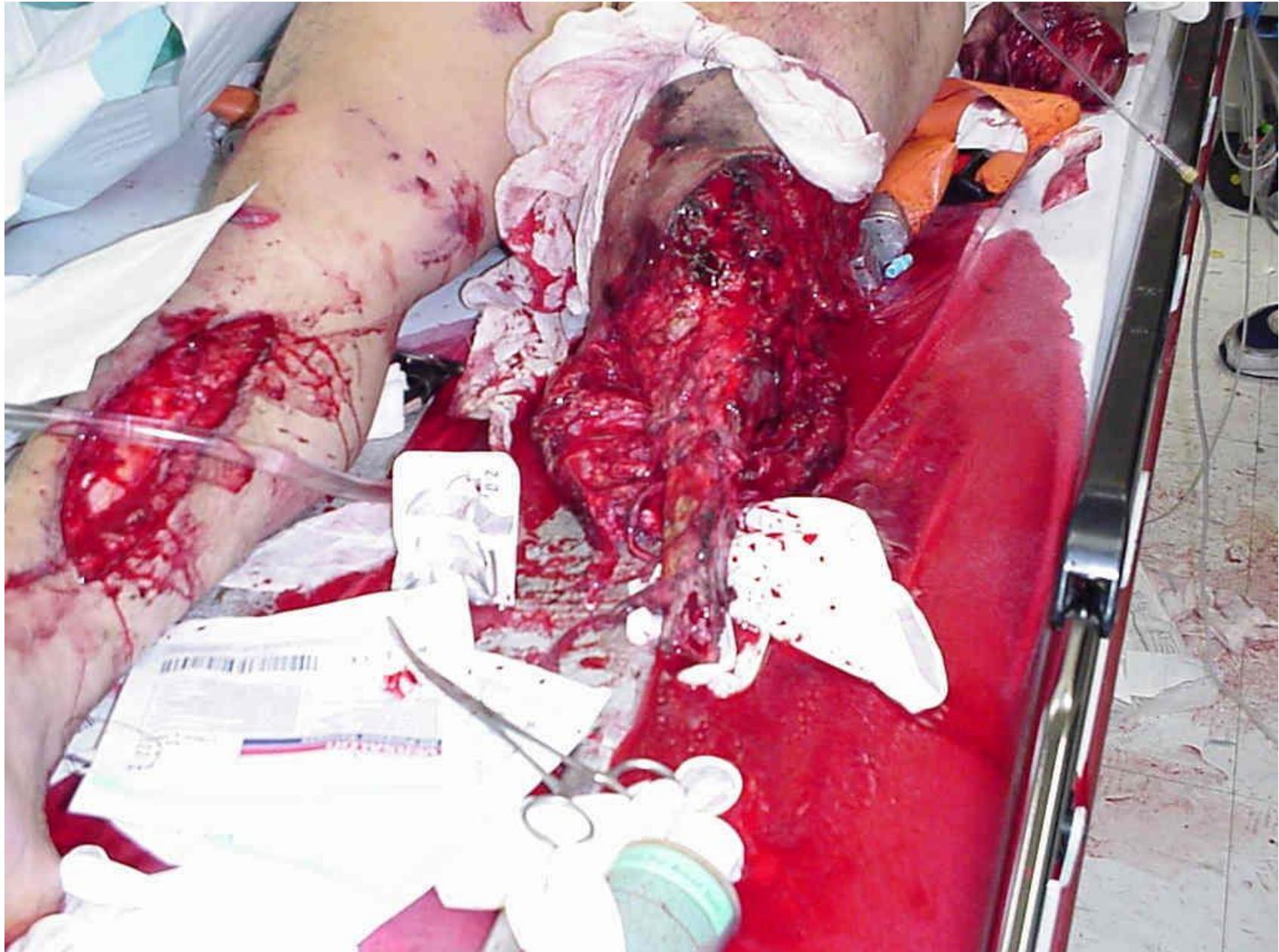

# CONTRAINDICATIONS FOR REIMPLANTATION

- Medical conditions that can cause inability to tolerate general anesthesia
- Distal phalanx amputation
- Tibial ischemia for more than 4 hours
- Crushed injuries



# FRACTURES DESCRIPTION

- **Salter-Harris: pediatric classification**
  - **Type 1: thru epiphysial plate**
    - Not seen in X-ray; clinical suspect
  - **Type 2: thru epiphysial plate and fracture of metaphysis**
    - Most common
  - **Type 3: thru epiphysial plate and fracture of epiphysis**
  - **Type 4: fracture thru the epiphysis and metaphysis**
  - **Type 5 :crushed epiphysial plate**



# SALTeR – Harris Fractures

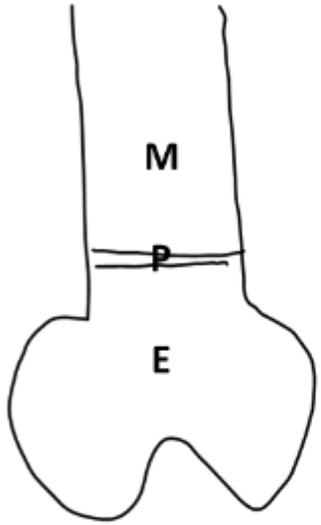

NORMAL

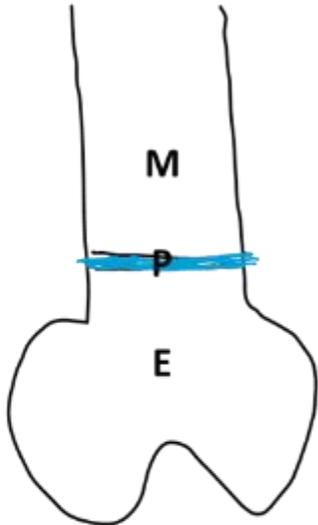

TYPE I (5%)

S

Slipped  
(P involvement)

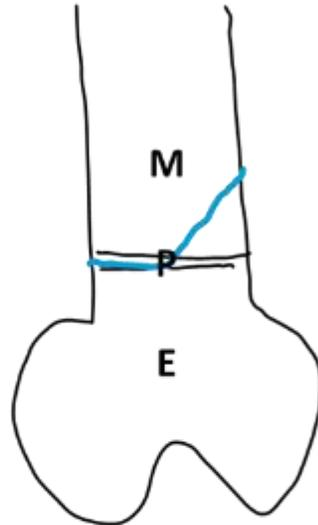

TYPE II (75%)

A

Above  
(M involvement)

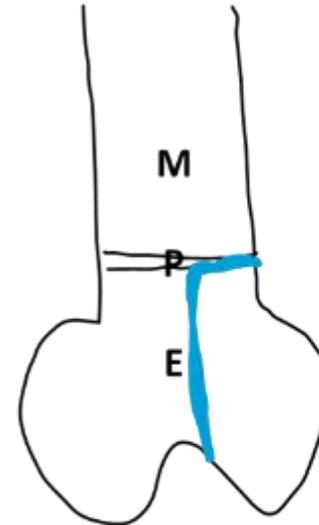

TYPE III (10%)

L

Lower  
(E involvement)

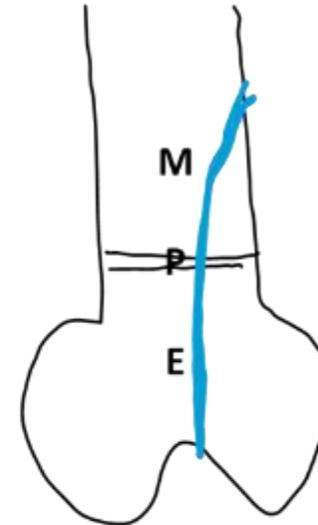

TYPE IV (10%)

T

Through  
(M+P+E involvement)

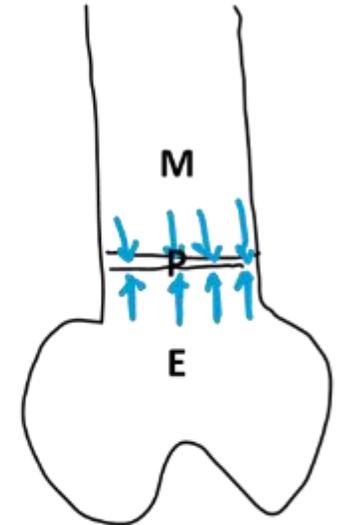

TYPE V (uncommon)

ER

Erasure  
(P Crush injury)

M = metaphysis  
P = physis  
E = epiphysis





Salter-Harris Classification

# OPEN FRACTURES

- Risk for infection
- IV antibiotics
- Irrigation and debridement usually in the OR



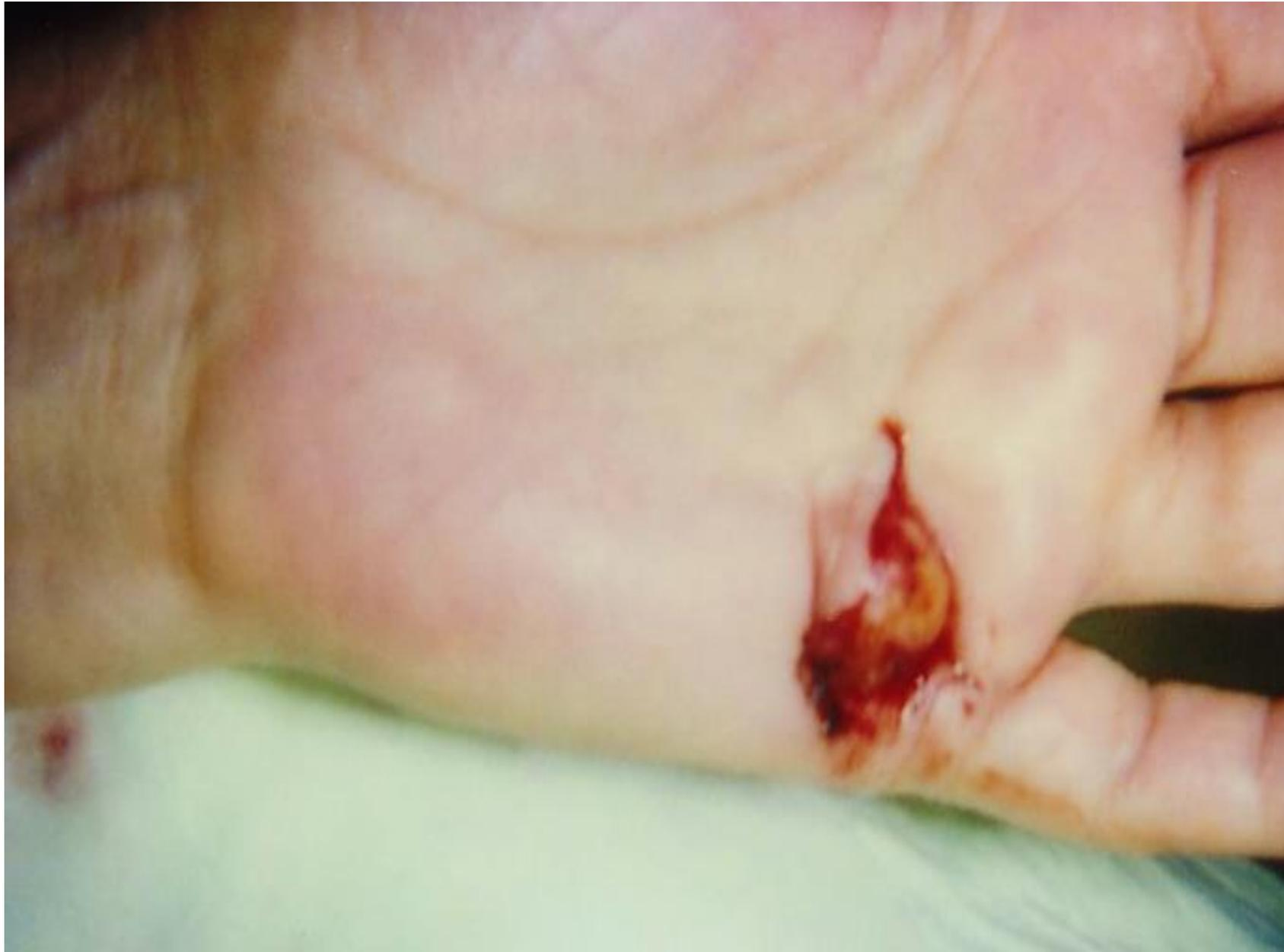

# IMMOBILIZATION

- Part of the secondary survey
- Decrease pain and bleeding
- Evaluate circulation after splint
- Maintain fingers free to evaluate circulation





# INJURIES INVOLVING JOINTS

- Potential joint involvement
- Irrigation
- Antibiotics
- Methylene blue
- Careful exam :
  - Tendon
  - Neuro/vascular or bony abnormalities
  - Ligament injuries
- Delayed repair



# HAND INJURIES

- Phalanx fracture
  - If phalanx rotation, will need surgery
- Skiing finger – ulnar collateral ligament of the thumb injury
  - Suspect if patient complaint of unable to do thumb abduction
  - Thumb spica splint or ligament repair



# HAND INJURIES

- Proximal and distal phalanx dislocation
  - Reduced with simple traction
  - Obtain X-ray



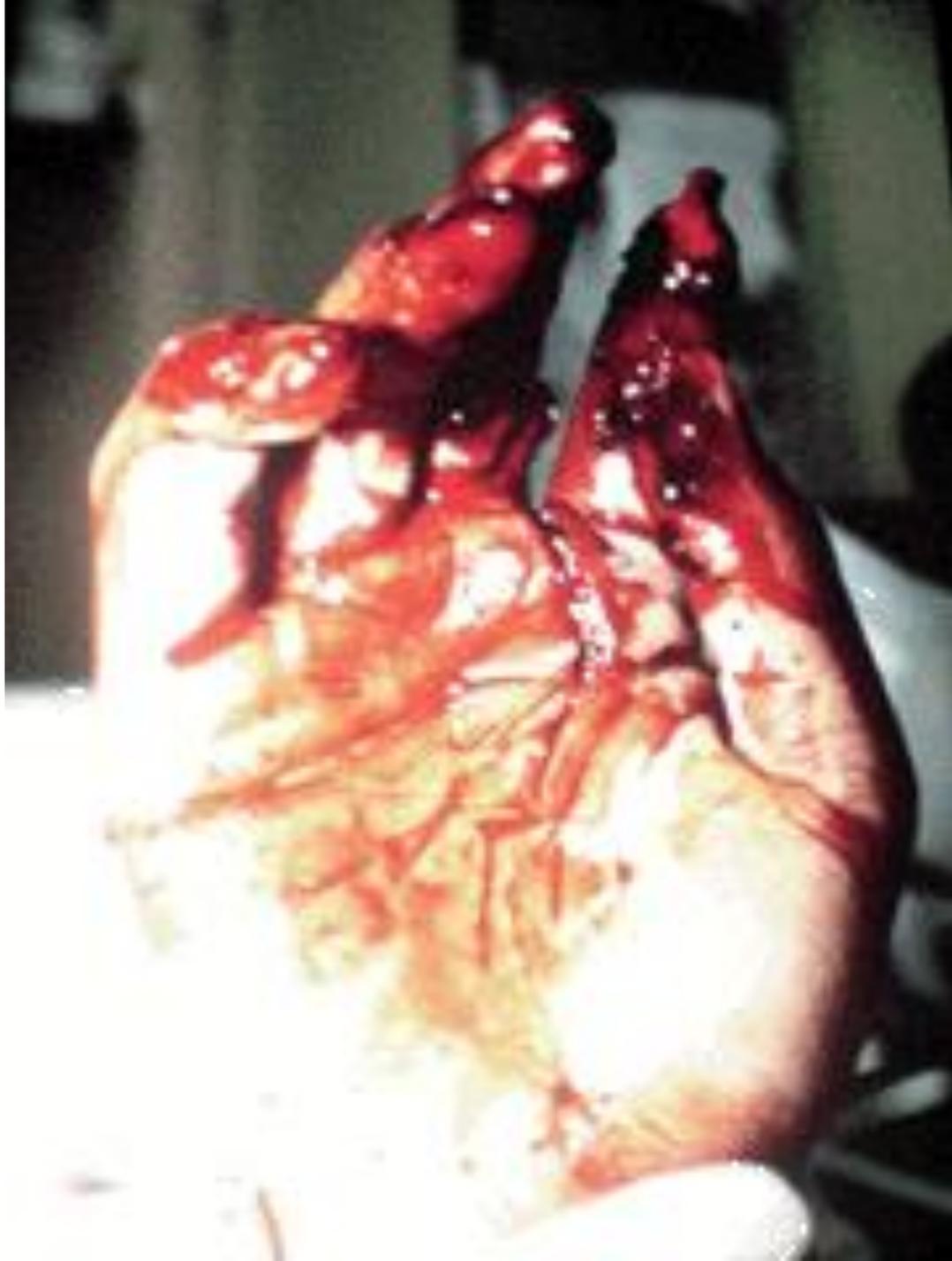

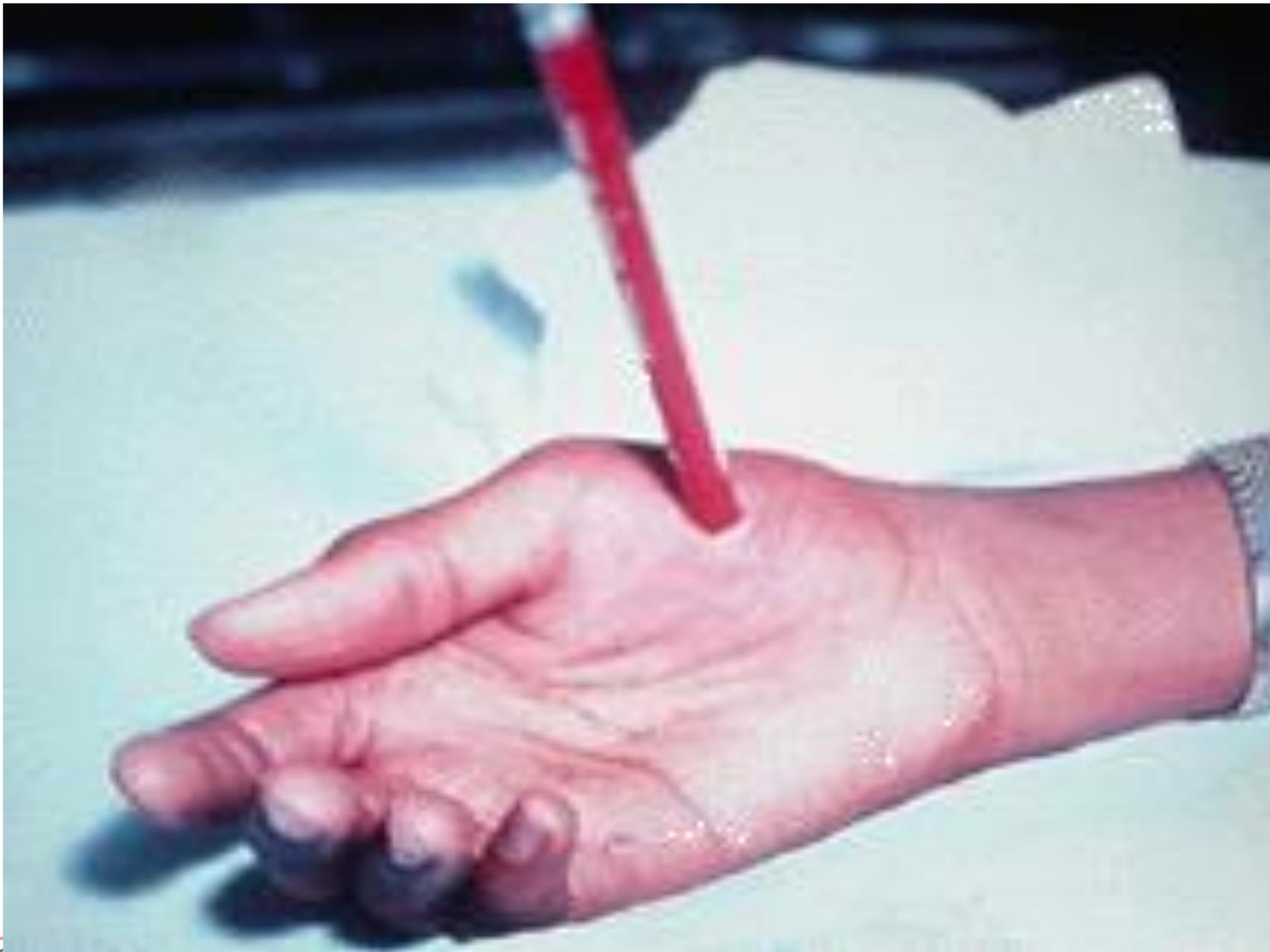

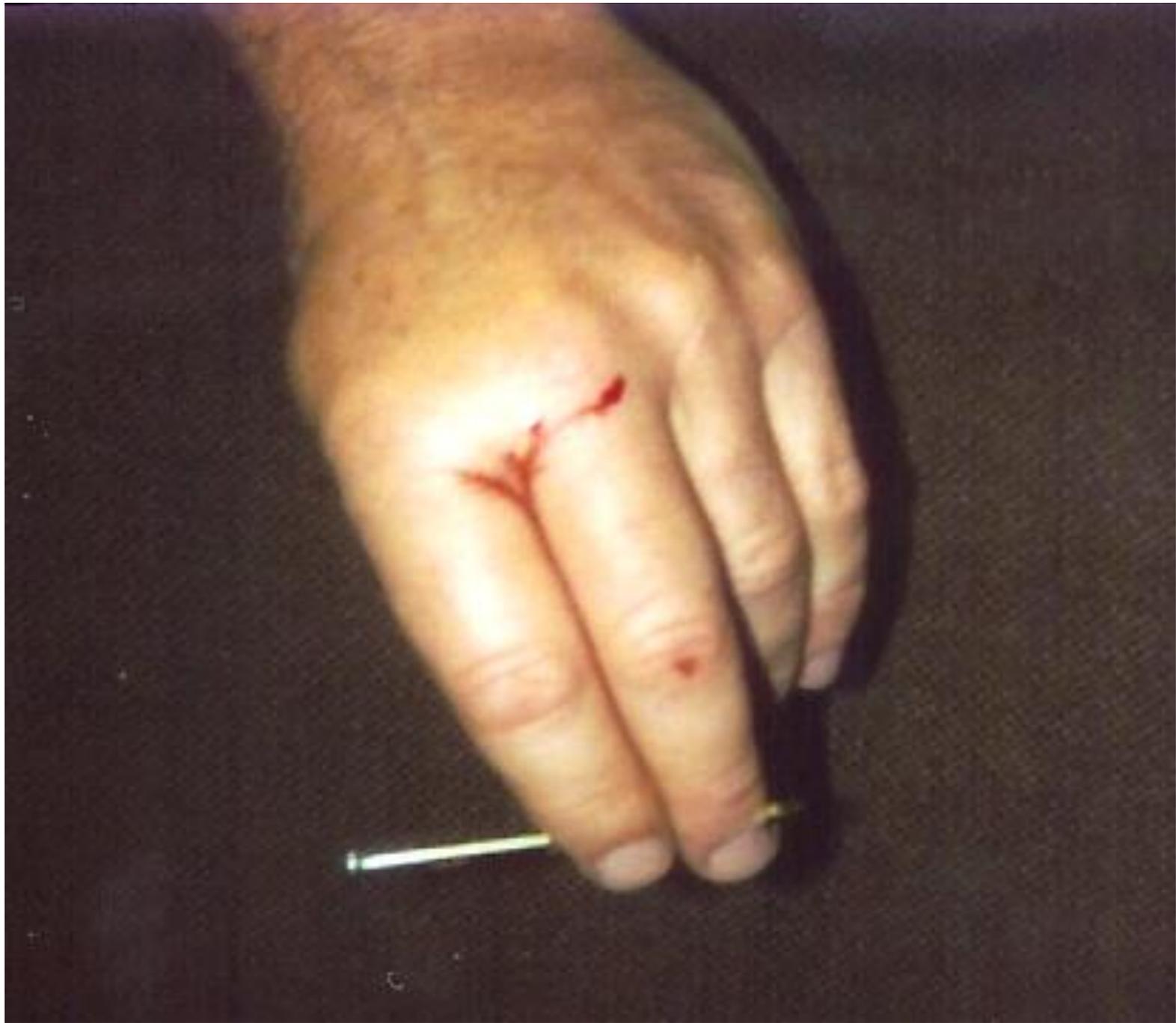

# WRIST INJURIES

- Scaphoid tenderness ( snuff box ) should be treated as fracture
  - Thumb spica splint
  - Repeat X-rays in 7 – 10 days
- Increased separation of the scaphoid-lunate joint need to apply short posterior splint



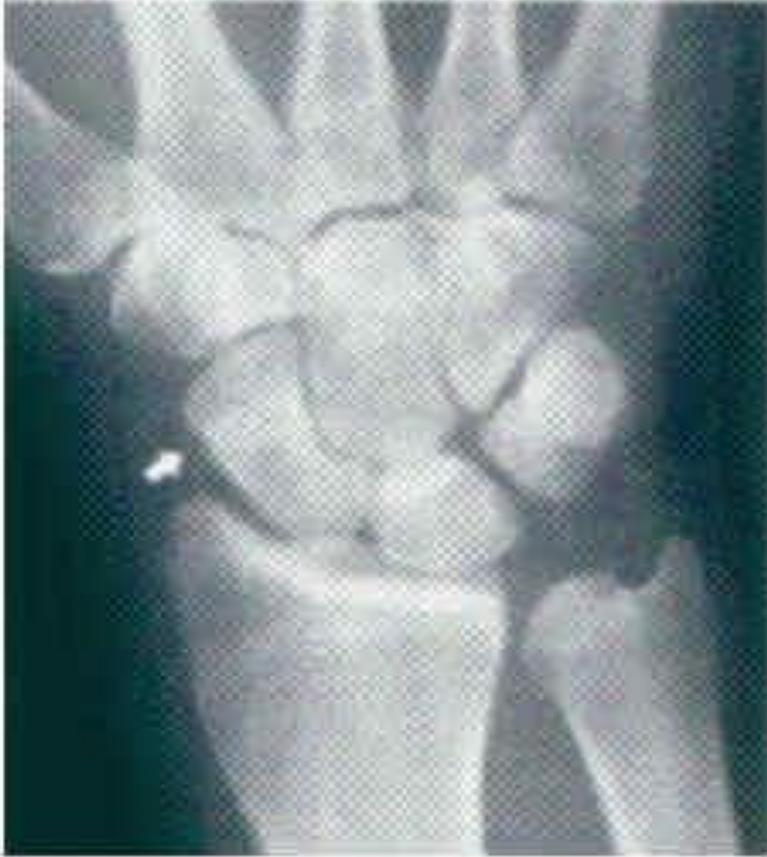

PA view: no scaphoid Fx

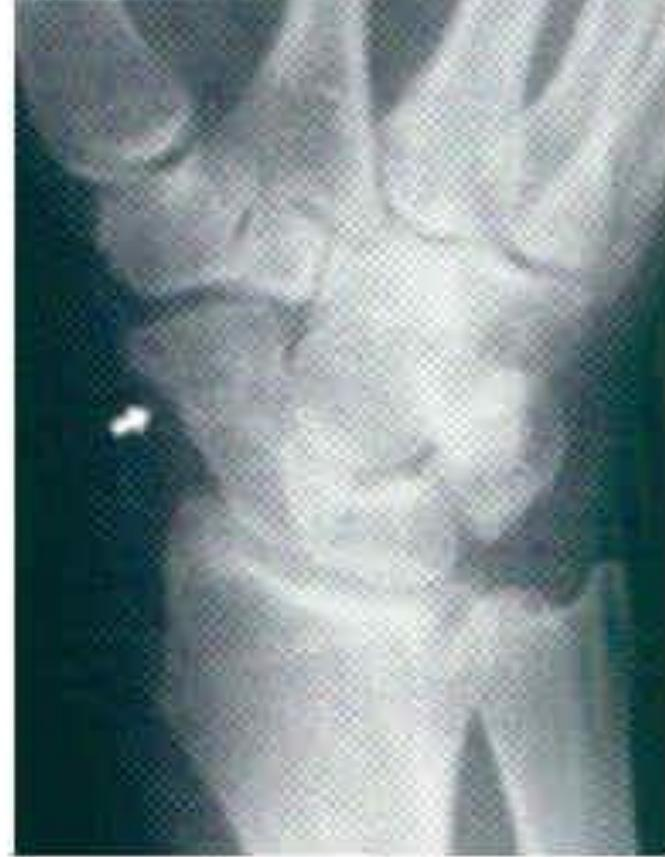

Scaphoid view (same pte): + Fx



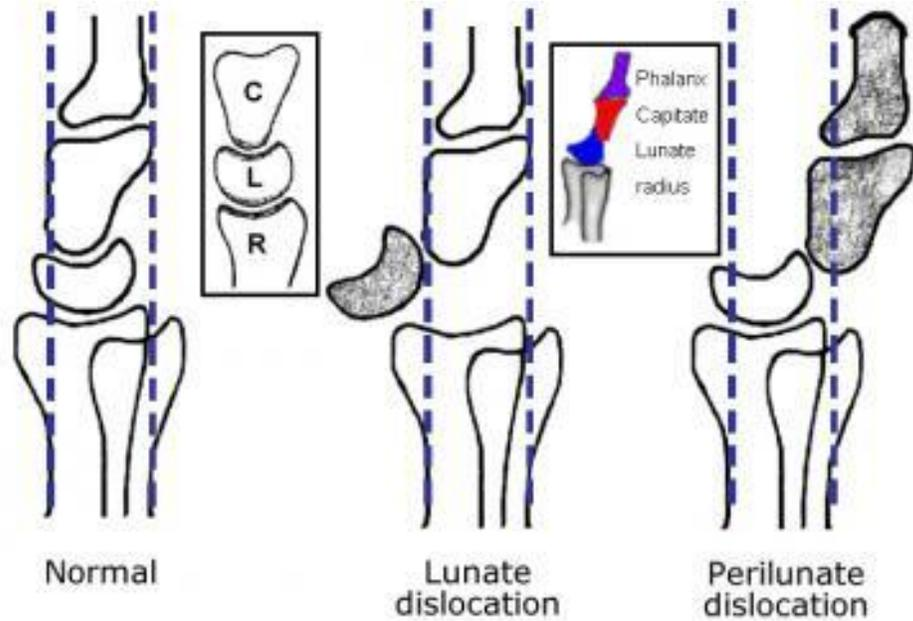

## Bones most often injured

- Radius
- Ulna
- Lunate (dislocation)
- Scaphoid (fracture in anatomical snuffbox)
- Metacarpals
- Phalanges

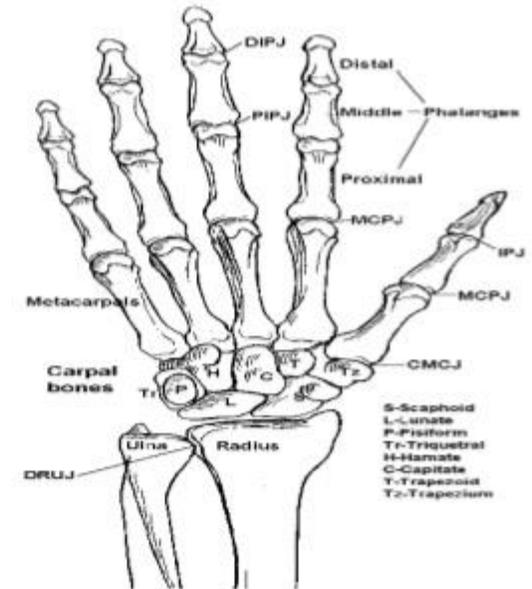

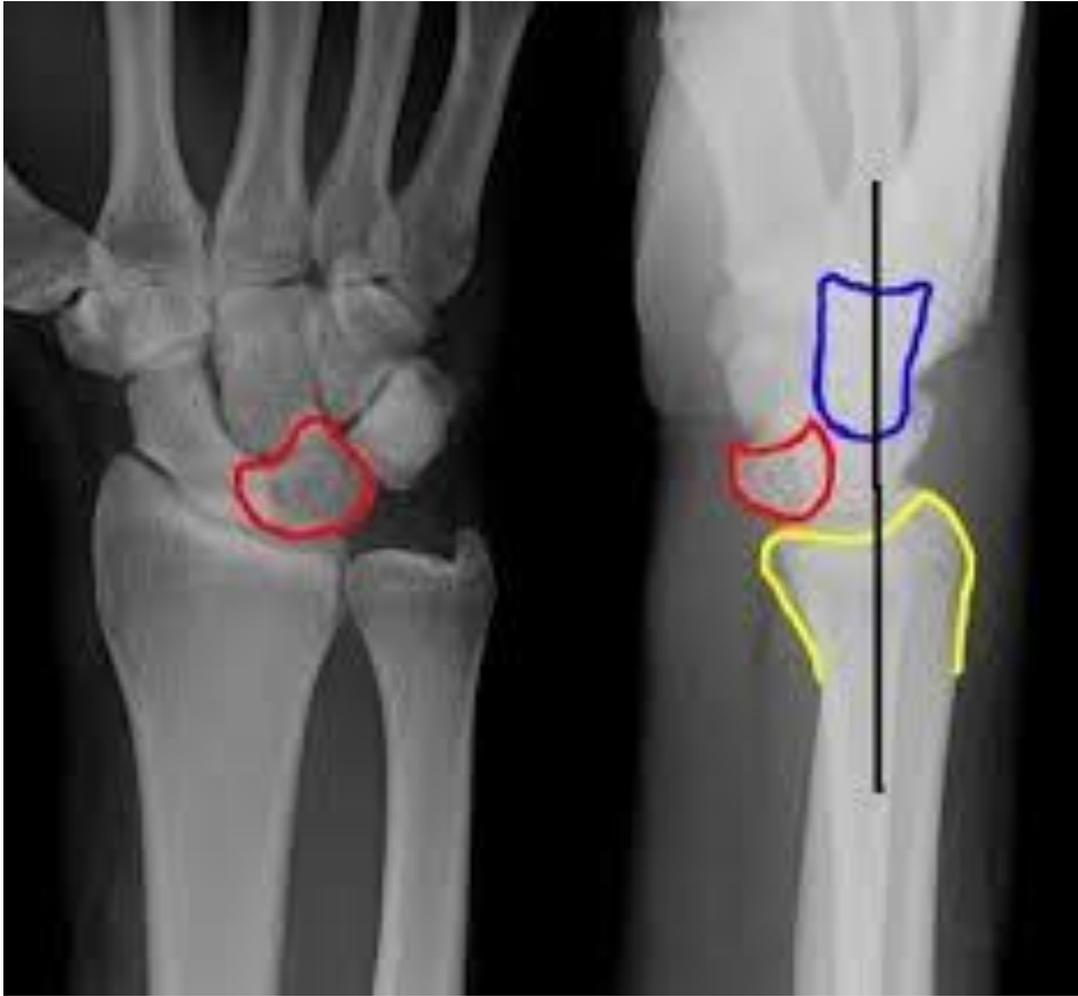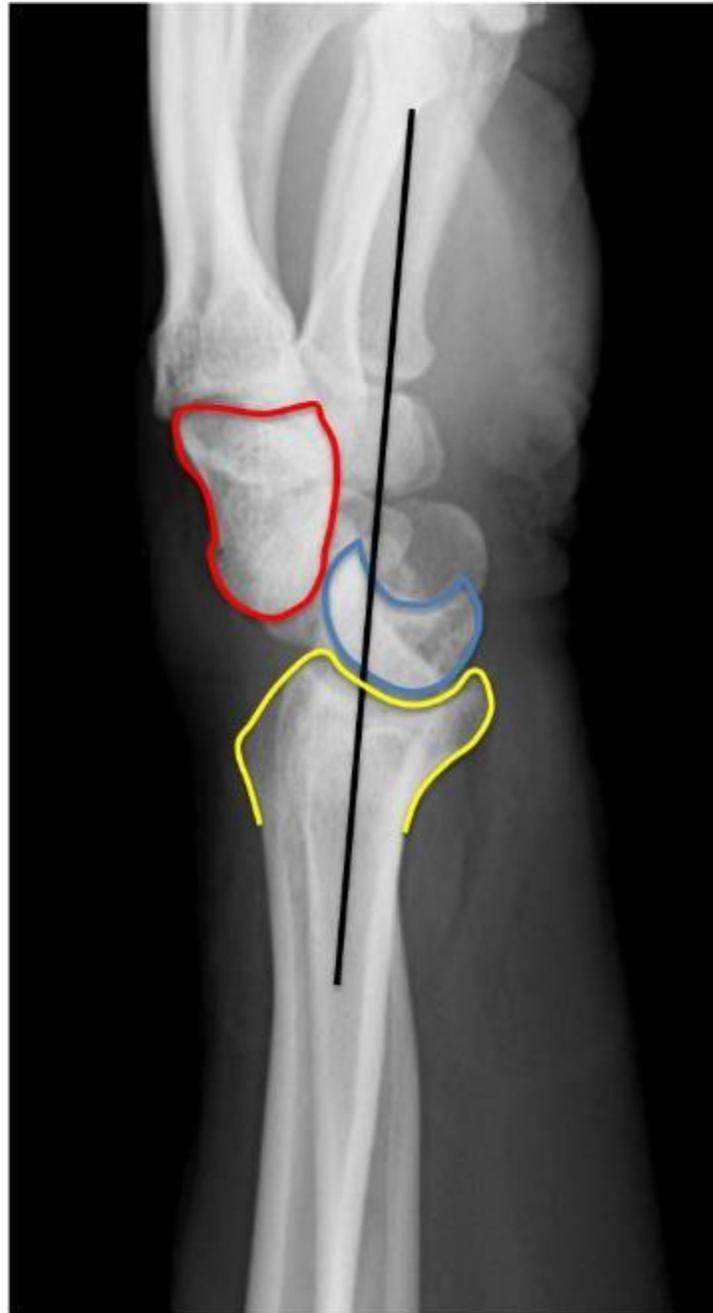

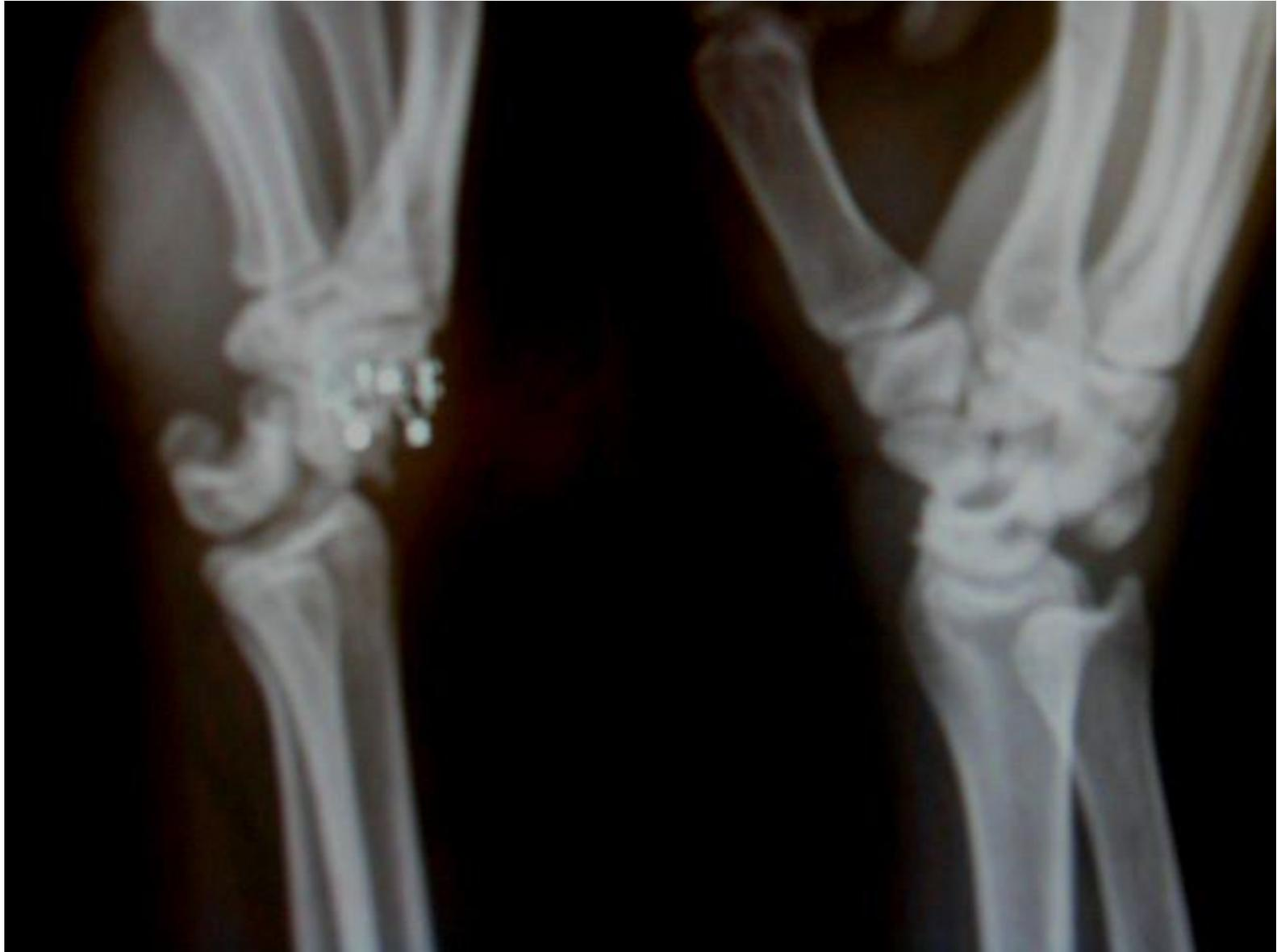

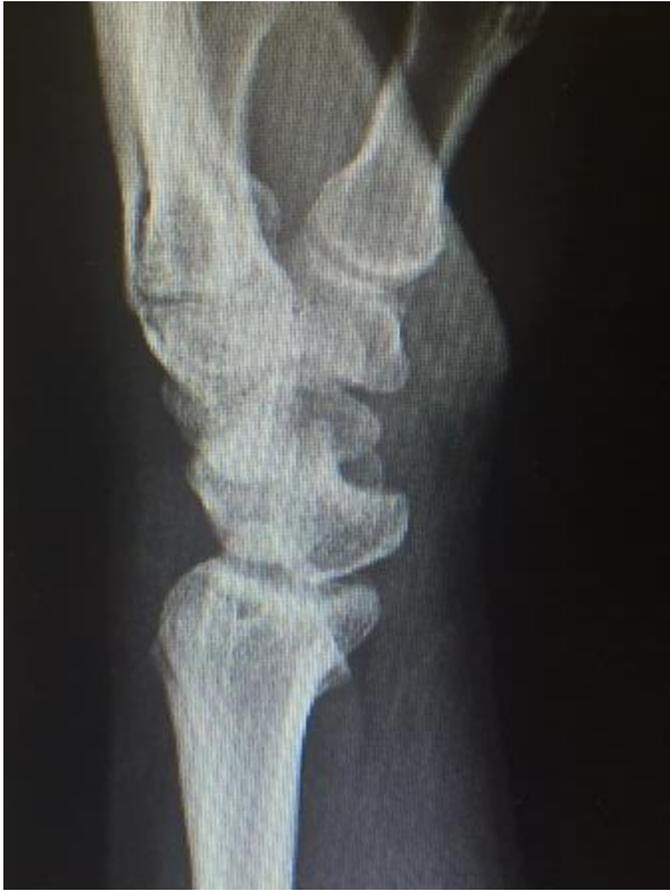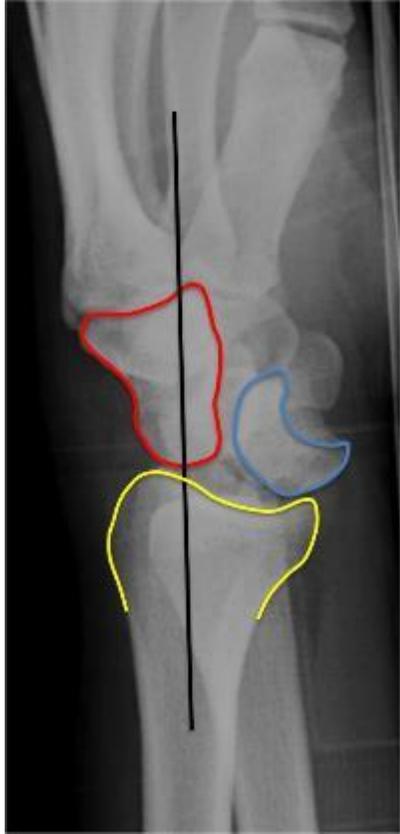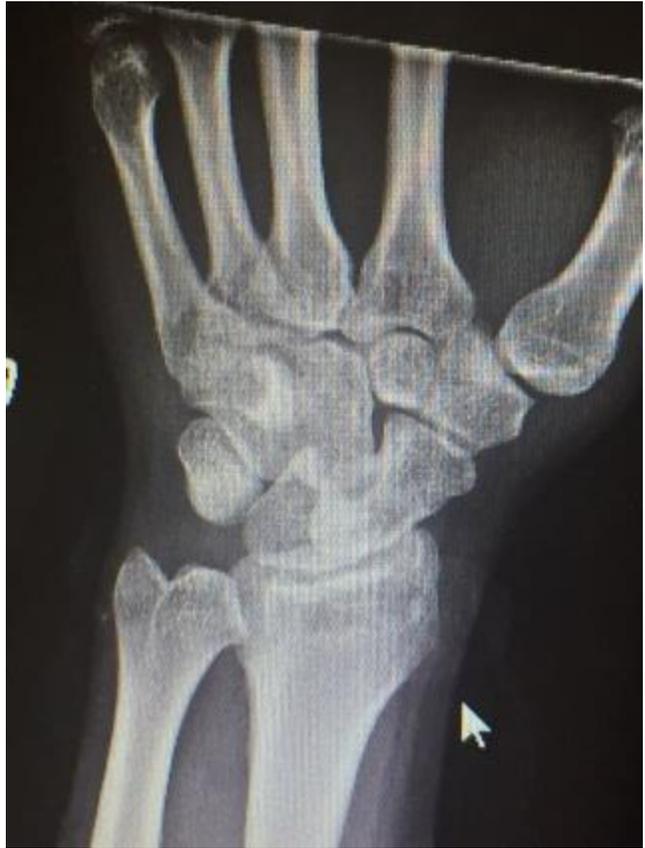

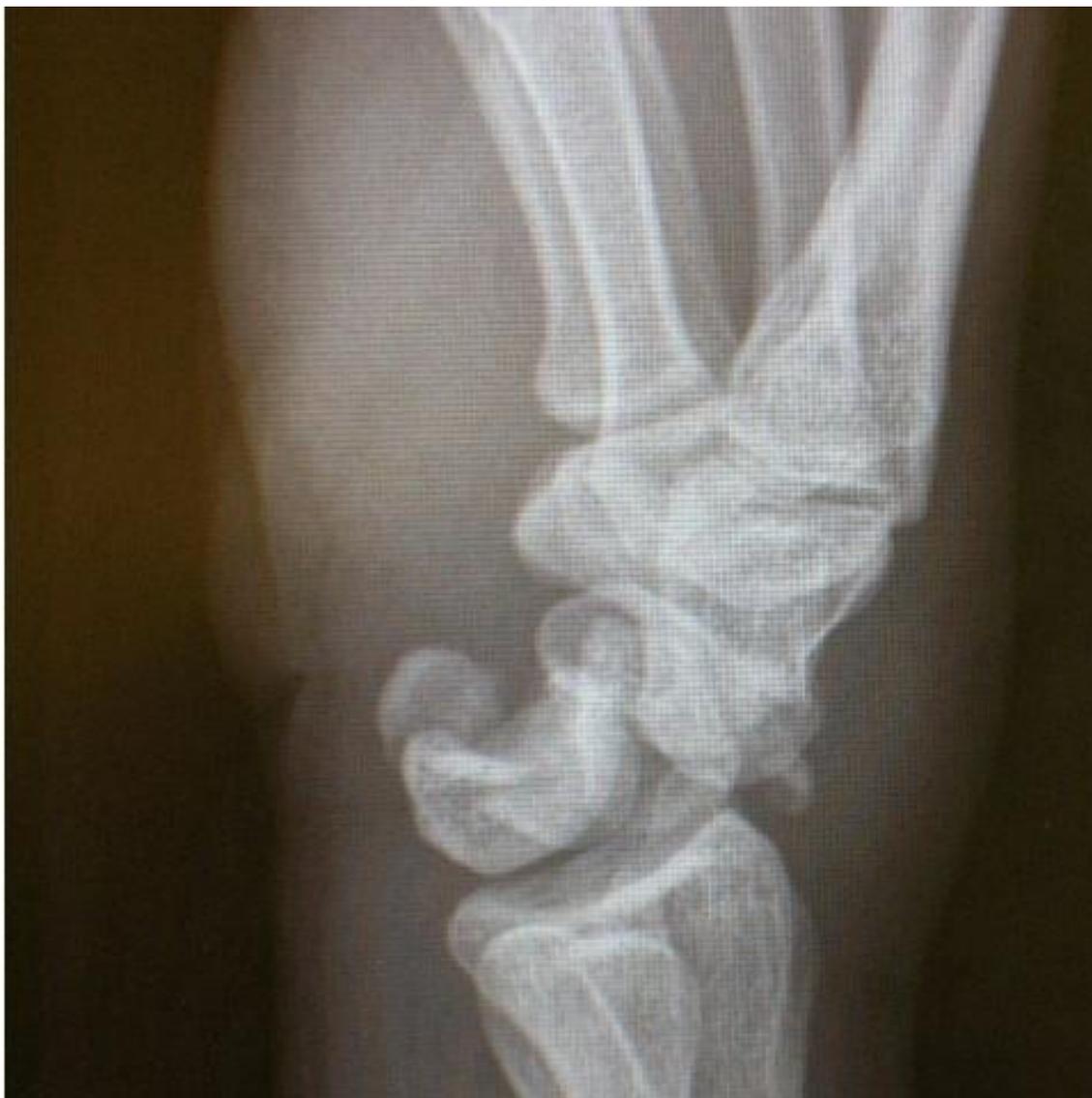

# WRIST INJURIES

- If there is angulation, displacement, or fracture of the wrist of forearm, you need wrist and elbow X-rays
  - Galeazzi fracture – radial fracture with the displacement of the distal ulnar
  - Monteggia fracture – ulnar fracture with proximal radial bone dislocation
- Lateral X-rays to evaluate lunate an perilunate dislocation



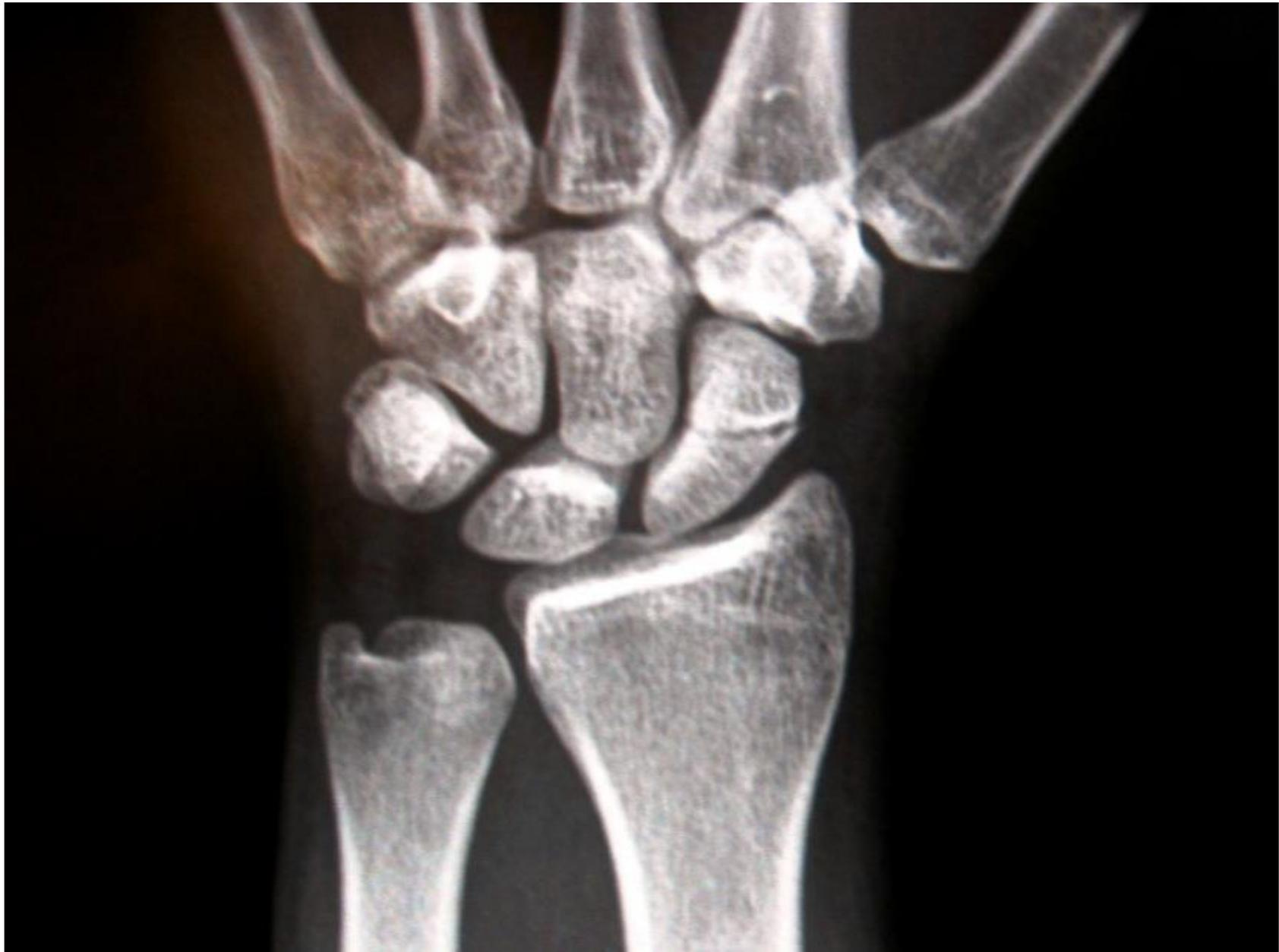

Colle's Fracture  
(Outward)

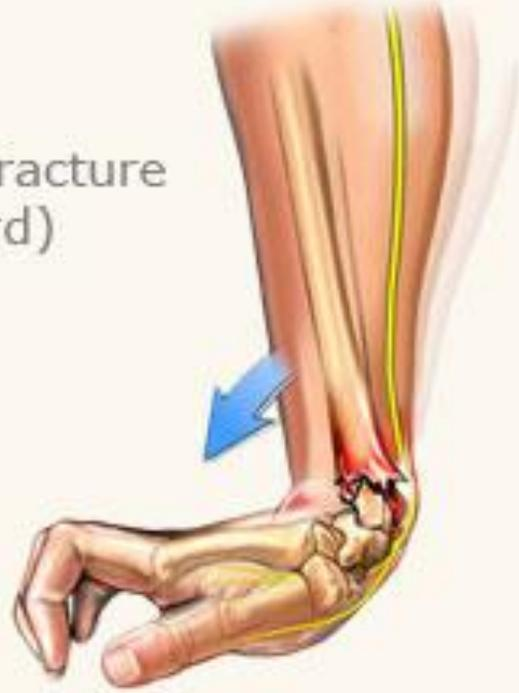

Smith's Fracture  
(Inward)

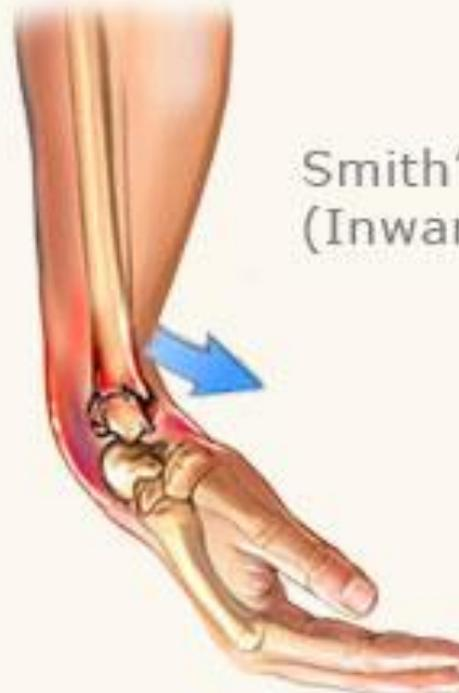



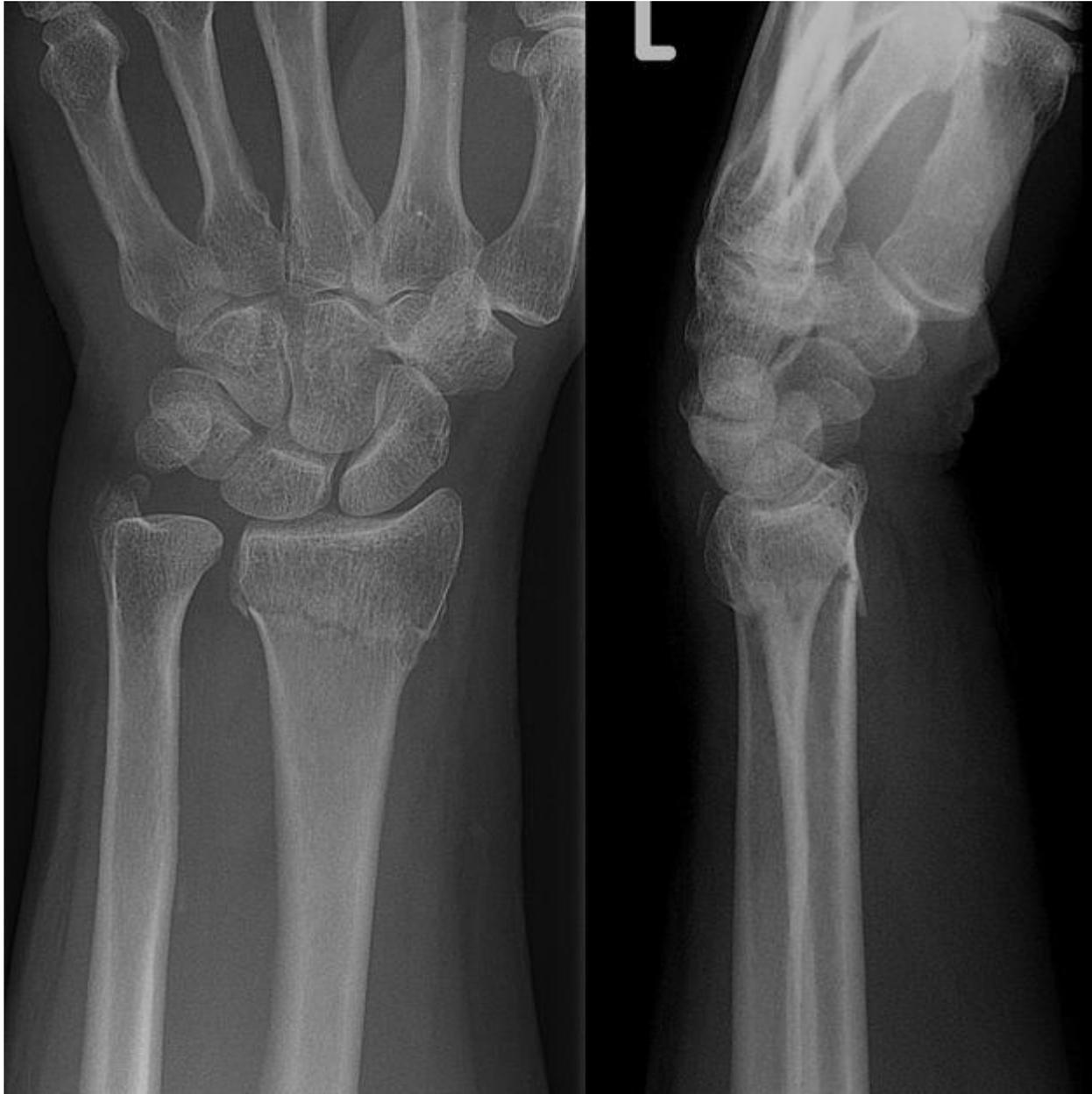

Colle's



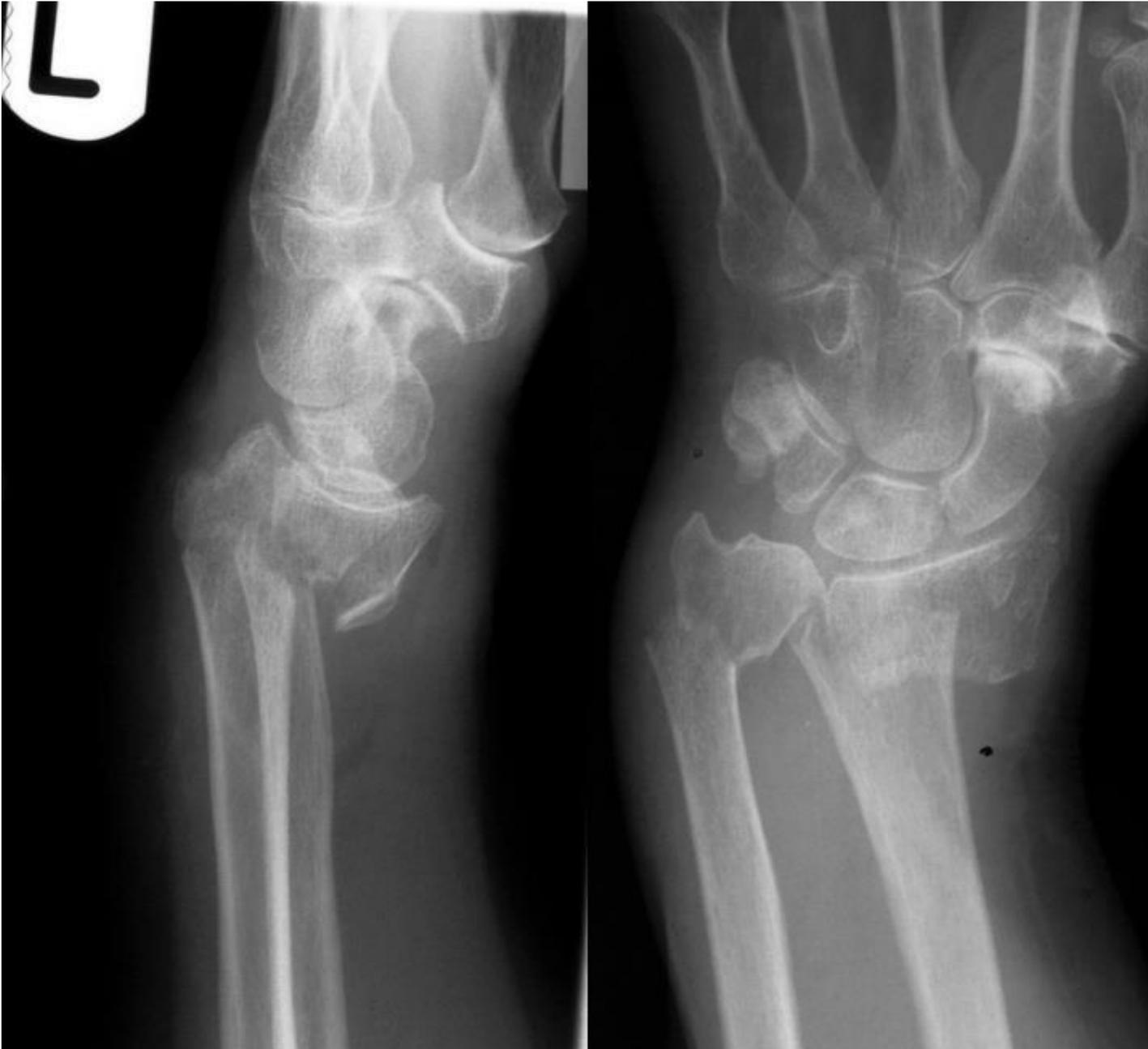

Smith



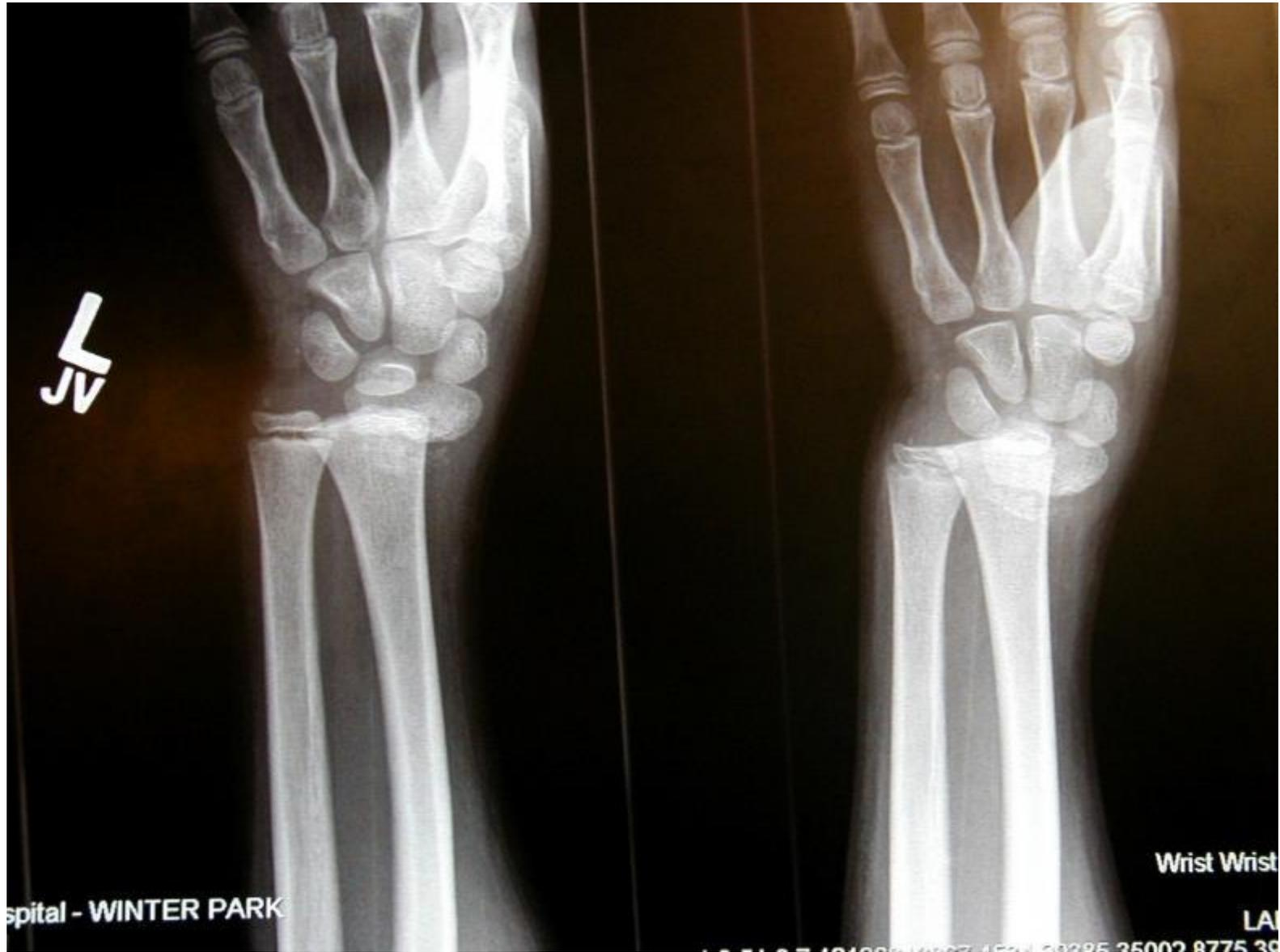

## Nightstick Fx

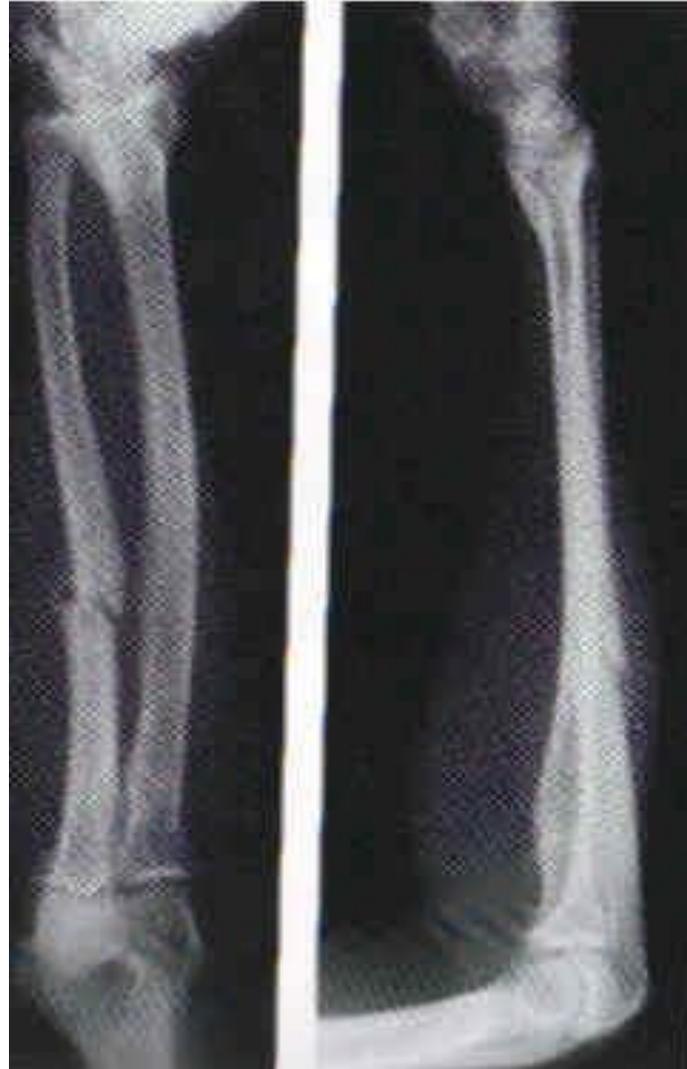

# GALEAZZI VS MONTEGGIA

- Galeazzi
  - Fracture of the radius with dislocation of the distal radioulnar joint
- Monteggia
  - Fracture of the proximal third of the ulna with dislocation of the head of the radius
- GRUM
  - Galeazzi – radius
  - Monteggia – ulnar



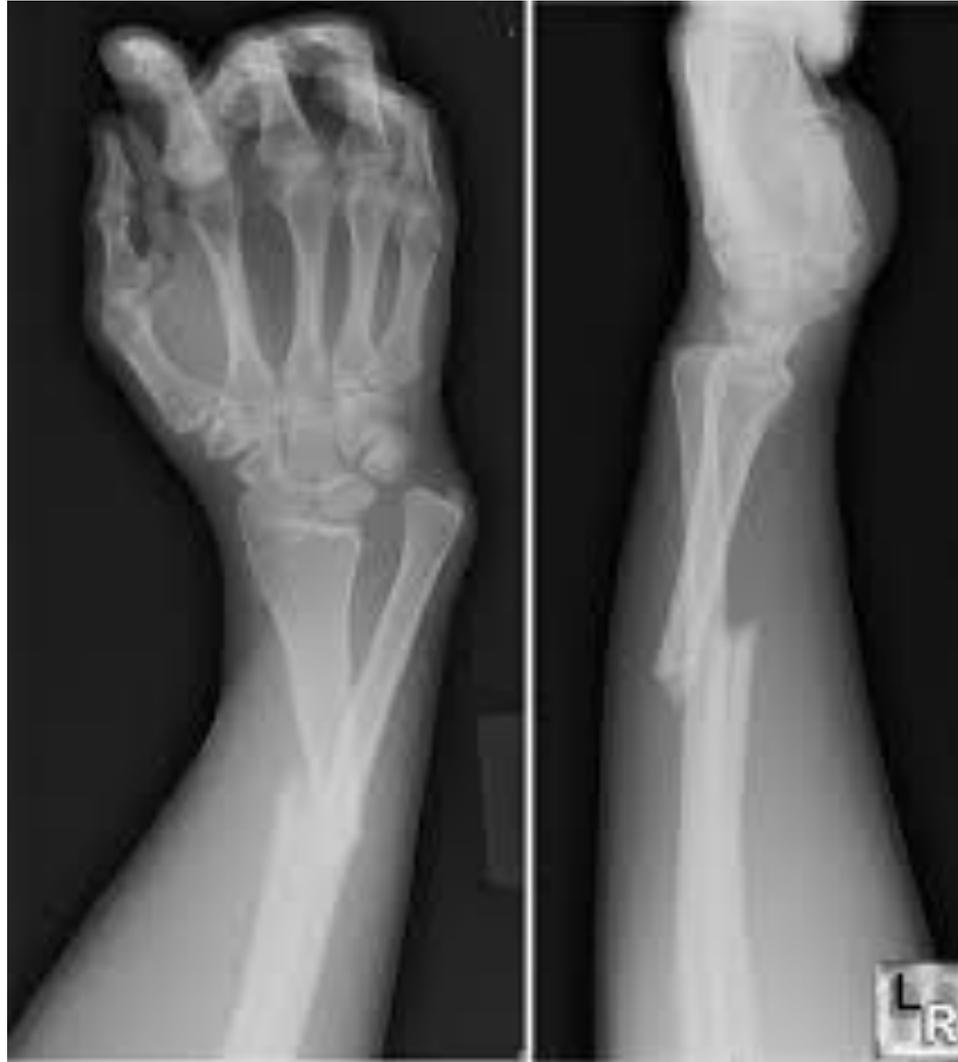

Galeazzi



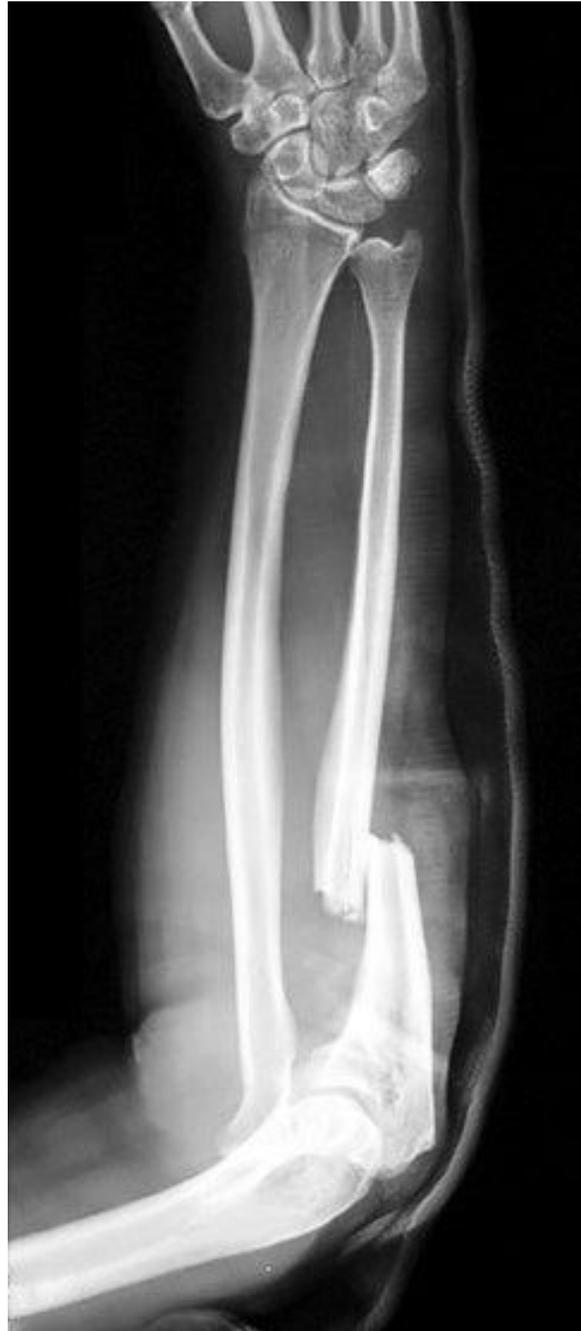

Monteggia

# ELBOW EVALUATION

- Lateral X-rays to evaluate fat pad
  - Indicate intra-articular fracture
  - Most common intra-articular fracture is the head of the radius
- Evaluate alignment of the radius axis with the capitulum axis





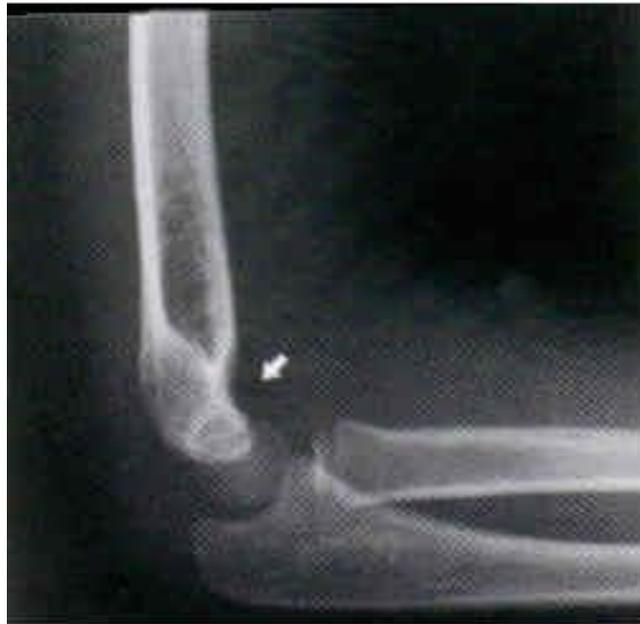

Normal Ant Fat Pad

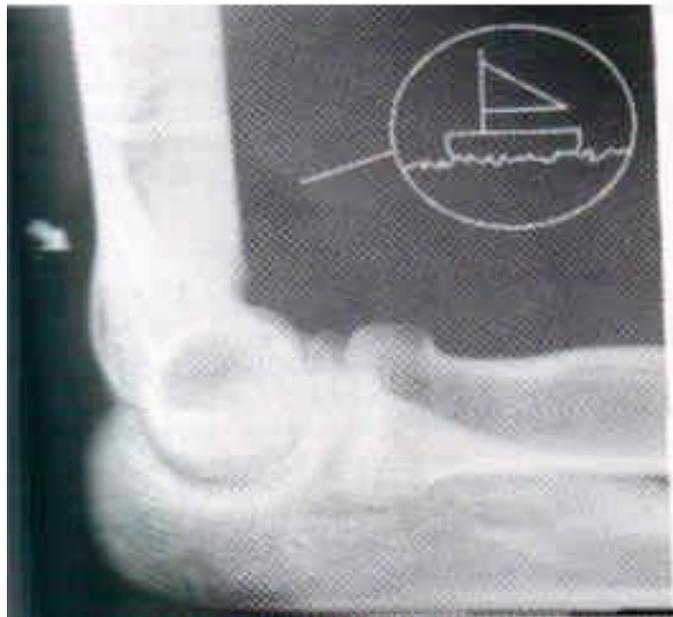

Abnormal Fat Pads

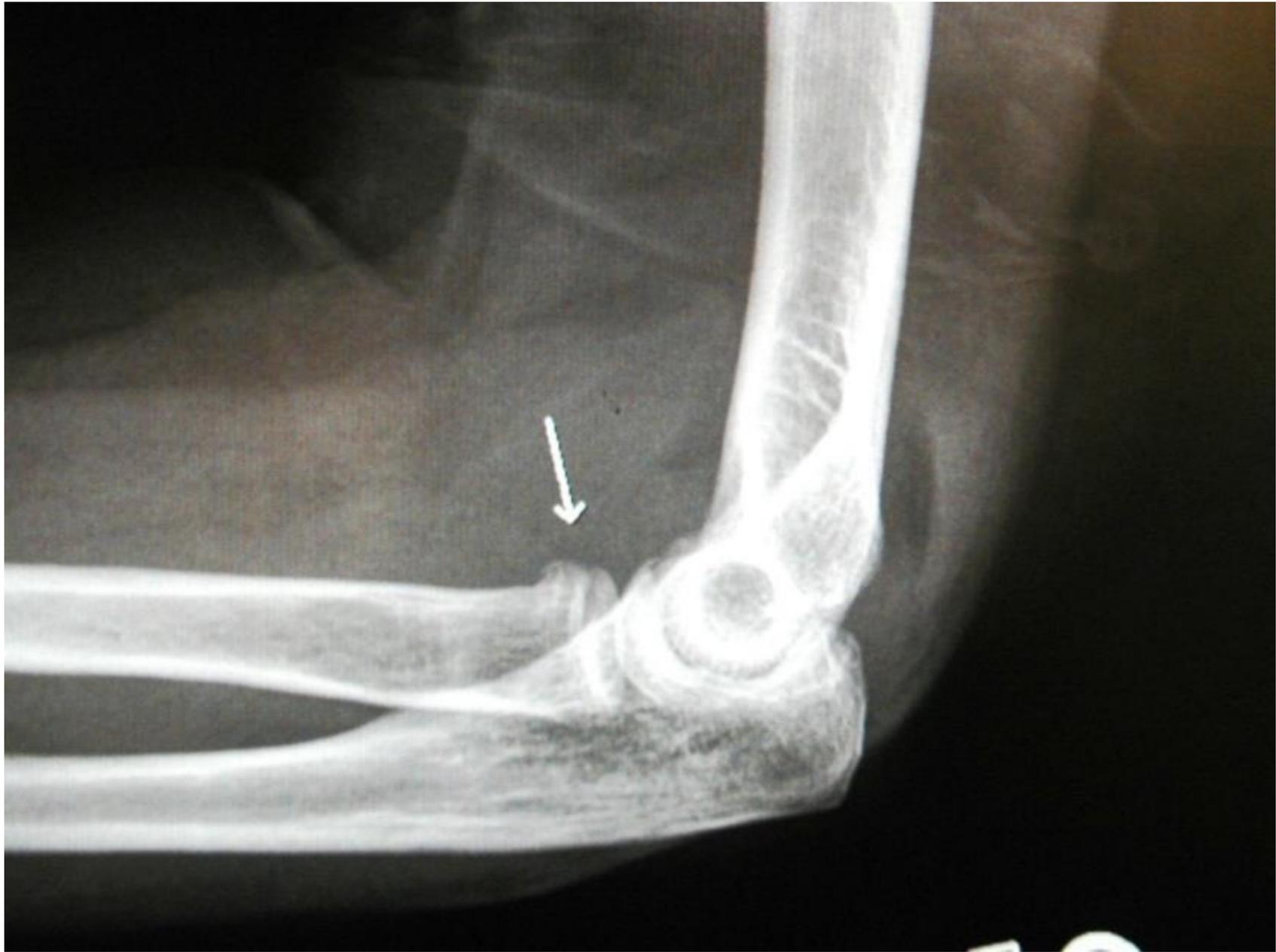

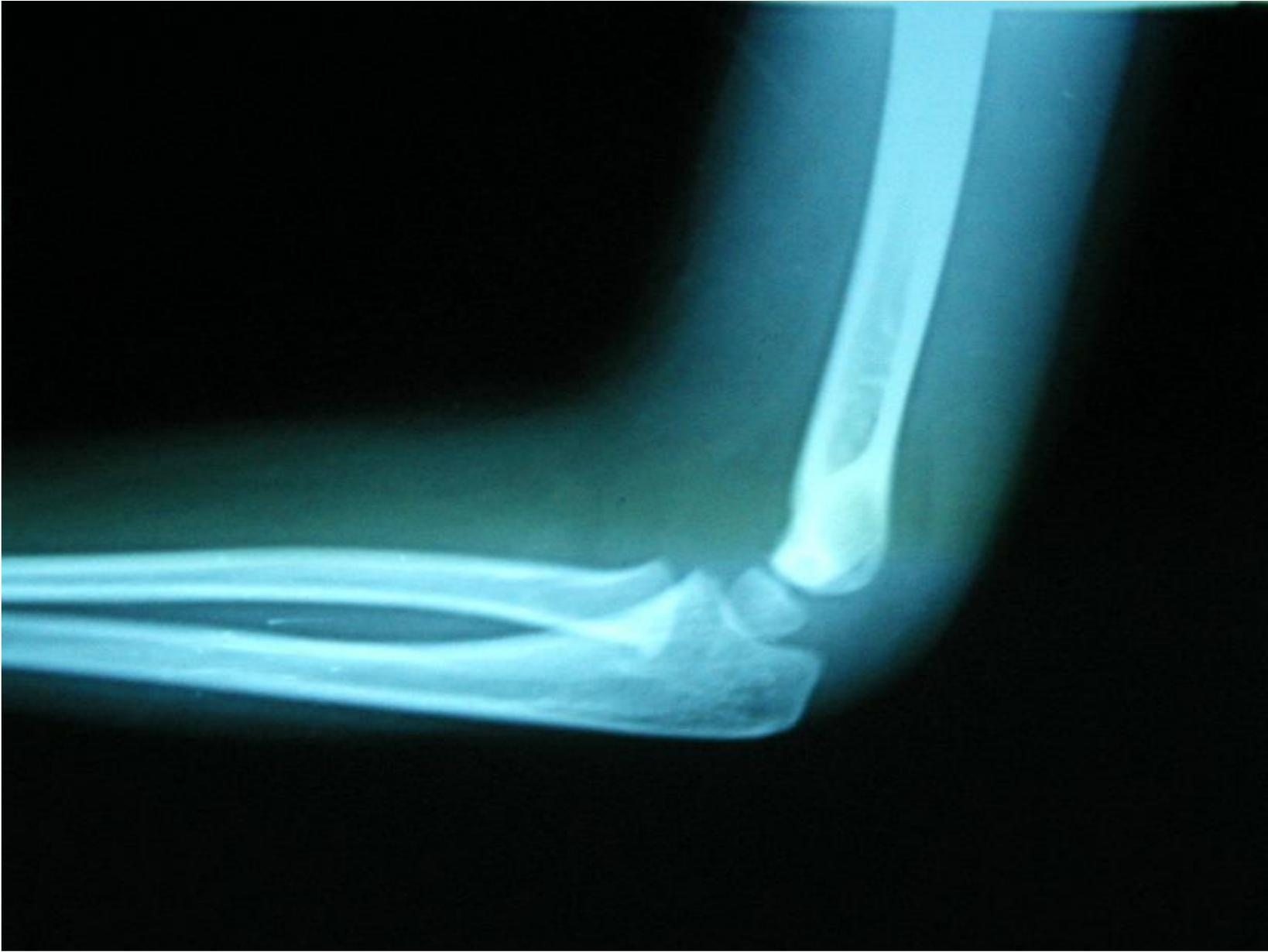

# ELBOWS INJURIES

- Radial head subluxation in children < 4 y/o
  - Suspect if complaining of pain or decreased use
  - X-rays with normal
  - Reduction – manipulate elbow pressing against the radial head and forearm flexion
  - May hear a click post reduction
- Humerus-radius dislocation
  - Evaluate vascular injury



# NURSEMAID ELBOW

- Dislocation of the elbow joint caused by a sudden pull on the extended pronated arm



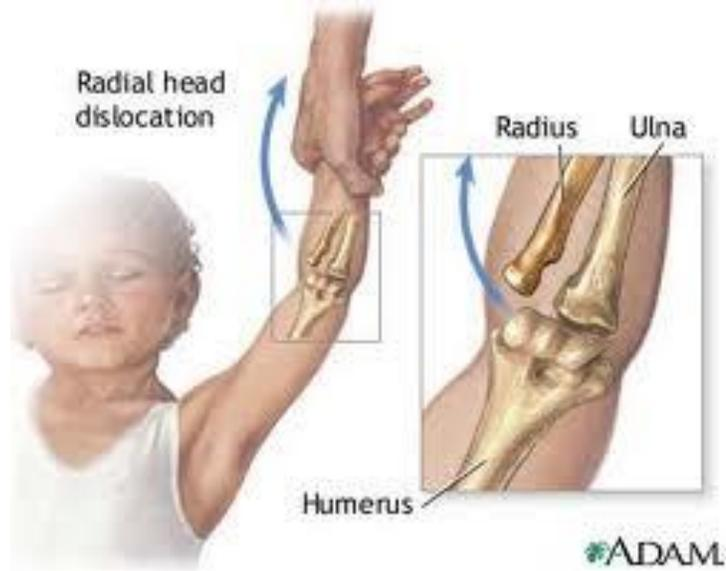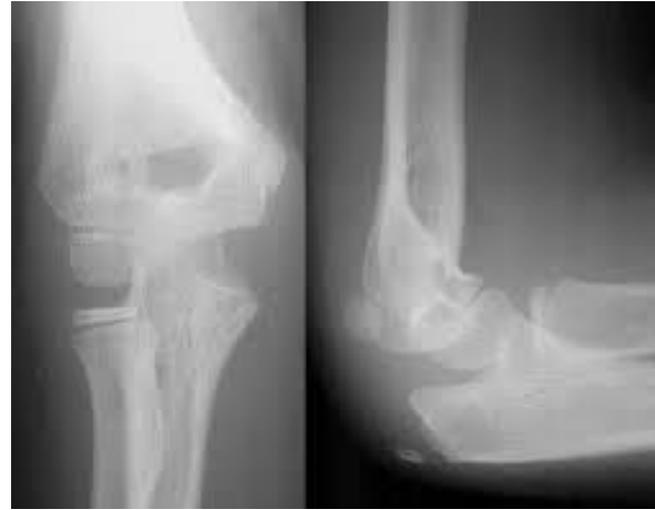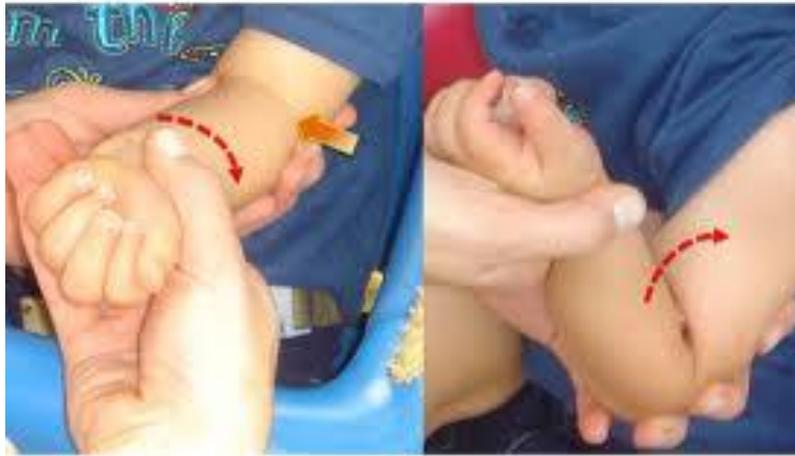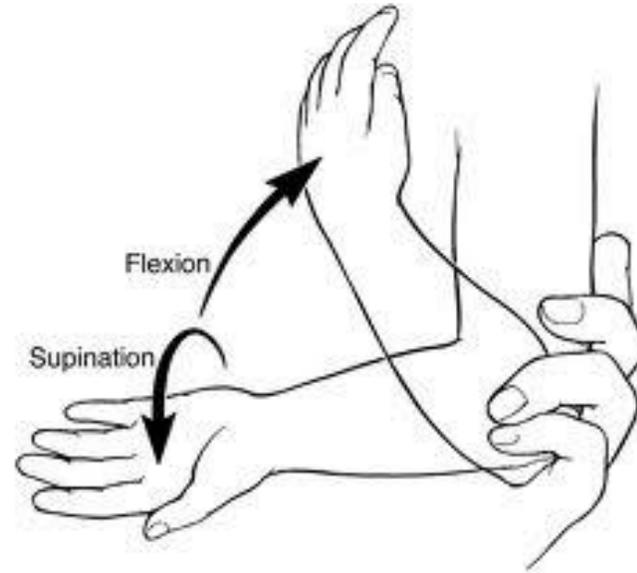

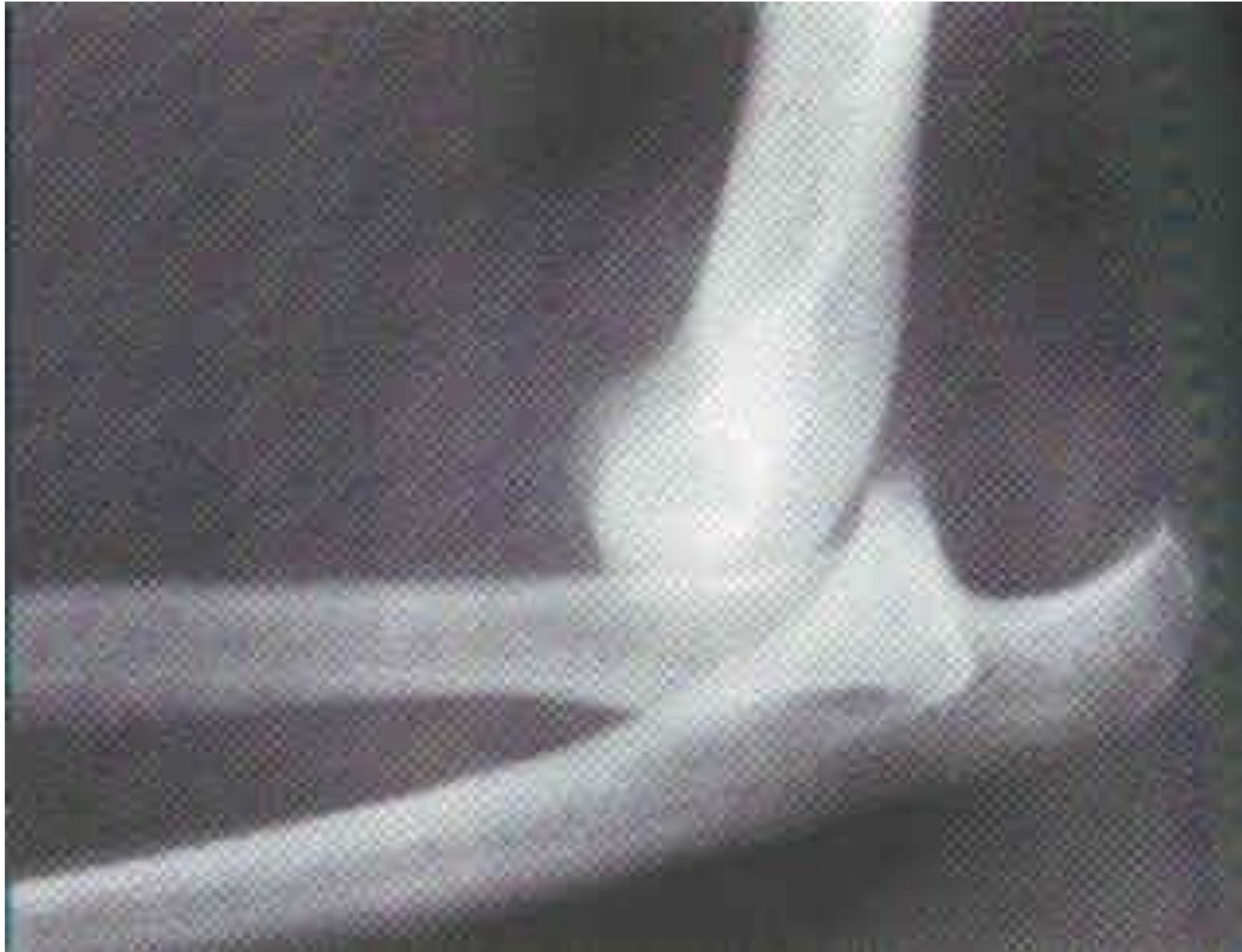

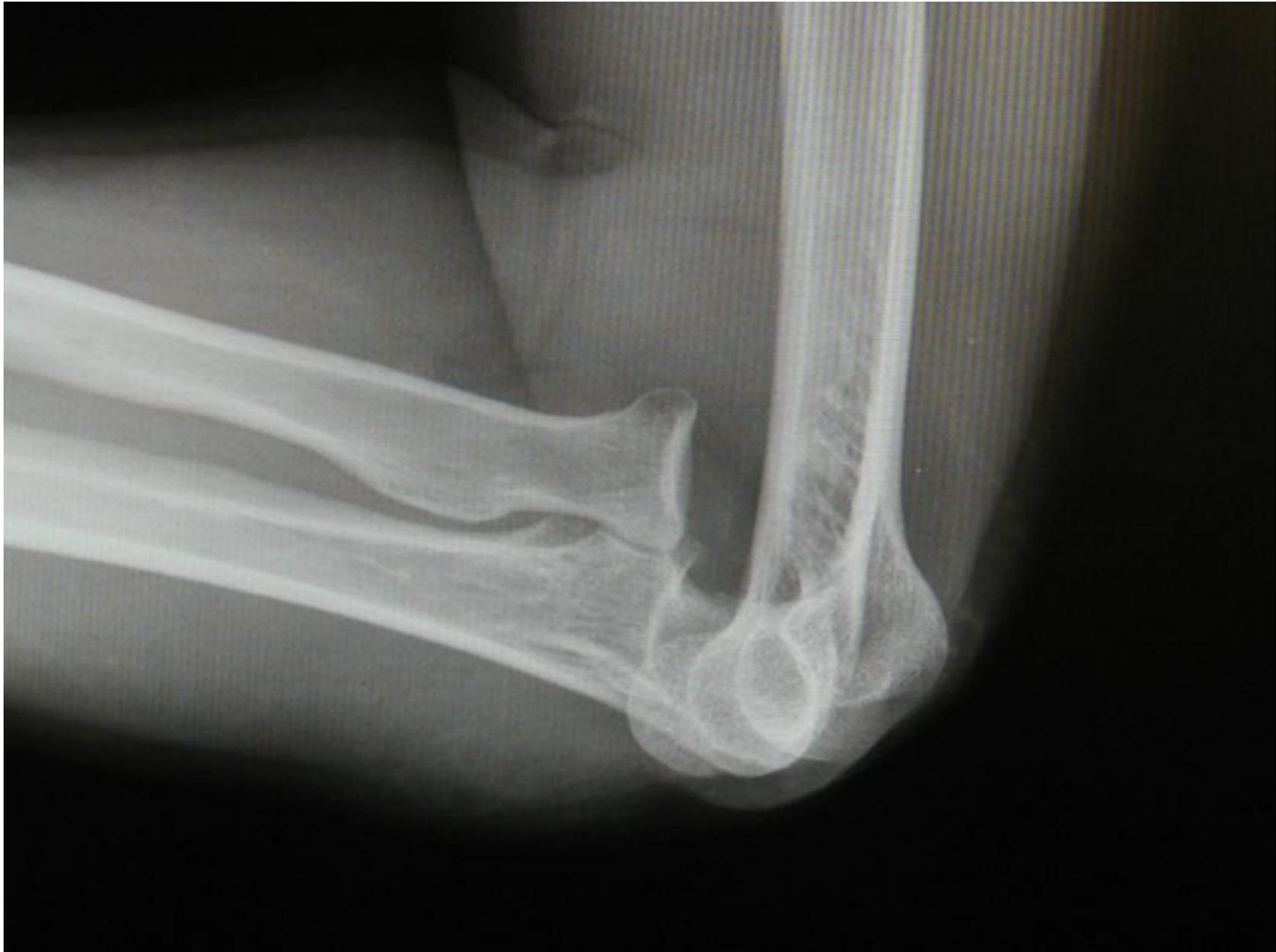



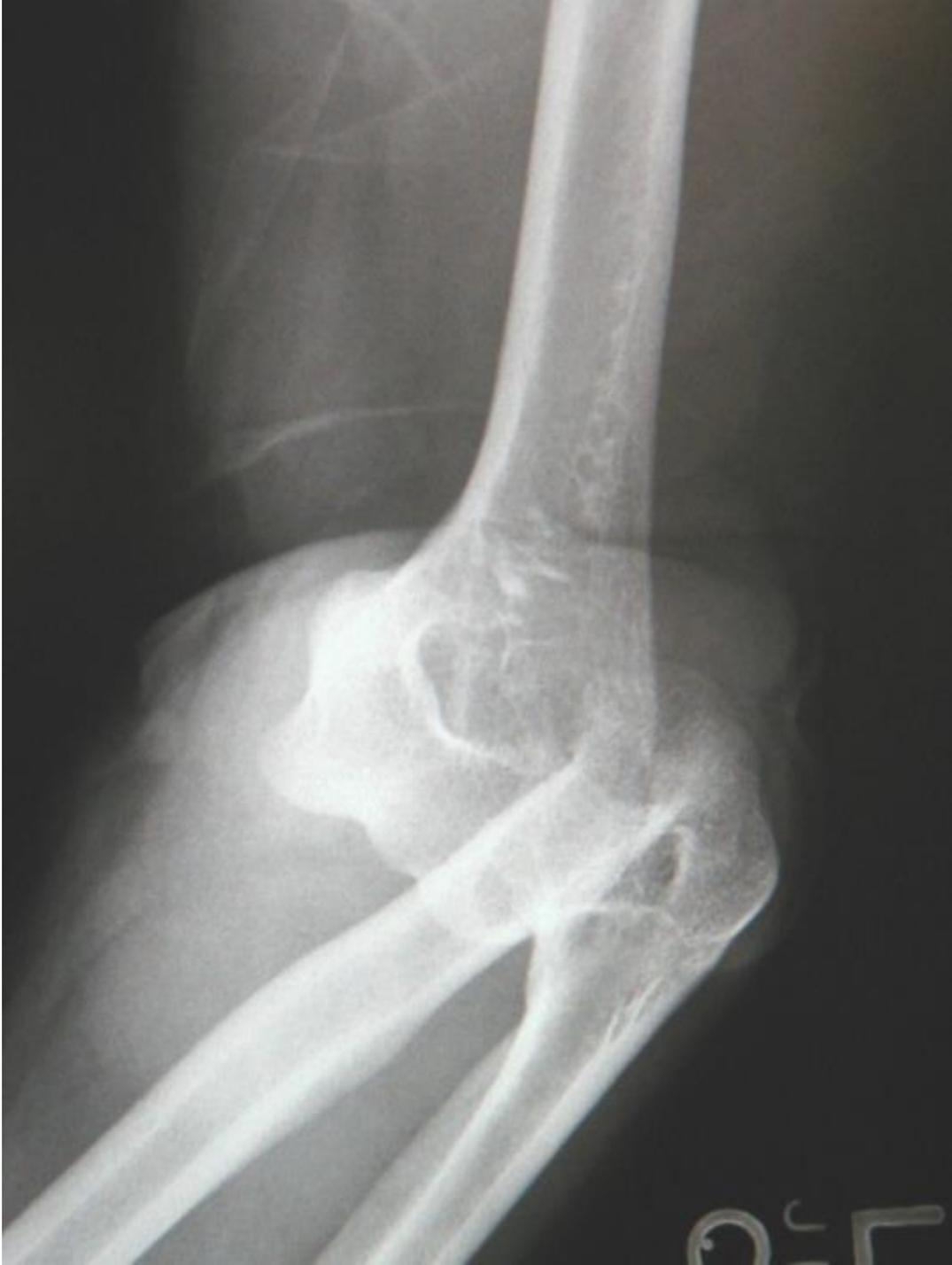

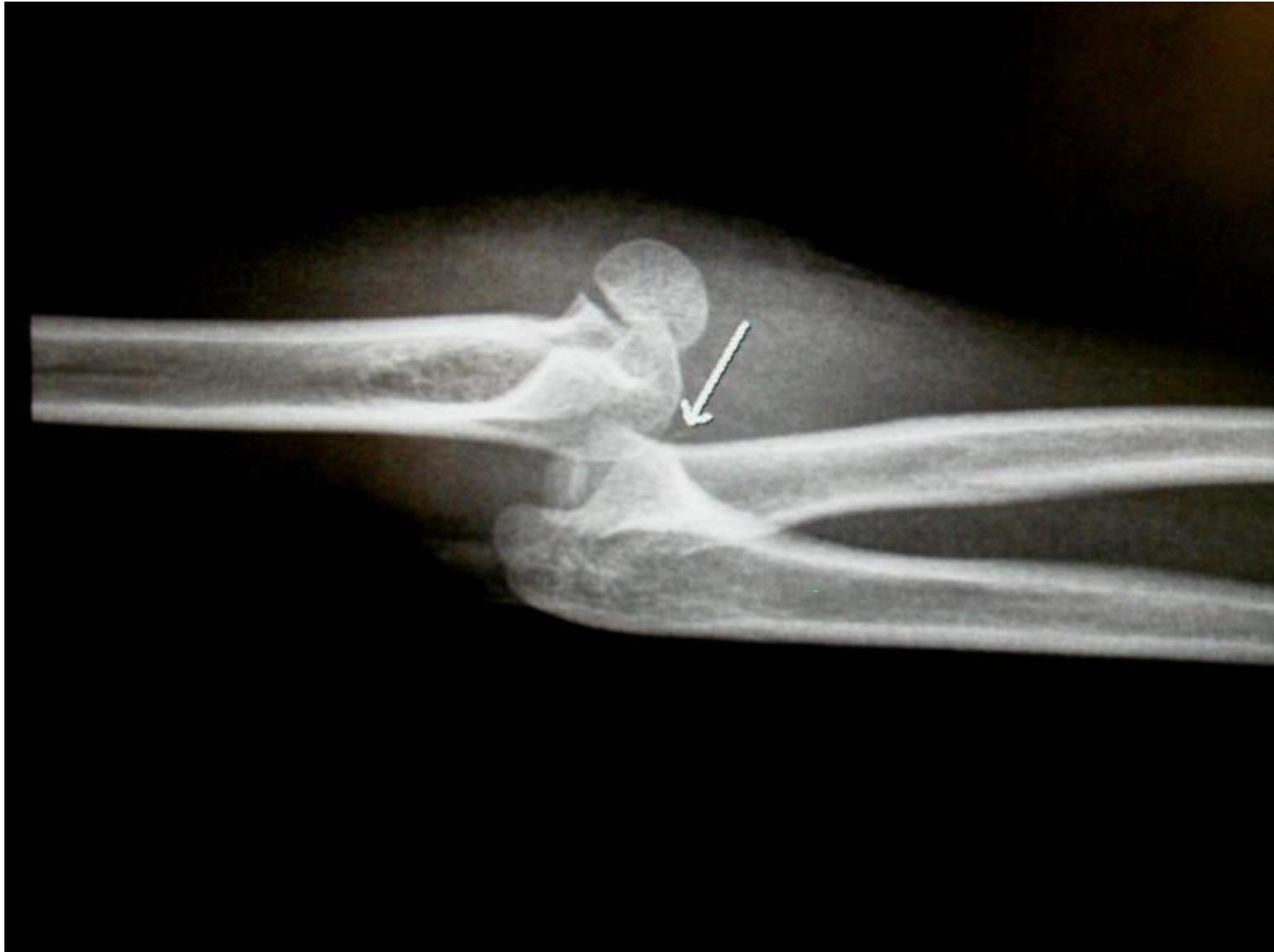

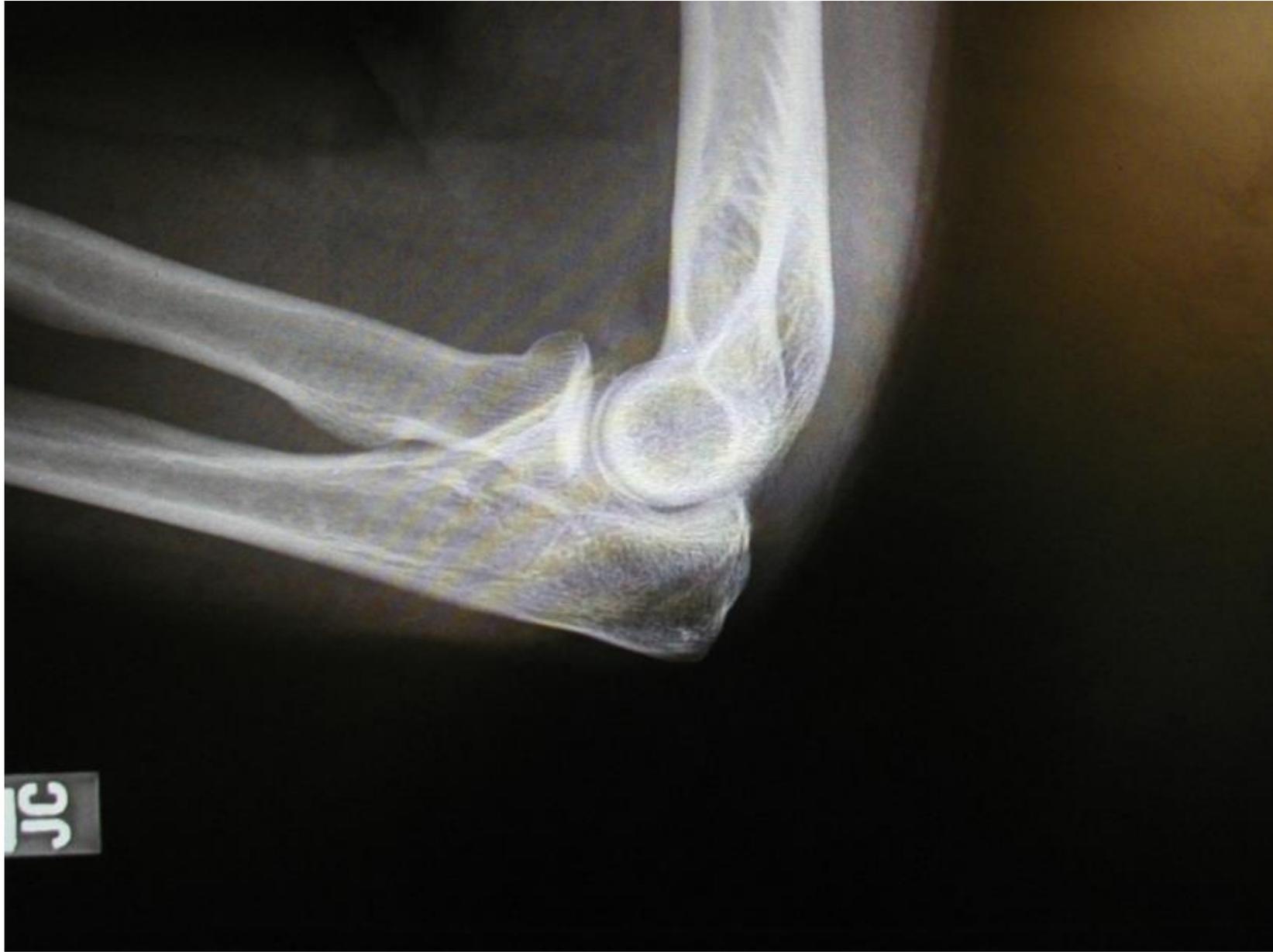

# SHOULDER INJURY

- Rotator cuff injury
  - Decreased abduction strength against resistance with the arm abducted at 20 degree



# SHOULDER INJURY

- Acromiun-clavicular separation
  - First grade – pain, joint swollen; normal X-rays
  - Second grade – X-rays indicate partial separation
  - Third grade – clavicle located above the acromiun
  - Treatment with shoulder immobilizer



# SHOULDER INJURY

- **Clavicle fracture**
  - Closed; shoulder immobilizer
  - ORIF in some cases
- **Scapular fracture**
  - Associated to chest trauma
  - Fracture alone to be treated with immobilizer
  - ORIF if displacement



# SHOULDER DISLOCATIONS

- Y view
- Reduction with traction and counter-traction



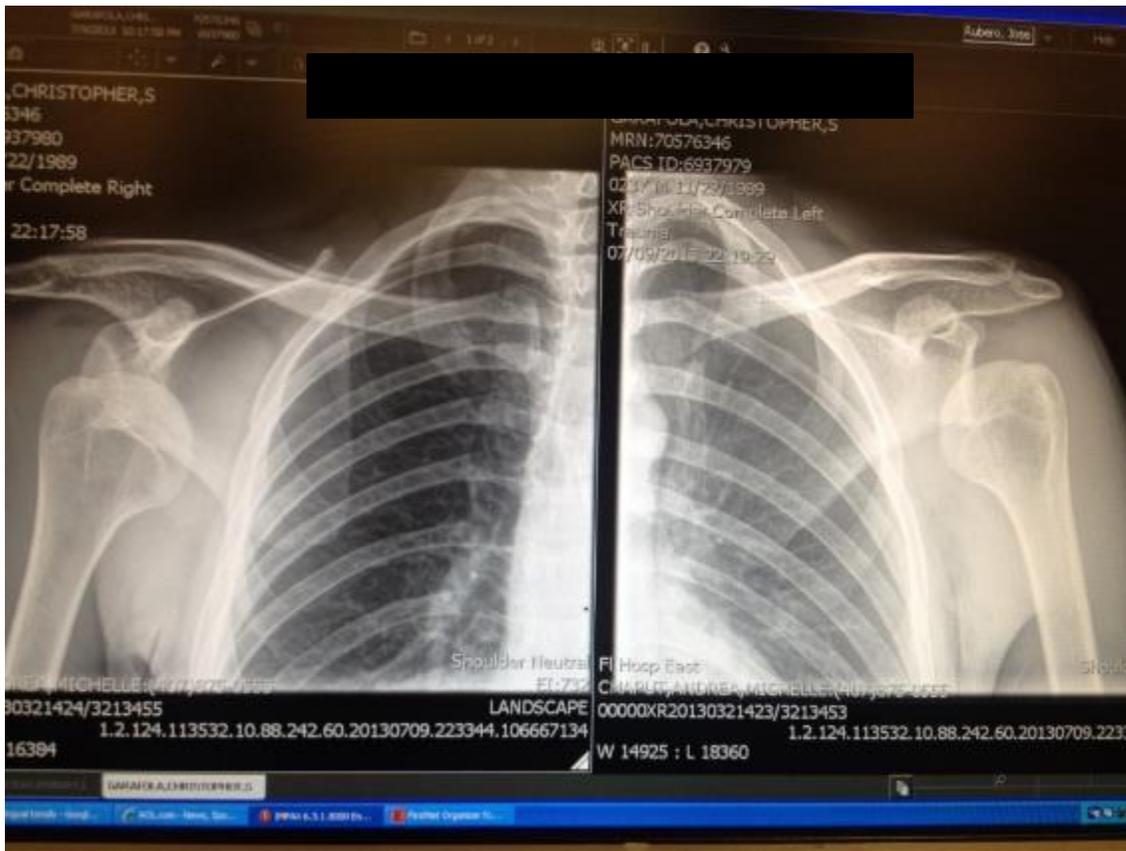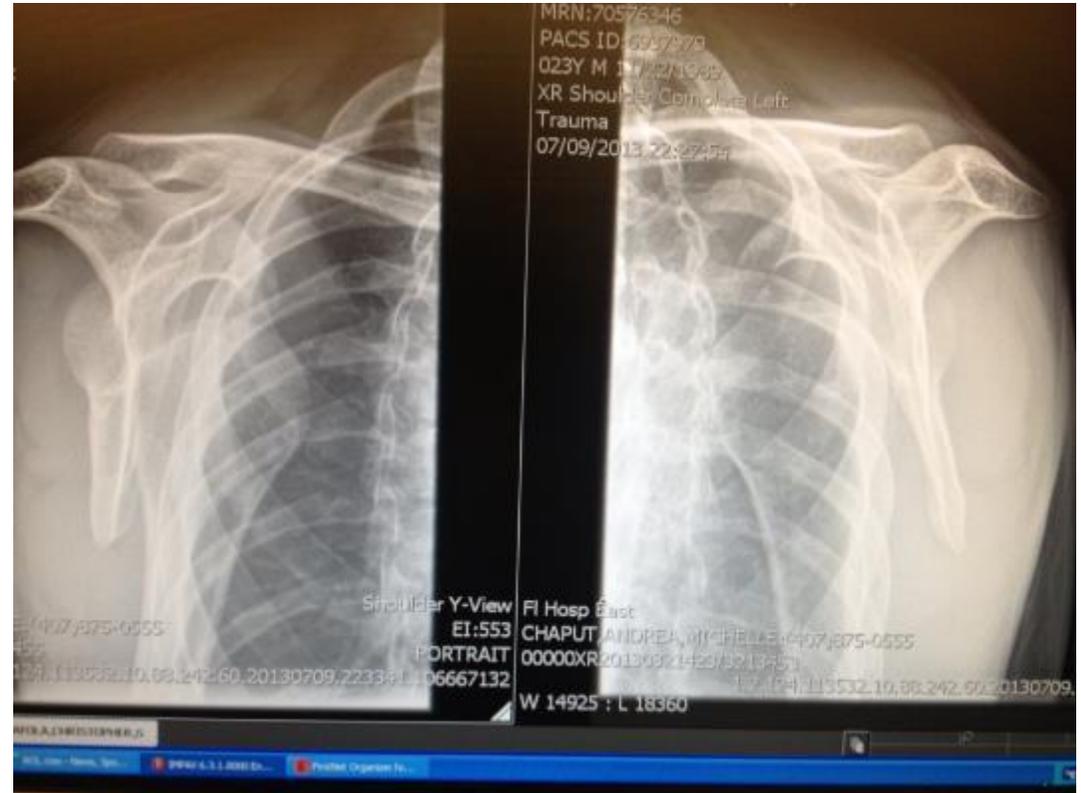



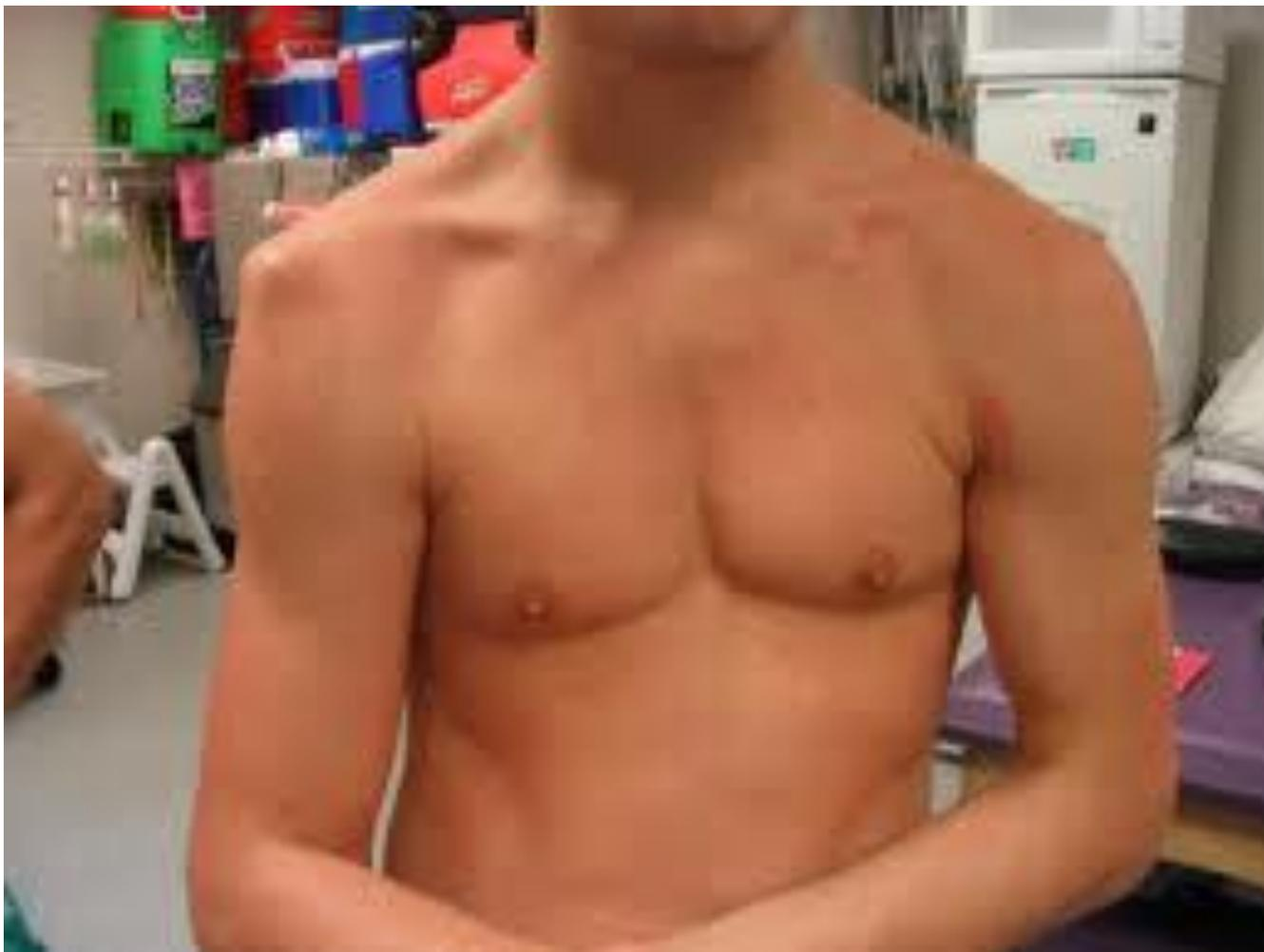

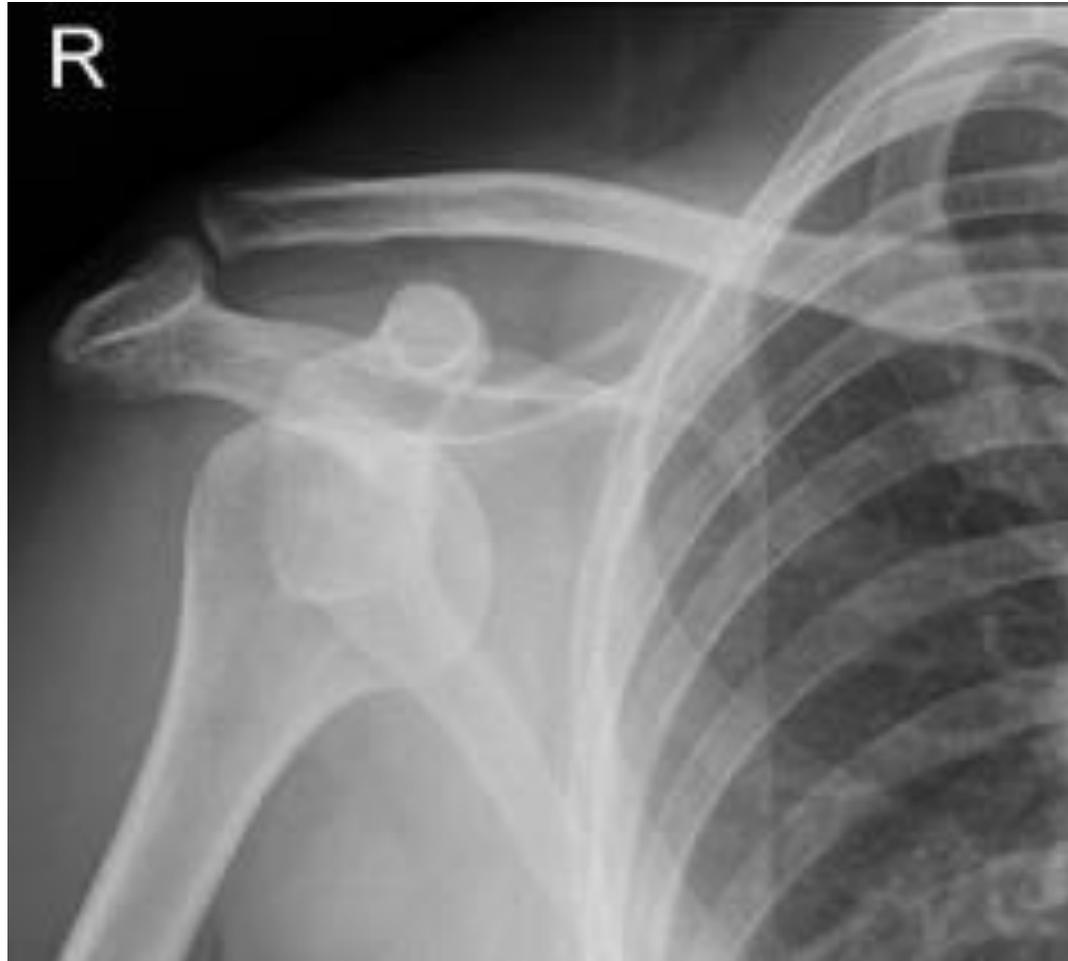

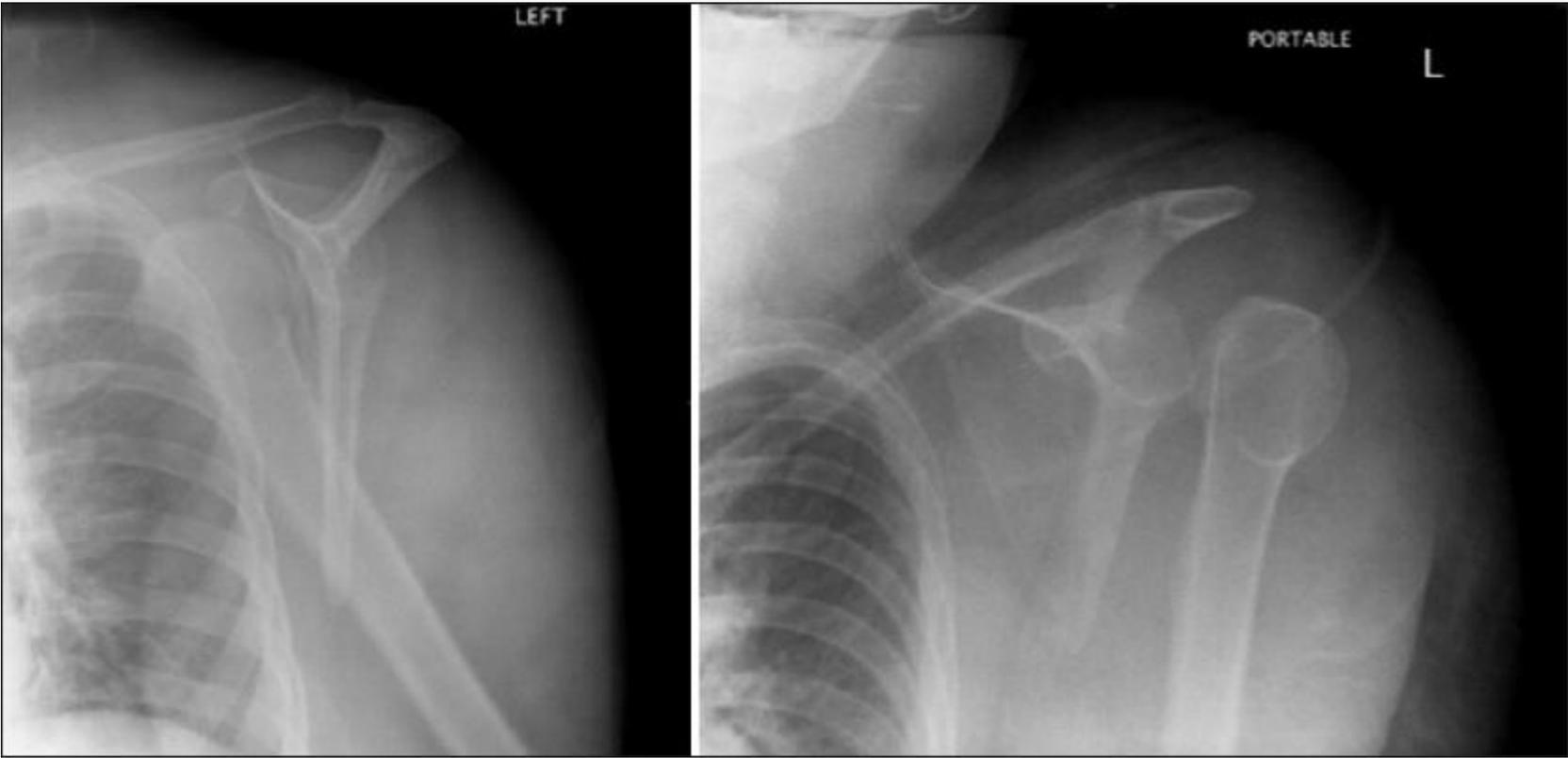

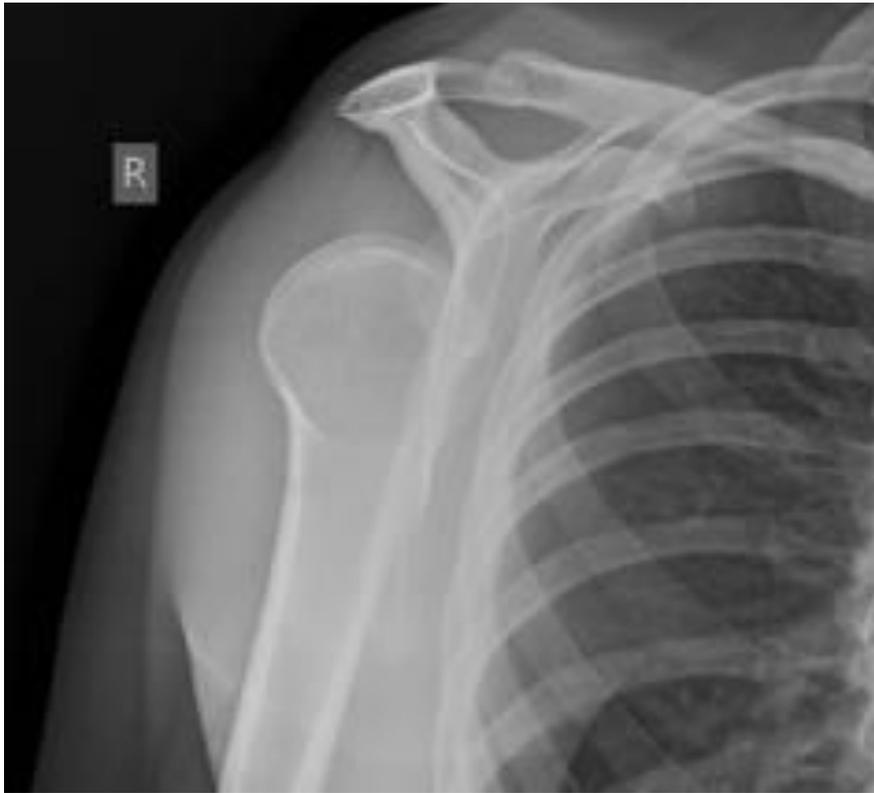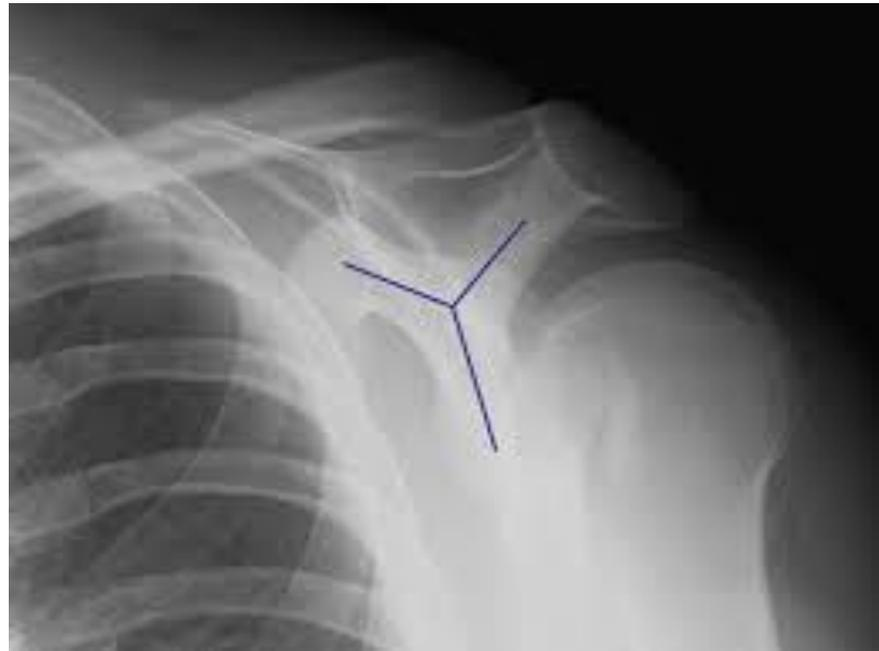

# HILL-SACH FX

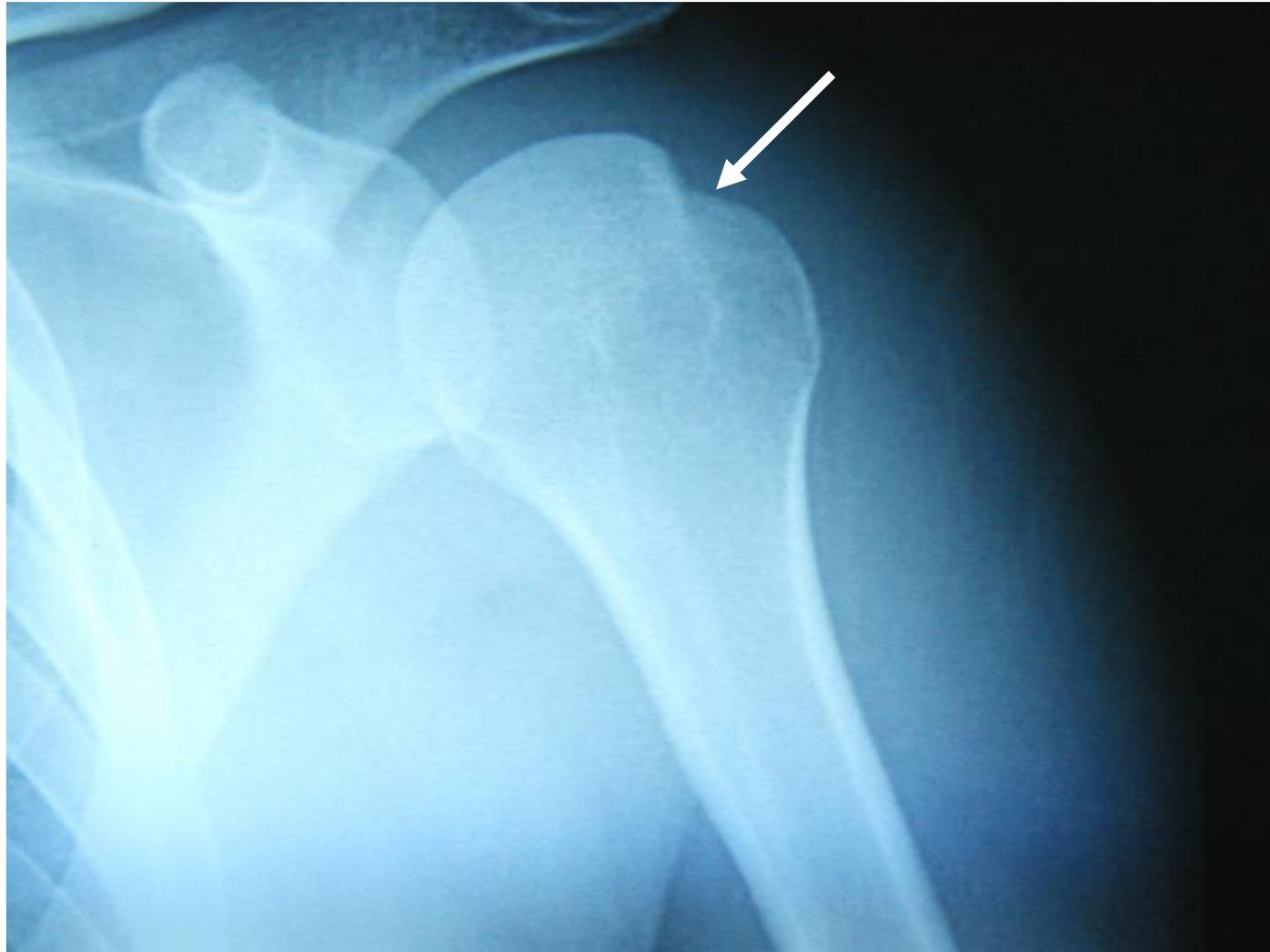

# HIP INJURIES

- X-rays
- Able to walk does not indicate no injury
- Classification
  - Subcapital
  - Femoral neck
  - Interthrocanter
  - Subthrocanter
  - Throcanter avulsion



Stable

A

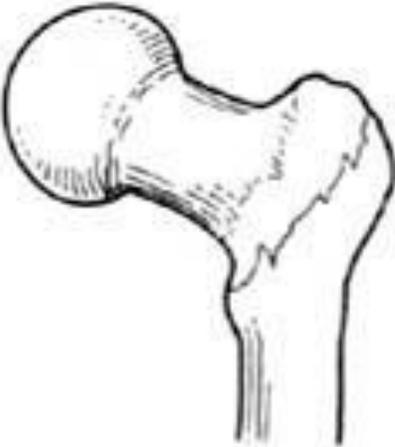

B

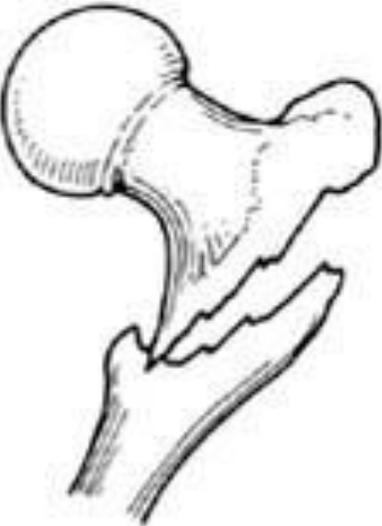

Unstable

C

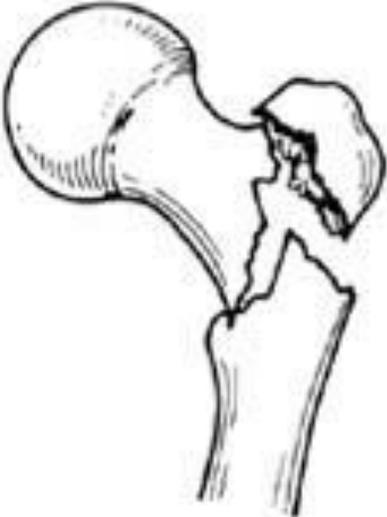

D

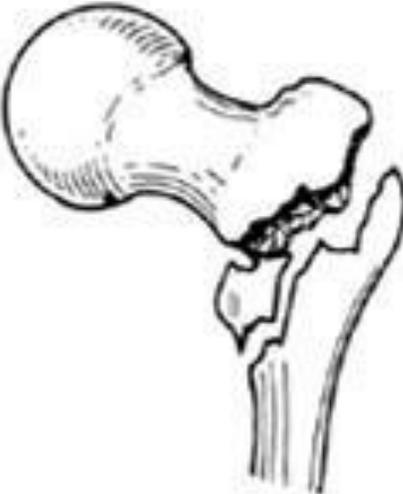

E

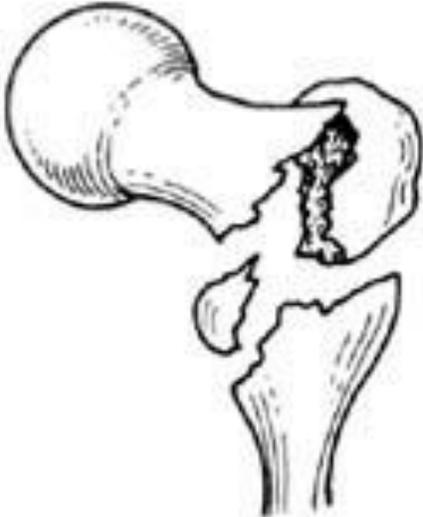

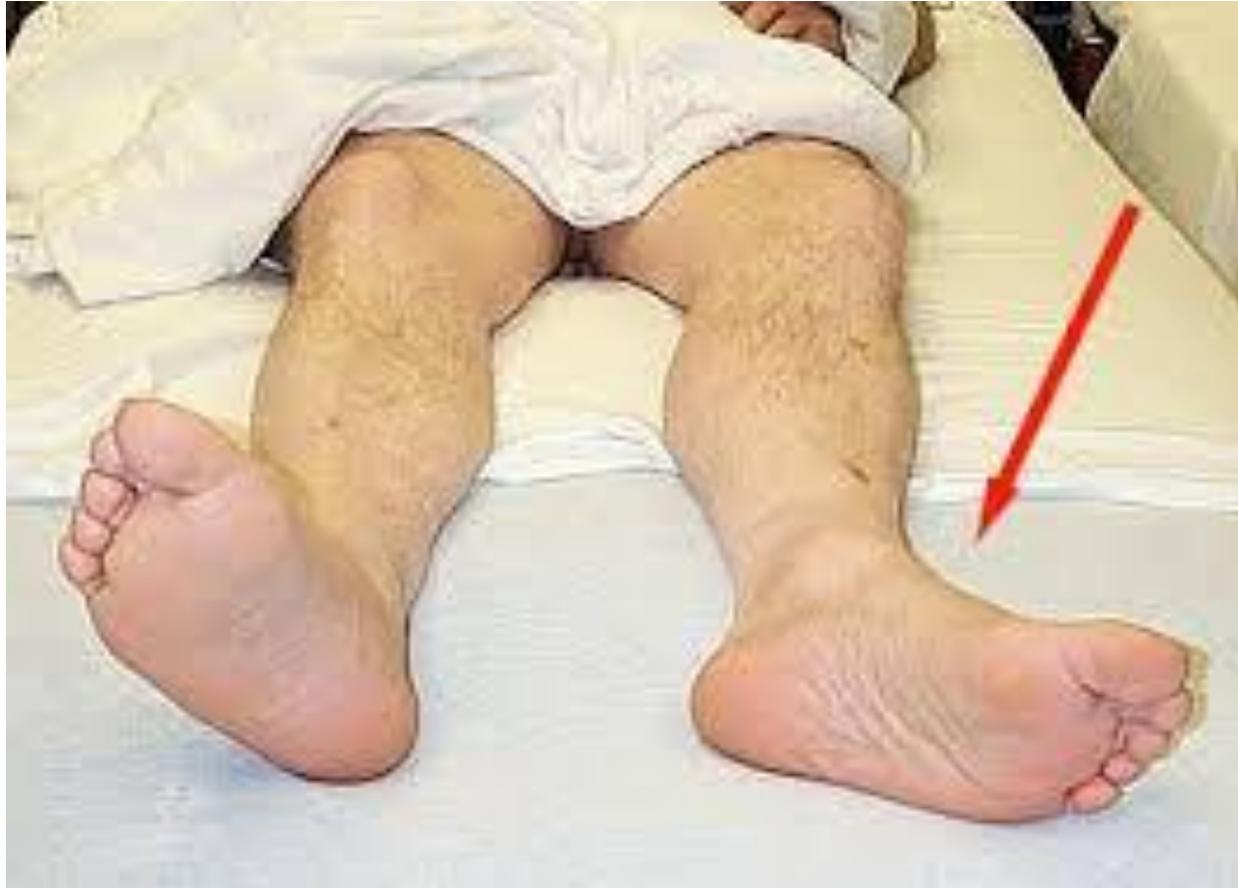



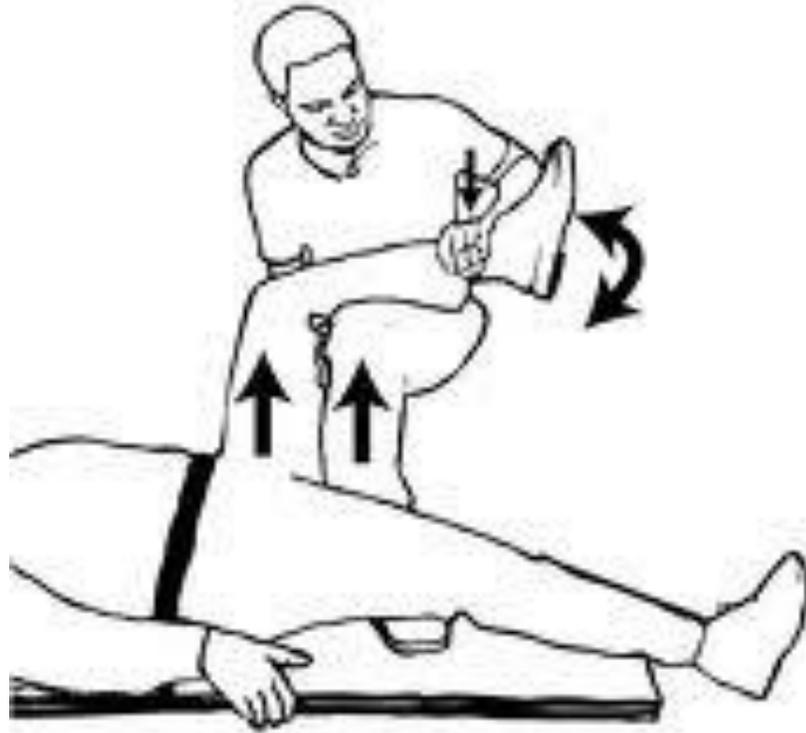

Captain Morgan®



# KNEE INJURIES

- Examination
  - Evaluate neurovascular status
  - Evaluate for swelling, pain
  - Extension and flexion abilities
  - Evaluate ligaments with knee at 15 degree in flexion
  - Unable to extent:
    - Quadriceps rupture
    - Transverse patellar fracture and displacement
    - Patellar ligament rupture
    - Meniscus rupture



# KNEE INJURIES

- Patellar dislocation
  - Reduce it by complete extension of the knee and lateral pressure
- Knee dislocation (tibia-femoral)
  - Emergency
  - Unstable knee
  - Neurovascular evaluation
  - Splint
  - Angiography



# KNEE INJURY

- Tibial plateau fracture
- Knee sprain
  - Immobilization



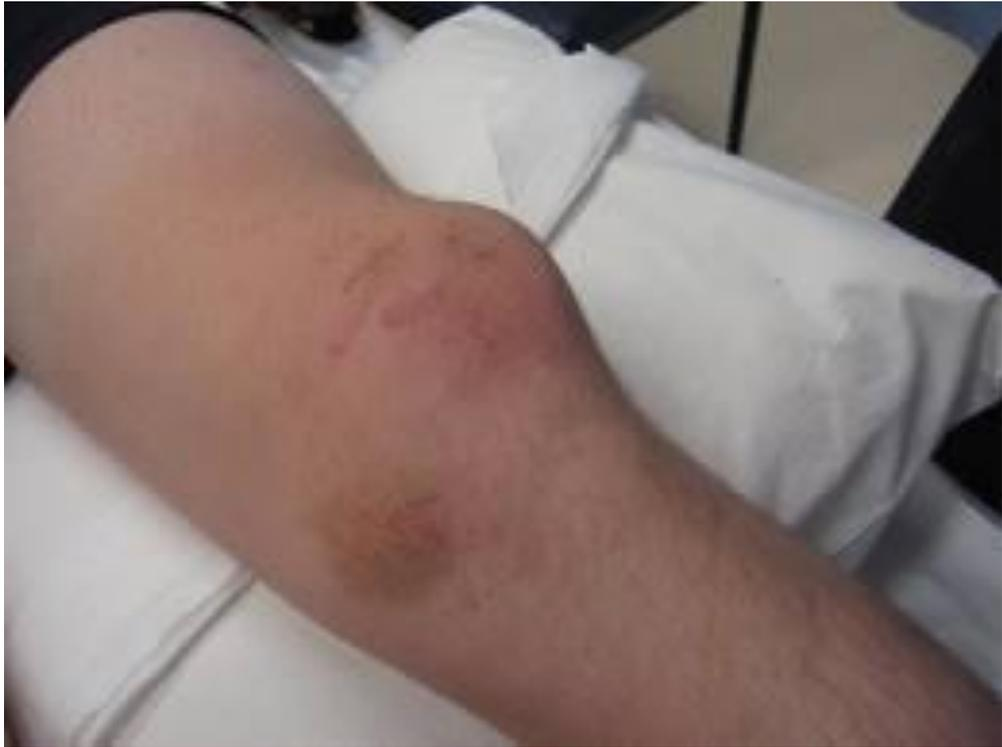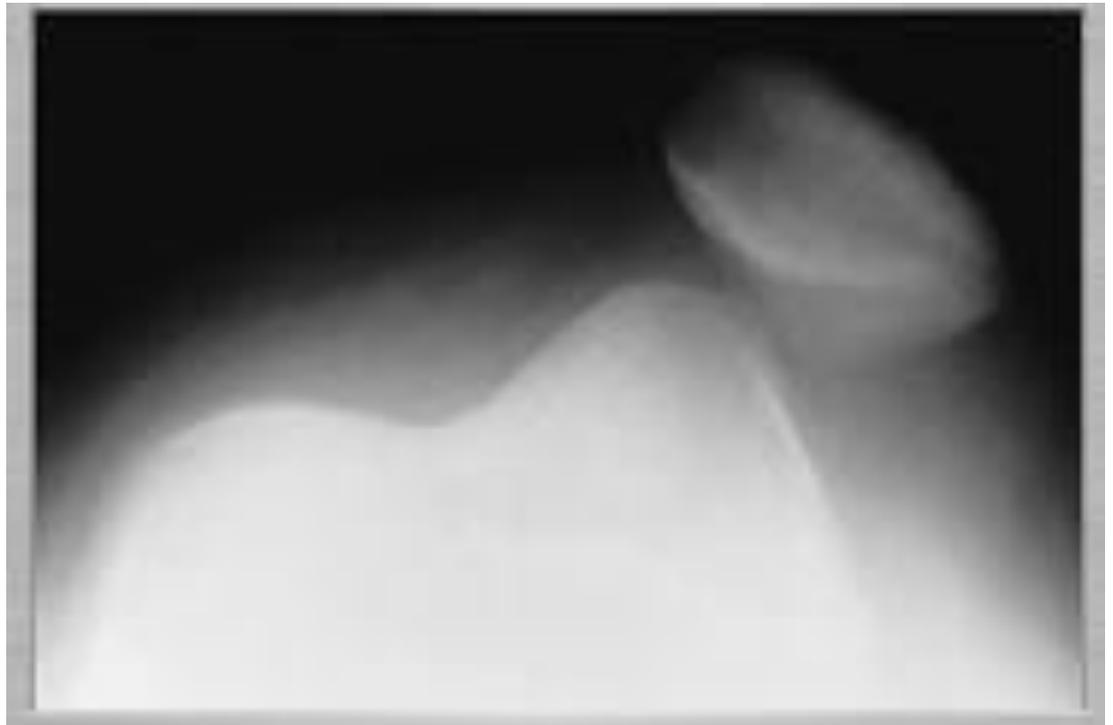

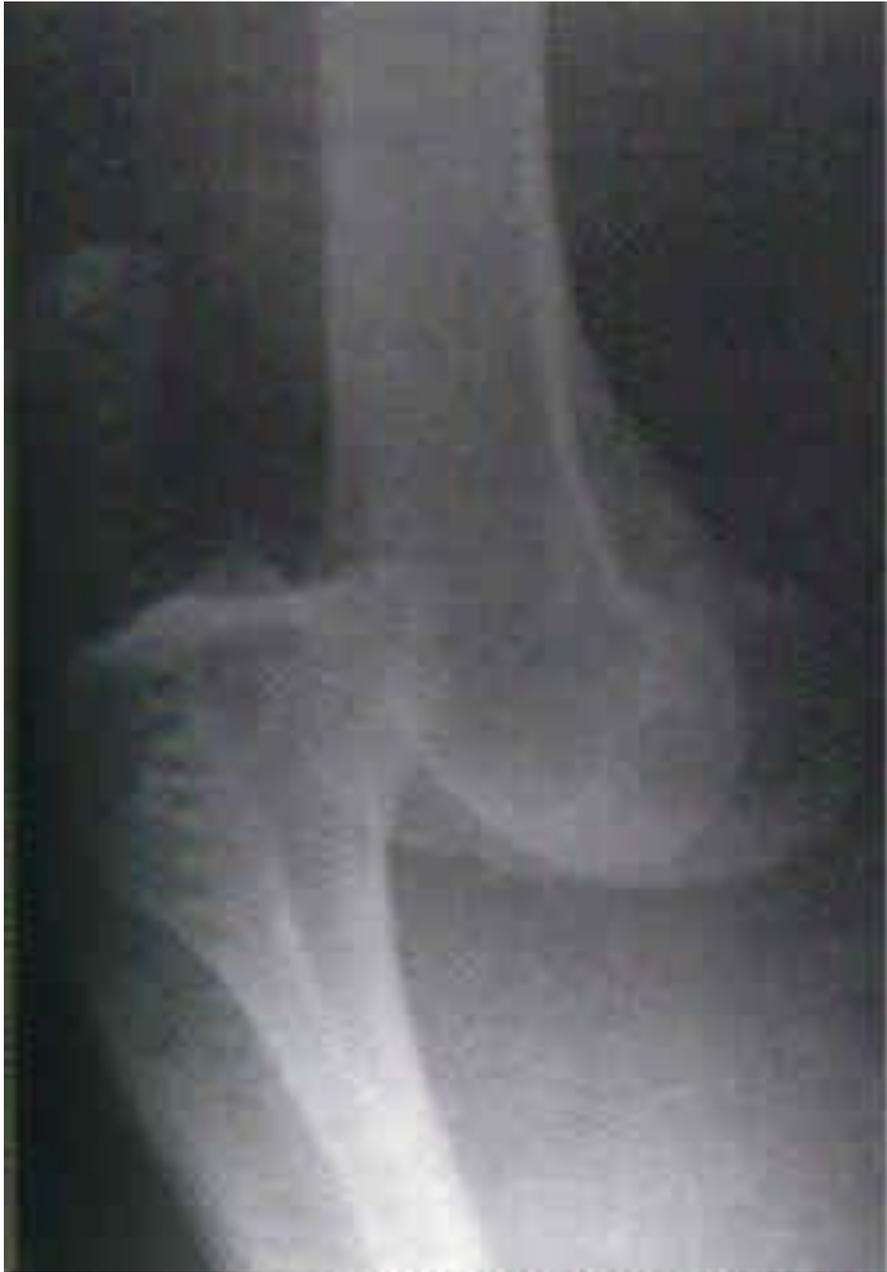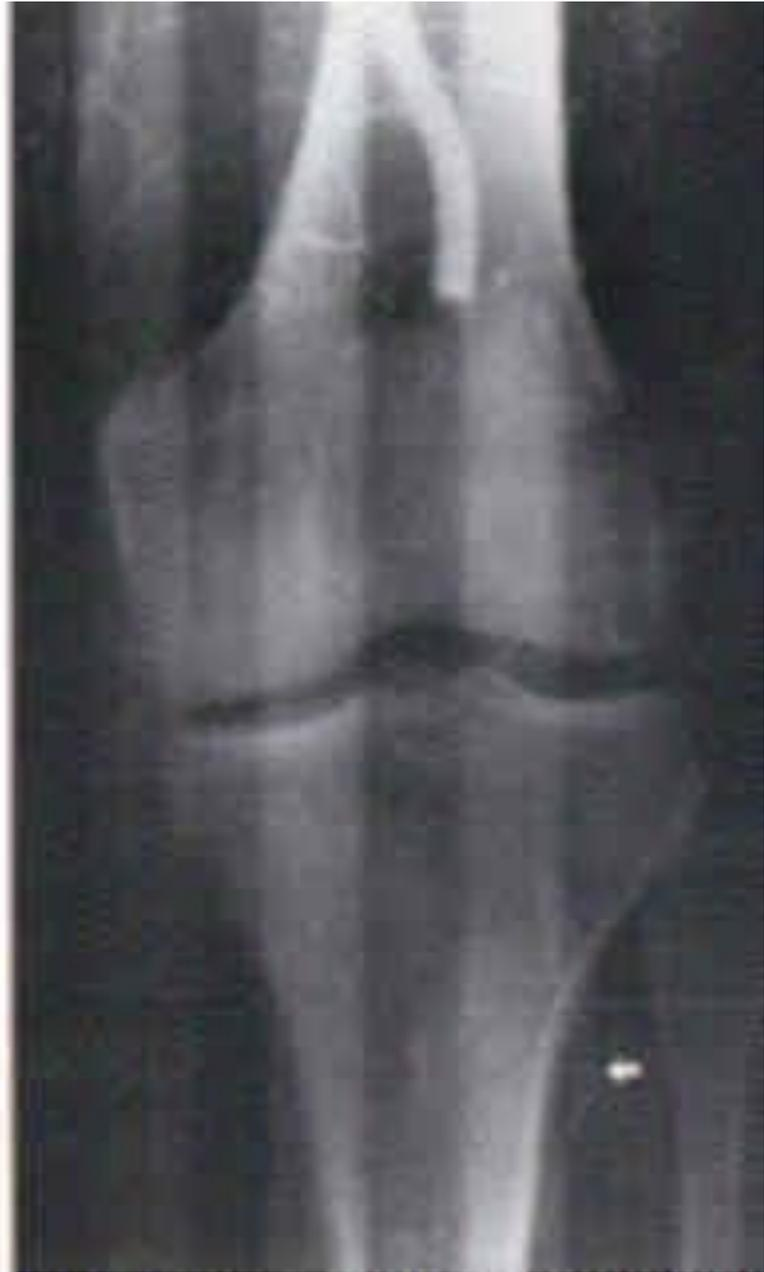

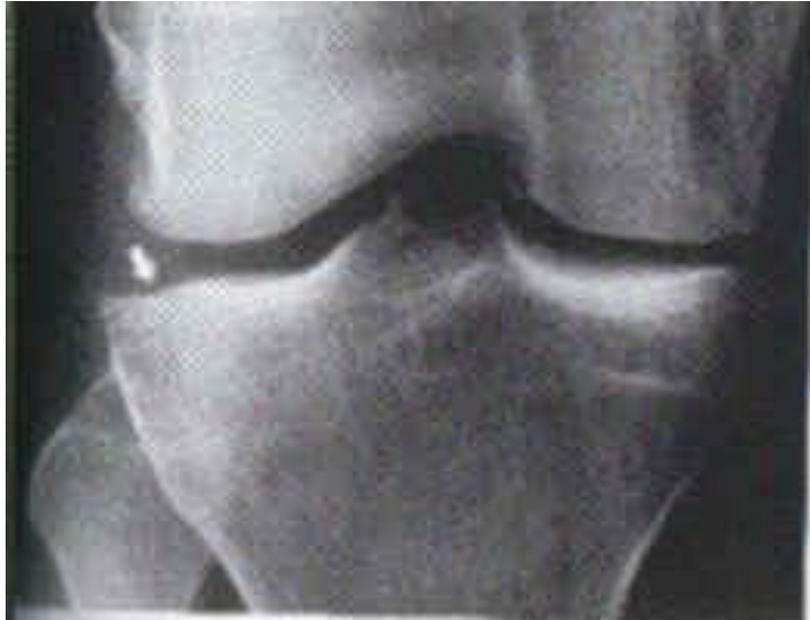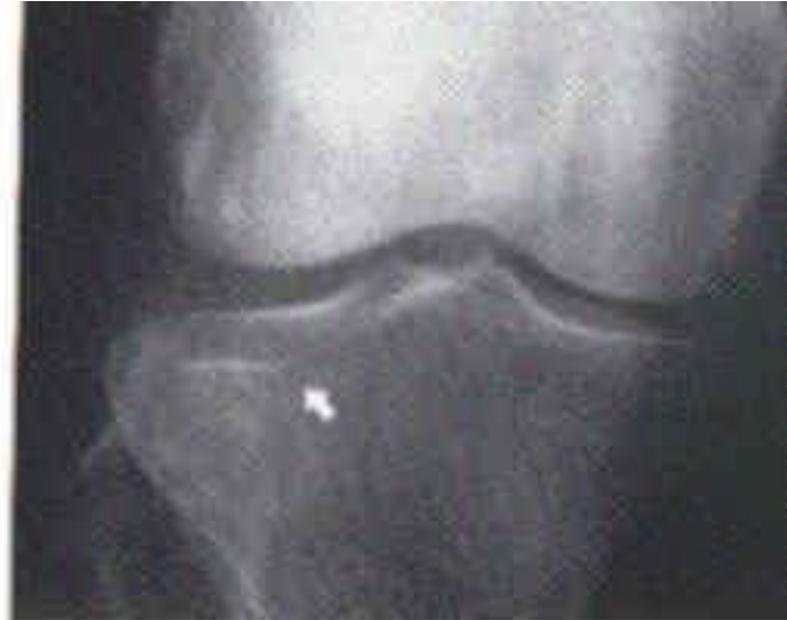

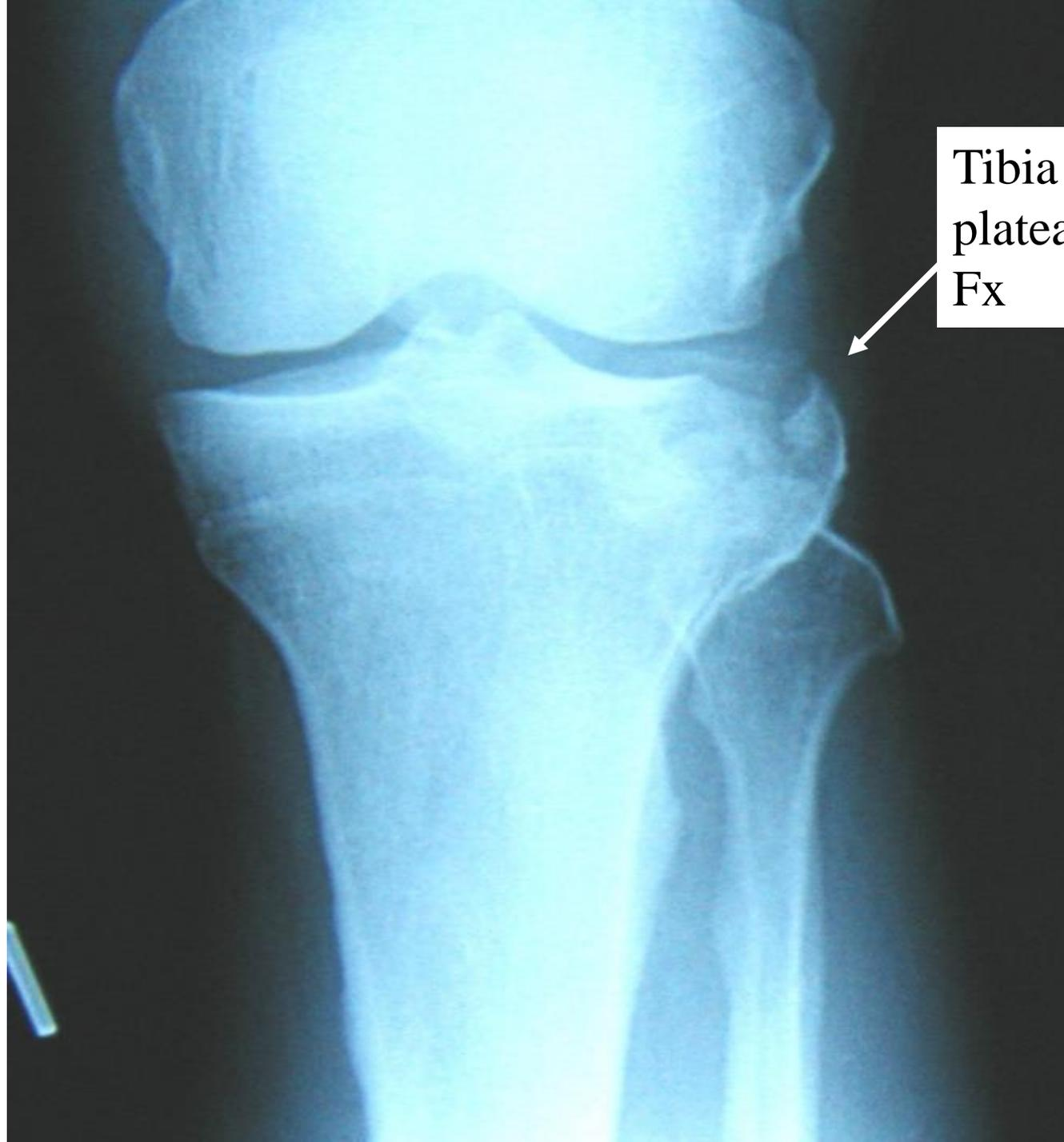

Tibia  
plateau  
Fx





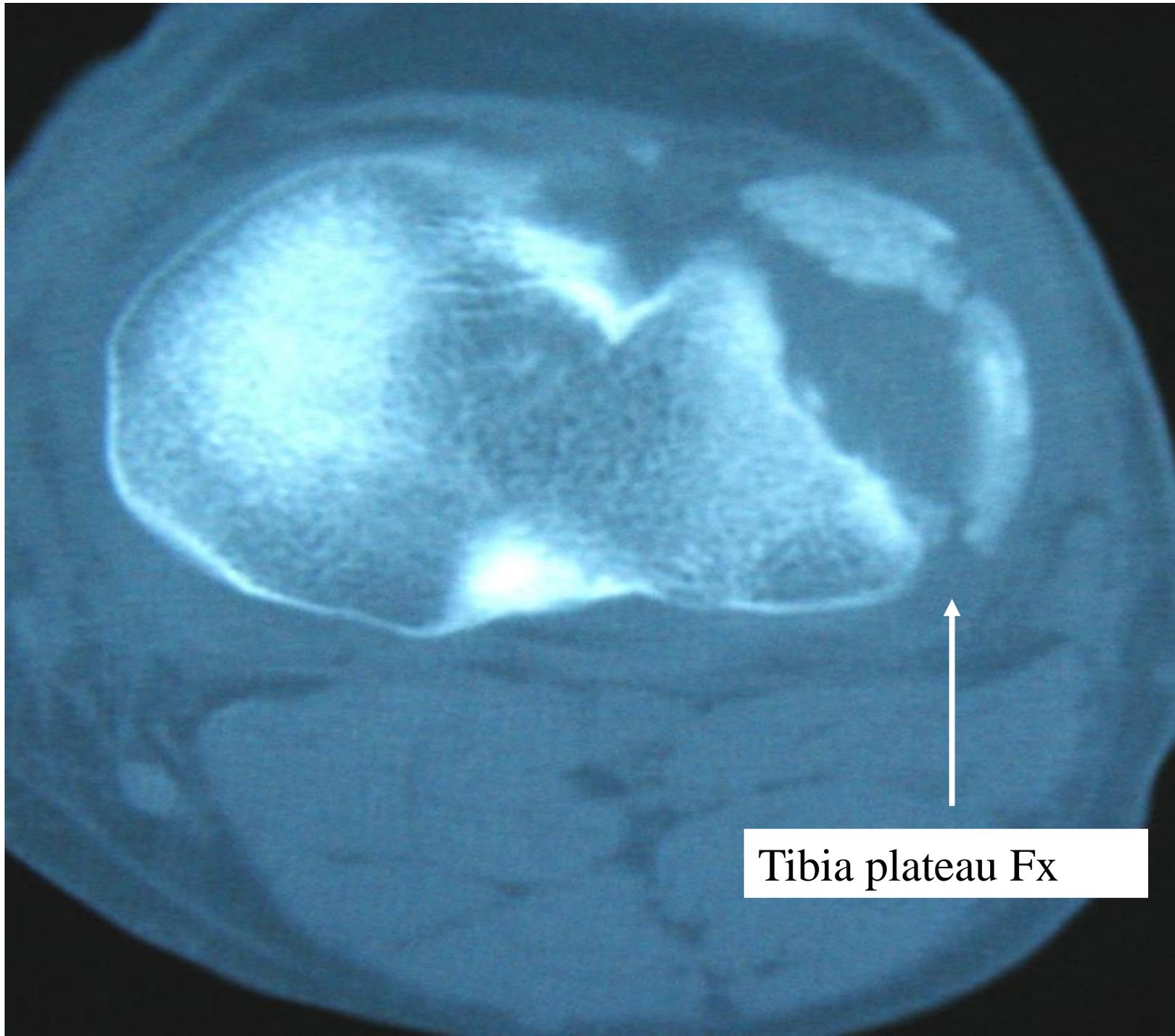

Tibia plateau Fx

# ANKLE INJURY

- In children <12 y/o, pain above the malleolus may represent Salter I fracture
  - Normal X-rays
- Ankle sprain



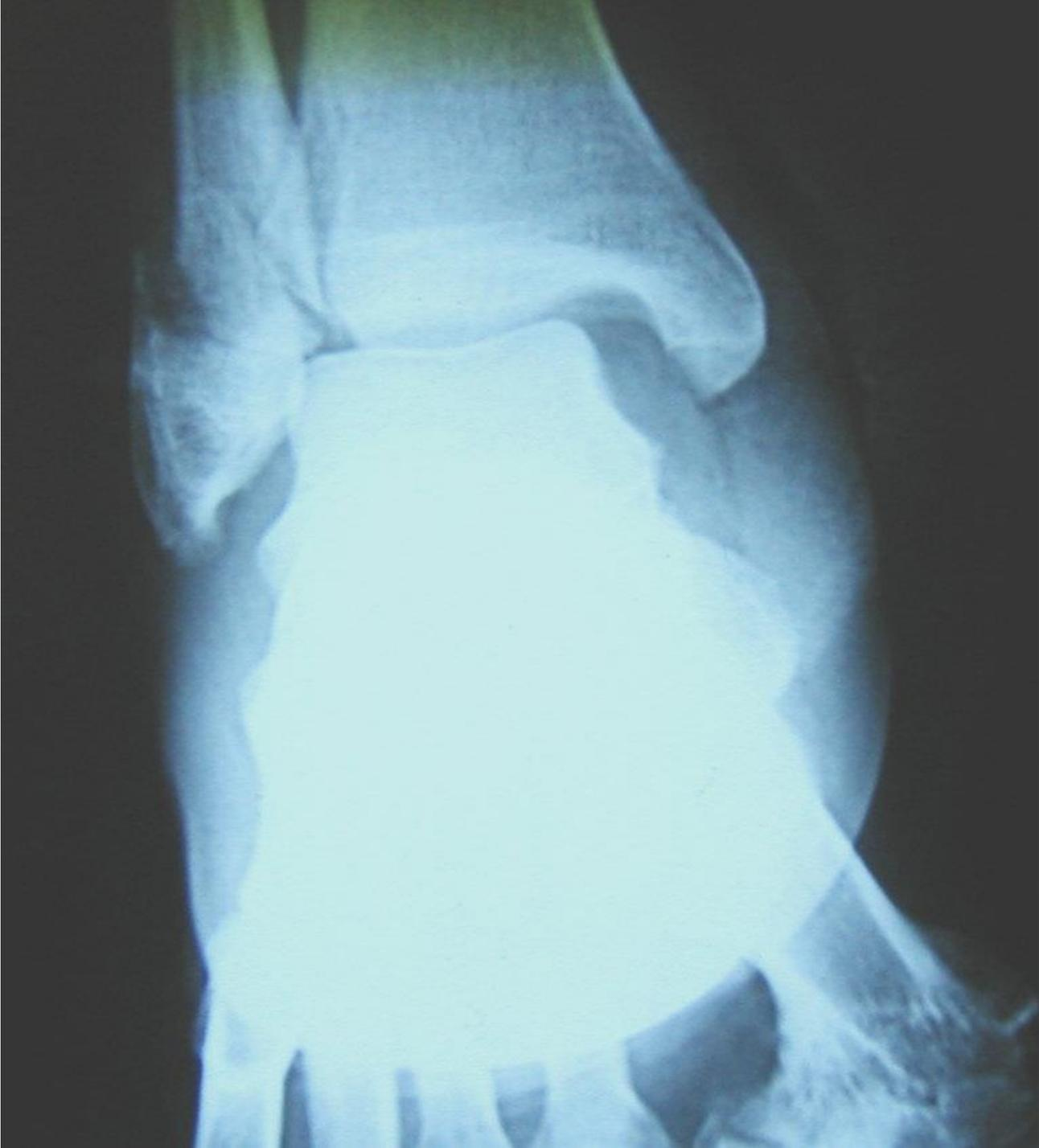

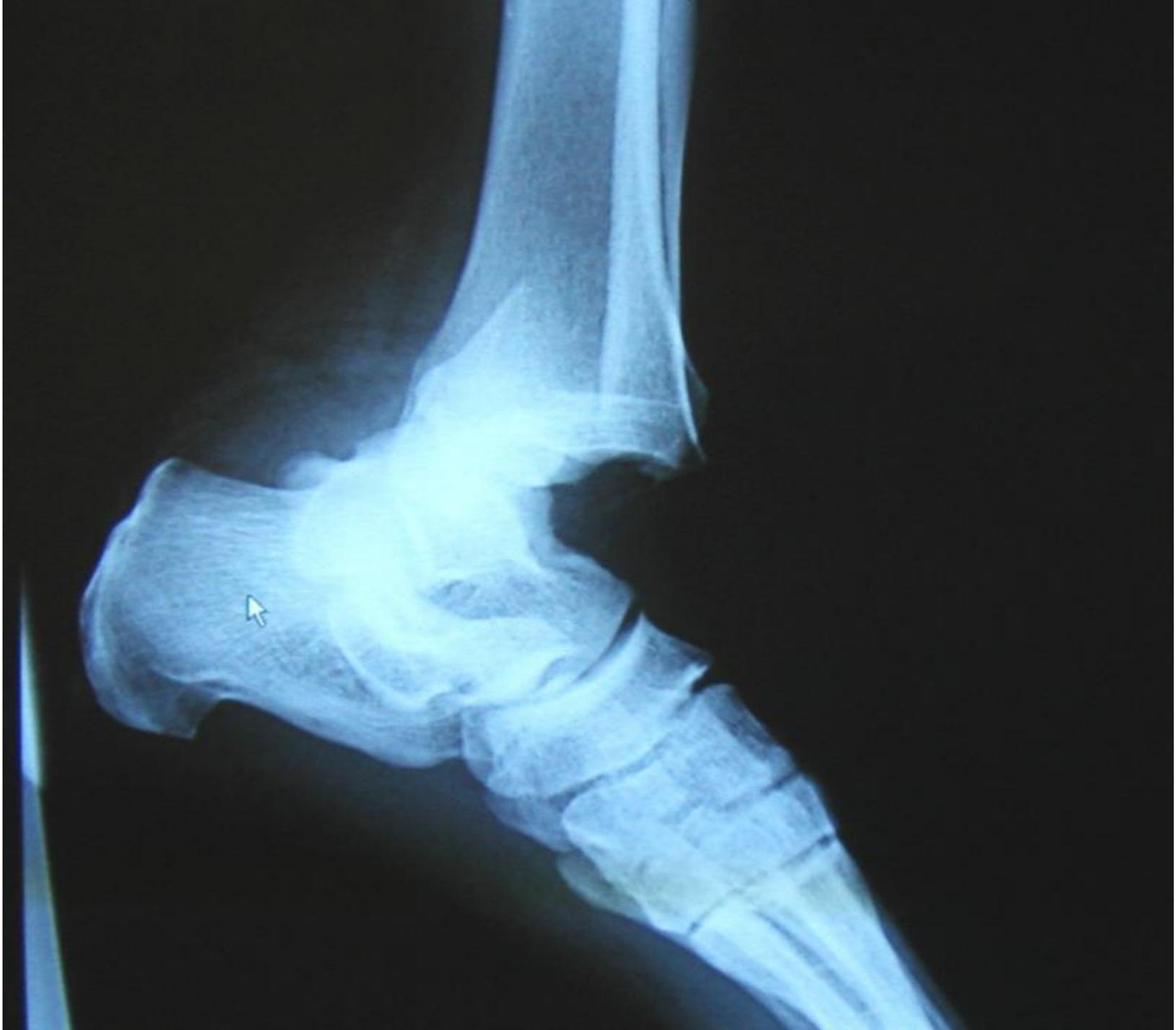

# CALCANEUS FRACTURE

- 2% of all fractures
- 60% of the tarsal bones fracture
- Be careful with...
  
- **Lover's Triad Fractures**
  - Calcaneus
  - Spine
  - Distal radius



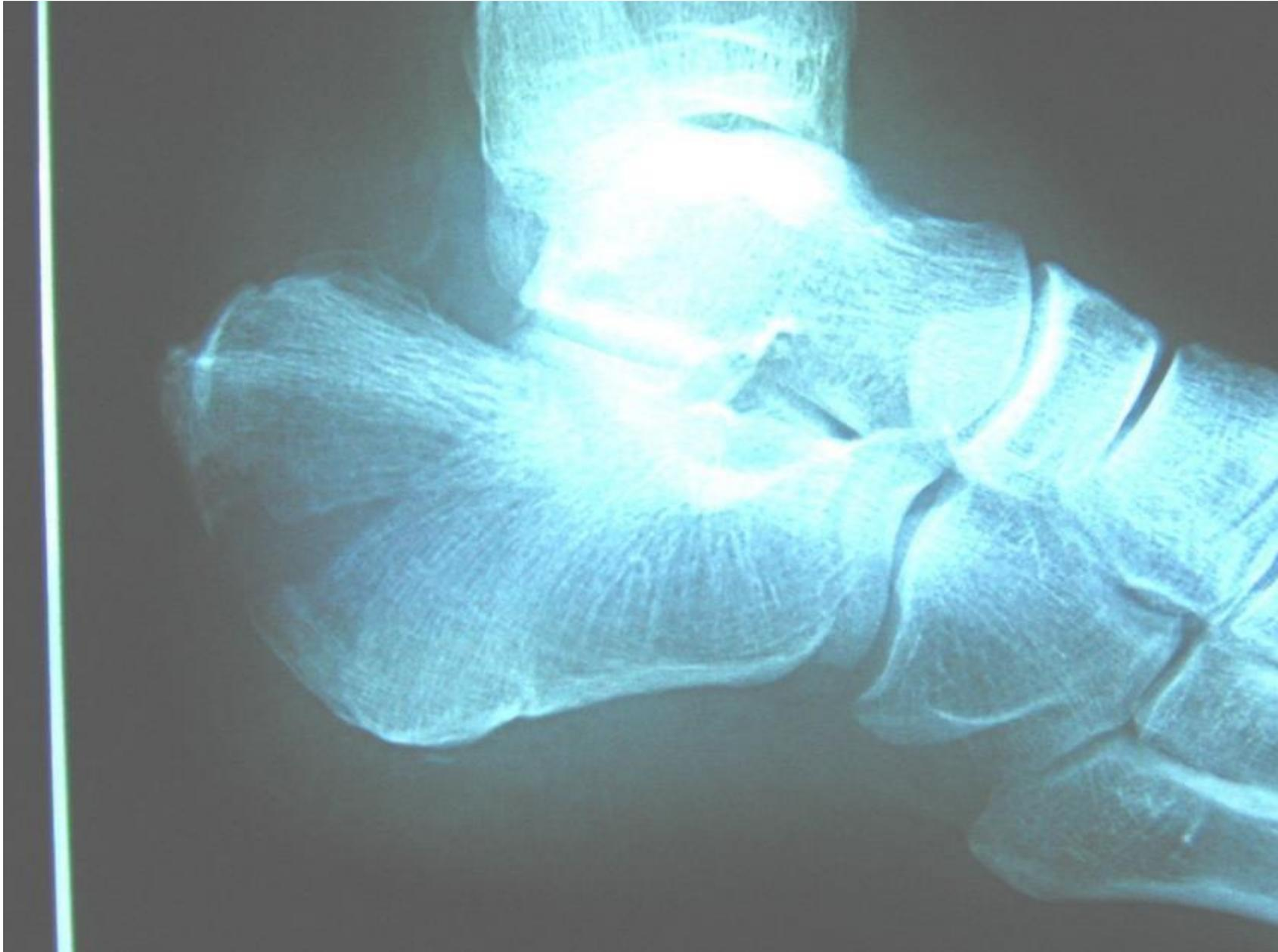

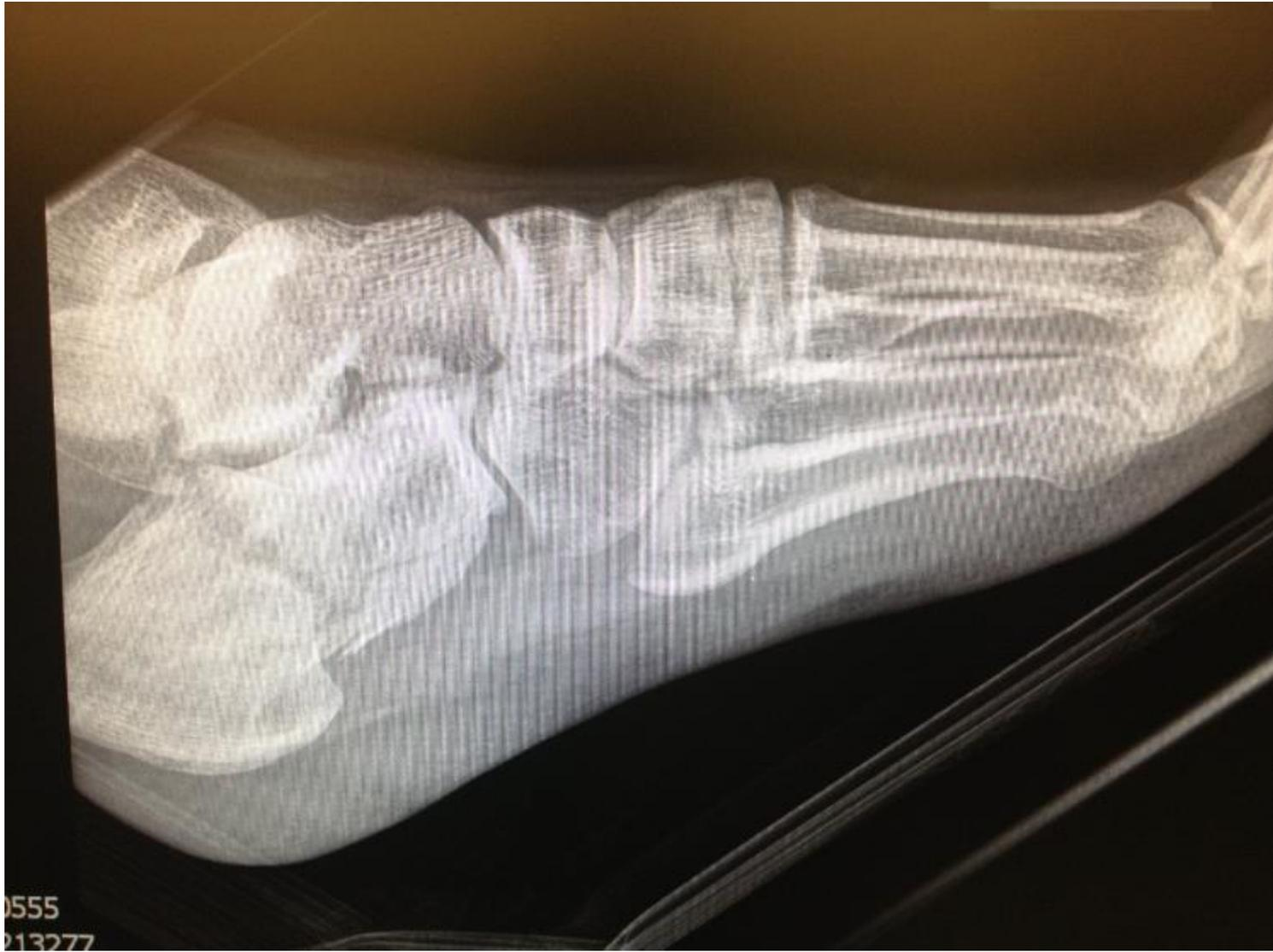

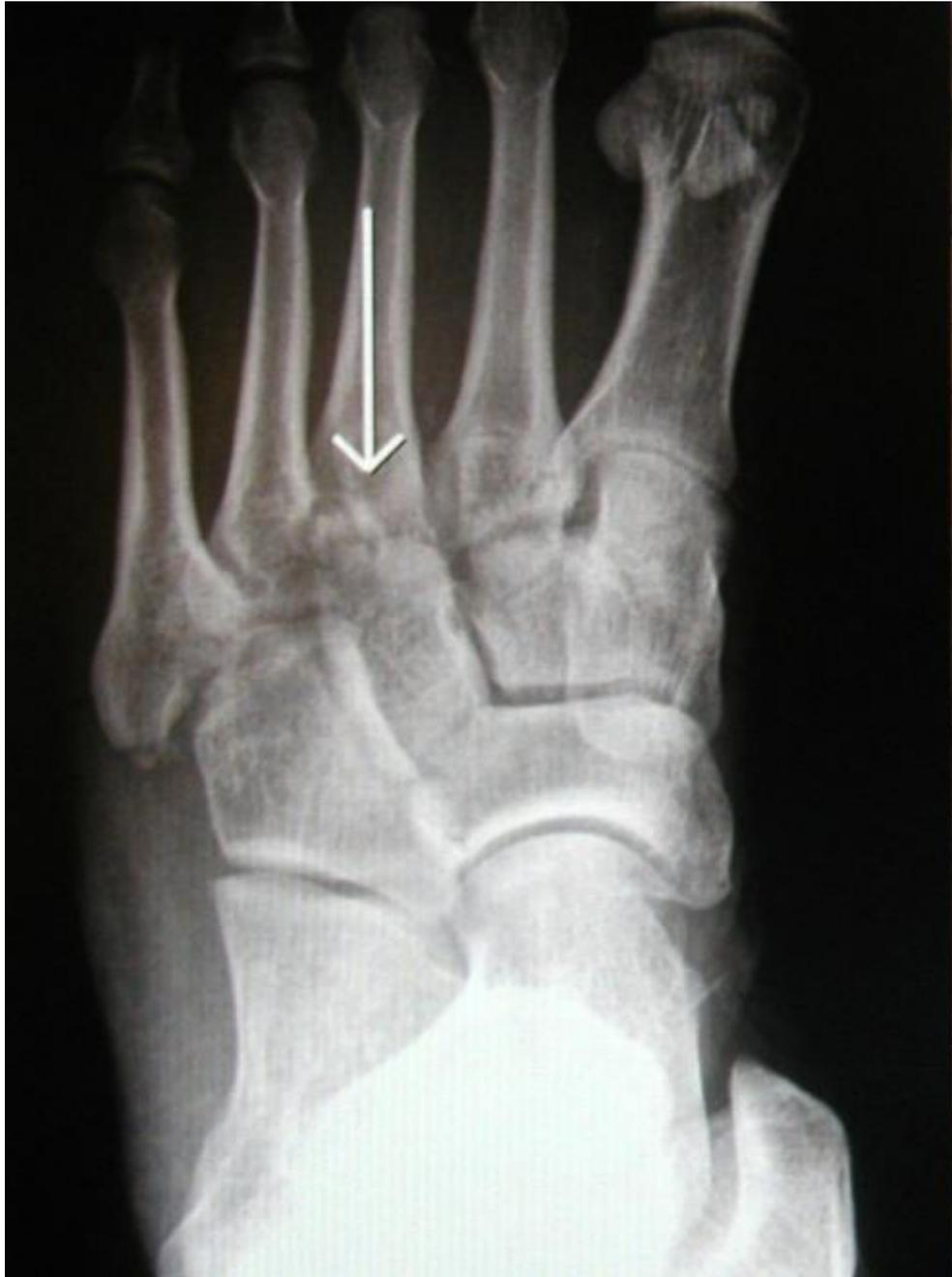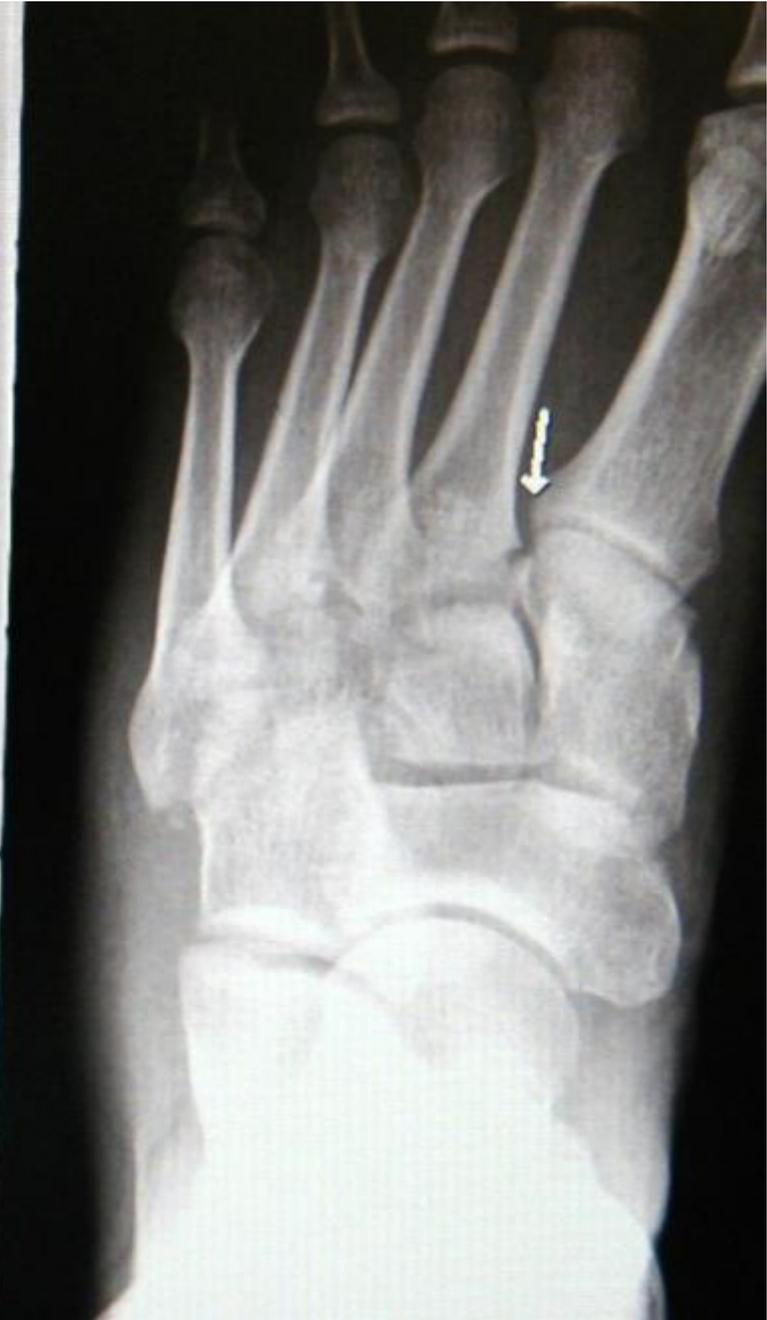



# LISFRANC'S FX

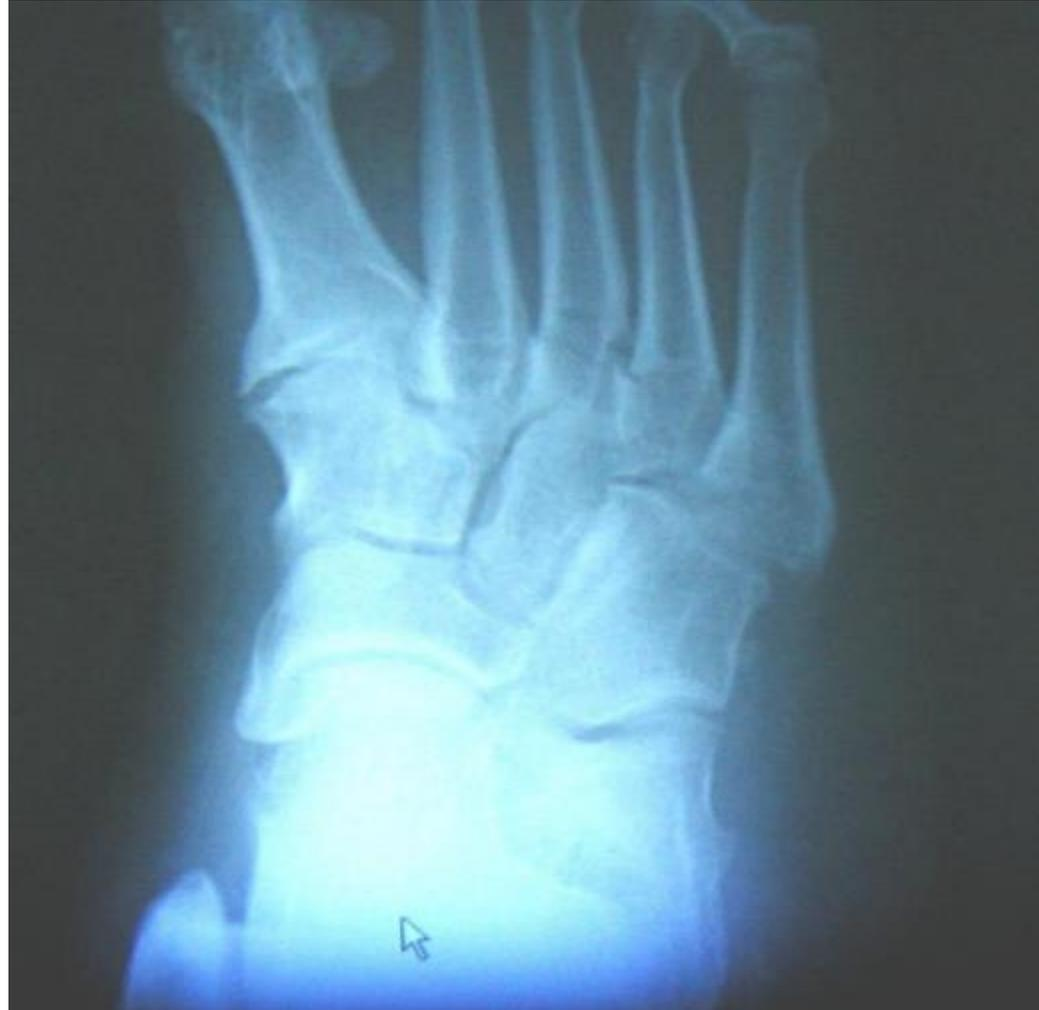

# Jones Fracture

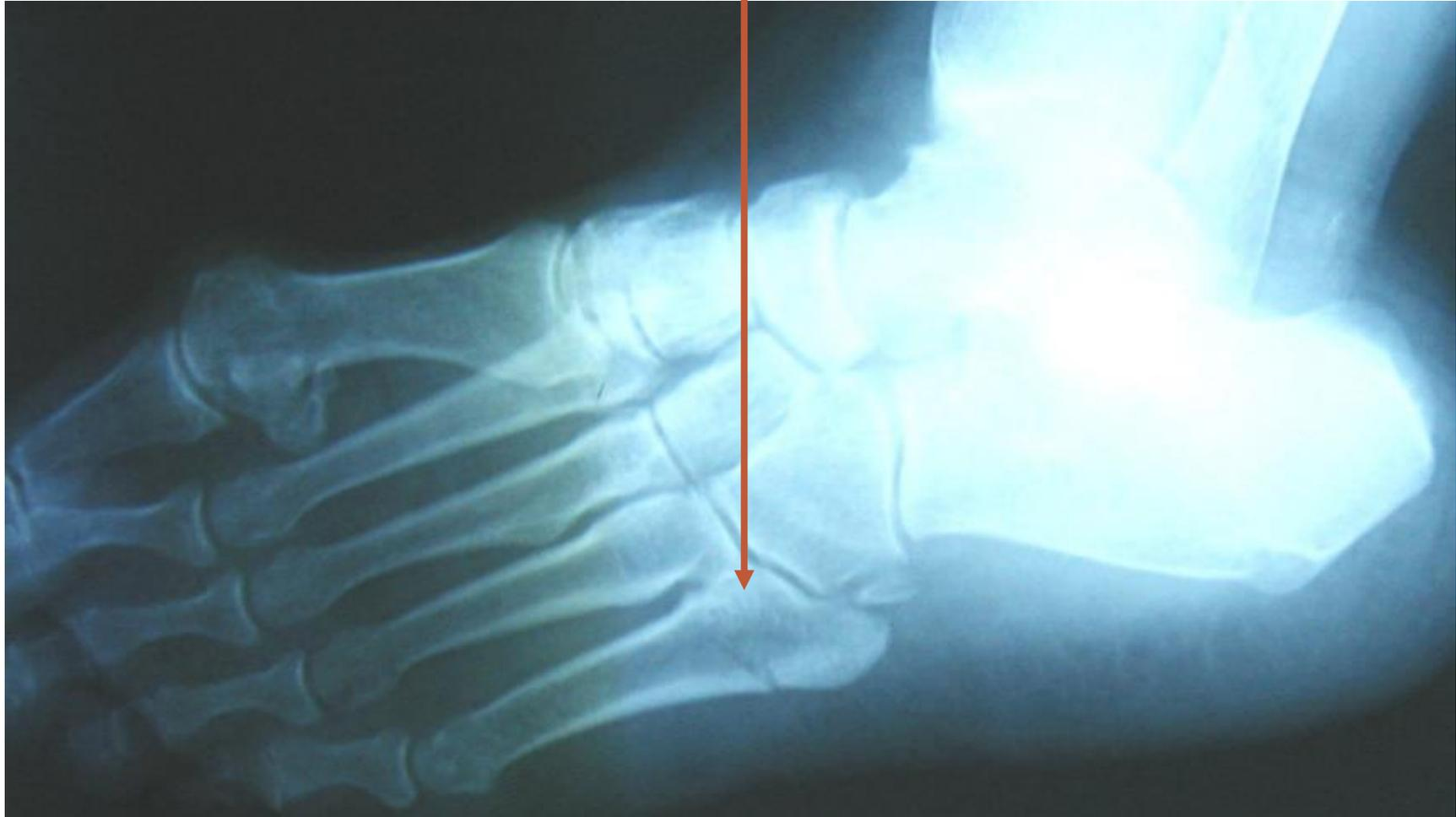

# TENOSYNOVITIS



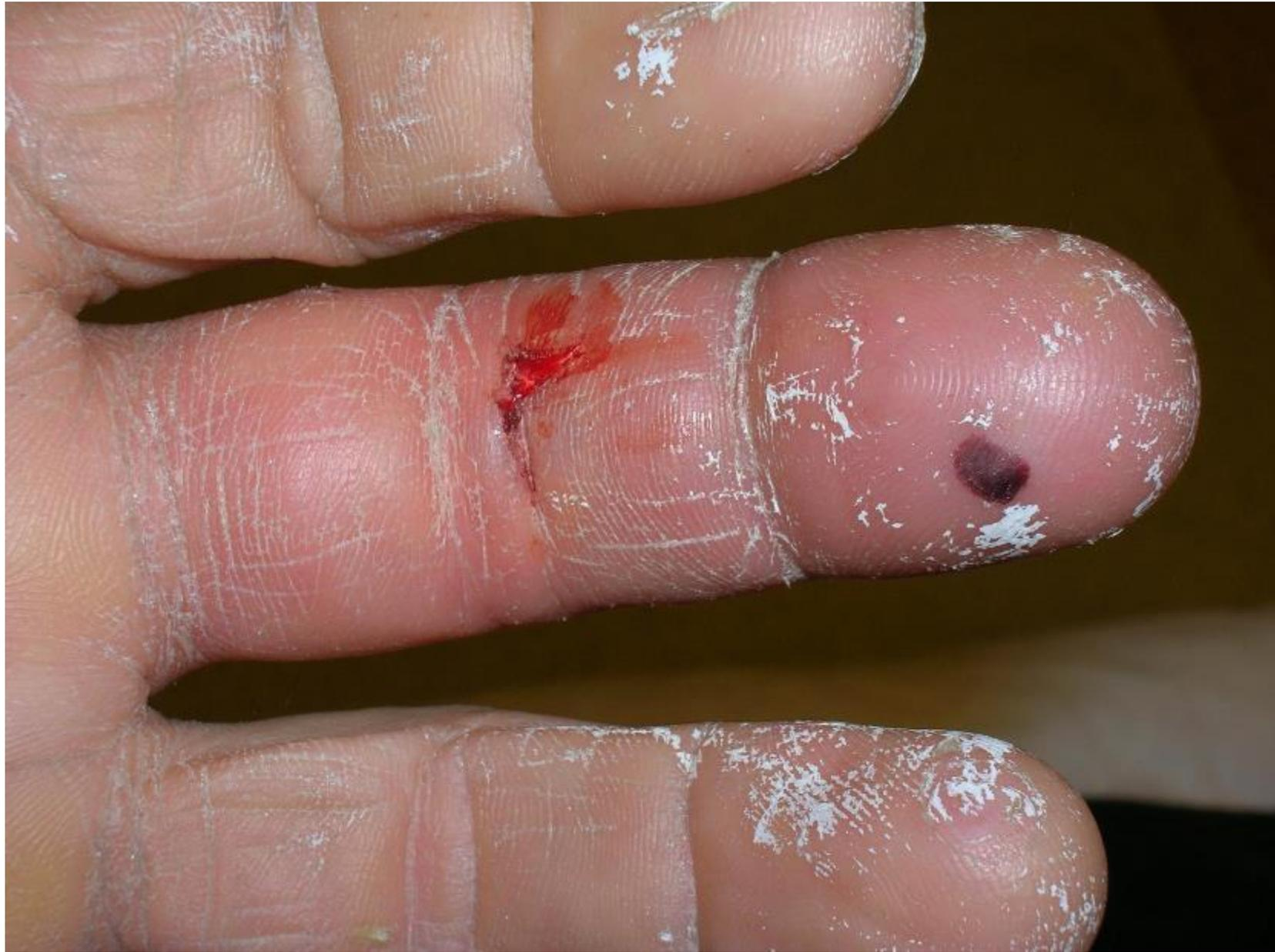

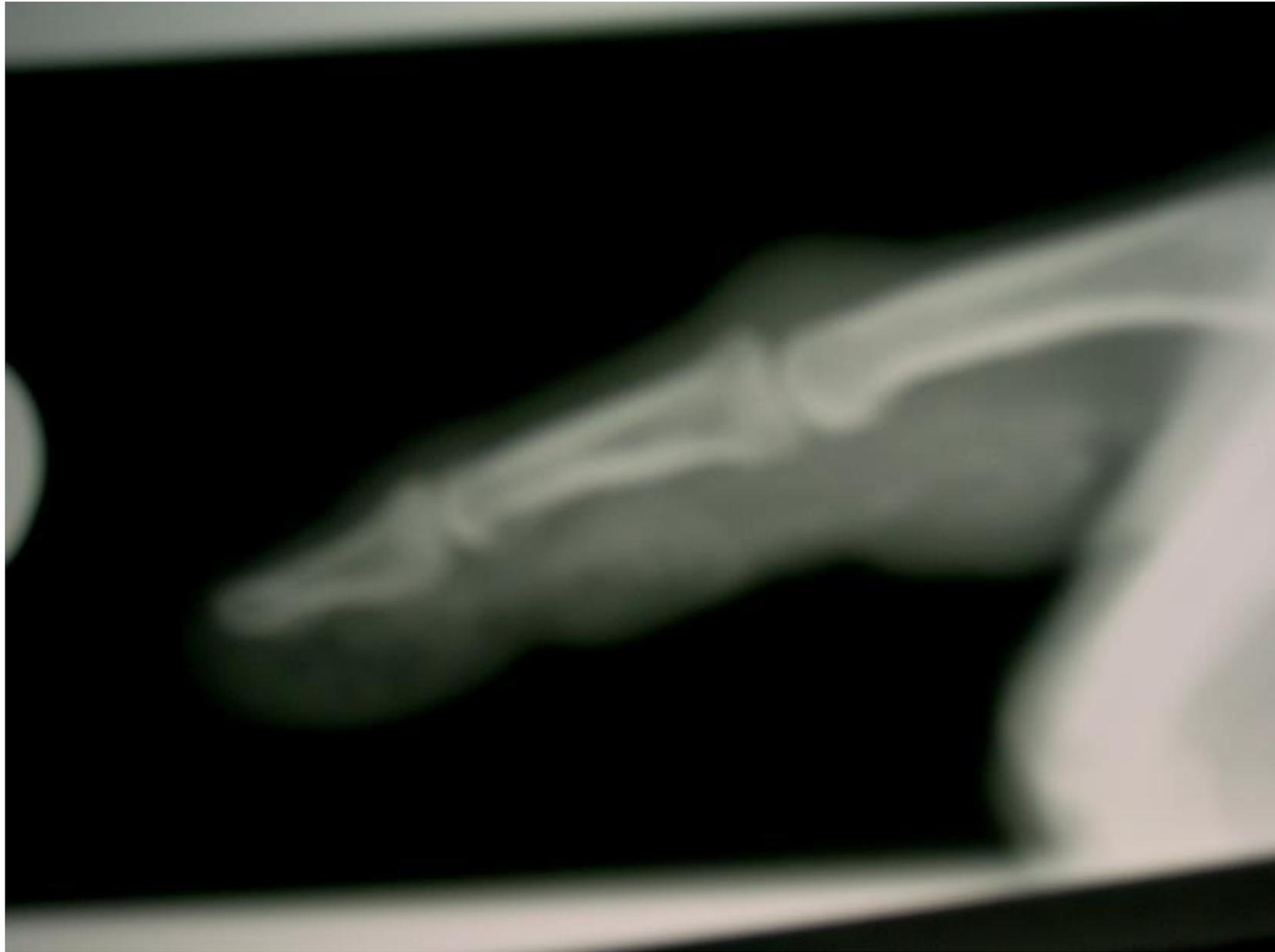

# BURNS



# THERMAL INJURIES

- Modern burn resuscitation has mirrored the changes in trauma fluid resuscitation.
- Adult patients with deep-partial and full-thickness burns involving more than 20 percent of the total body surface area (TBSA) should receive initial fluid resuscitation of 2 ml of lactated ringers/%TBSA.
- Target fluid resuscitation is calculated based on 3 ml/kg/%TBSA in pediatric trauma patients and 4 ml/kg/%TBSA for electrical burns.



# THERMAL INJURIES

- Half of the fluid is given over the course of eight hours and the remaining half is provided over a span of 16 hours.
- The rate of fluid administration should be titrated to effect using a target urine output of 0.5 ml/kg/hr in adults or 1 ml/kg/hr in children who are hemodynamically normal.
- Boluses are reserved for unstable patients.





# ETIOLOGY

- Fire – 75%
- Scalding – 15%
- Chemical – 5%
- Electrical – 5%
- Radiation – 1%



# HOUSEHOLD: ETIOLOGY

- Smoking – 19%
- Heaters – 14%
- Fire – 16%
- Electrical – 12%
- Cooking – 7%
- Appliances – 4%
- Child play – 4%



# BURN MECHANISMS

- Explosion
- Falls
- MVA
- High voltage injuries
- Steam injuries
- Caustics/chemical



# AIRWAY

- Consider intubation in patient with respiratory distress
- 100% oxygen
- May need nasal airway



# EXTENSION OF BURNS

- Percent of the total body surface area (BSA)
- Adult palm = 1%
- Rule of 9
- Burn chart



# RULE OF NINE

- Head – 9%
- Arm – 9%
- Anterior trunk – 18%
- Posterior trunk – 18%
- Lower extremity – 18%
- Genitalia – 1%



# BODY SURFACE AREA

- Rule of Nines
  - Best used for large surface areas
  - Expedient tool to measure extent of burn
- Rule of Palms
  - Best used for burns  $< 10\%$  BSA



# RULES OF NINES

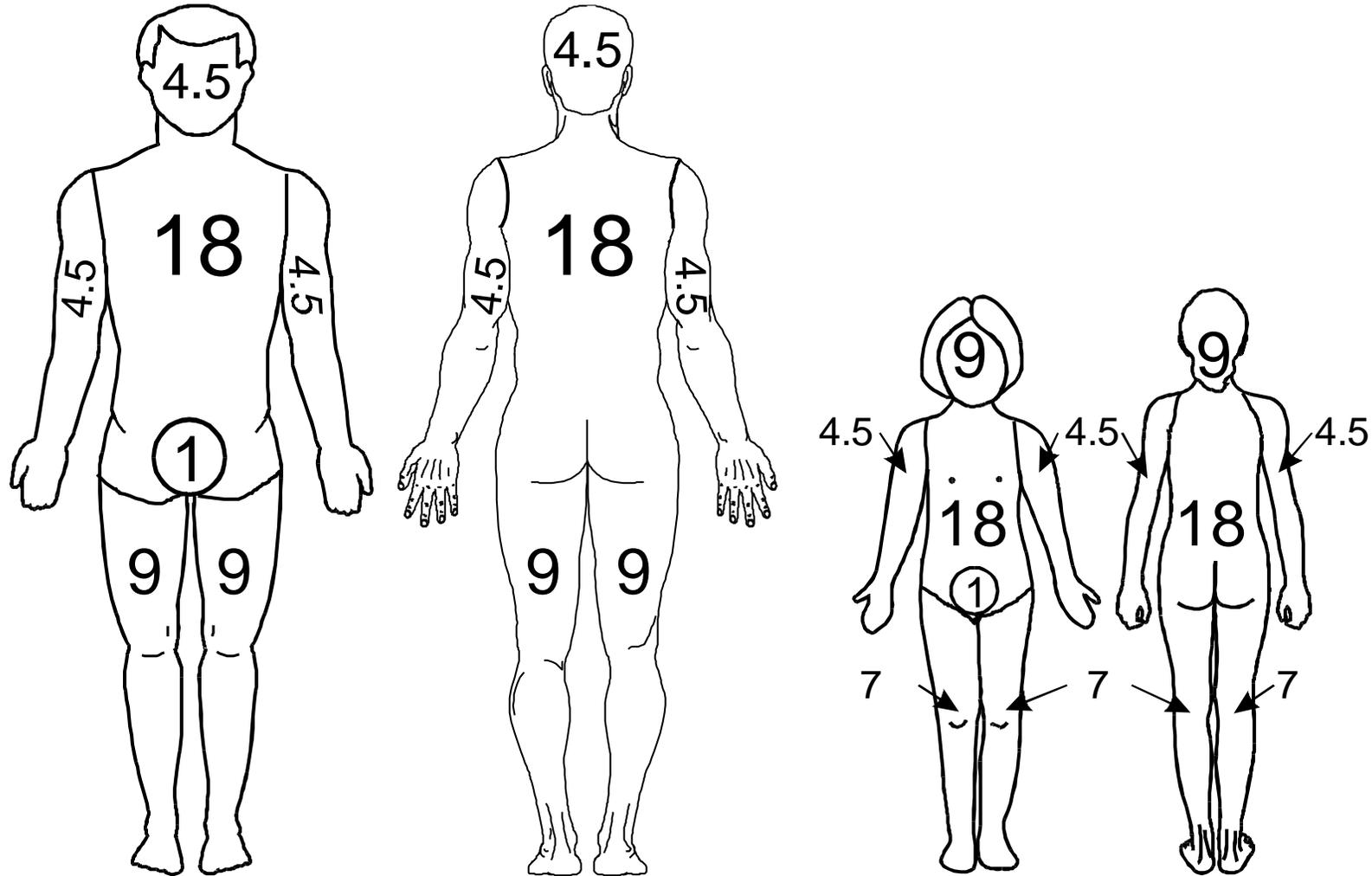



# RULE OF PALMS

- A burn equivalent to the size of the patient's hand is equal to 1% body surface area (BSA)

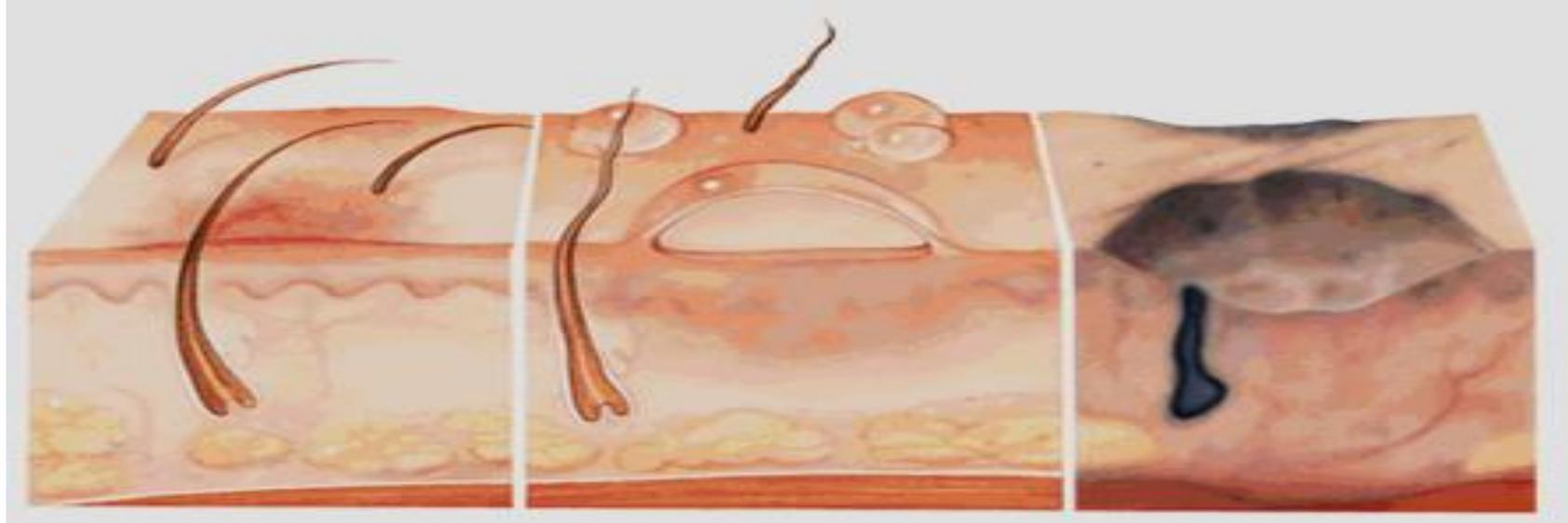

# RULE OF NINES

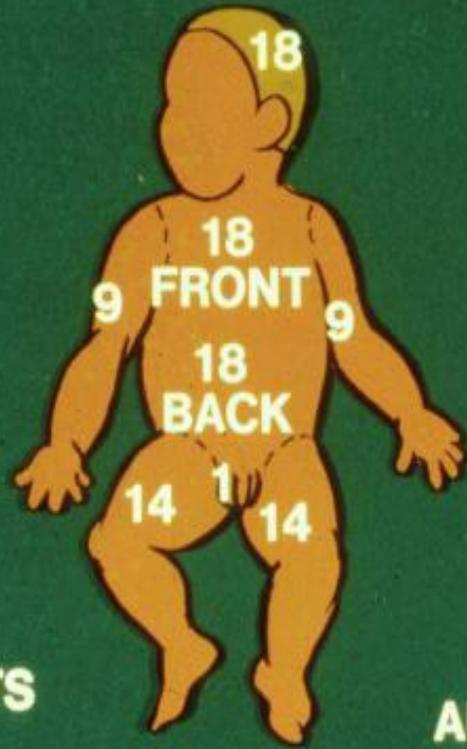

INFANTS

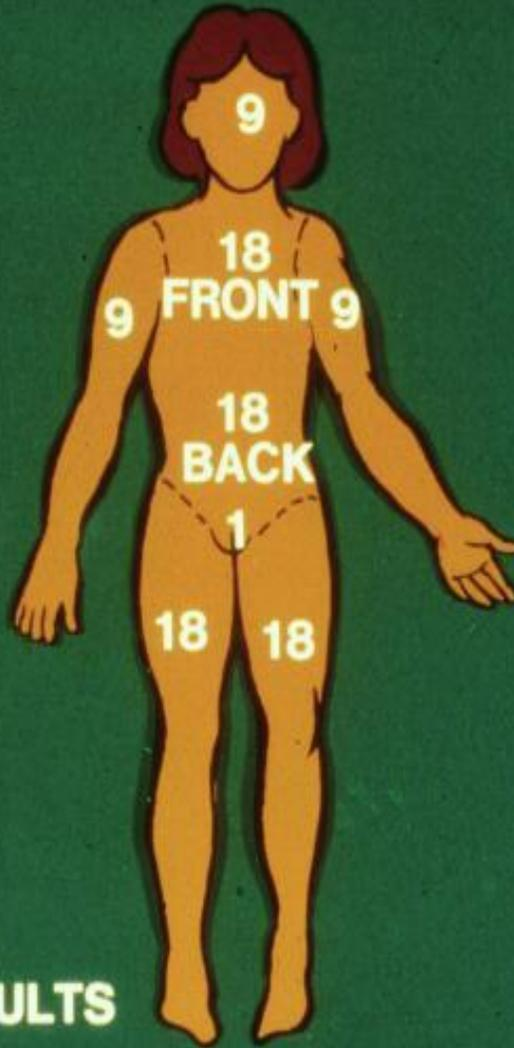

ADULTS



# DEPTH OF BURN

- Superficial Burn
- Partial Thickness Burn
- Full Thickness Burn

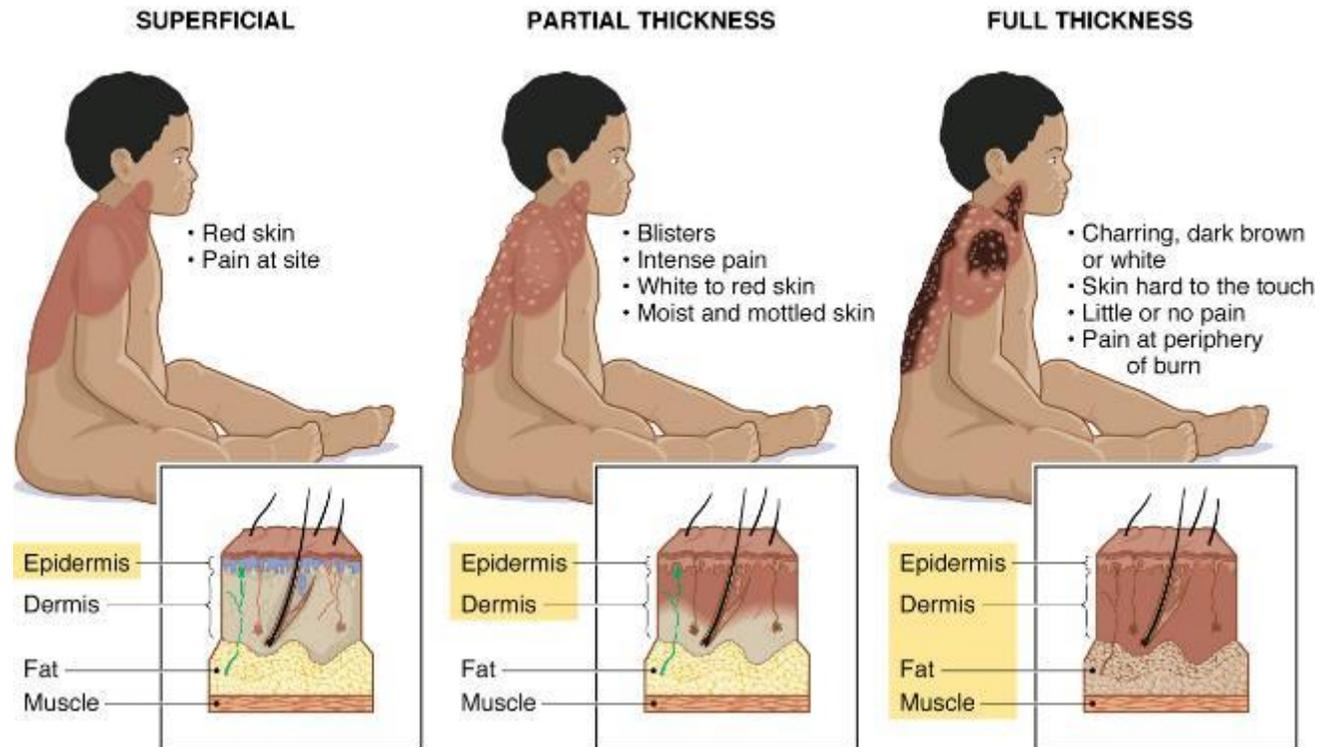

# BURN DEPTH

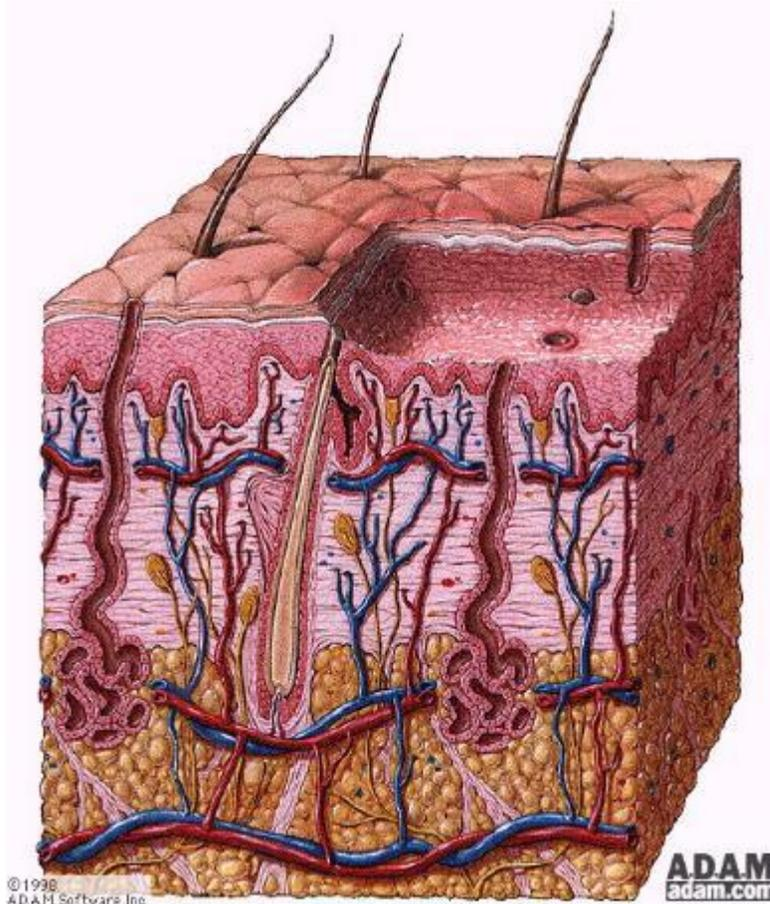

- Superficial Burn:  
1st Degree Burn
  - Signs & Symptoms
    - Reddened skin
    - Pain at burn site
    - Involves only epidermis

© 1998  
ADAM Software, Inc.

ADAM  
adam.com



# 1<sup>ST</sup> DEGREE BURNS

- Scalding
  - Erythema, no blisters
  - Pain
  - Edema
  - Heal in 3 - 7 days, no scar
  - Analgesia



# BURN DEPTH

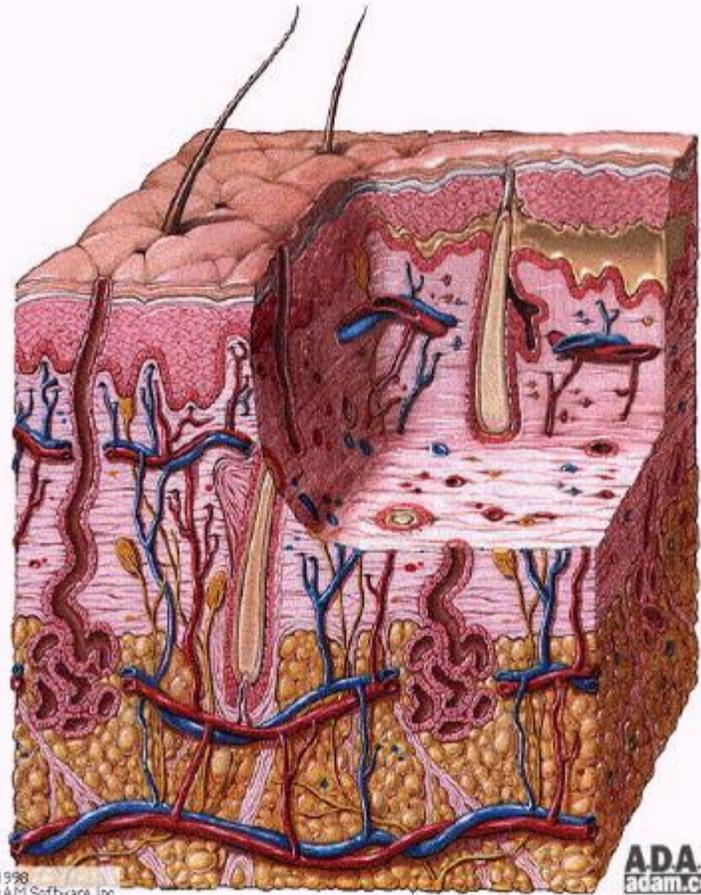

- Partial-Thickness Burn: 2nd Degree Burn
  - Signs & Symptoms
    - Intense pain
    - White to red skin
    - Blisters
    - Involves epidermis & dermis



# 2<sup>ND</sup> DEGREE BURN

- Injury to superficial dermis
  - Erythema
  - Bulla
    - Clear
    - Hemorrhagic
  - Pain
  - May scar
  - Heal in 21 - 28 days
  - Antibacterial ointments
  - Possibility for skin graft



# BURN DEPTH

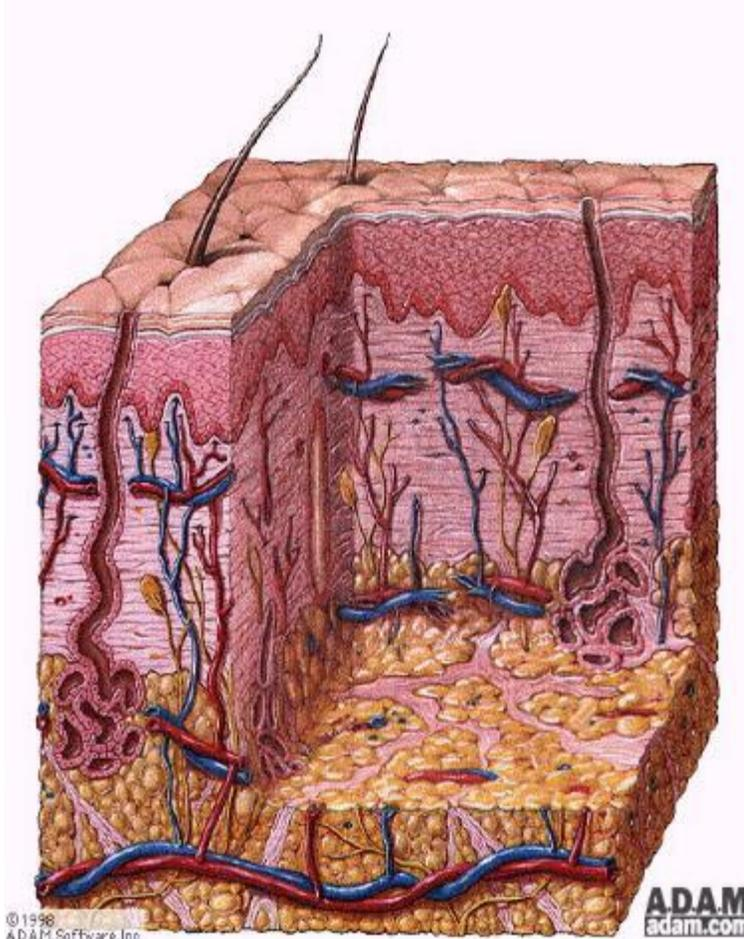

- Full-Thickness Burn: 3rd Degree Burn
  - Signs & Symptoms
    - Dry, leathery skin (white, dark brown, or charred)
    - Loss of sensation (little pain)
    - All dermal layers/tissue may be involved



# 3<sup>RD</sup> DEGREE BURN

- Penetrate subcutaneous tissue; destruction of dermis
  - Black or white skin
  - Sensory decreased
  - Vascular thrombosis
  - Healing if the borders are  $< 1 \frac{1}{4}$  " in diameter
  - Skin graft



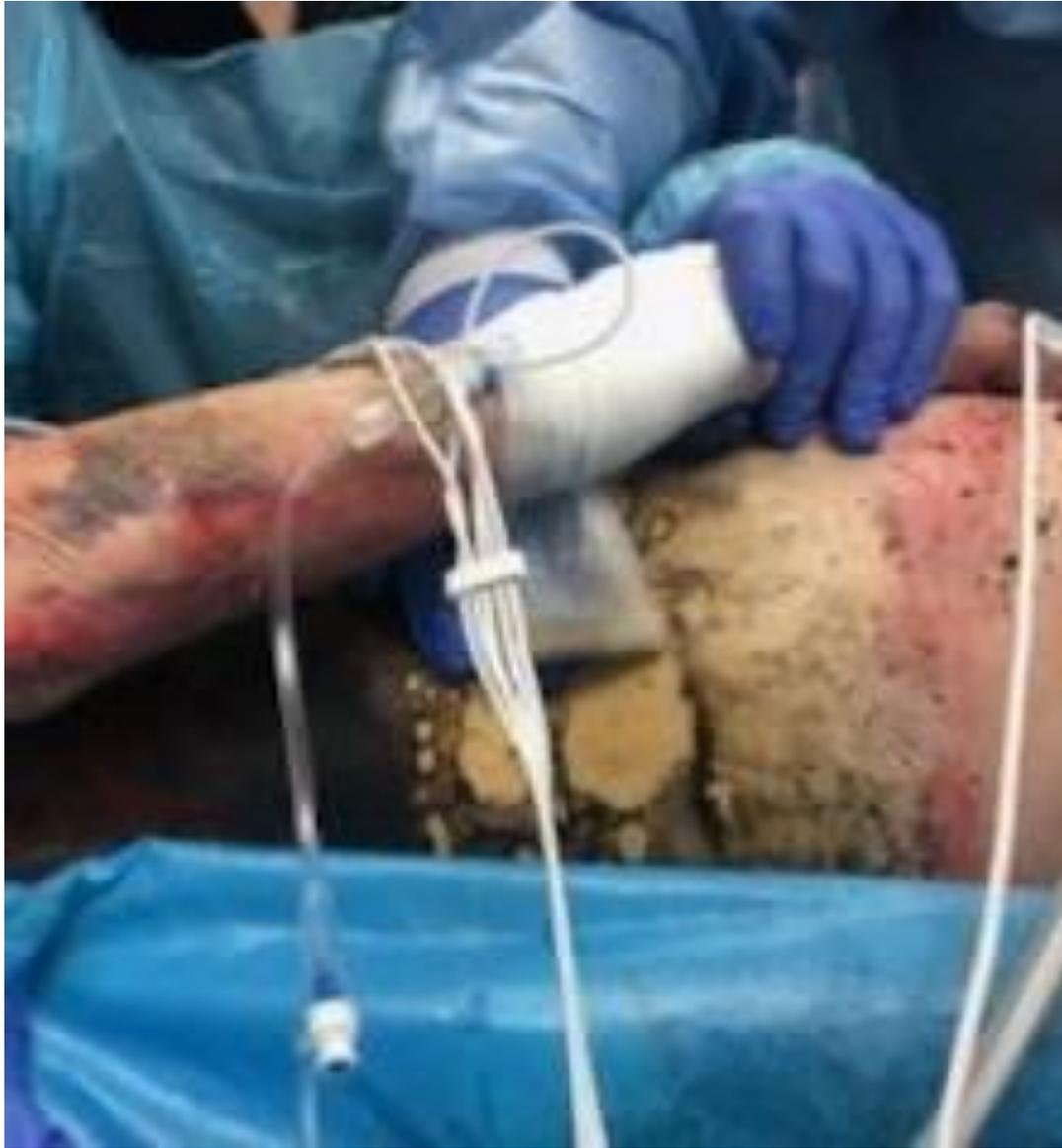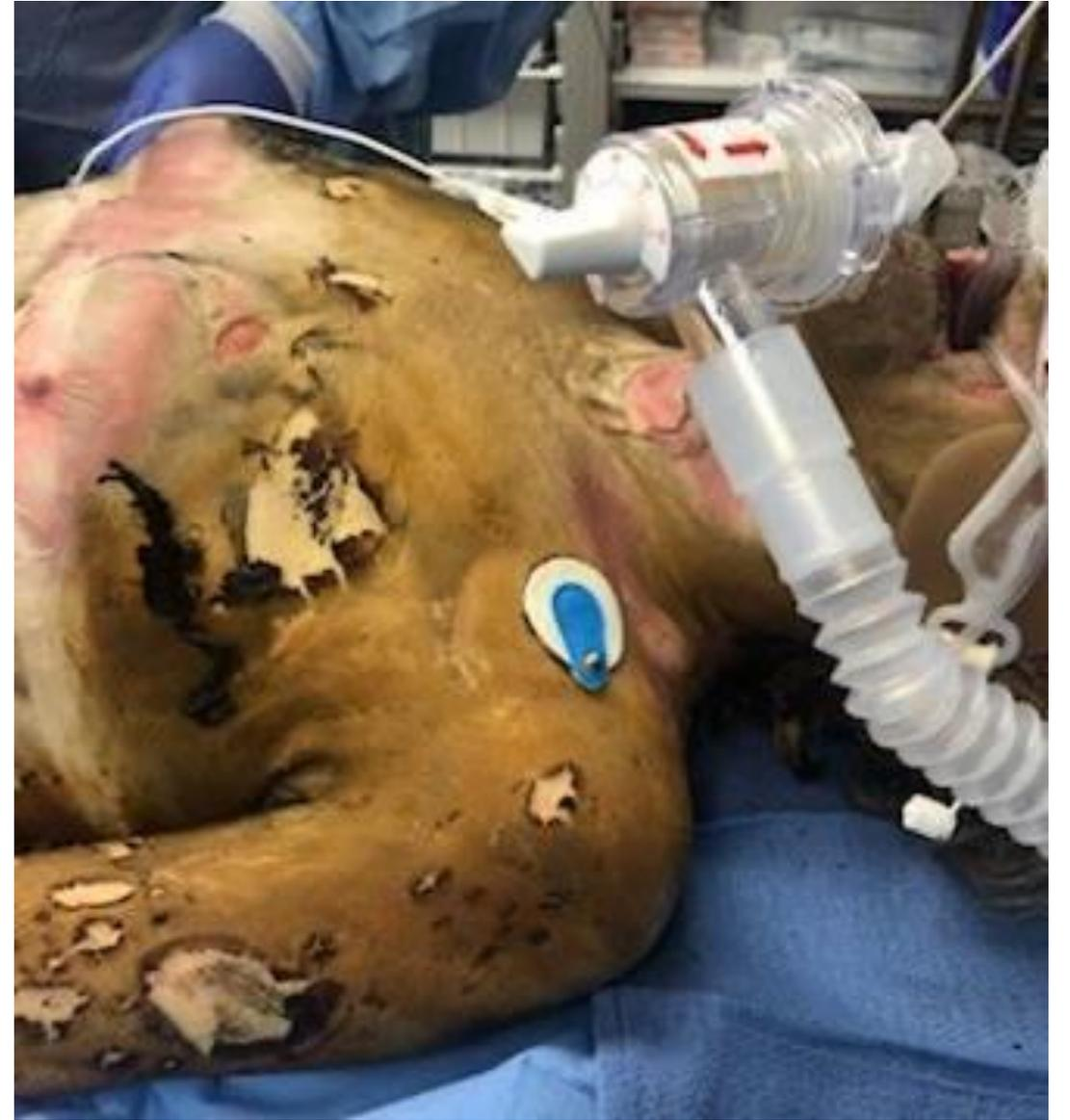

# ALSO REMEMBER...

- CO
- CN
- Rhabdo
- Underlying explosion
  - Blast wave pressure (hollow viscous injury)
  - Debris (penetrating)
  - Trauma from patient thrown/hit by objects
  - Everything else (burns, smoke, BRC (biological, radiation, chemical))
  - Be careful with 2ry explosion





# PEDIATRIC TRAUMA



- A 7-year-old boy is struck by a moving car while riding his bicycle.
- He was not wearing a helmet.
- He is unresponsive on arrival, breathing rapidly, and pale with dusky extremities.
- Vital signs on admission: HR 144, RR 38, BP 84/60, GCS score 5 (E = 1, V = 2, M = 2)



# GOALS

- Kids are not small adults
- Identification and management of injuries
- Recognize child abuse



# PEDIATRIC TRAUMA

- The recommendation for the site for needle decompression of the chest continues to be the second intercostal space mid-clavicular line in this new edition.
- Damage control resuscitation for pediatric trauma patients is defined as an attempt to limit the use of crystalloid resuscitation, as in adults.
  - An initial bolus of 20 ml/kg bolus of fluid is followed by 10–20 ml/kg of packed red blood cells and 10–20 ml/kg of fresh frozen plasma and platelets as part of a massive transfusion protocol.
  - Thus far, no survival advantage has been demonstrated with this approach.





# SHOCK

- Inadequate tissue perfusion
- Initial compensation
- Tachycardia
- Hypotension ~ 25% Blood loss
- Bradycardia
- Death



# PEDIATRIC BLOOD VOLUME

- Average child 80 mL/kg
- After 25% hemorrhage, hypotension occurs
- 20 mL/kg is 25% of 80 mL/kg
- Systolic =  $80 + 2 \times \text{age}$
- Diastolic 2/3 of systolic



# RESUSCITATION

- Peripheral IV
- Intraosseous
- Crystalloid bolus of 20 mL/kg X 2
- PRBC's 10 mL/kg
- Climate control



# PEDIATRIC TRAUMA



# ADEQUATE TREATMENT?

- Heart rate  $< 130/\text{min}$
- Color and capillary refill return
- Mental status improves
- UO  $> 1 \text{ mL/kg/hr.}$
- SBP  $> 80 \text{ mmHg.}$



**A**

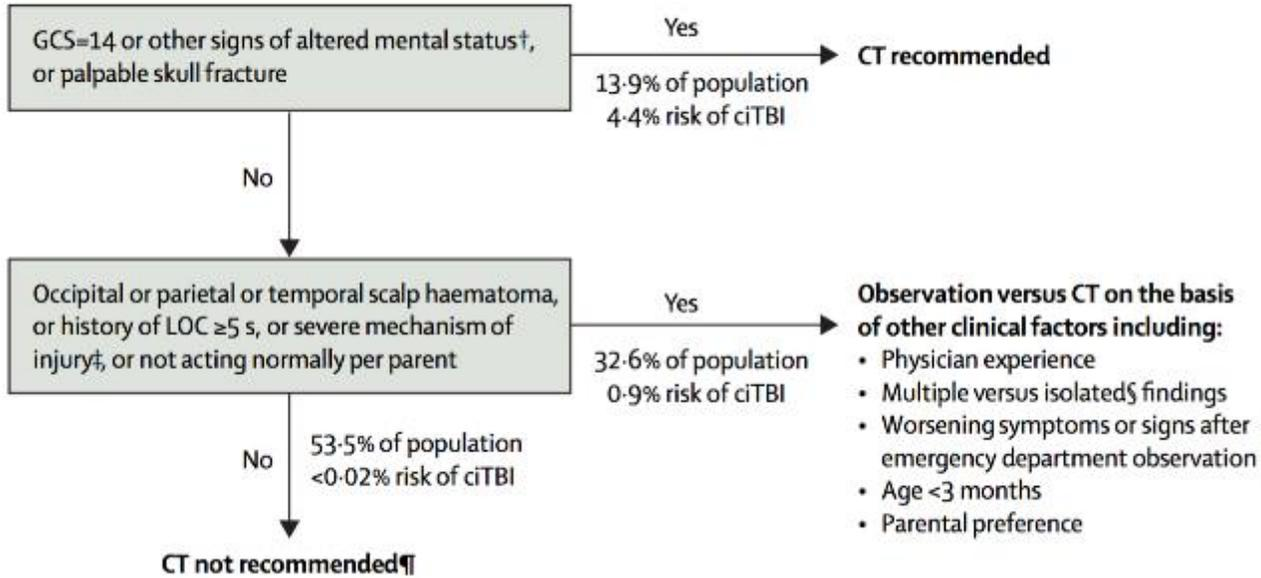

**B**

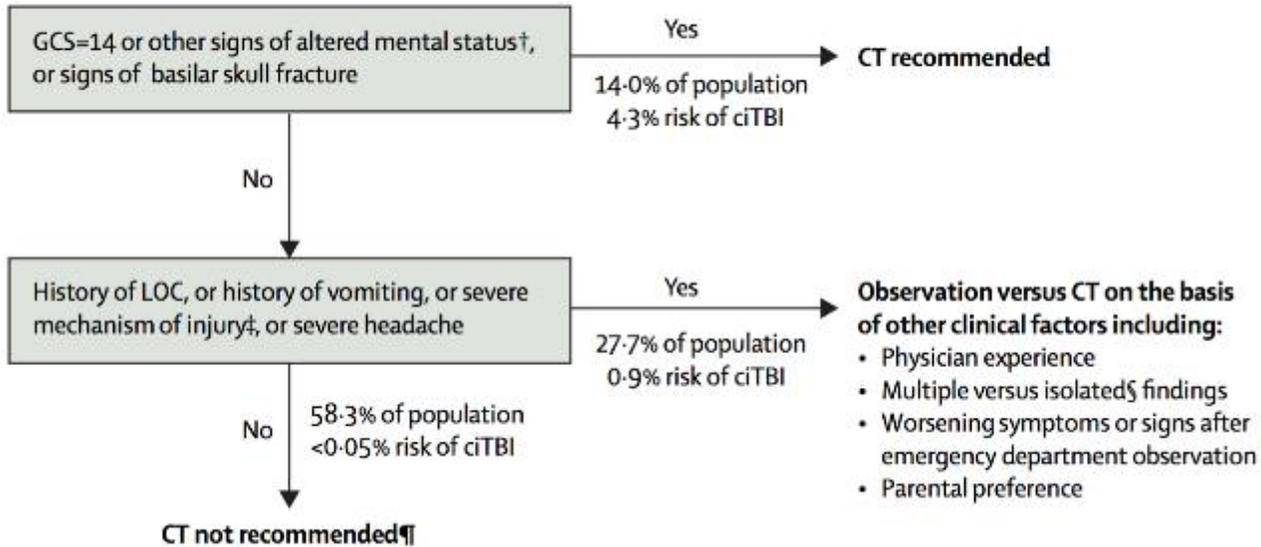

# HEAD TRAUMA

- 80% of trauma in kids
- Etiology of 80 to 90% of traumatic deaths
- 6% are surgical lesions
- Cerebral edema is most common
- Epidural or subgaleal bleeding
- Anterior fontanel hematoma
- Vomiting is not always increased ICP



# MODIFIED GCS

## ■ Eye Opening

- Spontaneous - 4
- To voice - 3
- To pain - 2
- Closed - 1

## ■ Verbal Response

- Cries strong - 5
- Irritable - 4
- Cries with stimuli - 3
- Cries with pain - 2
- None - 1

## ■ Motor Response

- Obeys - 6
- To stimuli - 5
- Pain withdrawal - 4
- Flexion - 3
- Extension - 2
- None - 1





# MODIFIED VERBAL GCS

Cries recognizes objects	- 5
Consolable crying	- 4
Irritable, not cooperative	- 3
Lethargic	- 2
No response	- 1



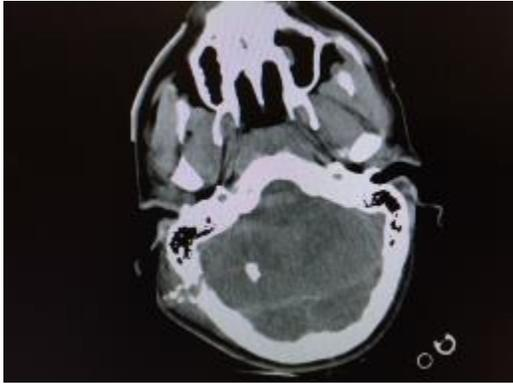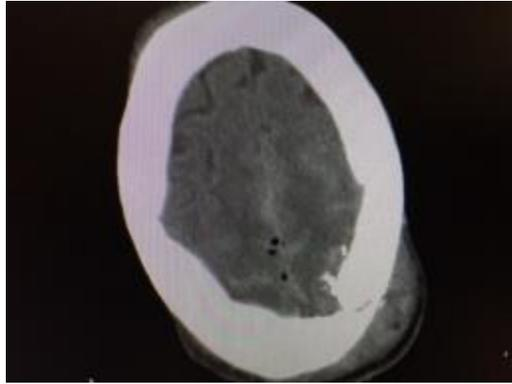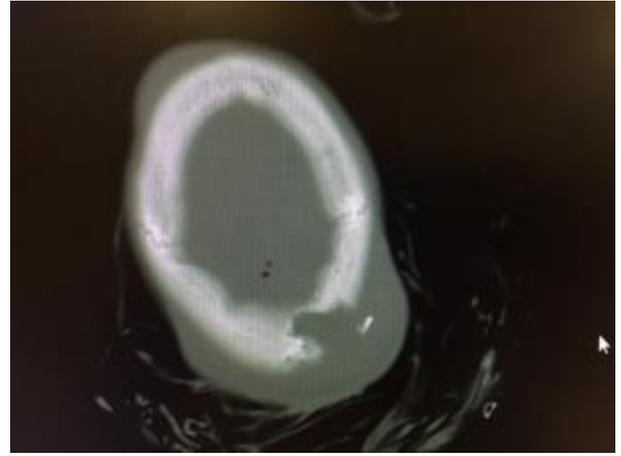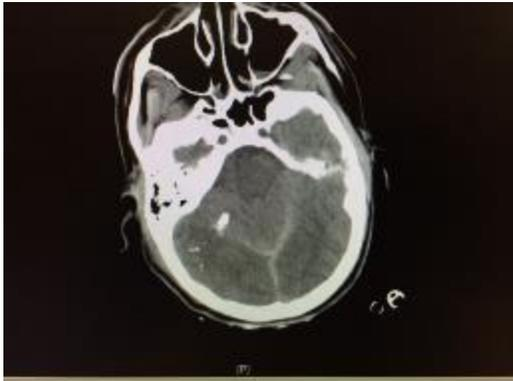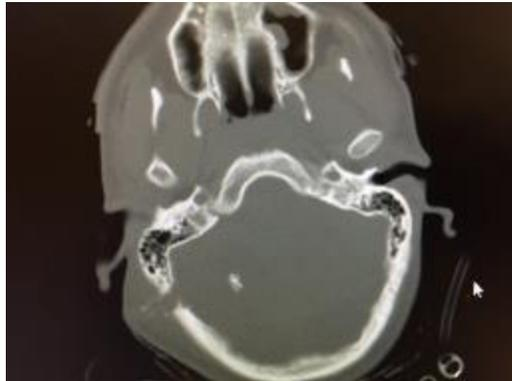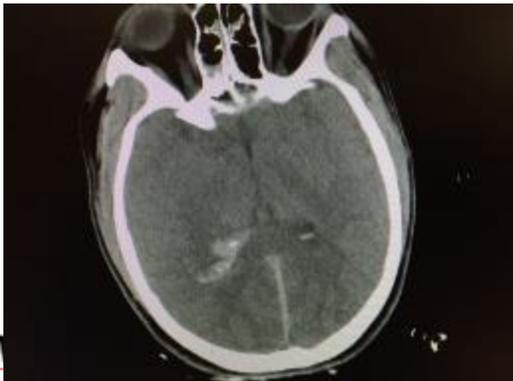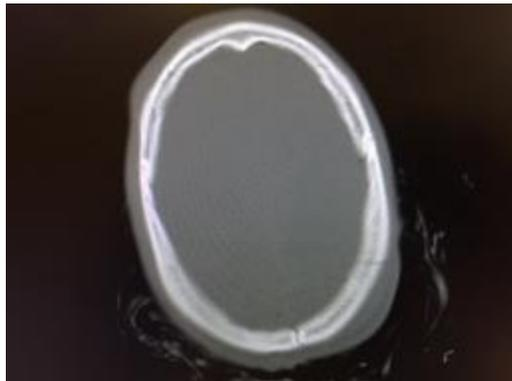

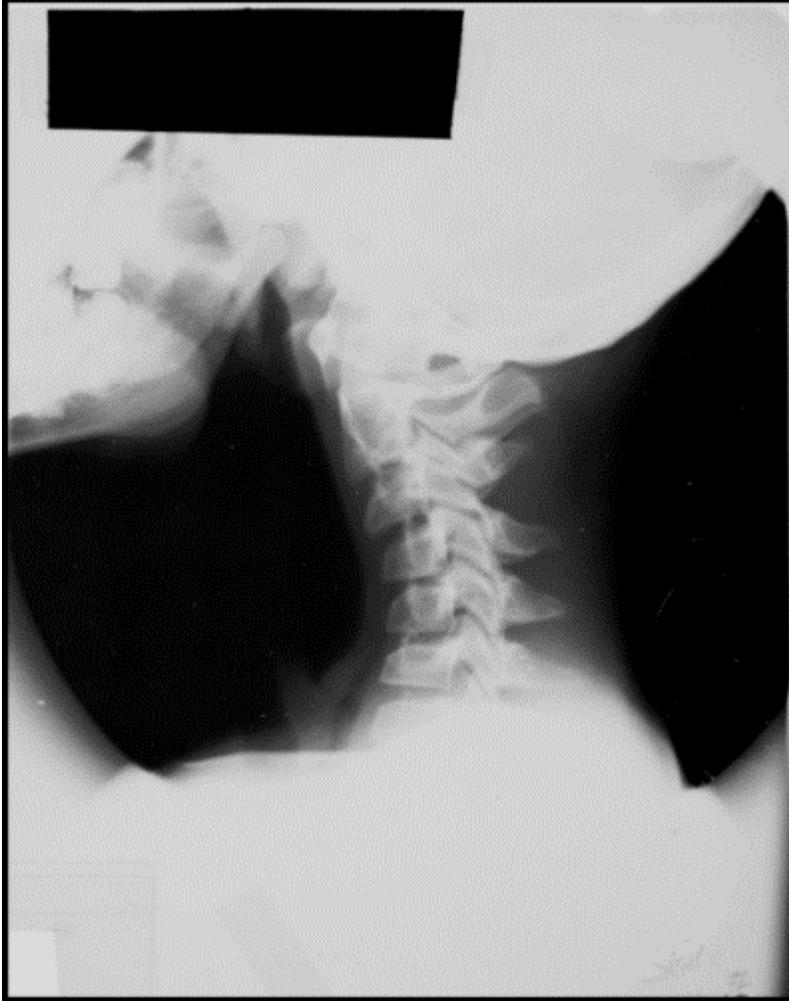

Flexible spinal ligaments  
Anteriorly wedged vertebrae  
Flat facet joints  
Angular momentum forces  
Pseudosubluxation  
SCIWORA



# NECK TRAUMA

- Loose ligaments
- Do you have neck pain?
- **SCIWORA**
  - Spinal cord injury without radiological abnormality



# C-SPINE X-RAYS

- Pseudo-subluxation of C2 & C3 or C3 & C4.
- Pre-dental space 5 mm
- Pre-vertebral space false edema on expiration
- Fracture *vs.* cartilage



# THORAX AND ABDOMINAL TRAUMA

- Primary and secondary surveys are similar to adult
- Rib fractures means strong force
- Rare aortic lesions
- Relative organomegaly



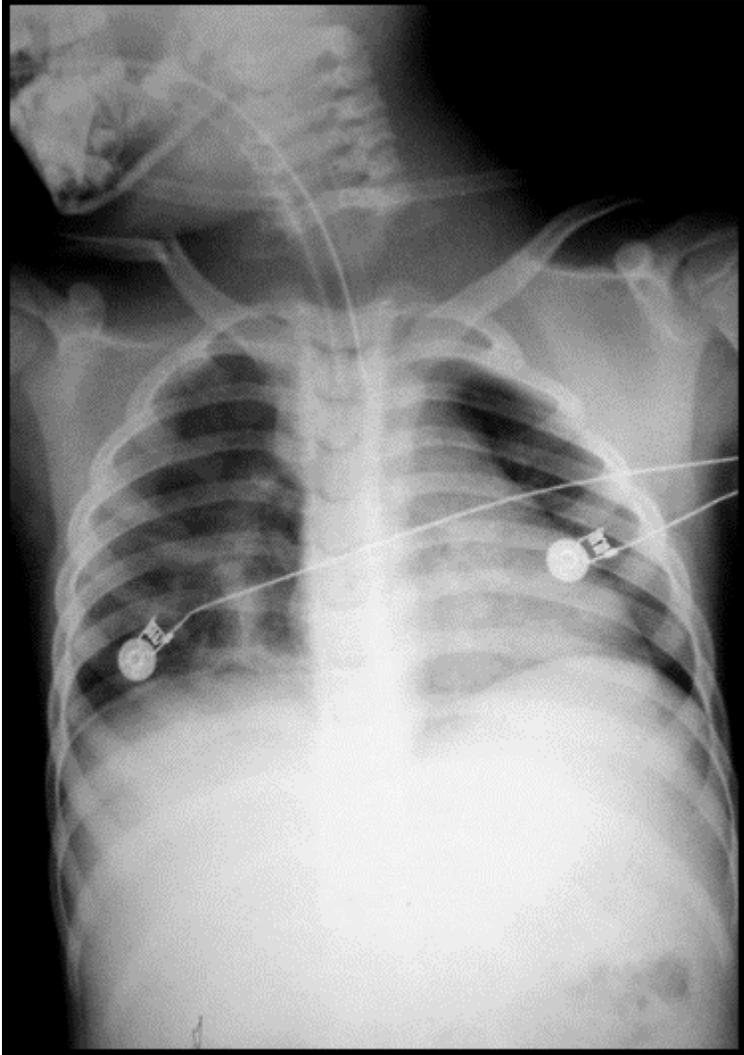

Soft, pliable, soft wall – pulmonary contusion  
Horizontally aligned ribs, weak intercostal muscles  
Rib fractures indicate significant force  
Tension pneumothorax poorly tolerated



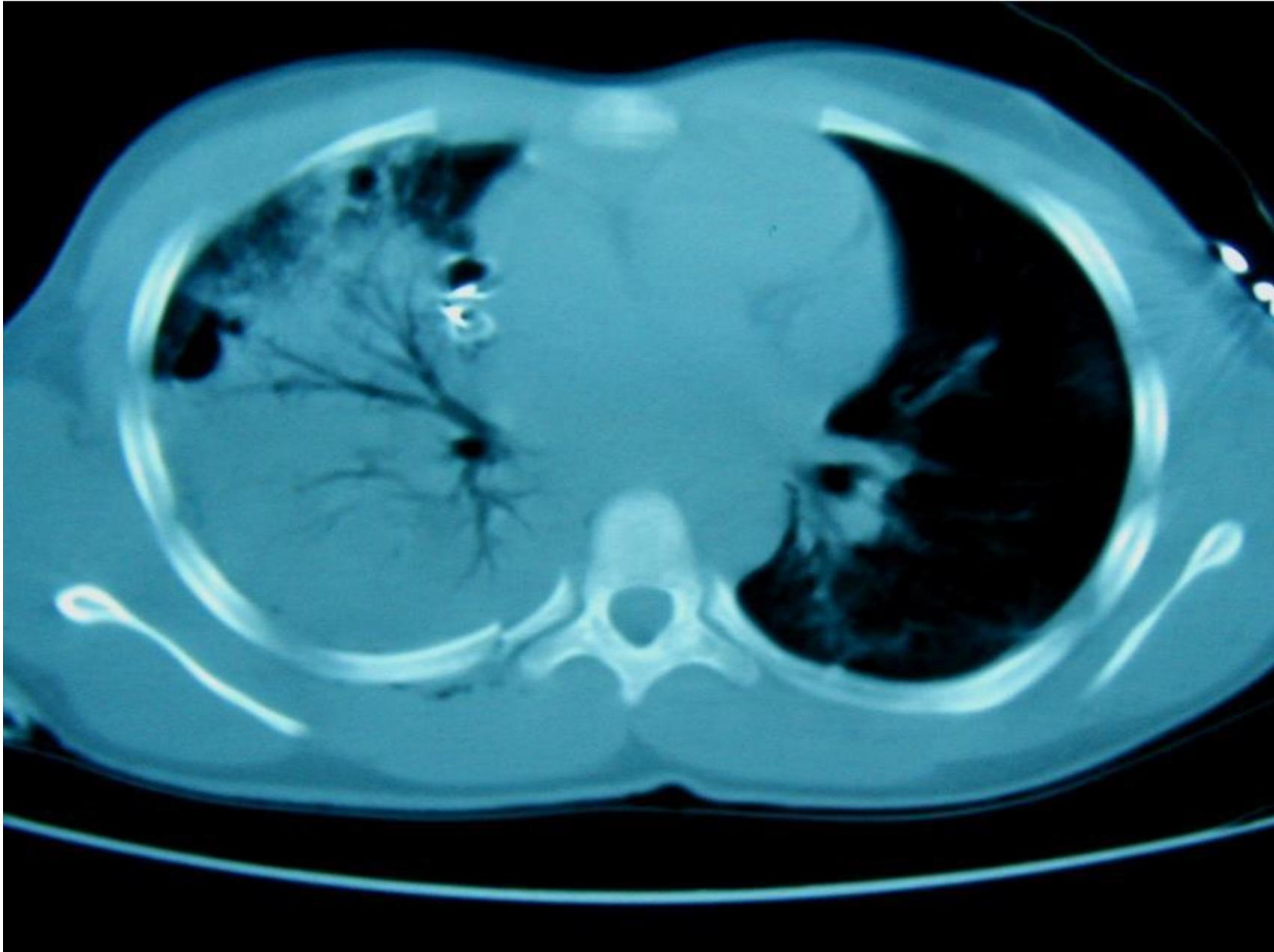



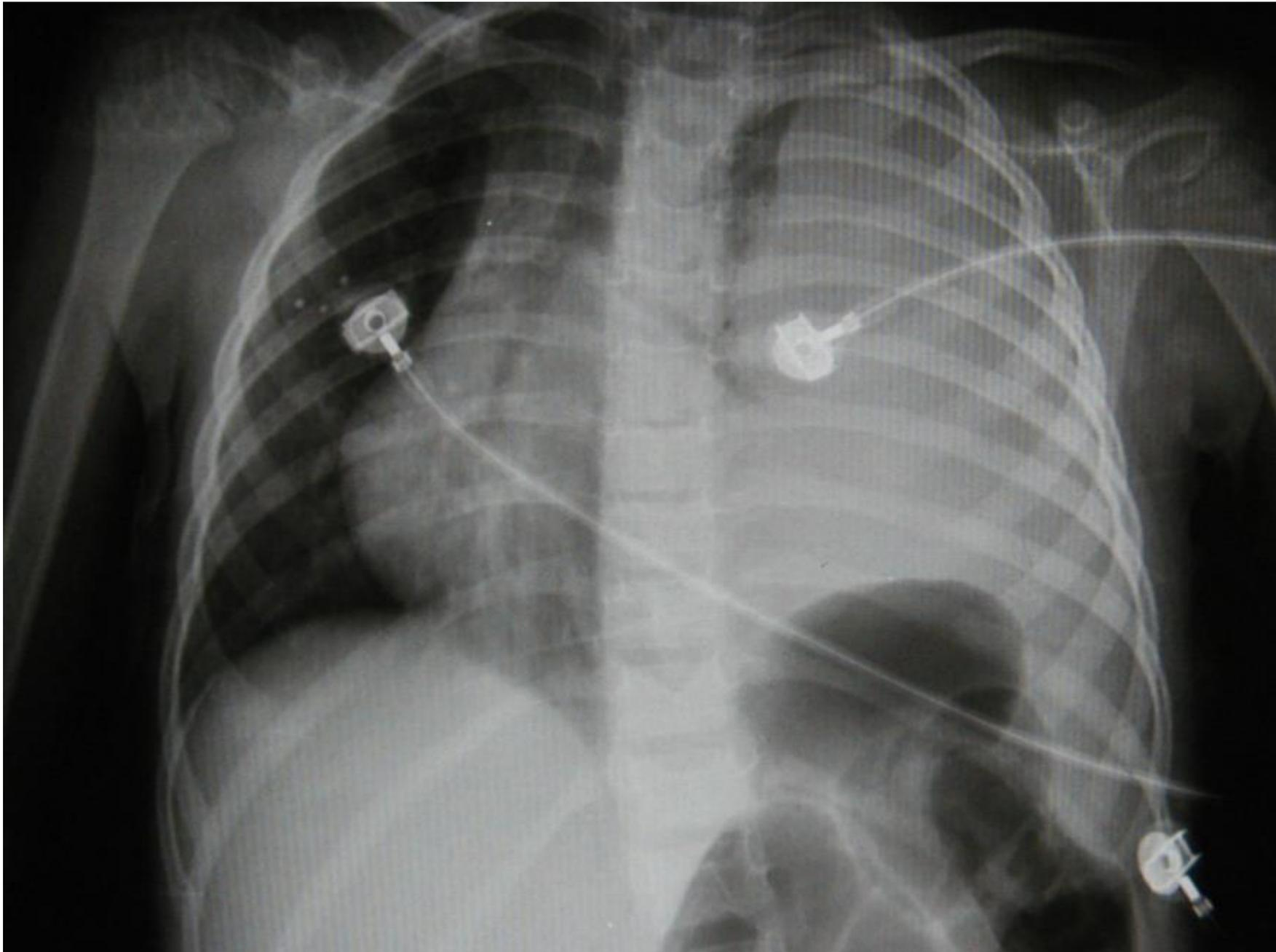

# CHILD ABUSE

- Non-accidental trauma
- Usually caused by caretakers
- Intervention and prevention
- Error on the side of caution
- Not a cultural issue



# CHILD ABUSE

- History that is inconsistent with injury
- Delay in treatment
- Caretaker with inappropriate response
- Patient is afraid of caretaker



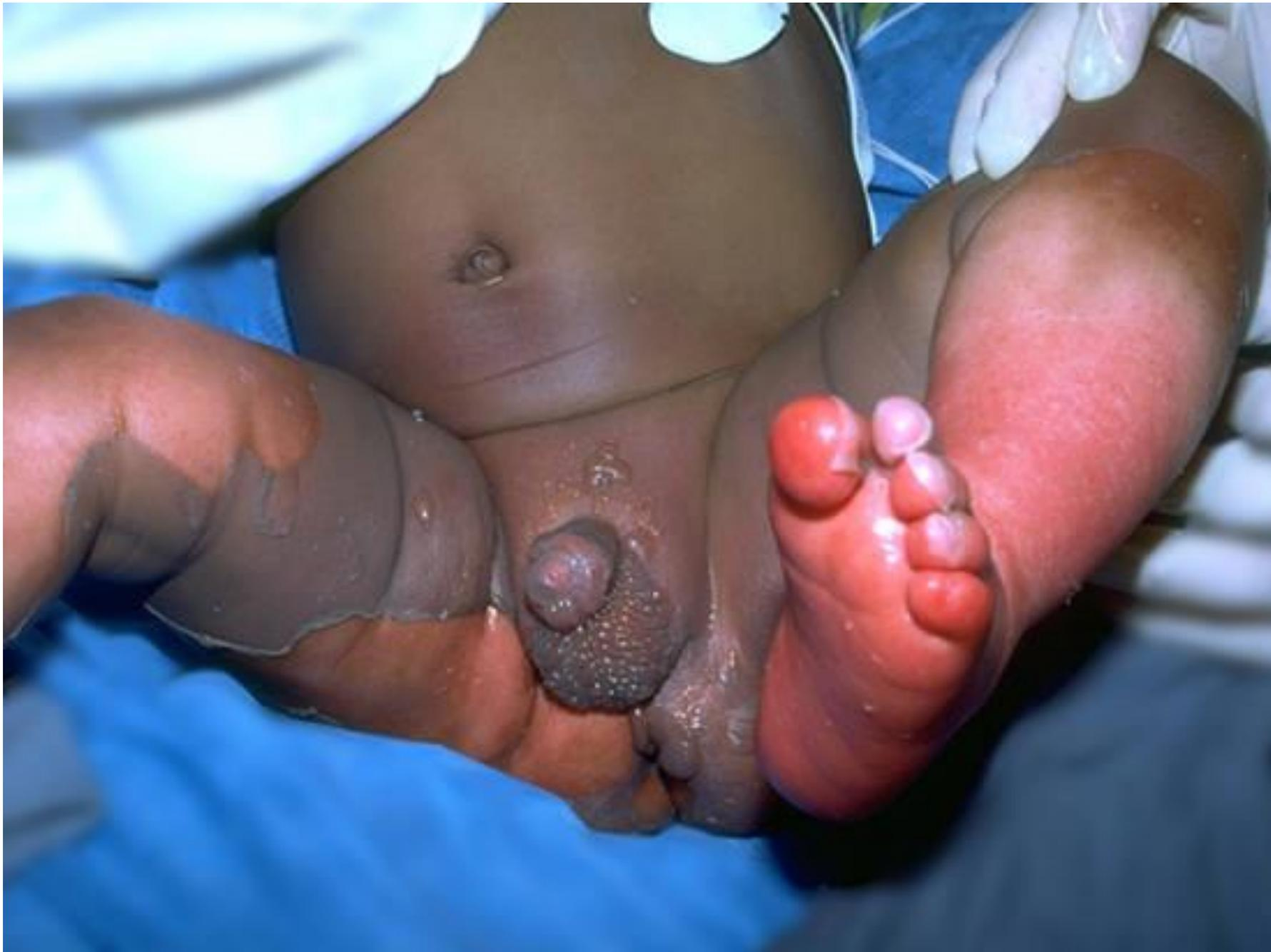

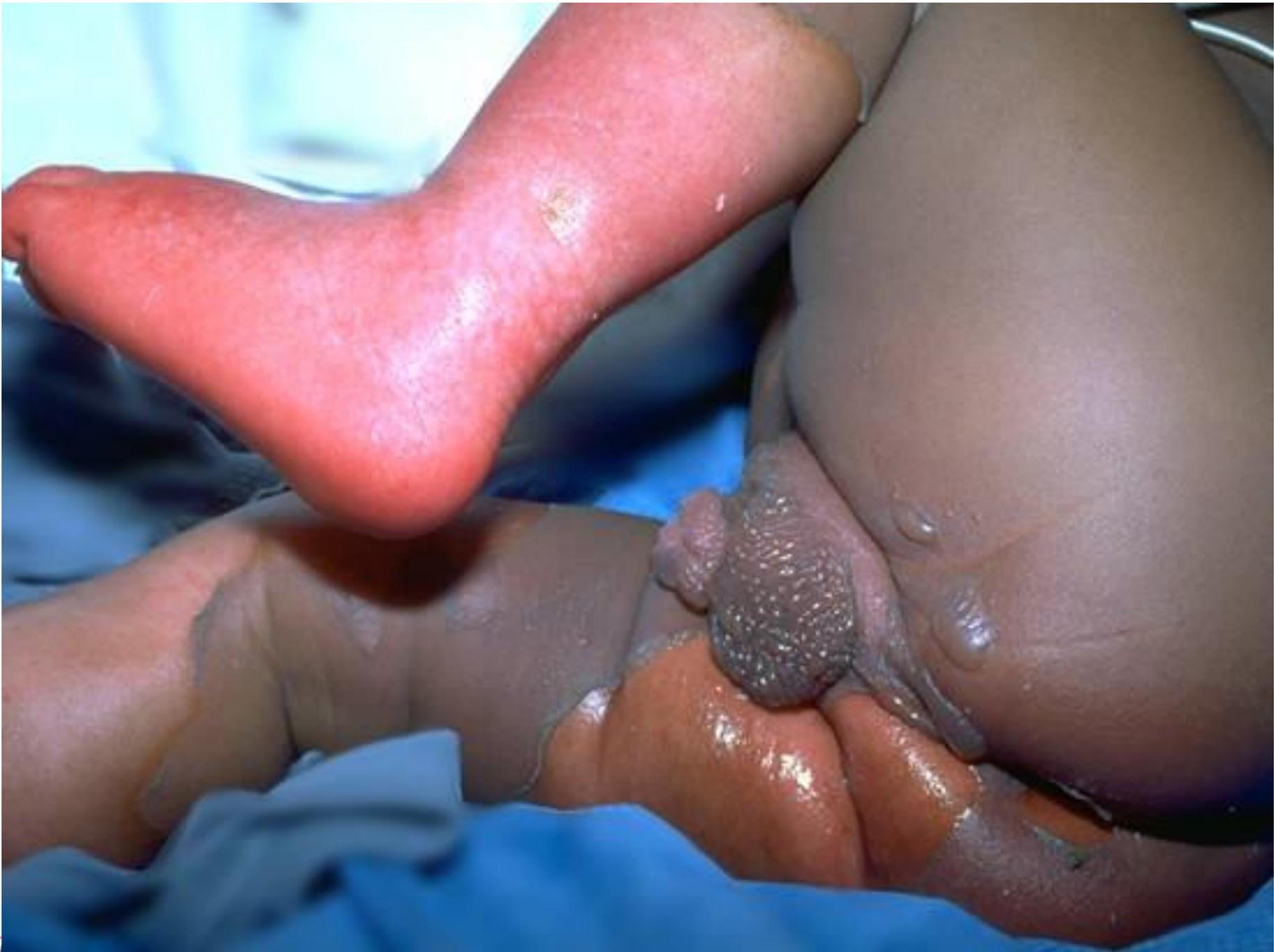

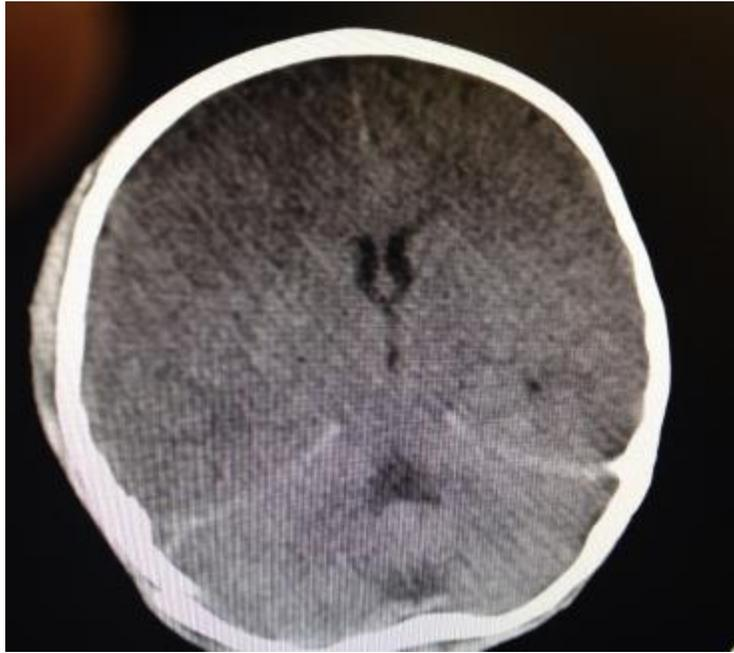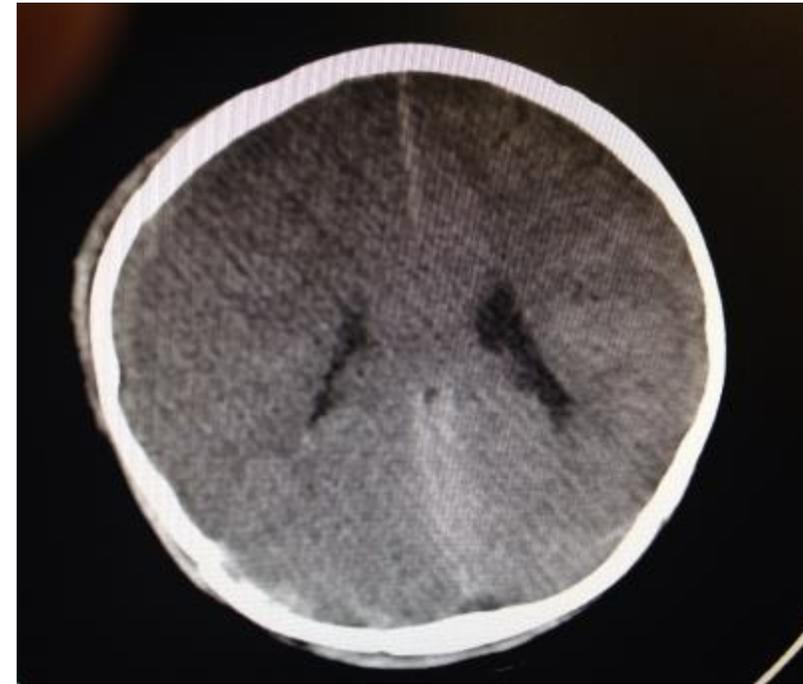

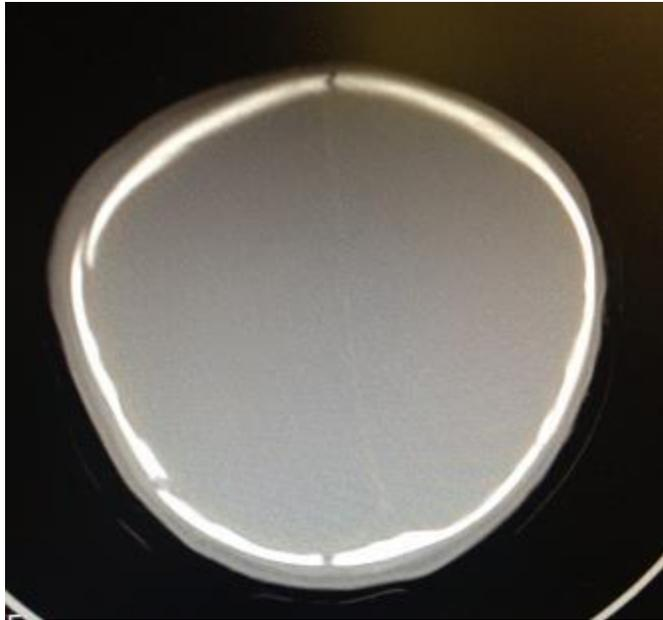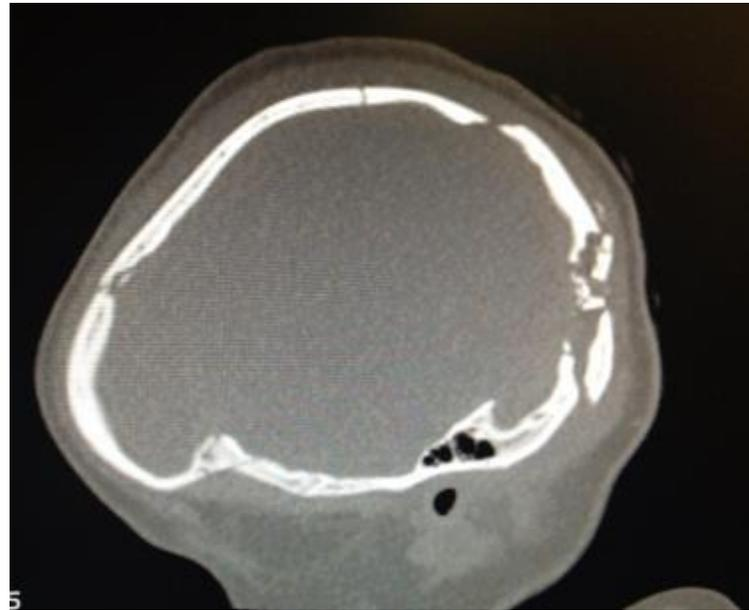

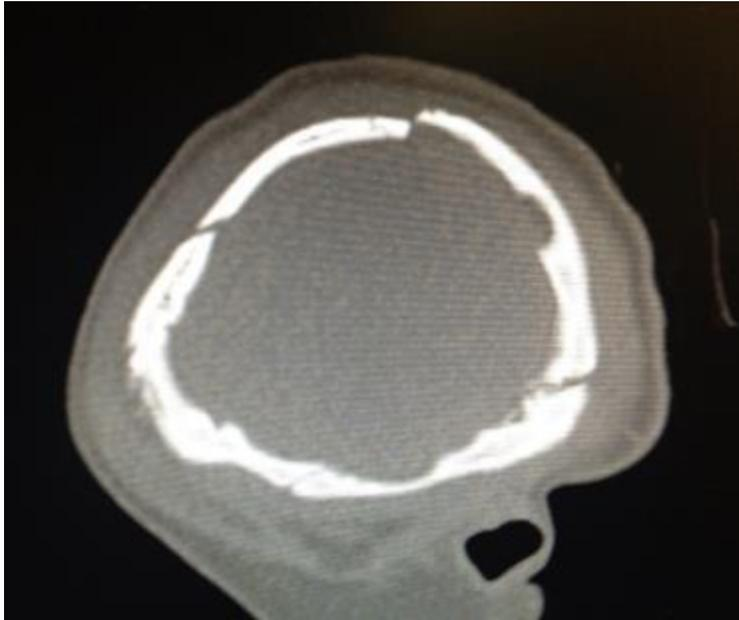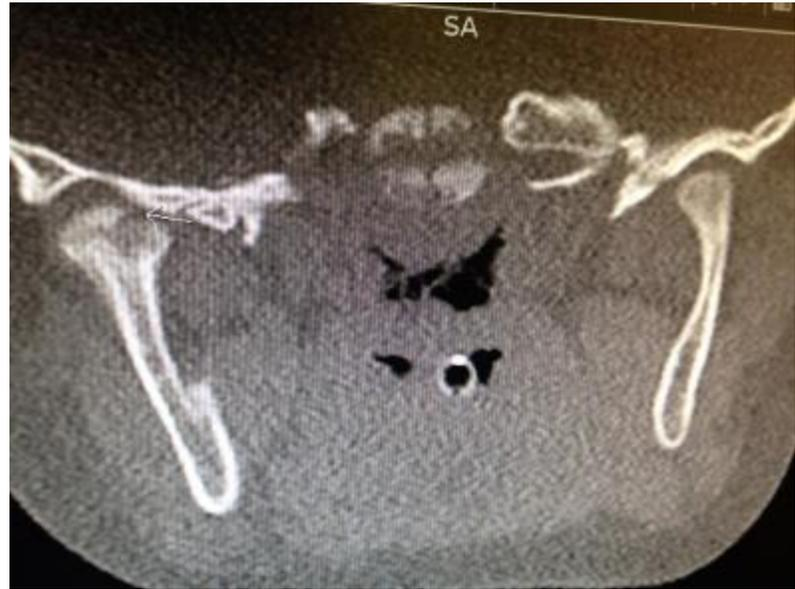



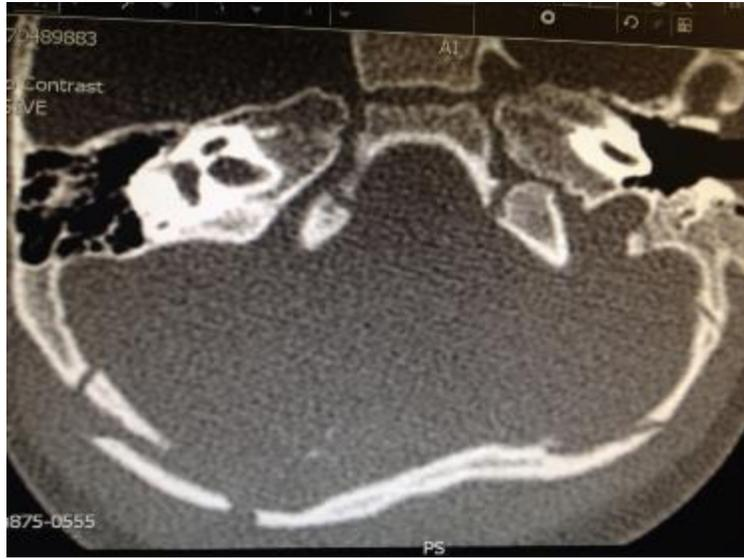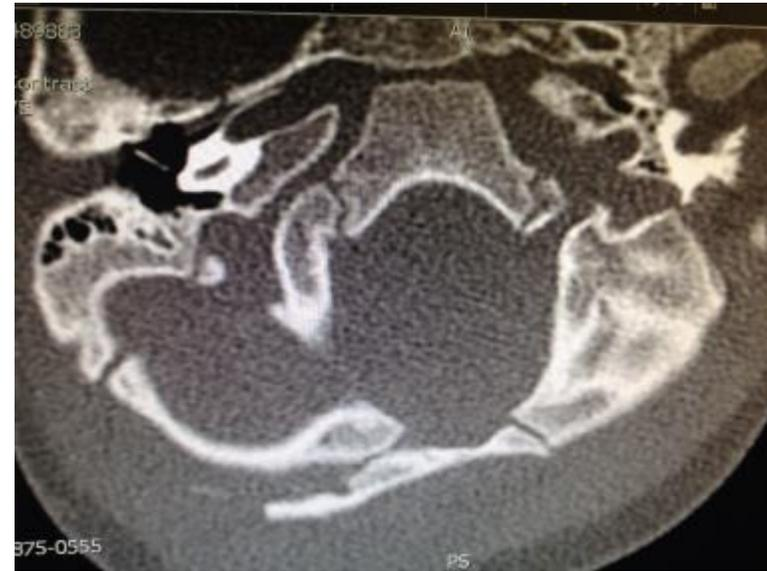

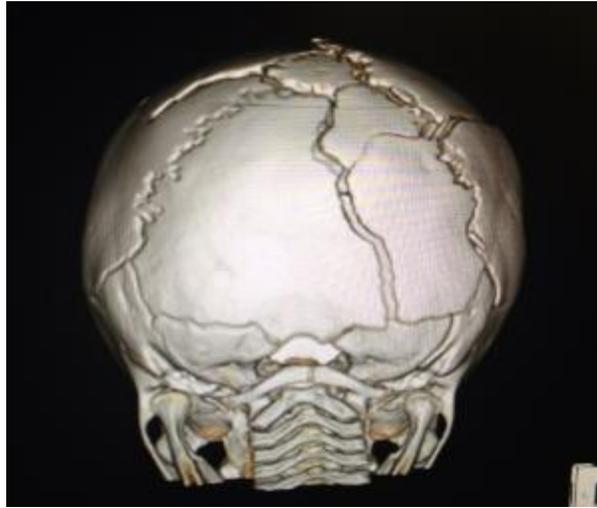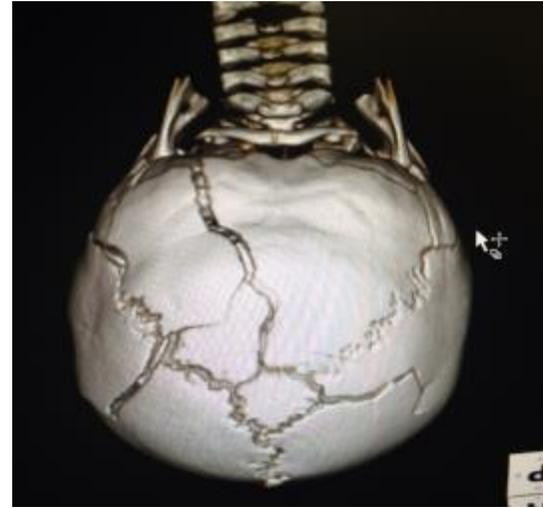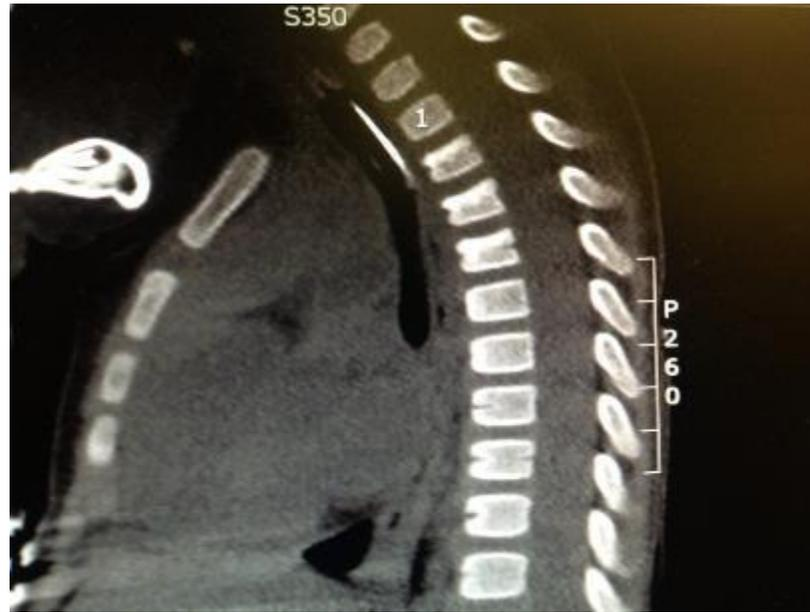

# CHILD ABUSE EXAM

- Retinal hemorrhage
- Peri-oral, perineal, anal, or genital lesions
- Ecchymosis of different stages and areas
- Cigarette burns
- Belt or rope marks
- Patterned burns
- “Grab” marks



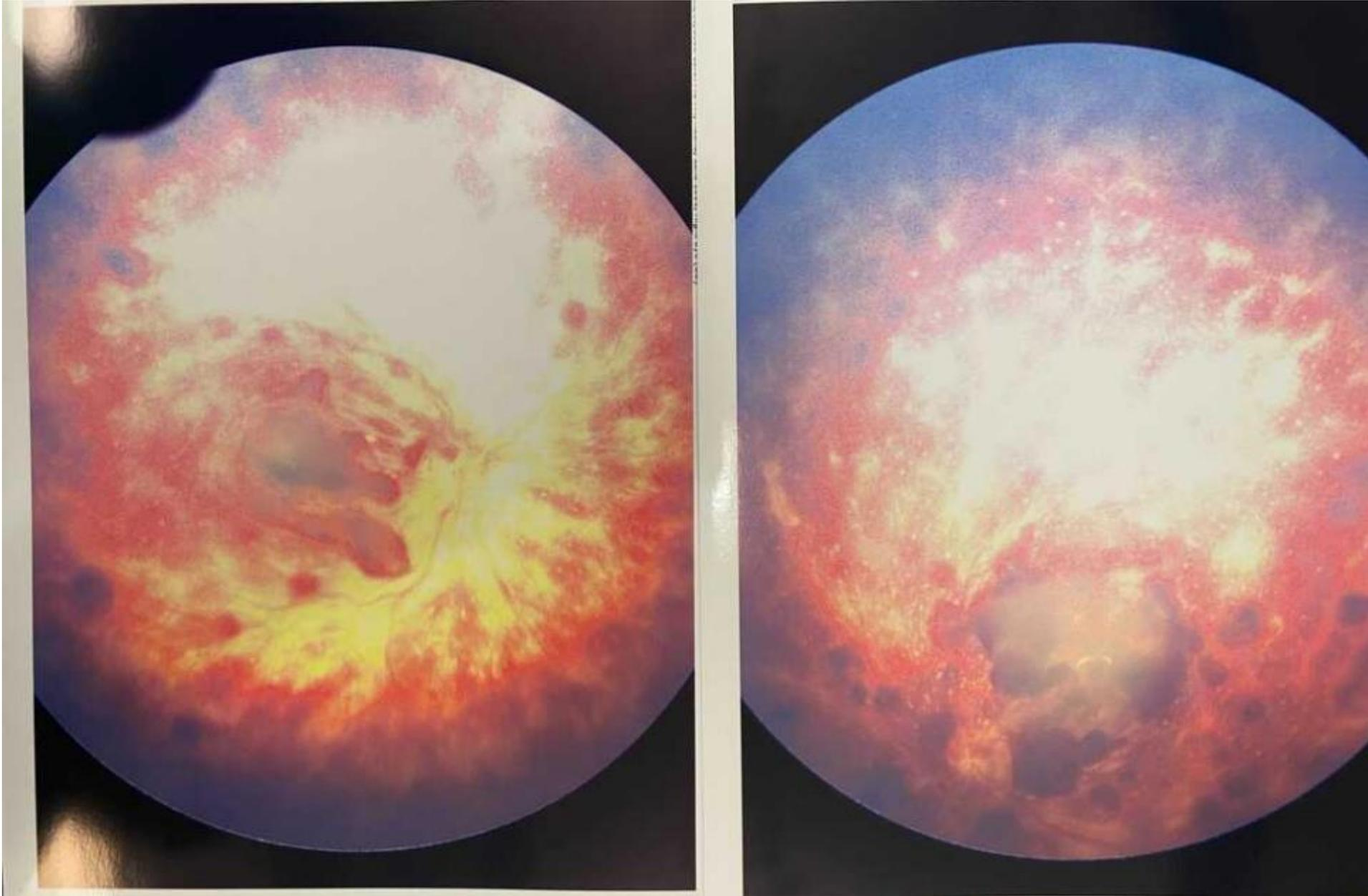

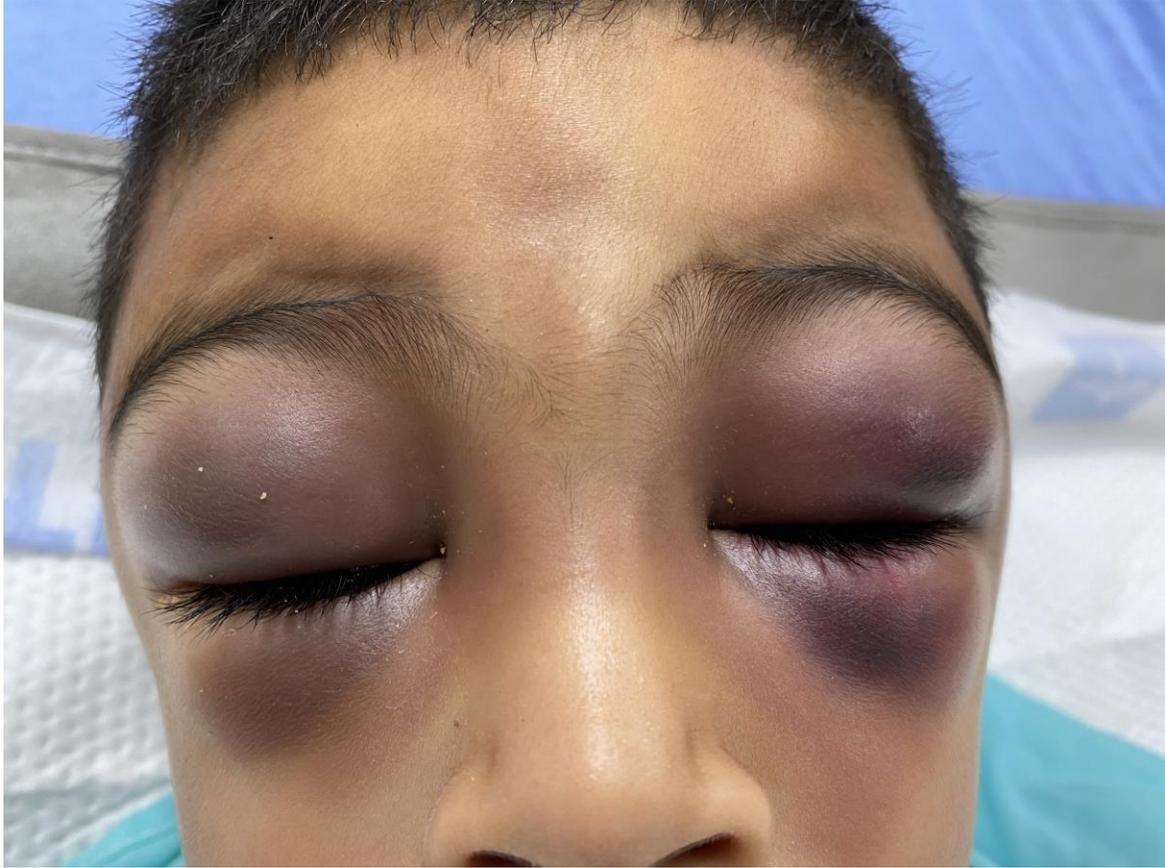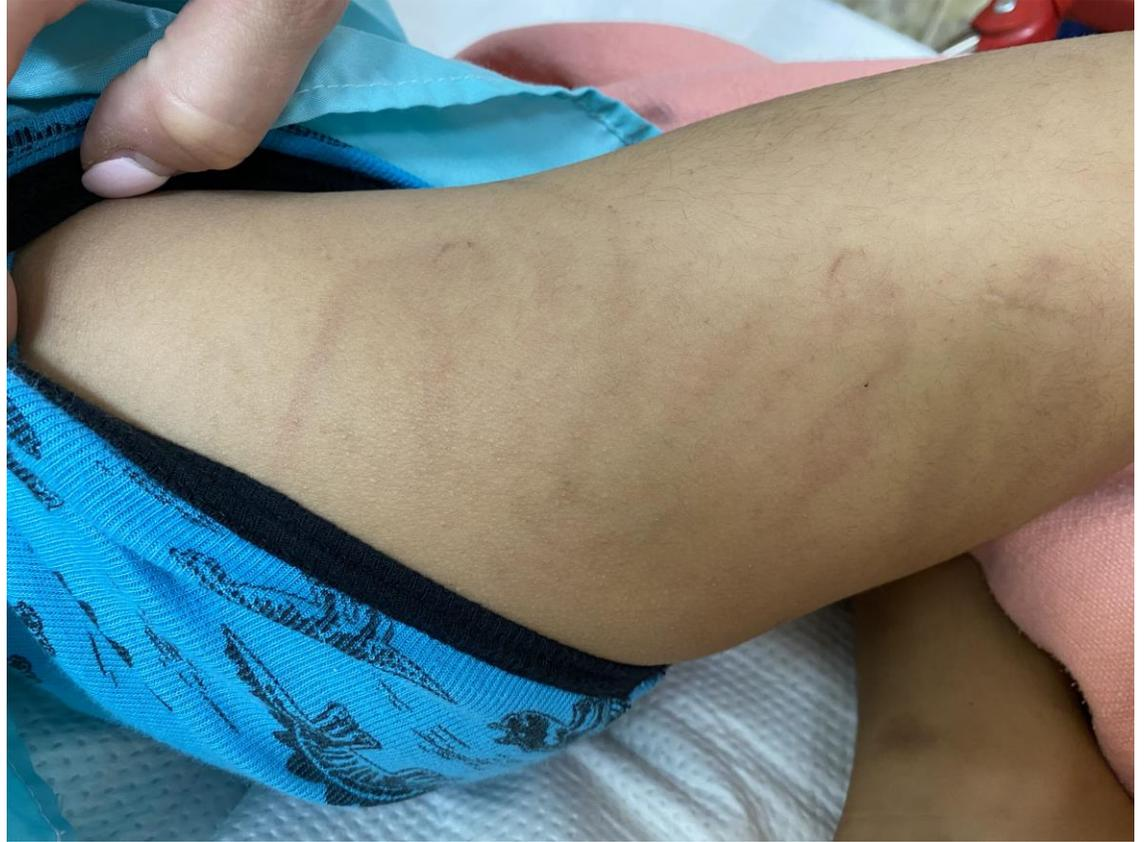

# GERIATRIC TRAUMA

- The elderly are becoming an increasingly prevalent demographic among trauma patients.
- The following five preexisting conditions affect morbidity and mortality:
  - Cirrhosis
  - Coagulopathy
  - Chronic obstructive pulmonary disease
  - Ischemic heart disease
  - Diabetes mellitus
- Medications like BB's and CCB's can mask shock



# GERIATRIC TRAUMA

- Elderly patients with one or more of these preexisting conditions are twice as likely to die as those without.
- Pelvic fractures in older patients result in a greater need for transfusion even with stable patterns of injury. The mortality is four times higher with these injuries, hospital stays are longer, and these patients may not return to independent lifestyles.



# TRAUMA IN PREGNANCY





# TRAUMA IN PREGNANCY AND INTERPERSONAL VIOLENCE

- The key content update in this chapter concerns the following: Indication of amniotic fluid leakage is vaginal fluid ph of  $>4.5$ .



## Clinical Pathway for Management of Pregnant Trauma Patients in the Emergency Department

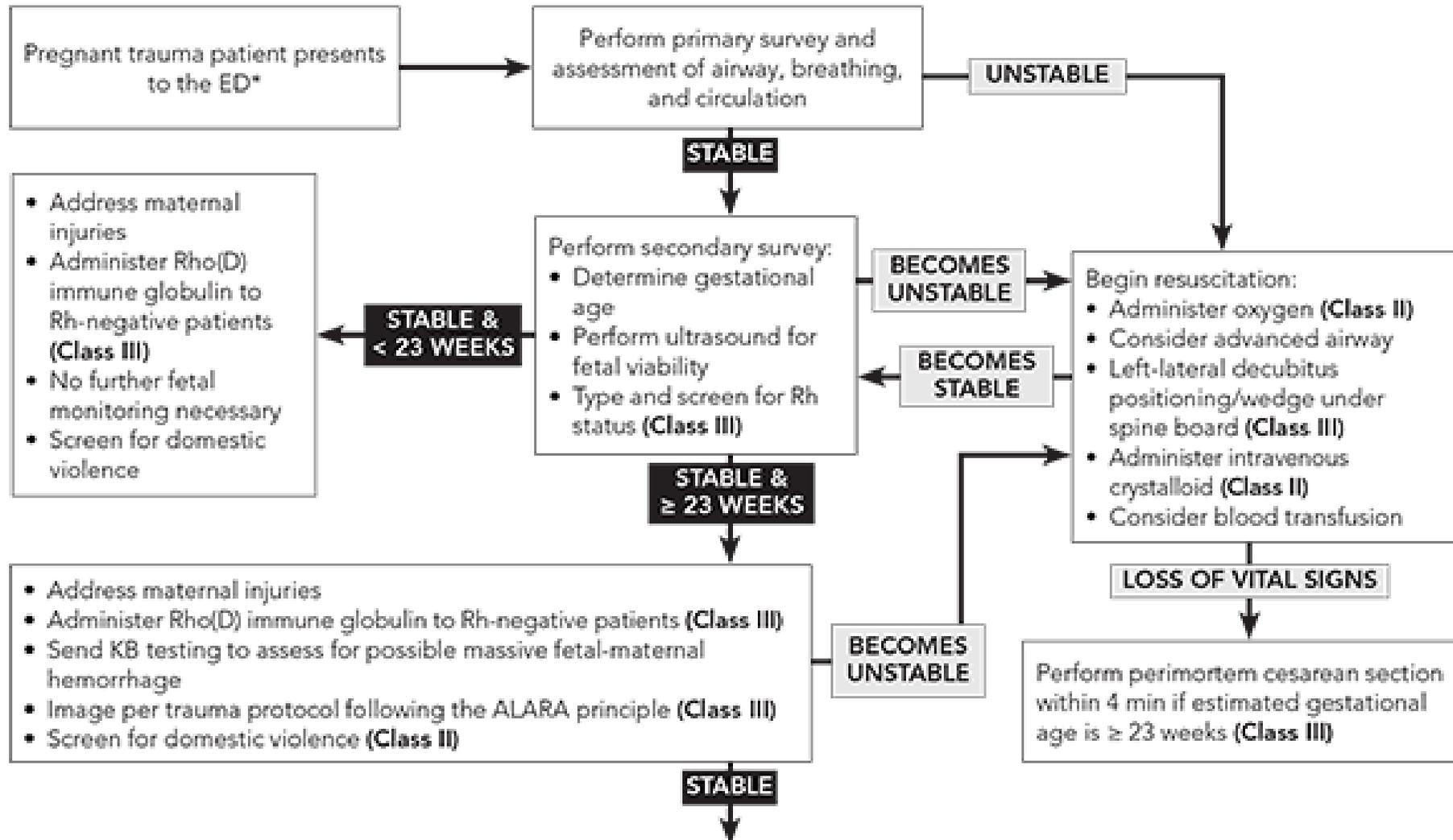

# Trauma in the obstetrical patient: a bedside tool

## VITAL SIGNS

Position	Hypotension treatment and prophylaxis > 20 weeks, left lateral decubitus.		
Hypotension	See "Treatments," below.	IV fluids	Transfusion
Hypertension	Criteria: $\geq 140$ systolic, $> 90$ diastolic		Treat: $> 160$ systolic, $> 110$ diastolic
Fetal Uterine Monitoring	>20 weeks; initiate as soon as possible.		
	If unable to offer OB intervention, stabilize and arrange prompt transfer.		
Vaginal Bleeding	Treat hypotension as above, OB consultation, Rh negative gets RhIG.		



# Trauma in the obstetrical patient: a bedside tool

## LAB (IN ADDITION TO USUAL TRAUMA STUDIES)

CBC	Low hematocrit
Type screen Kleihauer-Betke	Rh-negative
Coagulation Profile	INR, PTT, fibrin degradation, fibrinogen, i-Coombs

## DIAGNOSTIC IMAGING

- Order for the same general indications as for nonpregnant patients.
- Coordinate with radiologist and consider ultrasound to replace x-ray when possible.
- Shield abdomen, pelvis, and neck when possible.



# Trauma in the obstetrical patient: a bedside tool

## TREATMENTS (MEDICATIONS LISTED ARE COMMONLY RECOMMENDED)

IV Fluids	Patients require larger fluid requirements when hypotensive; avoid dextrose (D5) loads.	
Oxygen	To avoid fetal hypoxia, administer high-concentration oxygen.	
Intubation and rapid sequence induction	Indications for procedures are generally similar to nonpregnancy.	
Analgesia	Use as needed, and inform OB of doses and times if fetal delivery is anticipated.	
Antiemetics	metoclopramide	5–10 mg IV or IM
	ondansetron	4–8 mg IV
Antibiotics	Ceftriaxone	1 g IV
	(if penicillin allergy) clindamycin	600 mg IV
Transfusion	CMV antibody—neg	leukocyte—reduce
Rh-negative	RhIG 1 ampule (300 g) IM	
Tetanus	Td safe	
BP >160 s, >110 d Hypertension	labetalol 10–20 mg IV bolus	
Seizures	Eclamptic	magnesium sulfate 4–6 Gm IV load over 15–20 minutes
	Non-eclamptic	lorazepam 1–2 mg/min IV
CPR ACLS >20 wks	Patient should be in left lateral decubitus position. If no return of spontaneously circulation after 4 minutes of CPR, consider cesarean delivery of viable fetus.	



# Trauma in the obstetrical patient: a bedside tool

## DISPOSITION

Admission and Monitoring	4 hours fetal monitoring of potentially viable fetus
Discharge	Prompt follow up with OB



# SUPINE HYPOTENSIVE SYNDROME

- Hypotension from uterine compression inferior vena cava
- Displace uterus to the left
- Elevate the right side of the backboard



# PLACENTAL ABRUPTION

- Separation of placenta from uterus
- Tender firm uterus
- + Vaginal dark red bleeding
  - Concealed bleeding
- Minor trauma
- Abruptio in 3% cases
- Account for 90% of all abruptions
- Fetal heart monitoring for six hours





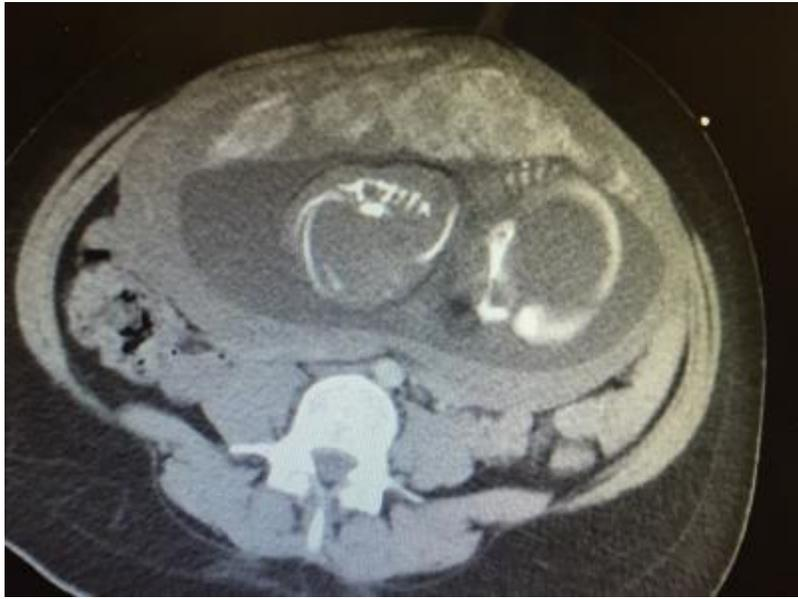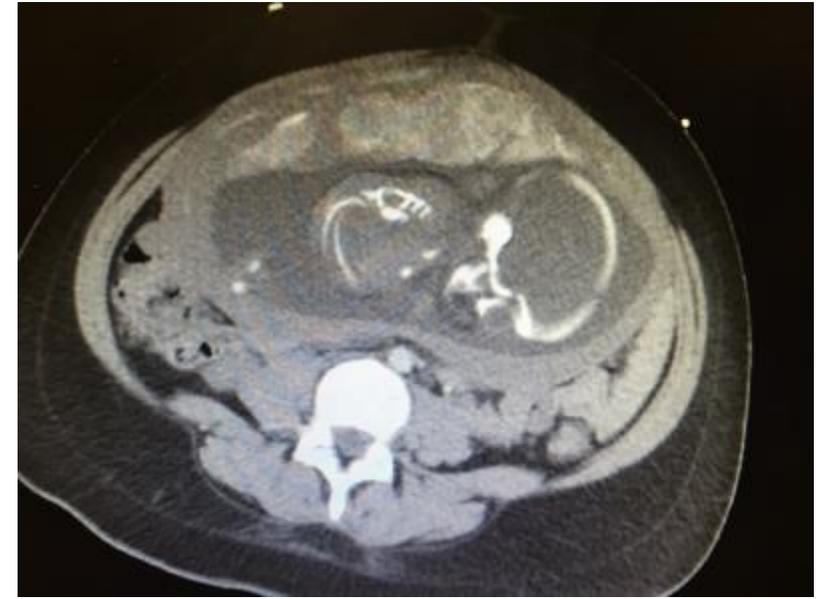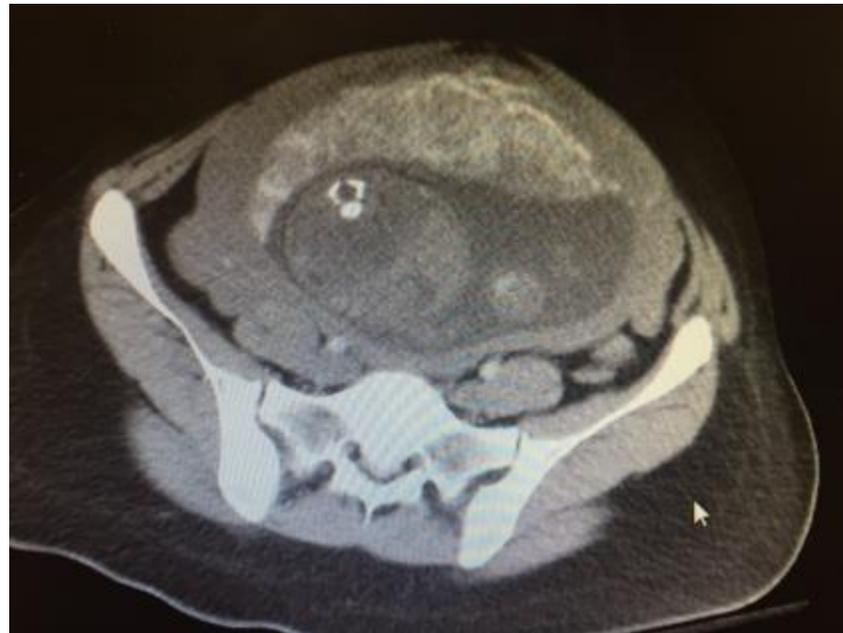

# PLACENTA PREVIA

- Tear in placenta insertion
- Third trimester
- Painless red bleeding
- ED vaginal exam is contraindicated
  - Double setup
  - OR



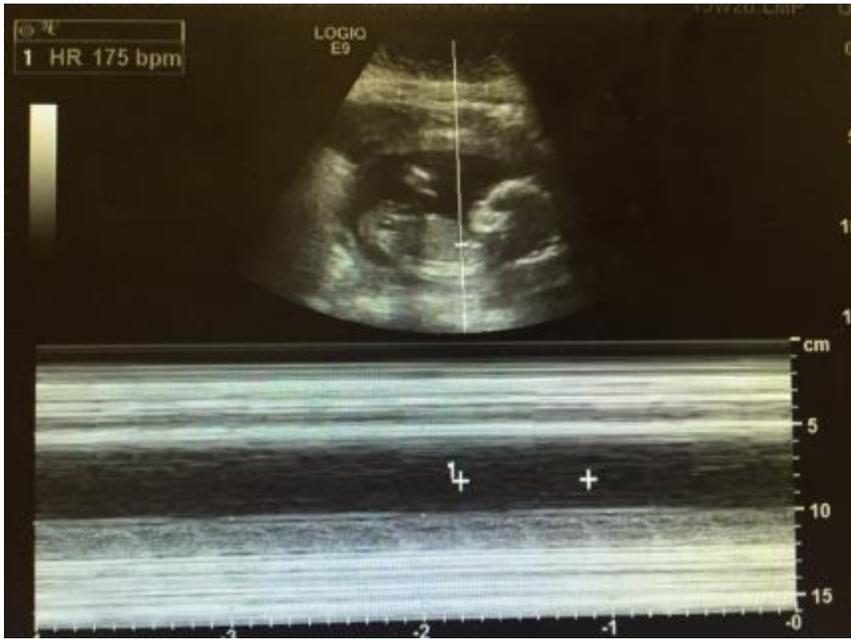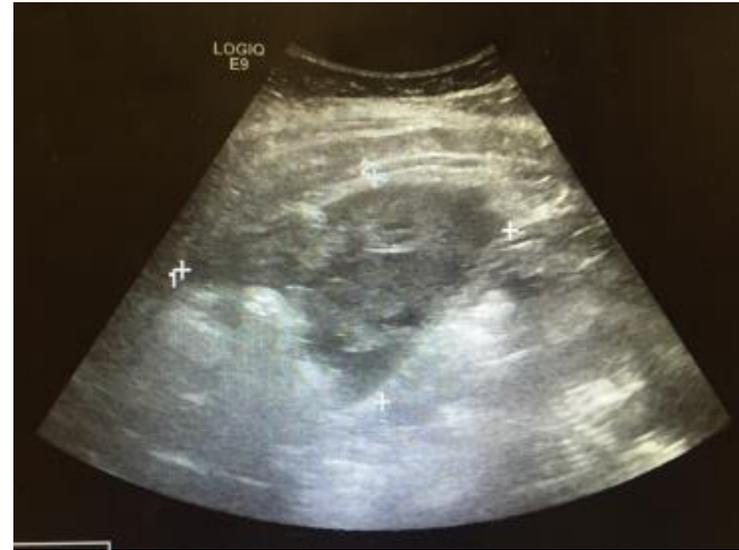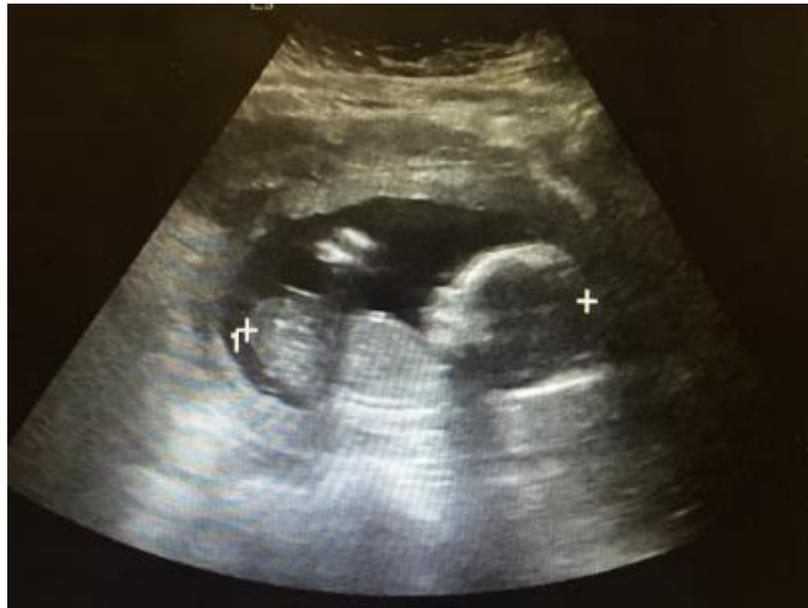

# UTERINE RUPTURE

- Only after 12 weeks
- More likely during the 2nd half of pregnancy
- Less than 1% all trauma
- High energy impact
- Local tenderness
- Loss of uterine contour
- Hysterectomy



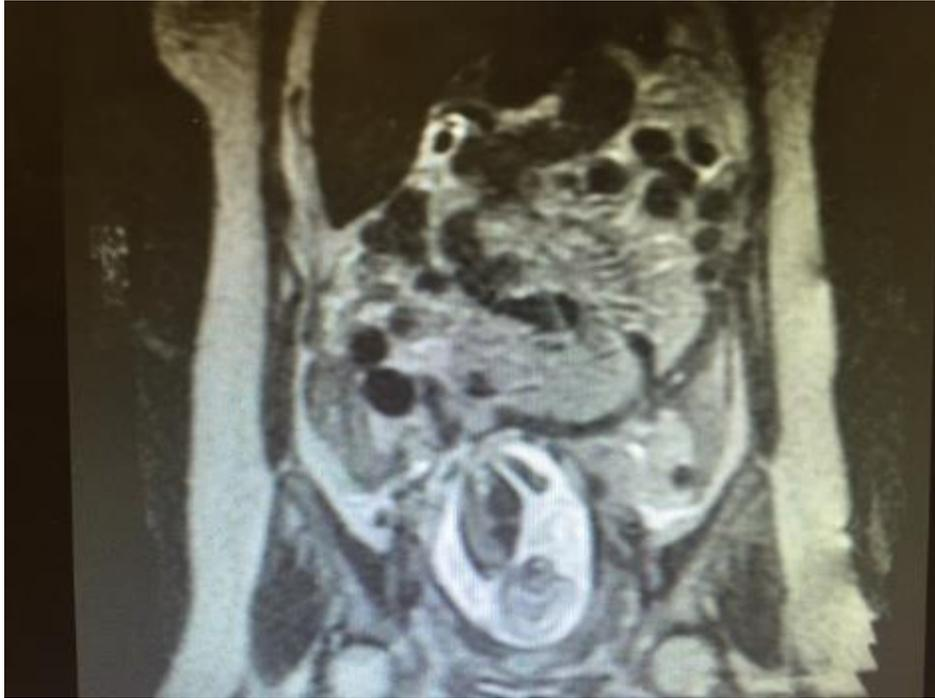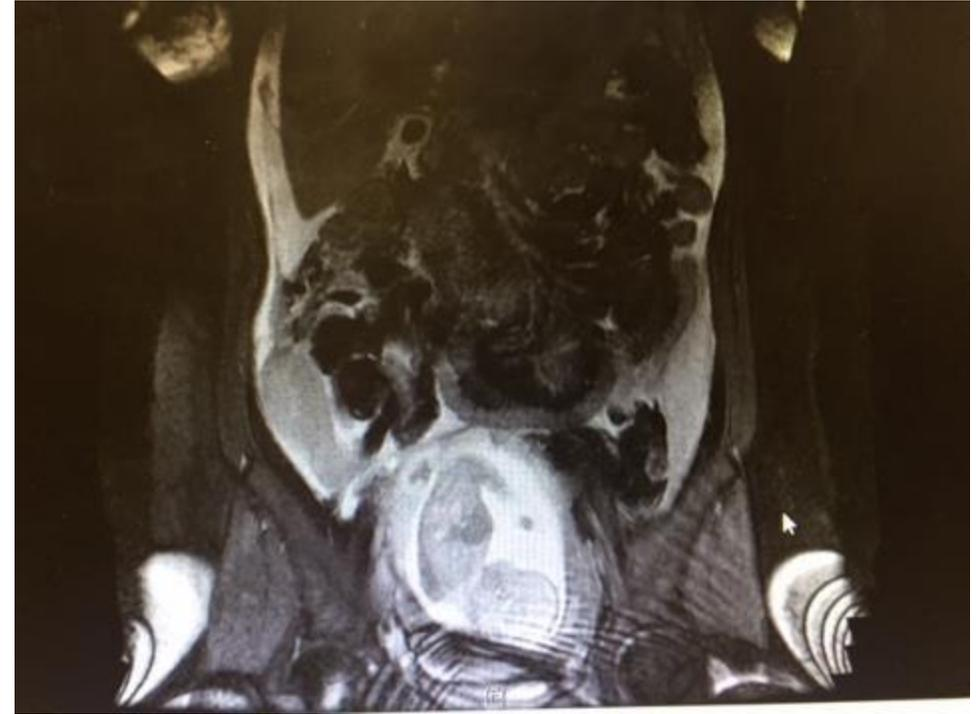

# OTHER COMPLICATIONS

- Amniotic fluid embolism (rare)
  - Abdominal contusion
  - Manifests as DIC/PE
- Increased risk for DVT



# ISOIMMUNIZATION

- Rh negative patients
  - Minor trauma
  - Rhogam should be given within 72 hours
  - 12 weeks
  - 300 mcg rhogam will neutralize 30 mL of fetal blood
  - Keinhauer Betke test may be used to quantify fetal blood in maternal circulation



# PERI-MORTUM C-SECTION

- Last heroic effort
- Possible life saving for mom or fetus
- Four minutes to make decision
- Four minutes to do procedure





# SUMMARY

- ABC's
- Secondary evaluation
  - Uterus and fetus
- Venacaval compression
- Maternal hypotension
- Rh isoimmunization
- Analgesia
- **Mom comes first!**



# WHAT TRAUMATIC INJURIES ARE OFTEN MISSED ON CT?

**Name 2**



# WHAT TRAUMATIC INJURIES ARE OFTEN MISSED ON CT?

**Diaphragmatic injury**  
**Pancreas injury**  
**Basilar skull fractures**  
**Hollow viscous injuries**



# WHEN SHOULD A PATIENT BE TRANSFERRED TO A BURN CENTER?

**Name 2 Criteria**



# WHEN SHOULD A PATIENT BE TRANSFERRED TO A BURN CENTER?

## **Criteria for Transfer to Burn Center**

- 2nd degree > 10%
- Any 3rd/4th degree burns
- Burns on hands, face, feet, genitals, major joints
- Electrical or chemical burns
- Inhalation injuries
- Circumferential burns
- Significant comorbidities or associated trauma



## INDICATION FOR ED THORACOTOMY?

**Penetrating Chest Trauma + ???**

## INDICATION FOR OR THORACOTOMY?

**Initial Chest Tube Output??**



## INDICATION FOR ED THORACOTOMY?

**Penetrating Chest Trauma + Witnessed Loss of Vitals**

## INDICATION FOR OR THORACOTOMY?

**Initial Chest Tube Output: >1500cc**



**WHEN SHOULD PENETRATING ABDOMINAL  
INJURY BE TAKEN STRAIGHT TO THE OR?**

**Name 2 Criteria**





# WHEN SHOULD PENETRATING ABDOMINAL INJURY BE TAKEN STRAIGHT TO THE OR?

**Peritoneal signs**

**+FAST w/ hemodynamic instability**

**Evisceration**

**Blood at rectum**

**Free air**



**WHEN SHOULD DIAGNOSTIC PERITONEAL  
LAVAGE BE CONSIDERED POSITIVE FOR  
PENETRATING TRAUMA?**

**Gross Blood Amount??**

**After 1L NS??**



# WHEN SHOULD DIAGNOSTIC PERITONEAL LAVAGE BE CONSIDERED POSITIVE FOR PENETRATING TRAUMA?

**Gross Blood Amount -> 10mL**

**After 1L NS -> 10,000 RBCs**



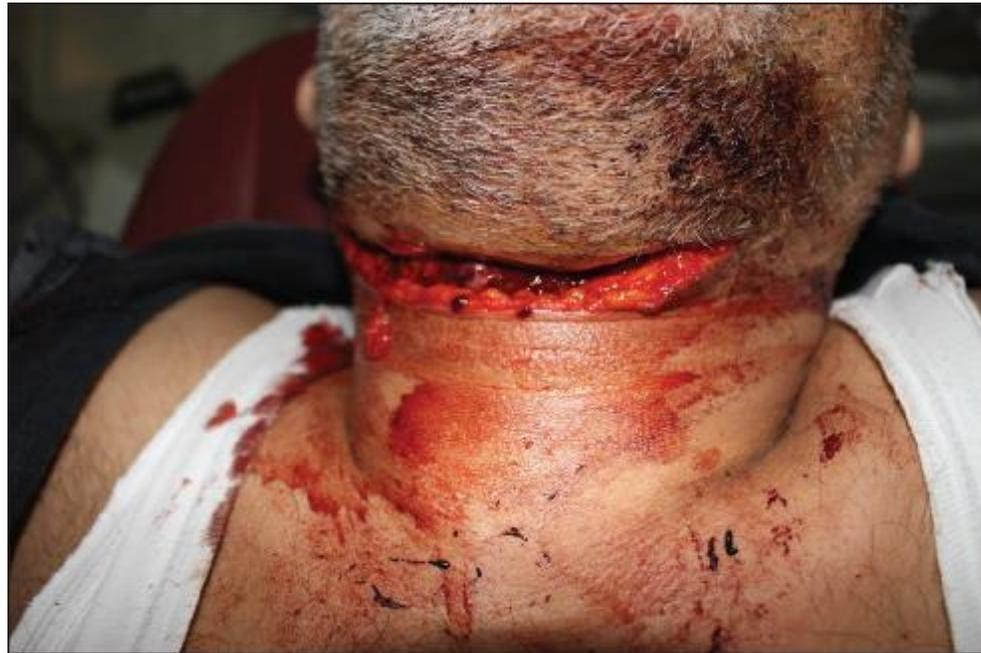

**This injury is located in which neck zone?**



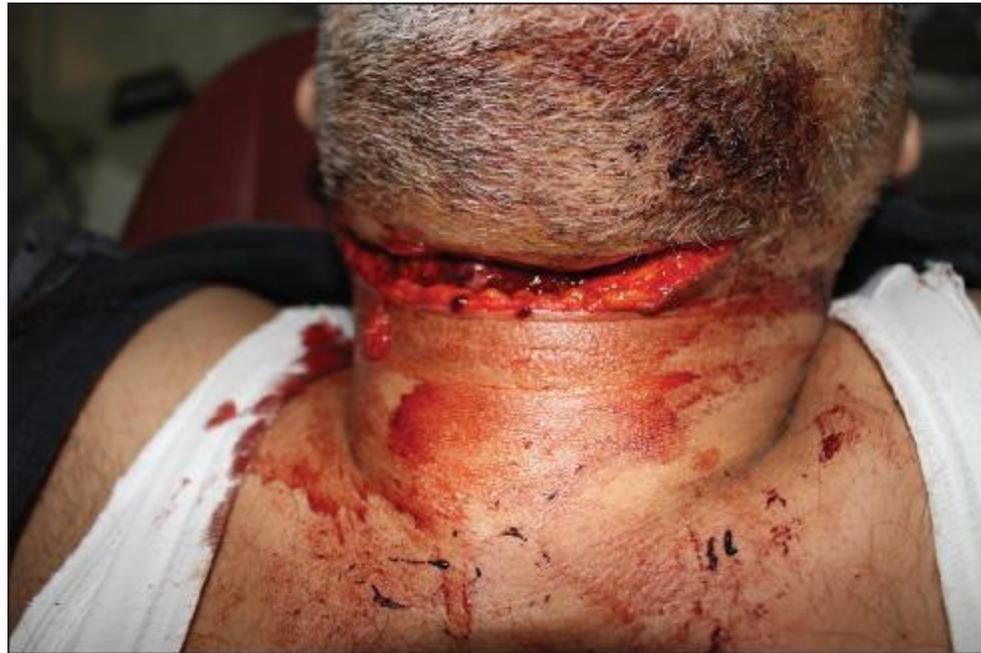

**Zone II**



# Neck Zones

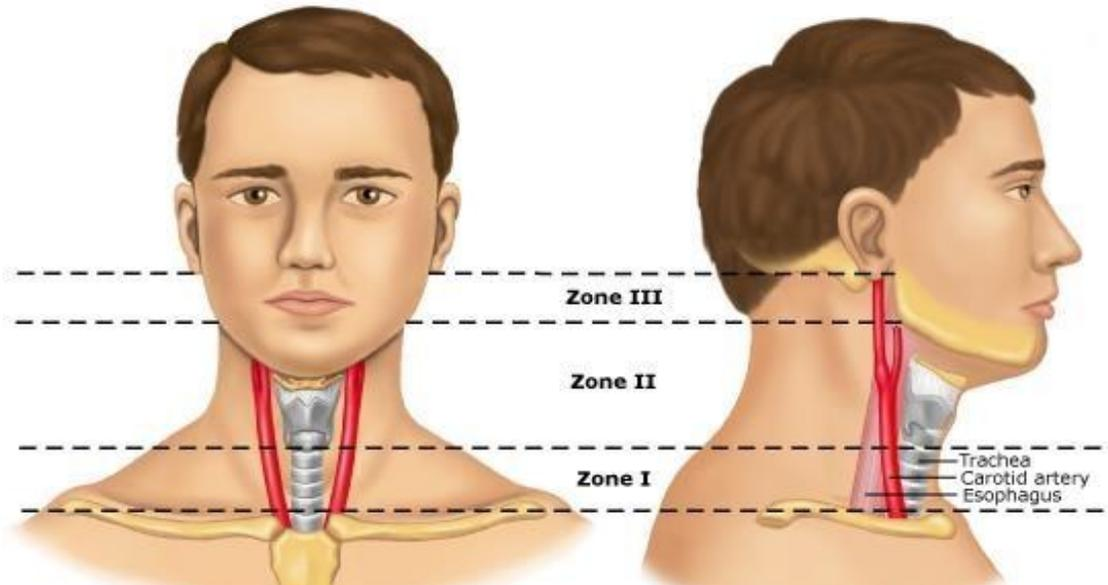

Zone	Location	Workup
1	Sternum/Clavicles to Cricoid	CTA, Esophagram, EGD
2	Cricoid to Angle of Mandible (MC)	Above + OR exploration
3	Angle of Mandible to Base of Skull	CTA, Inspect oropharynx



# Management of Vascular Injury

## Hard Signs

- ANY OF:
  - Hypotension
  - Arterial Bleeding
  - Rapidly Expanding Hematoma
  - Pulse Deficit
  - Bruit
- Straight to OR

## Soft Signs

- Stable patient PLUS
  - Peripheral Nerve Deficit
  - Moderate Hemorrhage
  - Reduced (palpable) pulse
  - Proximity to Major Artery
- CT Angiography



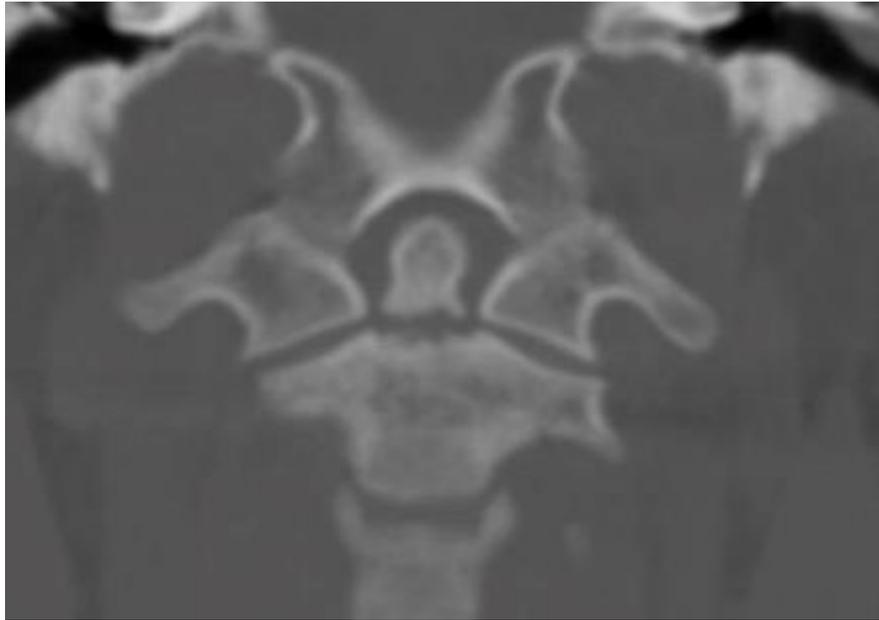

**Name the injury.  
(be specific)**

**Stable or  
Unstable?**





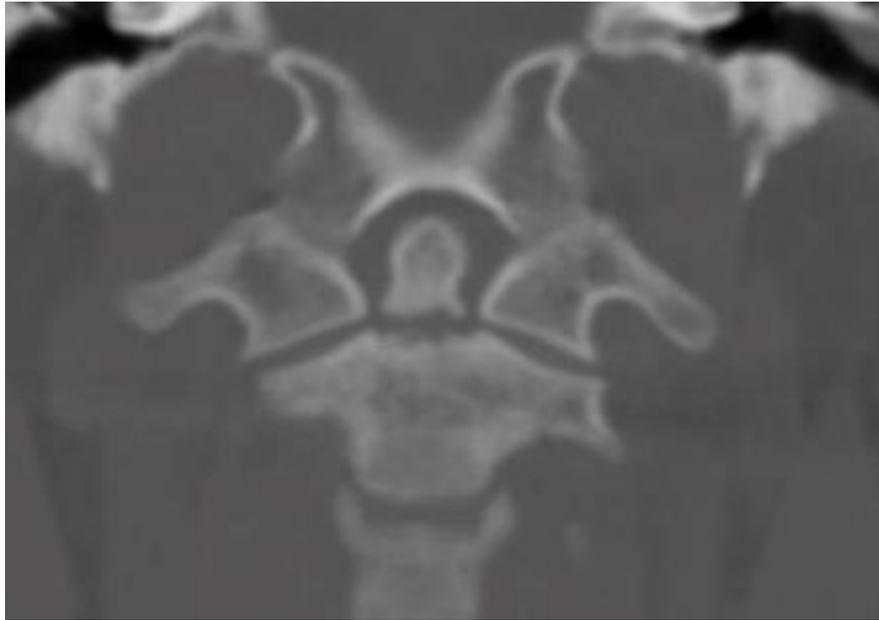

**Type II  
Odontoid Fracture**

**Unstable**



# Unstable C-spine Fractures

## Jefferson Bit Off A Hangman's Toe

- Jefferson Fx - C1 burst fracture 2/2 axial load
- Bilateral Facet Joint Dislocation - 2/2 hyperflexion
- Odontoid - Type I: tip (stable), II: neck (unstable), III: body (Unstable)
- Atlanto-axial Dislocation - C1/C2 dislocation
- Hangman's Fx - bilateral C2 pedicle fracture 2/2 hyperextension
- Teardrop Fx - anterior and inferior vertebral body fx + interspinous ligament tear, due to flexion followed by extension



# WHAT ARE THE CLINICAL FINDINGS OF CENTRAL CORD SYNDROME?



# WHAT ARE THE CLINICAL FINDINGS OF CENTRAL CORD SYNDROME?

**Upper Extremity > Lower Extremity Motor Deficit**



# Spinal Cord Syndromes

## Incomplete lesions of the spinal cord

Central Cord Syndrome

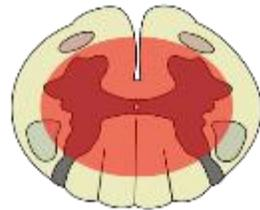

Anterior Cord Syndrome

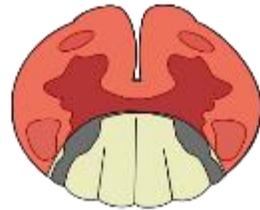

Brown-Séquard Syndrome

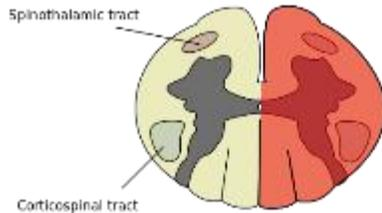

## Central Cord

- 2/2 hyperextension
- Usually elderly person hitting chin
- UE > LE motor deficit, urinary retention

## Anterior Cord

- 2/2 hyperflexion
- Bilateral motor paralysis
- No pain sensation, but normal proprioception

## Brown-Séquard

- Penetrating injury to 1/2 spinal cord
- Half of body with ipsilateral motor/proprioception loss
- Other half (contralateral) with pain/temp loss



**A TRAUMA PATIENT OPENS EYES TO PAIN,  
MUMBLES INCOMPREHENSIBLE SOUNDS AND  
LOCALIZES PAINFUL STIMULI.**

**What is the patient's GCS??**

**Immediately intubate??**



**A TRAUMA PATIENT OPENS EYES TO PAIN,  
MUMBLES INCOMPREHENSIBLE SOUNDS AND  
LOCALIZES PAINFUL STIMULI.**

**GCS: 9 (E2, V2, M5)**

**Immediately intubate? No**



# Glasgow Coma Scale

Glasgow Coma Scale for  
Head Injury

## Glasgow Coma Scale,

### Eye opening

Spontaneous	4
To loud voice	3
To pain	2
None	1

### Verbal response

Oriented	5
Confused, disoriented	4
Inappropriate words	3
Incomprehensible sounds	2
None	1

### Best motor response

Obeys	6
Localizes	5
Withdraws (flexion)	4
Abnormal flexion posturing	3
Extension posturing	2
None	1

## Tips for Remembering GCS

- **EVM 4-5-6**
- **Eyes 3** (soft stimuli) or 2 (hard stimuli)
- **Verbal 4** (sentences), 3 (words), 2 (sounds)
- **Motor 5** (purposeful), 4 (withdrawal),  
3 (Flexion), 2 (Extension)
- **GCS 15**: eyes open, making sense,  
following commands
- **GCS 3**: unresponsive
- **GCS  $\leq$  8**: intubate (calc carefully near this)





**HR 130, BP 80/50, ANXIOUS...**

**Estimated % Blood Volume Loss**

**Trauma + Blood at Urethral Meatus**

**What imaging is indicated?**

**Blunt Trauma with Low BP, Low HR and  
Warm Extremities**

**What is the most likely cause?**



**HR 130, BP 80/50, ANXIOUS...**

**30-40%, Hemorrhagic Shock Class III**

**Trauma + Blood at Urethral Meatus**

**Retrograde Urethrogram (RUG)**

**Blunt Trauma with Low BP, Low HR and  
Warm Extremities**

**Neurogenic Shock**



## Penetrating Glass After Bomb

What type (I-IV) of Blast Injury is this?

## Flail Chest (>3 adjacent rib fx)

Associated with what other injury?

## BP 85/50, HR 115

When should this patient be sent for CT?



**Penetrating Glass After Bomb**

**Flail Chest ( $\geq 3$  adjacent rib fx)**

**BP 85/50, HR 115**

**Blast Injury Types I-IV**

**I- Blast Wave Pressure (hollow viscous injury),**

**II- Debris from blast/Shrapnel,**

**III- Trauma from pt thrown/hit objects,**

**IV- everything else (burns, smoke, radiation, etc)**

**Pulmonary Contusion**

**Never, or at least not until stabilized**



**Most common abd organ injured in GSW**

???

**Most common abd organ injured in stab**

???

**Most common abd organ injured in blunt trauma**

???



**Most common abd organ injured in GSW**

**Small bowel**

**Most common abd organ injured in stab**

**Liver**

**Most common abd organ injured in blunt trauma**

**Spleen**

